

MINOR SURGERY

MINOR SURGERY

BY
R J McNEILL LOVE
M.S.(LOND) F.R.C.S (ENG.)

SURGEON ROYAL NORTHERN HILDMAY MEMORIAL AND METROPOLITAN
HOSPITALS; HONORARY SURGEON FOR GENERAL CA IN WEST
END HOSPITAL FOR NERVOUS DISEASES CONSULTING
SURGEON CITY OF LONDON MATERNITY HOSPITAL;
MEMBER OF COUNCIL AND HONORARY PROFESSOR,
ROYAL COLLEGE OF SURGEONS; CONSULTING
SURGEON TO THE LONDON COUNTY COUNCIL
EXAMINER IN PATHOLOGY ROYAL
COLLEGE OF SURGEONS

THIRD EDITION

WITH 221 ILLUSTRATIONS



LONDON
H K LEWIS & Co Ltd
1948



THIS BOOK IS PRODUCED IN
COMPLETE CONFORMITY WITH THE
AUTHORIZED ECONOMY STANDARDS

<i>First Edition</i>	<i>January 1940</i>
<i>Second Edition</i>	<i>March 1944</i>
<i>Third Edition</i>	<i>May 1948</i>

Made and Printed in Great Britain

PREFACE TO THIRD EDITION

It is not an easy task to define precisely the limits of "minor" surgery, and the author is conscious that this little manual is open to criticism in that it is either incomplete, or that it contains matter which deals with major rather than minor surgery. However, it is intended to be a guide to hospital residents, and an aid to practitioners who, from choice or necessity feel called to deal with minor surgical problems or common surgical emergencies.

I am indebted to my friends and collaborators for their assistance in revising chapters of which they have special experience and to those who in the previous edition deputed for colleagues who were then serving in the Forces. Dr Denise Pullen has again been meticulous in reading the proofs. Finally I must express my grateful thanks to the publishers for their constant help and patience expended in the production of *Minor Surgery*.

R J McNEILL LOVE
Royal Northern Hospital

February 1947



THIS BOOK IS PRODUCED IN
COMPLETE CONFORMITY WITH THE
AUTHORIZED ECONOMY STANDARDS

<i>First Edition</i>	<i>January 1940</i>
<i>Second Edition</i>	<i>March 1944</i>
<i>Third Edition</i>	<i>May 1948</i>

Made and Printed in Great Britain

PREFACE TO THIRD EDITION

It is not an easy task to define precisely the limits of "minor" surgery, and the author is conscious that this little manual is open to criticism in that it is either incomplete, or that it contains matter which deals with major rather than minor surgery. However, it is intended to be a guide to hospital residents, and an aid to practitioners who, from choice or necessity, feel called to deal with minor surgical problems or common surgical emergencies.

I am indebted to my friends and collaborators for their assistance in revising chapters of which they have special experience and to those who in the previous edition deputised for colleagues who were then serving in the Forces. Dr Denise Pullen has again been meticulous in reading the proofs. Finally, I must express my grateful thanks to the publishers for their constant help and patience expended in the production of *Minor Surgery*.

R. J. McNEILL LOVE

February 1947

Royal Northern Hospital

CONTENTS

	PAGE
PREFACE	v
CHAPTER	
I EXAMINATION OF THE PATIENT	1
II ANTISEPSIS AND ASEPSIS	22
III PREPARATION OF A PATIENT FOR OPERATION	33
IV WOUNDS	50
V THE VASCULAR SYSTEM	82
VI CELLULITIS AND ABSCESS	103
VII BANDAGING, SLINGS, KNOTS STRAPPING	121
VIII. HERNIA	132
IX MINOR SURGICAL OPERATIONS	147
X GENITO-URINARY SURGERY	217
XI THE EYE, EAR AND NOSE	258
XII. FRACTURES AND DISLOCATIONS	276
XIII ANÆSTHETICS	360
INDEX	414

MINOR SURGERY

CHAPTER I

EXAMINATION OF THE PATIENT

HISTORY

A CAREFULLY taken history is of great importance, especially in such conditions as gastric and duodenal ulcer or cholelithiasis, in which physical signs may be completely absent.

It should include, amongst other things, the age of the patient, occupation and if a woman the condition of the catamenia, number of children, and miscarriages.

INSPECTION

The often repeated and on the whole sound advice of 'eyes first and hands after' is to be remembered. A pocket torch is necessary for examining throats and testing for translucency and transillumination.

The patient's position should be noted and is sometimes characteristic. If suffering from cervical caries, he will hold the neck stiffly with the head projecting slightly forwards, and the chin may be supported in his hands whilst if psoas spasm is present — e.g. some cases of acute appendicitis, he will keep the hip joint flexed, so that when walking he bends forwards and when lying he draws the knee up on the affected side. Other points of which the surgeon may note include jaundice, anaemia, cachexia, recent wasting, obvious swellings such as thyroid enlargement, exophthalmos.

MINOR SURGERY

ptosis palpebrarum unequal pupils and movement of the ala nasi

Some conditions are easier to see than to palpate, as for example gastro intestinal peristalsis

Whenever possible, during the examination of a part it is important to have its fellow of the opposite side exposed for purposes of comparison. This especially applies in the case of the limbs joints and breasts. If one knee joint is affected the presence of swelling position of ease limitation of movement muscular wasting and alteration in length (Fig 1)

FIG 1—Tuberculous of the left knee joint showing flexion swelling of the joint and wasting of muscles

PALPATION

When a swelling is palpated the following points must be systematically noted site size shape attachments to surrounding structures consistency (including pulsation and transillumination) and sensitivity. If considered necessary the regional glands are palpated and a general examination of the patient sometimes provides a clue as to the nature of the swelling

To consider two examples. A patient a female twenty years of age presents herself with a swelling in the breast

Site, lower and outer quadrant of the left breast

Size, large cherry

Shape, smooth and rounded

Attachments, not attached to the skin or deep fascia, and freely mobile in the adjacent breast tissue

Consistency, hard and opaque to transillumination

Sensitivity, painless

The diagnosis of such a condition would be a hard fibro adenoma

Another example is a man sixty years of age, who has noticed a swelling on the left side of the neck for three months

Site, below and behind the angle of the left jaw
Less apparent when the sterno mastoid muscle is contracted, so it is beneath the muscle

Size, pigeon's egg

Shape, somewhat irregular

Attachments, not attached to the skin, but adherent to deep structures

Consistency, firm

Sensitivity, painless

The physical signs suggest secondary carcinoma of the upper cervical glands. Examination of the mouth is negative, but laryngoscopy reveals a small and symptomless carcinoma of the pyriform fossa

RECTAL EXAMINATION

This procedure is sometimes of paramount importance and must be conducted in a thoughtful manner. Pushing a finger into the anal canal and momentarily waiting for an inspiration is to be deprecated!

A systematic rectal examination is conducted as follows



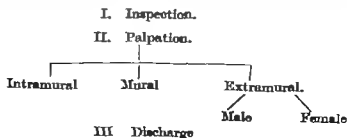

ptosis palpebræ, unequal pupils and movement of the alæ nasi

Some conditions are easier to see than to palpate as for example gastro intestinal peristalsis

Whenever possible, during the examination of a part, it is important to have its fellow of the opposite side exposed for purposes of comparison. This especially applies in the case of the limbs, joints and breasts. If one knee joint is affected, the two lower extremities are compared to determine the presence of swelling, position of case, limitation of movement, muscular wasting and alteration in length (Fig. 1)



FIG. 1.—Tuberculosis of the left knee joint showing flexion swelling of the joint and wasting of muscles.

PALPATION

When a swelling is palpated the following points must be systematically noted: site, size, shape, attachments to surrounding structures, consistency (including pulsation and transillumination) and sensitivity. If considered necessary the regional glands are palpated and a general examination of the patient sometimes provides a clue as to the nature of the swelling.

To consider two examples. A patient, a female twenty years of age presents herself with a swelling in the breast.

Site, lower and outer quadrant of the left breast

Size, large cherry

Shape, smooth and rounded

EXAMINATION OF THE PATIENT 3

Attachments, not attached to the skin or deep fascia, and freely mobile in the adjacent breast tissue
Consistency hard, and opaque to transillumination
Sensitivity, painless
The diagnosis of such a condition would be a hard fibro adenoma

Another example is a man sixty years of age, who has noticed a swelling on the left side of the neck for three months

Site, below and behind the angle of the left jaw
Less apparent when the sterno mastoid muscle is contracted so it is beneath the muscle
Size, pigeon's egg
Shape, somewhat irregular

Attachments, not attached to the skin but adherent to deep structures
Consistency firm
Sensitivity painless

The physical signs suggest secondary carcinoma of the upper cervical glands Examination of the mouth is negative but laryngoscopy reveals a small and symptomless carcinoma of the pyriform fossa

RECTAL EXAMINATION

This procedure is sometimes of paramount importance and must be conducted in a thoughtful manner Pushing a finger into the anal canal and momentarily waiting for an inspiration is to be deprecated

A systematic rectal examination is conducted as follows



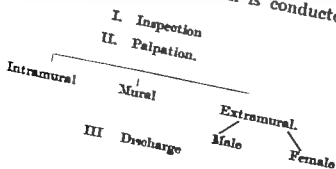

The following are some of the commoner conditions which are likely to be confirmed or discovered when a rectal examination is properly conducted

Inspection

The patient lies on the left side with the light suitably arranged and the buttocks are separated. A thrombosed pile presents itself as a tense, tender purplish swelling. Internal piles may be prolapsed or visible on straining. Puckering of the anal margin, due to spasm of the sphincter possibly associated with a sentinel "pile" are diagnostic of a fissure. The opening of an external fistula may be visible, or excoriation of the skin in a case of pruritus ani. Prolapse of the mucous membrane is not uncommon in children and is to be distinguished from the apex of an intussusception (rare). Obviously, in the former case the prolapsed mucosa is continuous with the skin of the anal margin.

Palpation

Protected by a lubricated glove or finger stall the index finger is introduced into the anal canal care being taken that gentle pressure is exerted by the pulp of the finger while the patient quietly strains. In some cases of fissure the pain and spasm are so intense that the introduction of a finger is impossible. The following conditions are usually easily recognised.

Intramural, faecal impaction (the lump can be indented), a rectal polyp foreign body or the apex of an intussusception.

Mural, carcinoma, stricture submucous abscess, indurated opening of an internal fistula villous papilloma.

Extramural

(a) *Male* simple enlargement of the prostate, carcinoma of the prostate either nodular or scirrhous,

EXAMINATION OF THE PATIENT

5

prostatitis or prostatic abscess tuberculous nodules of prostate or seminal vesicles, abscess of Cowper's glands

(b) *Female* enlargement of uterus, ovarian cyst swellings in the fornices, secondary deposits or swellings in the pouch of Douglas

If the patient strains while in the squatting position, another half an inch of rectum is brought down to within reach of the examining finger

Discharge

When the finger is withdrawn it should be wiped on a swab and any discharge inspected Bright red blood would indicate internal hæmorrhoids or a villous papilloma, pus suggests an internal fistula while bloody slime' (blood pus and mucus) is commonly associated with a malignant growth In the case of an intussusception red currant jelly' (blood and mucus) is almost diagnostic

INVESTIGATION OF AN ACUTE ABDOMEN

History—After noting the age and sex the first question to ask is, How long has the patient been ill and was he quite well before? The next What was the first symptom? If pain did it come on suddenly as in a perforated gastric or duodenal ulcer (when the patient usually knows the exact time of onset) or gradually even though rapidly increasing in intensity as in acute appendicitis is it constant or intermittent and colicky as in intestinal obstruction its position at onset and its present position? If due to acute appendicitis it frequently starts in the neighbourhood of the umbilicus or all over the abdomen then settles in the right iliac fossa.

A previous history of indigestion due to gastric or duodenal ulcer colicky pains and rumblings of chronic obstruction the flatulent dyspepsia of gall

The following are some of the commoner conditions which are likely to be confirmed or discovered when a rectal examination is properly conducted

Inspection

The patient lies on the left side with the light suitably arranged and the buttocks are separated. A thrombosed pile presents itself as a tense, tender purplish swelling. Internal piles may be prolapsed or visible on straining. Puckering of the anal margin due to spasm of the sphincter possibly associated with a sentinel pile, are diagnostic of a fissure. The opening of an external fistula may be visible, or excoriation of the skin in a case of pruritus ani. Prolapse of the mucus membrane is not uncommon in children and is to be distinguished from the apex of an intussusception (rare). Obviously, in the former case, the prolapsed mucosa is continuous with the skin of the anal margin.

Palpation

Protected by a lubricated glove or finger stall, the index finger is introduced into the anal canal, care being taken that gentle pressure is exerted by the pulp of the finger while the patient quietly strains. In some cases of fissure the pain and spasm are so intense that the introduction of a finger is impossible. The following conditions are usually easily recognised.

Intramural, faecal impaction (the lump can be indented) a rectal polyp, foreign body or the apex of an intussusception.

Mural, carcinoma, stricture, submucous abscess indurated opening of an internal fistula, villous papilloma.

Extramural

(a) *Male* simple enlargement of the prostate carcinoma of the prostate either nodular or scirrhus,

MINOR SURGERY

stones, or of an attack of acute appendicitis may confirm a suspected diagnosis.

Vomiting is considered next as to the time of onset, frequency, character, and quantity. Thus in the case of a perforated peptic ulcer vomiting may be absent or occur only once or twice whereas acute pancreatitis is associated with frequent and progressive vomiting. Acute intestinal obstruction is characterised by the vomiting of gastric contents followed a few hours later by bile-stained fluid if the obstruction is unrelieved the fluid becomes brownish in colour and foul in smell—the so called 'fecal vomiting'. In one type of acute obstruction—obturation of the ileum by an impacted gall stone—persistent vomiting is the only feature during the early stages and the condition should always be suspected when an elderly female vomits for more than a few hours for no apparent reason.

The condition of the bowels may have an important bearing in the case. A previous history of alternating constipation and diarrhoea suggests the supervention of acute on a chronic obstruction—most commonly a 'ring' carcinoma of the colon. Constipation and diminishing quantities of flatus are features in most cases of acute intestinal obstruction but if the lumen of the bowel is only partly obliterated as in a Richter's hernia the passage of faeces is uninterrupted. Red currant jelly stools are commonly associated with an acute intussusception and the passage of foul smelling blood should suggest the possibility of thrombosis of mesenteric veins.

Examination

General—The appearance of the patient is noted especially with regard to position, facial expression and tongue. Increased respirations with movement of the alae nasi suggest a pulmonary condition. Increased pulse rate and pallor are to be expected in a

case of a ruptured ectopic gestation, while a high temperature (102°F or more) indicates an inflammatory lesion such as acute salpingitis or possibly acute appendicitis, although it must be borne in mind that in the latter condition the temperature may vary from subnormal to a moderate elevation

Abdomen

(a) *Inspection* Movement on respiration is best noted if the examiner stands at the foot of the bed. Absence or diminution of movement suggests an inflammatory condition. Distension is either central (small bowel), lateral (large bowel) or localised, such as a ballooned cæcum in colonic, rectal, or even anal obstruction. Visible peristalsis may be noted, and the presence of previous operation scars suggests the possibility of abdominal adhesions. Needless to say the region of the hernial orifices are included in any inspection of the abdomen.

(b) *Palpation*, with a warm hand, and conducted by flexing the metacarpo phalangeal joints, will reveal any generalised or localised tenderness and rigidity. A localised swelling may be detected, such as a carcinoma of the colon or a ballooned cæcum. An enlarged and probably irregular liver will suggest secondary deposits associated with a primary growth in the portal area. Scars especially in obese patients are palpated in order to discover or exclude a strangulated incisional hernia. Umbilical or inguinal herniæ are unlikely to escape detection or inspection but a femoral hernia is often only discoverable on careful palpation and even then a Richter's hernia in an obese female may escape recognition.

Hyperæsthesia should be tested for by gently drawing a pencil over the skin. The common pin is apt to cause apprehension especially in the case of children so that a painful stimulus is a foregone conclusion in the mind of the patient. Hyperæsthesia is associated

MINOR SURGERY

with distension of a hollow viscus. Thus in the case of an unruptured and obstructed appendix, hyperæsthesia is present over Sherrin's triangle while if acute cholecystitis is present, hyperæsthesia may be elicited in the region of the lower angle of the right scapula.

(c) *Percussion* is a valuable test for free fluid in the peritoneal cavity. Shifting dullness can usually be demonstrated in cases of ascites, i.e. percussion near the mid line yields a resonant note but when the patient rolls on the appropriate side the note over the same area is dull. Shifting dullness is sometimes detected in cases of recent intraperitoneal hæmorrhage. Enlargements of solid organs can usually be detected by percussion such as physiological or pathological enlargement of the uterus and hepatic or splenic enlargements. Diminution of liver dullness is alleged to occur in cases of perforation of the bowel or stomach. Gastric or cæcal distension is readily detected and in cases of gross intestinal distension such as occurs in ileus or the late stages of general peritonitis a tympanitic note is characteristic.

Percussion is sometimes useful in distinguishing the contents of a strangulated hernia. A resonant note indicates the presence of gut whereas dullness suggests that the strangulated contents are omentum (an epiplocele).

(d) *Auscultation* which is of special importance as distinguishing between a mechanical obstruction and ileus or paralysis of the bowels. In the former case peristalsis is active and a stethoscope reveals characteristic tinkling sounds due to the ebb and flow of gas and fluid as waves of peristalsis endeavour to propel the intestinal contents past the obstruction. On the other hand a silent abdomen is typical of ileus. Auscultation is sometimes useful in estimating the degree of distension of a hollow viscus such as the stomach or cæcum. The stethoscope is held over the distended viscus and percussion within the limits of

the organ is readily conducted to the ear, but the note is lost when percussion is performed beyond the organ under examination.

Auscultation over an aneurysm commonly reveals a characteristic bruit, and this physical sign may clinch the diagnosis in a suspected case of celiac or splenic aneurysm.

(e) *Pelvic examination* It must always be remembered that the lower region of the peritoneal cavity is palpable by either the rectum or vagina. Rectal examination has already been considered, but in the case of a non-virginal female a vaginal examination gives even better access to the pouch of Douglas. The uterus and adnexa are easily palpable, a thickened ureter or a ureteric calculus can sometimes be detected, and abnormal structures in the pouch of Douglas such as secondary deposits, a prolapsed carcinoma of the pelvic colon, or a gall stone impacted in the ileum are occasionally recognised.

(f) *Other investigations* In doubtful cases examination of the chest may discover pleuro-pneumonia, which sometimes causes reflex abdominal rigidity, or a cardiac lesion such as mitral stenosis which is apt to give rise to a mesenteric embolus. Examination of the pupils and knee jerks will exclude a gastric or rectal crisis. The onset of uræmia is sometimes associated with abdominal symptoms due to ileus, and an inadequate urinary output, or urine of low specific gravity should raise the suspicion of renal inefficiency.

In cases of doubtful acute intestinal obstruction a soap and water enema should be given, and thus the lower bowel is emptied. One hour later the enema is repeated, and in most cases of obstruction this will be returned without force, *fæces* or *flatus*. Two notable exceptions are obturation of a gall stone in the ileum, and a Richter's hernia (with the latter condition is included a Littre's hernia, i.e. herniation of a Meckel's diverticulum). In these cases the lumen of the bowel

is not completely occluded so some of the intestinal contents can negotiate the obstruction. In cases of acute pancreatitis an increased amount of diastase is present in the urine. The normal amount is 20-40 units and this may be increased tenfold. However other acute abdominal conditions such as general peritonitis, also cause a rise in the diastatic index. Loewi's mydriatic test is of some value in cases of acute pancreatitis, and consists in instilling a few drops of 1:1000 adrenalin into one conjunctival sac. This is repeated five minutes later and if positive the corresponding pupil will dilate within half an hour of the administration.

The following is a summary of the more important features in some common cases of the "acute abdomen".

Perforated gastric ulcer—The history may suggest previous dyspeptic disturbances and in any case the patient knows exactly when the catastrophe occurred. During the first few hours the patient is immobilised with pain, respirations are thoracic, the expression is anxious and the hair is dank with sweat. The pulse rate may be slightly increased and temperature normal or subnormal. Abdominal examination reveals lack of movement with generalised tenderness and rigidity. After a period of from four to twelve hours the period of delusion supervenes (a case is reported in which during this period a bridegroom felt sufficiently recovered to attend his wedding!). During this interval the patient looks and feels better, pain diminishes in intensity but the pulse rate is invariably somewhat raised. Both the patient and the medical practitioner may be deluded during this interval in imagining that whatever may have been the cause of the sudden illness the crisis has passed, but the history of the onset and the raised pulse rate should prevent mistaken diagnosis.

From twelve hours onwards peritonitis develop

space. The patient complains of abdominal pain of a "tearing" or "bursting" character, vomiting supervenes and becomes insistent, the pulse rate steadily rises and the temperature fluctuates. In the early stages abdominal rigidity and tenderness are evident, but if time is allowed to pass without surgical intervention, the abdomen gradually becomes distended and eventually tympanitic, with possible loss of liver dullness. Finally, the Hippocratic facies portends the approach of the end—anxious expression, clammy forehead, sunken eyes, pinched nose, hollow cheeks, and sordes on the drying lips. The pulse is rapid and "thready," temperature is subnormal, the stomach frequently regurgitates small quantities of dark, foul fluid but often the patient remains mentally alert until he is summoned to the St. τ .

Perforation of a duodenal ulcer is often associated with less collapse, and pain not so agonising as that caused by a perforated gastric ulcer. In the latter case (unless rupture occurs into the lesser sac) the gastric contents are forcibly ejected into and flood the general peritoneal cavity whereas the duodenum is comparatively empty and escaping contents, in the early stages collect in Rutherford Morrison's pouch and the right paracolic gutter. This explains why perforation of a duodenal ulcer is sometimes mistaken for acute appendicitis, as fluid trickles along the paracolic gutter into the right iliac fossa, where the resulting peritoneal irritation closely simulates the signs of appendicular inflammation. However the abruptness of the onset in the case of a duodenal ulcer and associated subcostal tenderness and rigidity should put the clinician on his guard.

An anastomatic ulcer occasionally perforates but as the ulcer is tucked away under the transverse mesocolon and probably surrounded by adhesions the clinical features are less dramatic than those associated with rupture of a gastric or duodenal ulcer.

However, the knowledge that a gastro-enterostomy has been performed, together with the abrupt onset of the illness, are usually sufficient to suggest the diagnosis.

Strangulated hernia.—Internal herniæ such as those occurring in intraperitoneal fossæ, sciatic notch or obturator foramen, are unlikely to be diagnosed except as acute obstruction, although in the case of an obturator hernia pain may be referred to the corresponding knee.

Strangulation of an external hernia is the commonest cause of acute obstruction and obviously the hernial orifices must be carefully examined in all obstructed cases. With the exception of a Richter's hernia (page 7) the diagnosis of a strangulated hernia is obvious. The patient may have been aware of a pre-existing hernia and in any case the onset is more or less abrupt and commonly associated with muscular effort, a cough or sneeze, or a minor accident such as slipping on the stairs. On examination of the hernial site a swelling is found which is tense, tender and from which the cough impulse is absent. Percussion may help in deciding whether the sac contains bowel or omentum. If strangulation involves the bowel the symptoms and signs of acute obstruction will shortly supervene. Strangulation of the omentum, appendix or a Fallopian tube is commonly associated with reflex vomiting but evidence of acute obstruction is wanting.

Treatment of a strangulated hernia is discussed on page 138.

Intussusception.—This is the commonest cause of acute obstruction in a child, usually a male under the age of one year. Weaning and unsuitable diet are apt to cause enteritis. This in turn results in swelling of Peyer's patches and increased peristalsis. Consequently a projecting Peyer's patch is caught up in a wave of peristalsis drawn into the lumen of the bowel.

EXAMINATION OF THE PATIENT 13

and so forms the starting point of an intussusception. The affected child, who was previously healthy, is seized with sudden abdominal pain, which passes off in a few moments only to return in increasing severity at intervals of about five to ten minutes. Vomiting commonly occurs during the spasms of pain. The child usually dozes or even sleeps between the paroxysms and after a few hours the motions become blood-stained.

Examination reveals some degree of collapse depending on the duration and severity of the condition. The golden rule of all physical examinations "eyes first and fingers last" is now broken as palpation should be performed between the attacks of pain while the child is sleeping. Therefore a warm hand is quietly insinuated beneath the bedclothes, and the examiner is commonly rewarded by discovering through the flaccid abdominal wall a sausage-shaped swelling. Palpation initiates a wave of peristalsis so that the swelling can be felt to become smaller and firmer. The associated colicky pain awakens the child but now the diagnosis is assured. Absence of a swelling does not negative the diagnosis as the intussusception may have reached the region of the hepatic flexure and so is hidden by the liver. Alternatively it may have passed along into the pelvis in which case it will be detected on rectal examination. Irrespective of the site of the intussusception blood and mucus are likely to be found on the finger following a rectal examination.

If the child is too restless to tolerate adequate palpation or if the result of the examination is doubtful, it may be wise to administer an anaesthetic in order to carry out a thorough and unhampered investigation.

If the diagnosis is established, a sedative should be administered without delay. This will diminish peristalsis and so hinder further impaction and also

relieve pain which is such a potent contributory cause of shock (N.B.—In all abdominal emergencies a sedative e.g. morphine or omnopon should be administered as soon as it has been agreed that an operation is necessary.)

ROUTINE EXAMINATIONS

For the use of students in particular it is well to emphasise that as far as possible routine methods of examination should be adopted so that important points are not omitted. The instances given below will serve as examples.

An Ulcer

Site e.g. 95 per cent. of rodent ulcers occur on the face and forehead above a line joining the ala of the nose and the lower border of the ear. Carcinoma affects the lower lip while a primary chancre is usually on the upper.

Size, particularly in relation to the length of history e.g. a carcinoma extends more rapidly than a rodent ulcer but more slowly than an inflammatory ulcer.

Shape e.g. a rodent ulcer remains circular until of a larger size than a carcinoma. It is stated that a rodent ulcer only becomes irregular when it encroaches on an area of skin possessing a different sensory nerve supply, when temporary arrest occurs. A gummatous ulcer is typically circular or serpiginous due to the fusion of multiple circles.

Edge a rodent ulcer is rolled or rampart (Fig. 3) an epithelioma everted while a tuberculous ulcer has an undermined edge (Fig. 2).



FIG. 2.—1 Healing ulcer edges shelving 2 Tuberculous ulcer
3. Rodent ulcer 4 Epithelioma.

Floor a "wash leather" slough may cover the floor of a gummatous ulcer while a tuberculous ulcer often exhibits watery granulations

Base, whether indurated e.g. infiltration of carcinoma, or attached to deep structures, e.g. a varicose ulcer to the tibia

Glands not enlarged in the case of a rodent ulcer unless due to infection May be hard and fixed in the case of carcinoma or shotty if their enlargement is due to a primary chancre

Discharge whether gummatous, watery or sanious Organisms may be detected e.g. spirochaetes, tubercle bacilli actinomycosis

General examination of the patients sometimes provides a clue as to the nature of the ulcer Thus if a tertiary syphilitic ulcer is suspected examination of the mouth may reveal other stigmata, such as perforation of the hard palate, partial destruction of the soft palate other gummatous lesions or chronic superficial or parenchymatous glossitis "Tissue paper" scars, which are circular or serpiginous silvery and supple are typical of healed gummatous ulcers Similarly a tuberculous ulcer may be associated with other tuberculous manifestations, either active quiescent, or apparently cured

Accessory investigations provide the final aids to diagnosis In doubtful cases a portion of the ulcer edge together with a small piece of surrounding



FIG. 3.—A rodent ulcer of five years' duration showing typical rain-pipe edge

healthy tissue, is excised and submitted to microscopical scrutiny

The Wassermann reaction for syphilis, and dermal tests for tuberculosis are valuable in selected cases

CLASSIFICATION OF ULCERS

Ulcers are either non-specific, specific or malignant. For example, a summary of ulcers which occur on the tongue —

I Non-specific—traumatic dyspeptic dental herpetic

II Specific—(a) Syphilitic, primary chancre. Secondary 'snail track'. Tertiary gummatous. (b) Tuberculous usually associated with advanced phthisis

III Malignant—(a) Primary (b) Secondary, to such conditions as chronic superficial glossitis or a dental ulcer

A Joint

Inspection, which is carried out in an adequate light with the corresponding joint uncovered and placed in a similar position for purposes of comparison. Inspection will reveal any deformity e.g. 'triple deformity' of an old tuberculous knee, which is flexed, subluxated backwards, the foot being externally rotated. Wasting of muscles is always present in the case of tuberculous joints. Swelling may be obvious, either distension of the joint cavity as in the case of Charcot's disease or fusiform from synovial and peri articular oedema, so typical of tuberculous joints. Abnormal swellings may be seen such as Baker's cysts due to protrusion of the synovial membrane through the capsule. They are encouraged by intermittent distension of the joint, and are therefore particularly liable to occur in chronic osteo arthritis and Charcot's disease (Fig 4)



FIG. 4—A Baker's cyst associated with osteo-arthritis of the wrist joint. The patient had been digging daily for forty years.

Palpation, which may confirm a diagnosis of dislocation in that an articular end of a bone is found in an abnormal position. Tenderness in the region of the joint, and the temperature of the skin, are also noted. The presence of fluid may be detected, e.g. by the "patellar tap" in the case of the knee joint. Palpation of the knee joint must always include the popliteal fossa, otherwise such conditions as Baker's cysts or enlarged bursae will be overlooked.

Movements the patient should first endeavour voluntarily to move the affected joint the degree of movement and condition of adjacent muscles being noted. The sound joint is then put through its full range of movements which manœuvre allays nervousness of the patient and forms a standard of comparison. The affected limb is then moved in appropriate directions, and any limitation of or additional movement e.g. telescopic hip is recognised. Pain on movement may occur only in certain directions and this is often of diagnostic value. For example, in the case of inflammation of the subdeltoid bursa abduction of the arm is painful, whereas rotatory movements cause no pain. This feature distinguishes subdeltoid

bursitis from arthritis of the shoulder joint, in which case all movements are painful

Crating on movement is typical of chronic osteo arthritis, and is due to erosion of the cartilage on pressure points. In the case of Charcot's joints a painless soft crepitus is often detected similar to the "crunching" produced when snow is compressed

Measurement, which confirms wasting of muscles or swelling of the joint. Alteration of the length of the limb can be accurately estimated and in the case of the hip joint the base of Bryant's triangle should be measured

General Examination which may confirm the tentative diagnosis of the joint condition. Thus absent knee jerks and the presence of Argyll Robertson pupils will support a diagnosis of Charcot's joint. Other evidence of syphilis or tuberculosis may be found if joints are affected by these conditions

Special Examinations, which include X ray, aspiration and examination of fluid and possibly excision of a regional gland in a case of suspected tuberculosis

A Breast

Inspection which is carried out with both breasts exposed, the patient sitting in a good light the hands resting on the knees. Any obvious swelling or alteration of the contour of the breast is noted also the relative position of the nipples. Eczema around the nipple or changes in the skin may be present, e.g. dilated veins puckering peau d'orange, or even ulceration

Palpation which is performed with the patient lying down and should first be directed to the opposite breast as an unsuspected condition may thus be recognised and some conditions, notably chronic interstitial mastitis are occasionally bilateral. The affected breast is then palpated and if a swelling is

detected its size, shape, consistency tenderness are noted, and also its relation to the skin and pectoral fascia the pectoralis muscle being actively contracted to enable this last observation to be made. If the swelling is in the lower or outer part of the breast transillumination is often valuable in distinguishing between a cyst and a neoplasm. The breast should be gently massaged in the direction of the nipple and the character of the discharge, if any, is noted.

General Examination, which includes axillary and supraclavicular glands, the opposite breast, thorax and abdomen if carcinoma is suspected. If "rheumatism" or lumbago" is complained of examination of the affected part or an X ray may reveal a secondary deposit in a long bone or the spine.

Exploration, which should always be adopted unless malignancy can be definitely excluded.

A Scrotal Swelling

Inspection, noting the size of the swelling and the presence of dilated veins or sinuses. If sinuses are present their position is important as unless the testicle is anteverted, a gumma breaks down in front while a tuberculous sinus appears behind.

Palpation, the first point to determine is whether the swelling is passing into the scrotum from the inguinal region e.g. hernia or varicocele or whether it is confined to the scrotum. In the latter case the consistency is determined and if cystic the swelling is caused by a spermatocele (including a cyst of the epididymis) vaginal hydrocele or a recent hæmatocele. The two former conditions being transilluminable. If the swelling is solid and arises in the epididymis the probable cause is tuberculosis if the body of the testicle is affected a gumma or neoplasm is suspected (Fig. 5) while if both the epididymis and body are enlarged the condition is due to epididymo-orchitis. A hæmatocele sometimes occurs insidiously.

and when partially clotted closely simulates a neoplasm, and is often only to be distinguished on exploration



FIG. 5.—Teratoma of the left testicle. On inspection enlarged veins are obvious. Palpation revealed an irregular solid swelling limited to the scrotum. The patient succumbed with pulmonary metastases.

Spermatic Cords should then be palpated and occasionally in cases of tuberculosis "beading" of the vas deferens may be detected due to submucous tubercles in that structure. If the testicular swelling is due to a neoplasm secondary deposits sometimes occur in the lymphatics of the cord and in any case, the thickness of the cord is usually increased by hypertrophy of vessels and cremaster muscle.

General Examination of the patient may reveal other signs of tuberculosis particularly in the prostate, or syphilitic stigmata may be evident e.g. in the mouth or 'tissue paper' scars over the shins. If

malignancy is suspected the lymphatic glands at the level of the first lumbar vertebra are often palpable. Epididymo-orchitis suggests infection of some other part of the genito-urinary tract, e.g. urethritis or cystitis.

The following scheme comprises a summary of scrotal swellings.



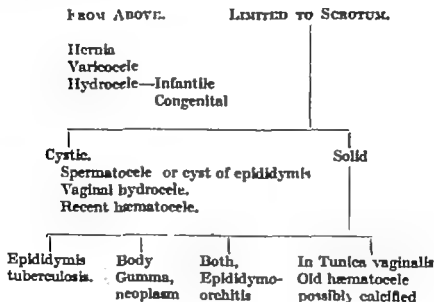

CHAPTER II

ANTISEPTIC AND ASEPTIC

ANTISEPTIC

The *antiseptic* method of treating wounds aims at the destruction of organisms or the prevention of their development in the wound by the use of antiseptics.

Antiseptics are either external which are applied locally, or internal which are absorbed in the blood, and are thus carried to the area of infection.

External antiseptics are employed in order to destroy organisms or prevent their development in a wound or infected cavity. Since the days of Lister's carbolic acid spray a constant search has progressed in order to discover antiseptics which are lethal to organisms and at the same time relatively harmless to the tissues.

The external antiseptics in common use include the following:

Alcohol.—Seventy per cent solution is useful for rinsing the hands after "scrubbing up" whilst 90 per cent solution containing 2 per cent iodine is extensively used for preparing the patient's skin.

Carbolic Acid.—A solution of 1 in 20 is a very strong antiseptic and may be used for cleaning the patient's skin and storing ligatures and drainage tubes after sterilisation. 1 in 60 solution is useful as a hand lotion for the surgeon during operations, for compresses, mouth washes and gargles. *Carbolic acid compresses must never be applied to fingers or toes.* It causes vaso-spasm and gangrene can occur quite painlessly in a few hours.

Mercuric Perochloride.—This is now but seldom

used, as it is irritating to the skin, and corrodes instruments

Mercuric Biniodide—This is used in strengths of 1 in 500 in spirit for the hands and patient's skin or 1 in 4,000 aqueous solution for bladder irrigation

Iodine is an excellent antiseptic and is most commonly employed in the preparation of the skin as a 2 per cent solution in rectified spirit. The skin must be dry and non greasy, a condition which can be produced by the application of ether. Tincture of iodine is also used in the strength of 1 drachm to the pint for irrigating infected cavities and for douching the uterus and vagina

Iodoform.—This was formerly used in the treatment of grossly contaminated conditions and tuberculous lesions

It is contained in B I P paste which consists of 1 part of bismuth 2 of iodoform and sufficient paraffin to make a thin paste. This has been extensively used in the treatment of wounds which are carefully dried and then wiped over with the paste, no excess being left in the wound. By these means, healing by first intention is obtained in a certain number of infected wounds. N.B.—B I P is opaque to X rays

Occasionally an excess of iodoform or B I P is absorbed and produces very variable symptoms and signs, including vomiting and diarrhoea, skin rashes, pigmentation of the gums, headache, rapid pulse, mental depression, etc.

Whitehead's varnish which is sometimes used after operations in the mouth, contains iodoform and Tinct Benzoin Co

Lysol is a coal tar derivative and is also a much used antiseptic in the preparation of knives and needles, which should be immersed in undiluted lysol.

Oryl is a somewhat similar preparation, and is preferable to lysol in that it is less toxic, and is a more powerful antiseptic.

staphylococcus and streptococcus, including streptococcus faecalis.

Systemic administration is either intravenous or intramuscular. Continuous intravenous administration of penicillin in saline maintains a constant blood level, but thrombosis is a common complication. Intramuscular administration is either continuous or intermittent, in the latter case three or four hourly injections are necessary. Penicillin can be administered intramuscularly in the form of oil wax suspension which retards the rate of absorption. In the treatment of meningitis 50 000 units of penicillin are injected intrathecally or intracisternally twice daily in addition to systemic therapy.

Local application of penicillin solution is valuable in many conditions. Thus, some cases of acute empyema subside if pus is aspirated and penicillin (50 000-100 000 units) injected into the pleural cavity once a day. Suppurative arthritis frequently responds to similar treatment. Irrigation with penicillin solution is merely wasteful as penicillin must remain in actual contact with infecting organisms to be effective. Penicillin cream contains 250 units of penicillin per gramme. It is useful in the treatment of superficial burns and wounds.

Penicillin can be combined with sterile sulphathiazole powder which is used prophylactically or applied to infected surfaces by means of an insufflator.

Penicillin lozenges are useful in the treatment of such conditions as stomatitis and tonsillitis. Each lozenge contains 500 units. They are stored in screw cap bottles as penicillin rapidly deteriorates in the presence of moisture.

ASEPTIC

The *aseptic* method consists in the prevention as far as possible of the entry of organisms into the wound their elimination being secured by dry or moist heat.

This is ideal, but the surgeon's and assistants' hands and the patient's skin cannot be sterilised by heat, therefore, although asepsis is employed in the main, antiseptics must be combined with it

Organisms may be conveyed to the wound by the air of the operating room, the surgeon and his assistants, the instruments swabs, towels, bowls trays sutures, ligatures lotions, water, etc., and each of these must be carefully considered if the wound is to be aseptic

1 THE AIR OF THE OPERATING ROOM

This should be as free from dust as possible In some hospitals there is a special system for purifying the air as for example by passing it through water to wash it and then filtering it through asbestos wool The operating theatre is treated with superheated steam before operation Visitors in the theatre should wear clean goloshes, sterile gowns, caps and masks, and should not be permitted to enter or leave during the operation

When an operation is in a private house a room with a good light should be selected, preferably on the same floor as the patient Carpets, rugs, and all small furniture are removed If time permits the floor is scrubbed and ledges etc., are damp-dusted with 1 in 80 carbolic acid Attention is paid to adequate light and heat, but no fire or flame is permissible if ether is to be used If no operating table is available two narrow tables are placed together in the form of a T Small tables hot and cold sterile water a hypodermic syringe, and hot water bottles should be in readiness

2 THE SURGEON AND ASSISTANTS

The Hands.—Nails must be kept short and the surgeon should not operate if he has any wound on his hand or forearms He should be particularly careful to avoid touching any wounds or dirty dressings or doing any rectal or vaginal examinations with un

covered hands. There are many methods of preparing for an operation but the following is satisfactory. The hands and forearms, up to and including the elbows, are thoroughly scrubbed with a sterilised nail brush, soap, and hot water for five minutes, special attention being given to the nails and interdigital spaces. They are then rinsed in running water and well rubbed with a swab which is moistened with 70 per cent alcohol. Rubber gloves are then put on care being taken not to touch the outsides with bare fingers. Gloves can be sterilised by dry heat or boiling. In the latter case the gloves should be put in a perforated metal box, to prevent their floating, and boiled for fifteen minutes in water containing no soda.

One great danger is wearing a glove which has been pricked. In this case sweat containing many bacteria will escape through the hole into the wound. Therefore, if a glove is pricked it should be changed immediately.

After operation gloves are washed, tested for holes, dried, and dusted with French chalk.

The Hair.—Sterilised caps are worn to prevent epithelial debris from dropping into the wound.

The Breath.—Sterilised masks made of four thicknesses of gauze are worn over the mouth and nostrils to filter the breath. Sometimes a layer of cellophane is incorporated between the layers of gauze. But even though they are worn talking should be of a minimum amount and unavoidable coughing and sneezing directed away from the wound. There must be no septic foci in the mouth and nose and those in close proximity to the operation should be free from cold or recent influenza.

II THE SKIN OF THE PATIENT

The simplest and possibly the best way of preparing this is as follows. The operation site is shaved, and then cleaned and dried with ether. In some cases it is

necessary to wash the skin thoroughly before applying the ether. Special attention must be given to depressions such as the umbilicus and folds of skin causing intertrigo.

A 2 per cent solution of iodine in rectified spirit is then freely applied, and the whole covered with a sterile towel which is bandaged in position. Immediately before the operation the site is again painted with the iodine solution. The prepared area of skin should always extend well beyond the proposed field of operation.

By some surgeons, 3 to 5 per cent picric acid in spirit is preferred to iodine, but susceptible patients develop a severe local, or even general, skin rash. Metaphen, although expensive, is an excellent preparation—probably the best.

In an emergency the skin may be prepared by dry shaving the part, applying ether and then iodine solution, no attempt at cleaning being made. After the iodine has dried another application is made and the operation performed. The skin must be dry and non-greasy when iodine is applied, otherwise its power of penetration is greatly lessened.

4 MACKINTOSHES

Mackintoshes are best prepared by thoroughly scrubbing with 1 in 40 carbolic lotion, and after use, are always covered with sterile towels or sheets.

5 TOWELS, GOWNS, SWABS, DRESSINGS, ABDOMINAL PADS

These are placed in tins of which the lids are left open, and sterilized in a suitable autoclave or sterilizer. Steam, under pressure, is the usual method. The boxes are then sealed until required for use.

In emergency, towels can be prepared by soaking in 1 in 20 carbolic lotion for half an hour, and wringing out in 1 in 60 lotion when required for use. Swabs are

made of cotton wool contained in a layer of gauze, or may consist of gauze alone. Dressings and abdominal pads are usually made of gauze. If considerable oozing is to be expected, as after radical amputation of the breast, ganngee pads are valuable.

6 BOWLS, NAIL BRUSHES, TRAYS ETC

These should be boiled for 10 to 15 minutes, but if this be impossible a little methylated spirit may be burnt in the bowls and trays and boiling lysol solution then poured into them.

7 INSTRUMENTS

Instruments are sterilised by boiling for 15 minutes in water containing sodium bicarbonate (5i to Oi). This raises the boiling point, prevents rusting and removes grease.

Most sterilisers are fitted with a tray in which the instruments are removed but if this be absent, they should be lifted out with a pair of sterile forceps. Spencer Wells's, and all forceps that clip should be opened before being put into the steriliser.

Drainage tubes are sterilised by boiling and stored in 1 in 20 carbolic acid lotion.

Knives and Needles are blunted by boiling but can be sterilised conveniently by immersion in 15 to 20 per cent. lysol or osyl solution in rectified spirit for 2½ hours, and when required for use, rinsed in 1 in 60 carbolic acid solution.

When an instrument is urgently wanted it can be sterilised rapidly by immersion in pure carbolic acid for half a minute and washing off the excess in sterile lotion.

After operation instruments are well scrubbed in hot water special care being given to joints and serrations. They are then re-sterilised rinsed in sterile water wiped with methylated spirit and thoroughly dried.

Ligatures and Sutures—Silk, silkworm-gut, horse hair, nylon, linen thread, catgut, and kangaroo tendon are the most generally used ligature and suture materials

They are prepared as follows

Silk is sterilised by winding loosely on reels or rubber tubing and boiling for one hour. It is then stored in absolute alcohol. Before use, it should be washed in sterilised water. It is sold in hanks of fifteen yards, and the most useful sizes are 00 000 0000

Floss silk, commonly used for hernia operations, is similarly sterilised. *Silk and thread should not be wound on glass slides and then boiled, as is commonly done.* Expansion of the glass stretches the material and a sharp edge is apt to fray it. Rubber tubing or spools are quite suitable

Silkworm gut is sterilised by boiling for half an hour. It is kept in 1 in 20 carbolic acid lotion, but should be transferred to 1 in 100 when required for use. It is prepared in five sizes: thick, medium, fine, very fine, extra fine

Horse hair is prepared in the same way as silkworm gut

Linen thread is prepared in the same way as silk

Catgut may be sterilised in several ways, of which the iodine method is the usual

Catgut, wound loosely on a glass winder is immersed in the following solution for 3 days

Iodine	1 part
Pot. Iodide	2 parts
Distilled Water	87
Methylated Spirit	100 "

It is then ready for use and can be stored in a half strength solution of the above or in alcohol. Most surgeons use sterilised catgut in sealed tubes which are themselves sterilised by immersion in methylated

spirit. Catgut is procurable in twelve sizes, six 0 to 0. The finest is useful for ophthalmic work.

Kangaroo-tendon is prepared by the same methods as is catgut.

Of the ligature and suture materials described catgut alone is absorbable and is commonly used for ligatures and buried sutures. It is also employed for circumcision and the suturing of mucous membranes.

Horse hair is a convenient suture for wounds on the face and neck, where it scar should be as invisible as possible. Owing to the fact that silkworm gut and nylon are now made in extra fine sizes they have to some extent replaced horse hair.

Linon thread is useful for purse-string sutures required to bury the stump of the appendix, or to close a perforated ulcer of the stomach. Many surgeons use it for intestinal anastomoses, and for ligatures in clean operations, notably removal of the breast and subtotal thyroidectomy.

Kangaroo tendon is employed for ligating large vessels, such as the innominate artery, whilst it is also very convenient for stitching fasciæ and apposing small bony fragments. Its use in hernia operations has been superseded by floss silk or a fascial graft.

CHAPTER III

PREPARATION OF A PATIENT FOR OPERATION—THE OPERATION—AFTER-TREATMENT

PREPARATION OF A PATIENT FOR OPERATION

In all but emergency cases, it is advisable for the patient to be in hospital or nursing home for at least 24 to 48 hours beforehand. On admission the patient should have a hot bath, or, if this be contraindicated, a blanket bath by the nurse. The mouth should be cleansed, carious teeth should have been extracted or filled in order to diminish the risk of aspiration pneumonia and parotitis. In patients suffering from oral conditions such as carcinoma of the tongue it is well to accustom them to taking food through a feeder with a long delivery tube. Similarly, some degree of post-operative anxiety or even retention is avoided if a male patient accustoms himself to the use of a urine bottle while recumbent. The diet for two days before operation should be light and easily digested, and the stomach should be empty at operation. To ensure this the last meal is given about 5 hours before the anaesthetic, but a cup of tea, glucose or bovril is allowed 2 to 3 hours beforehand.

As it is desirable to have the bowels empty, a mild and accustomed aperient is taken on the previous day. Purgings and enemata (except in rectal cases) are to be avoided as distension and discomfort are thereby encouraged.

In cases of intestinal or pyloric obstruction, or gastric distension from other causes, the stomach should be

washed out just before the anæsthetic is administered, and a Ryle's tube left in position. The bladder should always be emptied, a catheter being passed if necessary. It is usually advisable to avoid operating during the menstrual period, especially for pelvic conditions, as pelvic congestion is thereby increased.

For operations on the rectum, and anal canal, and vagina, it is essential to have the bowels empty. Most surgeons order an enema the night before, and a rectal wash-out on the morning of the operation.

Sterilised food and gastric lavage are ordered by some as a preliminary to all operations on the stomach and duodenum whilst others merely advise lavage, if dilatation of the stomach be present.

See also Preparation of the Skin (page 28), and Pre anæsthetic Preparation (page 309).

Before the operation is commenced everything should be in readiness. This can only be satisfactorily accomplished by good team work. The surgeon, assistants, and the sister in charge of instruments will all have prepared themselves, as described in the chapter on asepsis. Having received premedication in his own room or been anæsthetised in an adjoining room, the patient is transported either on the operating table or on a trolley, and transferred to the table by the 'dirty' assistants or dressers, who, not having sterilised their hands and forearms nor put on necessarily sterile gowns, must on no account touch anything within the operation area. The operation field is exposed and the skin painted with some suitable antiseptic. Sterile towels are then applied and fastened in position by means of towel clips.

All instruments likely to be required, having been sterilised are placed either in a sterile tray containing antiseptic lotion or on a sterile towel on a table near the surgeon. On this table are also the ligatures and sutures.

Swabs and abdominal pads are kept in the tins in which they were sterilised and when required are removed by means of sterile forceps by a "clean" assistant or the house surgeon. It is the duty of the "dirty" assistants to open tins of swabs, pads, and dressings as required, but on no account may they touch the inside of a tin, or anything sterile, which is being used in connection with the operation.

The position of the patient is generally supine, and in operations on the liver and gall bladder a small sand bag is placed beneath the spine unless the operating table is fitted with an adjustable bridge. The *prone* position is required for operations on the back and the vertebral column; a small pillow should be placed under the pelvis and another under the upper chest, so as to facilitate respiration.

The *left or right lateral position* is very useful for operations in the perineal region and on a kidney. The patient lies on his side with the lower arm pulled out behind him and the upper arm supported on an arm rest. The knees and hips are well flexed. A small pillow is placed under the head for comfort and in operations upon the kidney a bridge is useful so as to widen the ilio-costal space (normally two and a half inches).

Trendelenburg's position is employed for pelvic operations and in it the patient lies flat on the back, the pelvis being raised above the head by elevating the foot of the table. By these means the intestines and the abdominal viscera gravitate away from the pelvis allowing a less obstructed view of that part.

For upper abdominal operations it may be desirable to put the patient in a reversed position to that of Trendelenburg and this is accomplished by tilting the table.

For operations on the perineal region the *lithotomy* position may be used and is maintained either by the use of a Clover's crutch, or by adjustable vertical supports, which are fixed to the lower end of the table.

THE OPERATION

The incision should avoid important structures, but at the same time give adequate exposure, whilst on

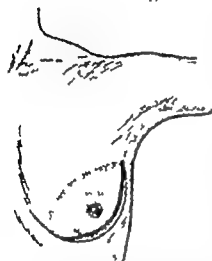

FIG. 6.—Galliard Thomas's incision. The dotted area indicates deep surface of the breast which can be readily exposed.

the face and neck and elsewhere especially in women, the incision, where possible, should be made in a natural skin crease. Examples of this are Kocher's collar incision for goitre, Ferguson's incision for removal of the superior maxilla and Galliard Thomas's incision in the thoraco-mammary fold for removal of swellings in the breast (Fig 6). Generally speaking it should be parallel to

and not across, the large vessels and nerves of the part. The skin is divided cleanly with a sharp knife and the deep fascia exposed by incising the subcutaneous tissues. When the deep fascia has been divided any muscles exposed should be retracted or their fibres separated. In the gridiron incision for appendicectomy the external and internal oblique and transversalis muscles are split in the line of their fibres whilst in the paramedian incision after the anterior rectus sheath has been freely incised vertically the rectus muscle is retracted outwards and the posterior sheath incised in the same line as was the anterior layer. Sometimes it is necessary to divide a muscle across the line of its fibres, and generally no harm results provided that the muscle is carefully sutured. Nerves, especially motor, should be avoided or paralysis of the muscles supplied will

result, and in the abdomen an incisional or inguinal hernia may subsequently develop. It being impossible to sterilise the skin, this should be excluded from the field of operation by gauze pads clipped to the edges of the skin wound by Moynihan's forceps. During the operation, hæmorrhage is arrested by the application of hæmostatic forceps. Small arteries may be occluded by torsion the forceps being given five or six half turns—on no account should they be completely twisted off. Larger arteries require ligation with catgut thread or other suitable material. General oozing is checked by saline irrigation at 120° F or by pressure and parenchymatous oozing by the cautery or diathermy. Deep structures such as the peritoneum, muscles, and aponeuroses should be closed layer by layer continuous catgut sutures being the most generally used. The deep fascia should be stitched separately, or else included in the skin stitch, otherwise a broad ugly scar will ultimately result. In operations on the neck careful co-action of the platysma is obtained by fine catgut sutures. In other situations subcutaneous fat must be approximated, either by sutures which include the deep fascia or by inclusion in the skin sutures otherwise a "dead space" results in which serum and blood collect. The resulting hæmatoma is liable to become infected.

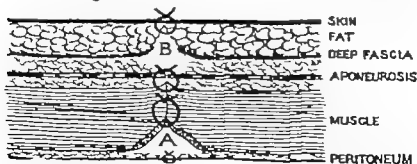

FIG. 7.—Common errors in closing an appendix incision. A and B indicate "dead spaces" in which serum can accumulate owing to inefficient suture of muscle and subcutaneous fat with consequent risk of infection.

THE INCISION

The incision should avoid important structures but at the same time give adequate exposure, whilst on the face and neck and elsewhere especially in women the incision where possible should be made in a natural skin crease. Examples of this are Kocher's



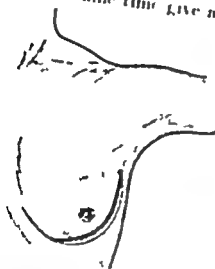

FIG. 6.—Galliard Thomas incision. The dotted area indicates deep surface of the breast which can be readily exposed.

collar incision for goitre, Ferguson's incision for removal of the superior maxilla and Galliard Thomas's incision in the thoraco-mammary fold for removal of swellings in the breast (Fig 6). Generally speaking it should lie parallel to

and not across the large vessels and nerves of the part. The skin is divided cleanly with a sharp knife and the deep fascia exposed by incising the subcutaneous tissues. When the deep fascia has been divided any muscles exposed should be retracted or their fibres separated. In the Gridiron incision for appendicectomy the external and internal oblique and transversalis muscles are split in the line of their fibres whilst in the paramedian incision after the anterior rectus sheath has been freely incised vertically the rectus muscle is retracted outwards and the posterior sheath incised in the same line as was the anterior layer. Sometimes it is necessary to divide a muscle across the line of its fibres, and generally no harm results provided that the muscle is carefully sutured. Nerves, especially motor should be avoided or paralysis of the muscles supplied will

result, and in the abdomen an incisional or inguinal hernia may subsequently develop. It being impossible to sterilise the skin, this should be excluded from the field of operation by gauze pads, clipped to the edges of the skin wound by Moynihan's forceps. During the operation, hæmorrhage is arrested by the application of hæmostatic forceps. Small arteries may be occluded by torsion, the forceps being given five or six half turns—on no account should they be completely twisted off. Larger arteries require ligation with catgut thread, or other suitable material. General oozing is checked by saline irrigation at 120° F. or by pressure and parenchymatous oozing by the cautery or diathermy. Deep structures such as the peritoneum, muscles, and aponeuroses should be closed layer by layer, continuous catgut sutures being the most generally used. The deep fascia should be stitched separately, or else included in the skin stitch; otherwise a broad ugly scar will ultimately result. In operations on the neck, careful coaption of the platysma is obtained by fine catgut sutures. In other situations subcutaneous fat must be approximated, either by sutures which include the deep fascia or by inclusion in the skin sutures, otherwise a "dead space" results in which serum and blood collect. The resulting hæmatoma is liable to become infected.

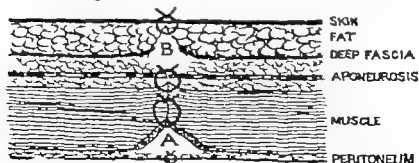

FIG. 7.—Common errors in closing an appendix incision. A and B indicate "dead spaces" in which serum can accumulate owing to inefficient suture of muscle and subcutaneous fat with consequent risk of infection.

suture. The two ends are fastened by collodion or tied to a small roll of gauze. On the fifth day one end is cut short, the other unfastened and pulled upon the suture thus being removed. If catgut is used removal is unnecessary. Fig. 17.

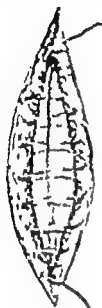

FIG. 12.—Subcuticular suture.

5. *Lambert's suture* is best described by a diagram (Fig. 14) and is extremely valuable in gastrointestinal work as it apposes peritoneal surfaces.

6. *The come back suture* (Fig. 15) is useful in order to approximate subcutaneous fat and skin with a single suture so as to avoid the presence of a dead space in which liquefied fat and serum may accumulate.

7. *Purse string suture* is a continuous Lambert suture and is particularly useful for burying the stump of the appendix or a perforation of the stomach or intestine.

8. *Michel's clips* are used by some surgeons for closing the skin incision but they do not approximate the deep fascia. They consist of metal bands with a little spike at each end and are inserted and removed with special forceps.

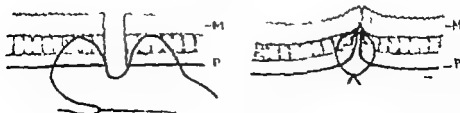

FIG. 14.—Lambert's suture introduced and tied. — M = mucosa, P = peritoneum.

necessary, the tube is removed when no longer required, usually 24 to 48 hours, the wound painted with a suitable antiseptic, and a sterile dressing applied, the further treatment being as just described.

Should a patient, who has an abdominal incision be suffering from a cough the stitches may be retained for 10 to 12 days. For the dressing of an infected wound, the same accuracy of detail with regard to asepsis is necessary. Dressing will be required daily or even more frequently.

In the case of an operation for a deep abscess or ischio rectal fistula, in which the wound has been packed with gauze, redressing will not be necessary for 24 to 48 hours when it may be advisable to give the patient gas or evipan on account of pain caused by the dressing.

Bursting of an Abdominal Wound.—This may occur either before or after removal of the stitches. It is predisposed to by cough infection, and abdominal distension combined with inefficient suturing especially of peritoneum as omentum insinuates itself through the resulting gap. A general anæsthetic is given the exposed coils of gut being covered meanwhile with a sterile towel. The coils are bathed with sterile saline, replaced and the wound closed, if possible, in layers. If this is difficult stout silkworm sutures are inserted through all layers of the abdominal wall, at intervals of half an inch. They are tied in succession when all have been inserted. These cases usually do surprisingly well.

Strapping a Wound.—When a wound tends to gape a sterile dressing is applied and a piece of strapping fixed to the skin on one side, after which it is pulled upon and fixed to the skin on the other side. A very useful method of approximating a gaping wound is the hare lip application of strapping (Fig 16). Two pieces of adhesive plaster are cut as depicted. A and D are applied on either side of the

tied over the gauze dressing, which is thus held in position

If an aseptic wound becomes infected the infection usually manifests itself by a throbbing pain in the wound and a rise of temperature after 36 hours. It must be remembered that during the first 24 to 36 hours, the temperature may be raised about 1 degree as a result of aseptic traumatic fever—but after that period, it should suggest infection and an examination of the wound is necessary. If infection has supervened, the edges of the wound appear red and swollen, whilst pus may be visible in the line of the wound or at the suture holes. A stitch or stitches are removed to relieve tension and allow the escape of pus. This may be all that is necessary, in which case a sterile dressing should be applied and changed sufficiently frequently. In more severe cases hydrogen peroxide (10 vol.) may be used to irrigate the wound, and if considered advisable, drainage by a rubber tube glove drain or moist strip of gauze employed. Some times additional incisions are required for collections of pus not draining freely through the original wound whilst if cellulitis develops, fomentations may be used with advantage or hot saline baths if the wound is situated on an extremity. Chemotherapy or the administration of penicillin may be advisable. When acute inflammation has subsided, the application of ichthylol (10 per cent) in glycerine is one of the best preparations to promote healing by granulation.

(B) Of the Patient.—He is taken back to bed and kept warm—see after treatment of an anæsthetic. When recovered from the anæsthetic, he will be placed in the position necessitated by the condition for which operation was performed e.g. in a Fowler's bed (or some unprovisation) following an operation in which peritonitis might develop. Elderly patients, and those with a tendency to respiratory affections, will be propped up as early as possible.

After severe operations patients are apt to suffer from **shock**, which manifests itself clinically by the following signs.

The patient is conscious pale or livid (which is a combination of pallor and cyanosis), cold and clammy. The pulse is feeble, of low tension, may be slow but is usually rapid. The respiration is shallow, the temperature subnormal the musculature relaxed but the reflexes are present and the pupils equal and react though somewhat sluggishly, to light and accommodation. There is diminution in the amount of urine passed, sometimes amounting to total suppression. Both faeces and urine may be passed involuntarily.

Fall of blood pressure is the most important clinical sign and can be used for measuring the degree of shock. Absence of restlessness helps to distinguish shock from haemorrhage.

Shock is either primary or secondary.

Primary shock is associated with fear and pain. Those who are injured while their minds are engrossed such as soldiers in the heat of battle, are unlikely to suffer from primary shock even though seriously wounded. On the other hand, nervous persons are often severely shocked although their wounds are trivial. Painful wounds such as widespread superficial burns are apt to be associated with severe shock, even in phlegmatic persons.

Secondary shock occurs within two to a few hours after the injury. It is predisposed to by cold exposure starvation loss of body fluids including blood absorption of products from damaged tissues, and toxæmia.

Prophylactic Treatment of Shock in Operations.—

Fear on the patient's part is minimised by encouragement and premedication. He should be kept warm by suitable clothing hot water bottles, or pillows, and the temperature of the operating room should be about 70° to 75°. Prolonged *starvation* before

operation is harmful and should be avoided, especially in children and old people. If the patient has suffered any severe *loss of blood or tissue fluids* by diarrhoea and vomiting, preliminary saline infusions, plasma, or blood transfusion will be helpful.

Blocking of the paths along which the nociceptive impulses pass can be accomplished by injecting the main nerve trunks with 2 per cent novocaine, or using spinal analgesia. Even when nerve blocking is employed, all operative manipulations must be performed as gently as possible, pulling on structures avoided, and incisions never replaced by forcible stretching or tearing.

Resuscitative Treatment of Shock.—This consists in absolute quiet in bed, the foot of which is raised to maintain the cerebral circulation. The patient should be kept warm with blankets and hot water bottles (outside the blankets), but the temperature of the bed should not exceed 100°. Electrically warmed blankets are very useful, provided that excessive heat is not generated.

When the fall of blood pressure is very great, the extremities may be bandaged from the periphery to the trunk. With very few exceptions stimulants should not be given, but intravenous eucortine seems to be of value in some cases. Saline infusion serum or plasma is sometimes required (page 157). Blood transfusion should be reserved for those cases of shock in which the patient is exsanguinated.

Pain is relieved by a suitable dose of omnopon (gr. $\frac{1}{2}$ for an adult) which is adequate in all but really severe cases, and is much superior to morphia, in that it does not derange the alimentary tract or cause mental depression. In some patients nausea, distension, vomiting and constipation are encouraged by even a single dose of morphia, and many an anaesthetist is wrongly blamed for post anaesthetic vomiting which is actually caused by morphia. If the narcotic effect

of omnipon is required without delay, half the usual dose should be injected intravenously. Pain persisting for more than 24 hours after an abdominal operation should be suspected as due to some other cause rather than merely "post-operative". Pain in the legs is sometimes relieved by raising them or placing a pillow beneath the knees, whilst if it results from pressure of the bed-clothes on a wound, the latter should be protected by a suitably arranged cradle. Oxygen inhalation formerly popular, is now known to be of no benefit.

Thirst is controlled by giving the patient plenty of water to drink compatible with the nature of the operation. Rectal salines or tap water (which is absorbed much more rapidly than saline), are valuable as an adjuvant or if swallowing is contraindicated.

Insomnia is treated by relieving the pain causing it. In those cases in which it is present in the absence of severe pain atonal, or grs 30 of potassium bromide (for an adult) given about $\frac{1}{2}$ to $\frac{3}{4}$ of an hour before sleep is required is usually successful.

Retention of Urine not infrequently occurs and is especially prone to follow operations on the rectum, perineum, vagina and pelvis, hernia and varicocele. It is very important for the house surgeon to remember this and make sure that the bladder has been emptied after operation. In the case of pelvic operations e.g. hysterectomy neglect in this respect may cause the peritoneal suture in the floor of the pelvis to give way. A catheter should be avoided if possible. Hot sponges are applied to the hypogastrium and perineum if the position of the wound allows this and changing the patient's position e.g. from on the back to the side. A few words of encouragement sometimes work like a charm. An injection of Moryl or Esmodil (choline preparations) causes vesical contraction and is frequently successful, but these preparations are contraindicated following operations on the alimentary

tary tract, as peristalsis is also stimulated. When these methods fail, a sterile soft rubber catheter is required.

Vomiting after an anæsthetic usually ceases without any special treatment. It is aggravated if the stomach was not empty at the commencement of the anæsthetic, and is sometimes brought on by unnecessary jolting during the moving of the patient from the table to the bed. Subsequent to operations on the mouth, nose, and throat it may result from the swallowing of blood. If it persists for more than a few hours, the patient should be given a drink of half a pint of warm water, containing half a drachm of sodium bicarbonate. This is usually returned in a few minutes, and at the same time washes out the stomach.

Hot coffee, champagne and tincture of iodine (Mii) in water and a mustard leaf on the epigastrium are sometimes successful. More severe cases especially if the vomit contains much bile, necessitate washing out of the stomach. The old fashioned stomach tube is only required in cases of poisoning when the stomach may contain solid food. For gastric lavage a Ryle's small tube causes very little discomfort and can be left in position as long as necessary. After 10 per cent cocaine has been applied by means of a spray the tube is passed either through the nose or mouth. As the tube enters the pharynx sips of water help its passage on into the stomach. The patient can then drink and the stomach is emptied and cleansed by aspiration with a large syringe. The tube is fixed to the cheek with strapping and aspiration or lavage adopted as necessary. The fact that the patient can drink adds to his comfort, even if the fluid is immediately aspirated.

Acute Dilatation of the stomach can follow any operation or even a severe injury and is characterised by intense thirst, huge vomits, a visible and palpable distension of the stomach, and shock and collapse.

gland, which is swollen (Fig. 17). Pain is severe owing to the close investment of the unyielding fascia which envelops the gland. As soon as oedema appears an incision must be made parallel to the facial nerve, and the gland explored with sinus forceps. It is a mistake to await fluctuation as this will only occur when pus has eroded the enveloping fascia by which time extensive necrosis of the gland may have occurred. If untreated, pus commonly escapes through the external auditory meatus. Many threatening cases can be aborted by attention to the mouth, lemon drinks and the application of antiphlogistine. Chewing gum is also useful.

Ileus Paralyticus is treated by different surgeons in different ways. Some advise "masterly inactivity" with at the most the use of the rectal tube or occasional enema. Others advise active measures, which have been described as the "vowel" treatment of the bowel (Harold Dodd). It comprises Aperients, Pneumata, Injections such as (serine and pituitrin), Operation (enterostomy or entero-enterostomy), Undertaker.

Thrombosis and Embolism—Thrombosis generally follows operations on the lower abdomen and usually affects the iliac and femoral veins, most commonly on the left side as the left common iliac vein passes under, and is therefore somewhat compressed by the right common iliac artery. The average interval between the operation and onset of thrombosis is ten days. A slight asymptomatic rise of temperature warns a thoughtful clinician that thrombosis is impending. This is followed by pain in the leg and after a few days swelling and oedema are pronounced.

Treatment is both symptomatic and directed towards the prevention of pulmonary embolism. The leg should be slightly raised on a pillow and immobilised between sand bags for about 4 weeks.

Although this period is not always necessary, it is a safe minimum.

When thrombosis affects a more peripheral vein and rapidly spreads proximally or suppuration occurs the vein should be ligated proximally.

At a later date, periodic elevation and crêpe bandages applied from the foot upwards will be necessary in those cases in which swelling of the extremity persists. Varicose veins may develop subsequently. They are then forming a collateral circulation, and injection is contraindicated.

Pulmonary Embolism may occur, and is predisposed to by dehydration of tissues following vomiting or loss of blood and is particularly likely to follow operations in the pelvis especially if infection follows. These three factors are all associated with prostatectomy, which operation accounts for 17 per cent of post-operative emboli. In its most tragic form a single large embolus becomes lodged in the pulmonary artery causing the patient to start up suddenly in bed and gasp. A hurried request is sometimes made for a bed pan and death usually follows after a few seconds or minutes' urgent distress. If time permits morphia and oxygen are administered. Embolectomy has been attempted and this 'resurrection' operation is occasionally successful.

In the milder form smaller emboli are arrested in the pulmonary arterioles and cause pain and hæmoptysis. A stethoscope usually detects a pleural rub and fine crepitations. Although recurrence often occurs the ultimate prognosis is good. Some local application, e.g. antiphlogistine, is useful to relieve pain, and mild expectorants are given.

Pulmonary Complications — These are (i) bronchitis, (ii) aspiration broncho pneumonia (iii) lobar pneumonia, and (iv) hypostatic pneumonia (v) massive collapse of the lung.

The first is the commonest and usually results from

the administration of cold ether vapour, or "catching cold" during transit from the ward to the operating theatre. The second results from inhalation of vomit, septic material, or blood-clot from the mouth and pharynx. The third is rare and is a typical lobar pneumonia resulting from the same causes as did (1).

The fourth is really a passive congestion due to impairment of the circulation of the bases of the lungs resulting from cardiac insufficiency, and inadequate basal expansion due to diminished diaphragmatic action as a result of upper abdominal operations and abdominal distension or prolonged confinement to bed in old people, e.g. following fracture of the neck of the femur. It is predisposed to by excessive infusion of saline.

Massive collapse of the lung sometimes known as active lobar collapse in order to distinguish it from passive collapse, is due to obstruction of a bronchus by a plug of mucus. It may follow any general anæsthetic and is most common in children and young adults. The heart is displaced towards the affected lung and a radiograph will show opacity of the affected area. Constriction of the lower chest by tight bandages and premedication by morphia and atropine predispose to the condition.

Immediately the condition is recognised the method advocated by Sante should be practised. The patient is laid flat in the dorsal position and gently rolled a dozen or so times from one side to the other. This usually results in expectoration of the obstructing mucus, with immediate relief of symptoms. If the first manipulation is unsuccessful, the process should be repeated every four hours. Bronchoscopic aspiration is used as a last resort. Inhalation of carbon dioxide is contraindicated as the resulting hyperpnœa merely aspirates the plug farther down the bronchus.

CHAPTER IV

WOUNDS

GENERAL CONSIDERATIONS—THORAX—ABDOMEN—HEAD
—HEMATOMATA OF SCALP AND EAR—BLACK EYE—
BURNS—BITES—FOREIGN BODIES—SPORTS INJURIES

When the wound is an aseptic one made by the surgeon healing by first intention should occur. This is brought about by a careful arrest of hæmorrhage, accurate suturing, the application of an antiseptic, and applying an aseptic dressing. If the depths of the wound cannot be obliterated by the pressure of a bandage, e.g. operations on scrotal contents, then drainage is provided.

If the wound is accidental infection may occur.

First-aid Treatment should consist in the arrest of hæmorrhage (see chapter on Hæmorrhage), the removal of any obvious dirt or foreign bodies from the wound, and covering the latter with any improvised and suitable dressing, e.g. a clean handkerchief.

Surgical Treatment.—A careful examination should be made with all aseptic precautions to determine the extent of the injury. As the diagnosis of a nerve lesion will depend on loss of movement and sensation, it is obvious that it must be arrived at before an anæsthetic is administered. Attempts to perform active movements will usually determine the presence of divided tendons.

The skin around the wound is now painted with 2 per cent iodine in rectified spirit, but if this is unobtainable or the skin is very dirty the wound is packed with sterile gauze dipped in an antiseptic.

such as 1 in 500 flavine solution, and the surrounding skin washed, shaved, dried, and defatted with ether, and then washed with some suitable antiseptic. Sterile towels should be placed round the wound and the gauze packing removed. The importance of maintaining careful asepsis and antisepsis cannot be emphasised too strongly. Crushed and damaged tissues should be excised, foreign bodies removed, vessels ligated, nerves and tendons sutured, and, especially in head injuries, careful examination made for fracture of underlying bone.

The next point to decide is the advisability of closing the wound. If it has been possible early to clean up the wound within a few hours of infliction, i.e. before infection is established, and if marked crushing of the tissues is absent, the wound should be insufflated with sulphathiazole powder (grs v to grs xv) and sutured. A drain is inserted for 24 to 48 hours if oozing is expected.

Interrupted sutures will be used so that if infection occurs one or two can be removed as required. If the wound be near a joint the latter should be immobilised by a plaster cast, if a nerve or tendon has been sutured, neighbouring joints may be suitably flexed or extended on splints to relax the sutured structures.

When primary suture of the wound is impossible, it should be insufflated with sulphathiazole powder, packed with vaselined gauze and immobilised as by encasing it in plaster of Paris. If considered necessary a prophylactic course of chemotherapy is prescribed. As in all cases where tetanus *may* develop a suitable dose of antitetanic serum *must* be administered. Prophylactic administration of penicillin is a valuable adjuvant in the prevention of infection.

The question of amputation demands careful consideration. Surgery should be conservative within reason, and it may be difficult to choose the correct

course between extreme conservatism on the one hand and impetuous radicalism on the other. In the former case after many weary months of treatment, the patient may be left with a member which is quite useless or even a grave nuisance, so that amputation becomes essential, whilst in the latter case a patient may lose a part which skill and care could have saved.

The Indications for Amputation after Accidents are

1 When it is necessary to rescue a person from machinery or débris other methods having failed

2 When infection e.g. gas gangrene spreads in spite of treatment

3 When the limb has been so severely damaged that in the surgeon's opinion, it will be useless if saved. The injury may affect nerves muscles bones joints or vessels or any combination of these structures

4 When gangrene is present or inevitable

The following points should also be borne in mind

1 Amputations of the lower extremity are economically less serious than those of the upper extremity

2 Amputation in an elderly patient should be performed earlier than in the young and their recuperative power is impaired

3 In the case of the arm length and mobility are important while in the leg stability and sound weight bearing surface are of more value

Infected Wounds—When treating infected wounds it is necessary to remove foreign bodies provide adequate drainage and apply moist aseptic dressings which are changed frequently. Sometimes it is necessary to irrigate the wound. Rest and the general constitutional treatment of infection must not be omitted.

In small infected wounds often the only treatment required is hypertonic saline or antiseptic baths or boric acid fomentations. In a large suppurating wound with inadequate drainage a general anaesthetic should be given, foreign bodies removed a free and

dependent opening made for the escape of discharges, and any relatively unimportant tissue, likely to obstruct this removed. A rubber drainage-tube or tubes with or without gauze wicks will be inserted, according to the depth of the wound, care being taken to avoid their proximity to important blood vessels.

Irrigation with weak antiseptics such as hydrogen peroxide 5 to 10 volumes, sterile saline, or eusol is useful from time to time to wash away any retained exudate and sloughs. Eusol must be freshly prepared, and not warmed to a temperature higher than 100° F, otherwise its active principle, chlorine, will be driven off. Due consideration is given to the advantages to be gained by the administration of sulphonamide preparations and penicillin.

WOUNDS OF THE THORAX

Non-penetrating—Wounds of this type often produce a severe degree of shock. Hæmoptysis, dyspnoea, hæmothorax, pneumothorax, and surgical emphysema may be present.

Treatment is to combat shock, and the patient is usually most comfortable when propped up in bed.

Sometimes hæmo- and pneumothorax require operative interference (see Fractured Ribs).

Penetrating—If the wound is very small as in a bullet or stab wound the signs and symptoms are similar to those described for non-penetrating wounds and the treatment consists in sterilising the small external wound and then treating expectantly as for a non-penetrating wound.

When the wound is large and gaping, first-aid treatment consists in rapid cleansing of the wound and closing it by means of a copious antiseptic dressing. Permanent treatment requires preliminary screening of the thorax, followed by the administration of an anæsthetic. After the usual aseptic and antiseptic

preparations excision of the wound is performed. This should include crushed and badly damaged skin, subcutis, muscle, loose pieces of or obviously contaminated bone, pleura, or lung. Foreign bodies and blood clot, which tend to collect in the costo-phrenic sinus are removed, and bleeding vessels are ligated. Sulphanilamide powder is insufflated, and chest wall is sutured as adequately as circumstances permit.

When the operation is completed, air is aspirated from the pleural cavity. Should an effusion follow, this may be aspirated, but if infection supervenes drainage will be necessary. When a penetrating wound involves the lower part of the thorax, the possibility of wounds of the diaphragm, liver, spleen, and kidneys must be remembered.

WOUNDS OF THE ABDOMEN

Non-penetrating—These are of importance on account of the possibility of subcutaneous rupture or tear of the liver, spleen, kidney, stomach, mesentery, intestines or bladder. After the accident the patient may suffer from 'peritonism' which consists of shock, abdominal pain and vomiting and it may be impossible to decide whether there is any concomitant visceral rupture. Therefore the patient should be put to bed and the pulse rate taken every quarter of an hour. If he recovers from the shock, he will often experience a period of relief from symptoms but this transitory period is succeeded by the signs and symptoms of internal hæmorrhage (see Hæmorrhage) if the liver, spleen, kidney or large blood vessel is ruptured or those of peritonitis if a hollow viscus is perforated.

If the viscus concerned is the stomach or intestine free gas will occur in the peritoneal cavity and is alleged to diminish the liver dullness. (N.B.—A distended colon will mimic this sign.) An X ray will sometimes disclose a bubble of gas beneath the

diaphragm, and this is a more reliable sign than diminution of liver dullness as demonstrated problematically by percussion. The small bowel suffers injury in one of two ways, either by compression against the sacral promontory, or by avulsion at the duodeno jejunal flexure.

When the injury involves the lower abdomen, the possibility of a ruptured bladder should be considered. A catheter is passed, and according to the amount of urine drawn off and the presence in it of fresh blood the diagnosis of rupture will be made. Sterile lotion may be injected into the bladder and a diminished amount returned if the bladder is ruptured.

The treatment of a ruptured viscus is immediate operation.

Penetrating Wounds.—It is essential to explore thoroughly every penetrating wound of the abdominal wall and carefully examine for a perforation of the peritoneum. If the peritoneum is intact the usual treatment of a wound should be carried out but if perforated the opening should be enlarged to allow a complete examination of the abdominal viscera.

WOUNDS OF JOINTS

Penetrating injuries of joints are suspected by the position of the wound or wounds and confirmed by the escape of oily synovial fluid. In all cases the limb should be immobilised in its optimum position for usefulness until the infection has subsided, in case ankylosis subsequently develops.

A punctured wound of a joint is treated expectantly. The penetrating object e.g. a needle is removed if still present and the puncture is sterilised. The limb is immobilised and a prophylactic sulphonamide preparation or penicillin injections are administered.

A more extensive wound, such as laceration by a nail or foreign body requires an emergency operation.

The wound is excised in layers and partially or completely closed according to circumstances. The limb is then immobilised in the optimum position so that the minimum of disability will ensue in the case of subsequent ankylosis. A prophylactic course of sulphonamide or penicillin is prescribed and if considered advisable, the joint is aspirated once or twice daily, and penicillin (50,000 units) is injected after the fluid is withdrawn.

WOUNDS OF THE ILIAC

The main importance of these depends upon concomitant cerebral injury and the tendency for infection to extend inwards and involve intracranial structures.

Concomitant cerebral injury includes concussion, compression and cerebral irritation.

The clinical picture of **concussion** varies from transient dizziness to prolonged unconsciousness and death. Moderate degrees resemble shock (see Post operative treatment) but the patient may be unconscious, although semi-consciousness from which he can be temporarily aroused, is the usual condition. The pupils are equal and react sluggishly, and the tension of the pulse is diminished. Concussion is followed by reaction, compression or irritation. If unconsciousness lasts more than 24 hours pneumonia is to be feared.

The onset of *reaction* is evidenced by flushing of the face and vomiting, the patient's condition gradually becoming normal, i.e. the temperature and blood pressure rise, and the breathing becomes deeper. At this stage severe headache is a common symptom.

Treatment of Concussion.—The patient is put to bed in a quiet room with one low pillow and dentures are removed. No stimulants are given as intracranial hæmorrhage may be associated with concussion. A purge which encourages dehydration such as calomel

or magnesium sulphate, may be given after the onset of reaction in mild cases. In more severe cases a valuable method consists in the introduction into the rectum, by means of a syringe and rubber tube, of 3 ounces of magnesium sulphate dissolved in 11 ounces of water. The fluid collecting in the rectum is siphoned off when necessary. If severe headache persists lumbar puncture should be performed. If urine is not voided catheterisation is necessary, as a full bladder encourages restlessness. The patient should continue in bed on a light diet, and during this period in which signs of reaction, compression and cerebral irritation must be looked for, he should remain as undisturbed as possible his mental processes being reduced to a minimum. Following severe cases prolonged mental rest is essential due regard being paid to the duration of post traumatic amnesia, the temperament and occupation of the patient.

Compression.—This results, after injury from intracranial hæmorrhage infection and depressed fractures. The increase in pressure may be due to the primary cause in certain cases but in addition the important factor of spreading œdema must be considered. A head injury may be accompanied by a hæmorrhage over the cortex. If this is extensive it will compress the brain sufficiently to produce the characteristic clinical picture but if not, cerebral compression may result in the following way. At first, the hæmatoma accommodates itself by expressing intracranial cerebro-spinal fluids and compressing the adjacent cerebral veins. When the pressure on these is sufficiently great venous congestion is produced which stimulates the cortical area affected so that irritability is the first focal sign. The venous back pressure produces œdema, which further increases the pressure on the veins which in turn causes more œdema, and so a vicious circle of spreading œdema is formed. When the intracranial

pressure equals the arterial blood pressure, cerebral anaemia results, producing paralysis of the cortical area concerned. Therefore a gradually spreading area of irritability is produced, followed by paralysis. If the hemorrhage occurs in the Rolandic area, there may be increased reflexes, rigidity, and twitchings of the limbs on the opposite side of the body followed by paralysis. Bulbar stimulation finally results, with slow, deep breathing, rise of blood pressure, and bradycardia.

Clinical symptoms — Compression is frequently preceded by concussion. Sometimes the latter gradually passes into the former, but there may be a *lucid interval* of some hours between the two. The patient complains of headache, is sleepy, and passes into a state of coma, from which he cannot be roused. The cheeks are flushed, the skin moist, breathing slow and deep becoming stertorous, the pulse is slow, strong and the blood pressure raised. The pupils are unequal, that on the affected side being contracted at first, and later becoming widely dilated and fixed whilst the pupil on the unaffected side passes through the same stages. The muscles on the opposite side to the injury are at first spastic, and later flaccid. As pressure is transmitted through the brain it causes irritation of the Rolandic cells on the opposite side, so the muscles on the side of the injury become spastic, and if further pressure seriously damages the motor cells the corresponding muscles will become flaccid. The temperature on the side of the body opposite to the lesion is usually a little higher than that on the same side.

When the breathing is stertorous the lips and cheeks are puffed in and out with each respiration and eventually it becomes Cheyne Stokes's in type and gradually fails. In these final stages the pulse becomes weak and rapid owing to anaemia of the cardio-vascular centre.

Treatment—In mild cases the treatment should be expectant including quiet and rest in bed and the lowering of the intracranial pressure by rectal magnesium sulphate, intravenous hypertonic saline or glucose, lumbar puncture, or venesection. In more severe cases the question of operation arises. Two injuries which demand exploration are a depressed fracture and middle meningeal hæmorrhage. Care and thought are devoted to discovering the nature and site of the compression so that no suitable case is 'missed'. If localisation is impossible, reliance is placed on general measures and alimentary or intravenous dehydration bearing in mind that premature dehydration encourages intracranial hæmorrhage.

Cerebral Irritation.—This condition which is always preceded by concussion is believed to result from a cerebral contusion.

The patient lies curled up on his side in a position of general flexion with his eyes closed. He can be roused but resents it, uses strong language, and throws himself about. He may pass his excreta in the bed, but occasionally requires catheterising. Often he will take food left at the side of the bed but refuses it even when offered by a sympathetic nurse.

Treatment—Rest and quiet are essential. The patient should be carefully watched, so as to prevent self injury. Diet should be light and nourishing the bowels opened regularly and retention of urine treated by catheterisation. Bromides, or even scopolamine or heroin are sometimes necessary to control restlessness.

As in concussion and the more severe cases of concussion prolonged mental rest afterwards is of the greatest importance if sequelæ are to be avoided or minimised but some degree of mental impairment is common.

Coma.—Common causes of coma are

1 *Cerebral*—apoplexy, epilepsy, concussion, and cerebral compression

2 *Drugs*—alcohol, opium and its derivatives, barbiturates

3 *Constitutional*—diabetes, uræmia.

4 *Exposure* to excessive heat or cold

The features of the more important are as follows

Cerebral hæmorrhage (apoplexy)—The clinical appearance of the patient will be that of compression, but there will be no history of accident, the patient is usually of the plethoric type over 40 years of age with cardiovascular hypertrophy. The condition would not be excluded by the presence of a skull wound as this may have been sustained after the hæmorrhage as the result of a fall. Whenever there is any doubt, the patient should be confined to bed under observation for a few days.

There is often conjugate deviation of the eyes towards the lesion, and albumin is sometimes present in the urine.

The delirium of a cerebral hæmorrhage may be mistaken for alcoholic delirium. If obtainable a history will be helpful, and it is useful to remember that the delirium of a hæmorrhage is quite uncontrollable, and will pass in a few hours into a state of coma, whilst that associated with alcoholic poisoning is generally controllable. The smell of alcohol alone must not be considered conclusive proof of alcoholism as it may have been administered by a friend after the patient was taken ill, or possibly imbibed by the patient before the cerebral catastrophe occurred.

Coma following an epileptic fit—A history of the fit may be obtainable or of epilepsy in the past. The tongue is sometimes bitten and fæces and urine are often passed. Scars on the head or tongue are indicative of previous fits.

Cerebral embolism—The patient is usually a young adult often suffering from mitral stenosis and the

WOUNDS

67

onset is commonly associated with a convulsion of which a history may be obtainable from friends. There is occasionally evidence of emboli in other sites.

Concussion and compression have been described—There will be a history of accident if it was witnessed by anybody, and there will probably be a skull wound bleeding from the ears mouth or nose may be present.

Alcoholism—The breath smells of alcohol the pupils are equal and dilated and an examination of the stomach contents is of great value. If a history is obtainable from a reliable person the diagnosis is much simplified. It is often possible to rouse these patients. The alcoholic content of the urine and blood can be estimated.

Opium poisoning—The pupils are pin point and the odour of opium may be detected in the breath. Washing out the stomach will allow of its contents being examined and is an essential part of the treatment if the drug was taken orally.

Sweating is usually profuse but all other secretions diminished.

Uræmic coma—This is characterised by contracted pupils cardiac hypertrophy and thickened arteries a somewhat sweetish smell of the breath dry mouth and tongue albumin in the urine drawn off by catheter and recurring convulsions. The fundi should be examined for retinitis. Intravenous infusion of isotonic sodium sulphate may tide the patient over the crisis.

Diabetic coma—The patient is generally emaciated the breath smells of acetone the urine (drawn off by catheter) contains sugar acetone aceto acetic and oxybutyric acids and there may be a history of diabetes or treatment by insulin.

HEMATOMATA OF THE SCALP

(a) *Subpericranial*.—This type is limited to one bone generally a parietal, by the firm attachment of

the pericranium at the sutures. It is a common birth injury and appears as a soft fluctuating swelling which in a few days presents a definite margin. The presence of this margin, with the central depression suggests a depressed fracture, and if doubt exists, a radiograph should be obtained. No treatment is necessary, absorption usually taking place in 8 months.

(b) **Subaponeurotic (subepicranial)**.—This hæmatoma limited by the attachments of the epicranium, is sometimes so extensive as to lift up the scalp. As it is frequently accompanied by a fractured skull, radiographic examination should not be omitted.

(c) **Subcutaneous**.—On account of the manner in which the skin is bound down to the epicranium by fibrous strands hæmorrhage is limited, and the hæmatoma necessarily small. No treatment is necessary.

Hæmatoma of the Ear (page 203)

Black Eye.—This is a subcutaneous extravasation of blood into the eyelids and is often accompanied by conjunctival hæmorrhage. It should be treated by the application of cold and a firm bandage over cotton wool for the first 24 to 36 hours after which no further treatment is required.

The importance of the condition is the possibility of its being confounded with a fracture of the orbital plate of the frontal bone. However in 'black eye' the bruising appears immediately after the accident, affects both lids and often the surrounding tissues, whilst the conjunctival hæmorrhage has no particular shape and its posterior limit can be seen. In fracture of the orbital plate of the frontal bone bruising does not appear until after some hours, does not affect the upper lid nor the surrounding tissues (Fig 18). The subconjunctival hæmorrhage is wedge shaped the apex extending forwards to the cornea, whilst the

posterior limit is not visible. Muscular movements may be impaired owing to the extravasated blood in the orbit.

Although hæmatomata as a general rule require cold and pressure only in the first 24 to 36 hours and no further treatment aspiration or an incision for evacuation of the blood followed by pressure, is very useful in cases of large hæmatomata where a rapid recovery is necessary or a good cosmetic result essential. The usual careful aseptic technique must be employed.



FIG. 18.—Fracture of the anterior fossa with effusion of blood into both orbits, which appeared twelve hours after injury.

Evacuation also diminishes the risk of subsequent infection.

SCALDS AND BURNS

Treatment is divided into general and local.

General—In burns of any severity, especially when the patient is a child, severe shock commonly occurs and should receive the usual treatment of rest, warmth and the alleviation of pain by the administration of analgesics. Infusion of saline or plasma is certainly helpful in many cases, especially if the superficial wound is extensive. Blood transfusion is contra-indicated as the unwanted corpuscles merely cause capillary obstruction.

Burns of the first degree — A simple ointment such as boracic or zinc and castor oil is applied or the area is dusted with sulphathiazole powder

Extensive burns of the second or third degree — The treatment of this major surgical emergency is gradually becoming clarified, and three methods now approved are the "closed" dressing the Bunyan bag and repeated saline baths. It is now widely recognized that the application of tannic acid causes degeneration or actual necrosis of liver cells and coagulants discourage the growth of epithelium and so delay healing. Moreover, infection is not abolished by coagulative treatment. For these reasons the tannic acid spray and allied coagulants should be relegated to history.

(1) "*Closed*" treatment — Unless the patient is severely shocked an anæsthetic is administered and the burnt area is cleansed with spirit soap and cotton wool. Dead or severely damaged tissue is removed and blisters are excised. The area is then covered with pieces of vaselined gauze or gauze impregnated with 5 per cent boric acid. Rolls of gauze must not be wound around a limb as if swelling occurs, constriction of the limb and interference with circulation will result. Further layers of sterile gauze are applied and these are covered with a generous quantity of wood wool so that even pressure is obtained when the dressing is enclosed in a firm elastoplast or similar bandage. The pressure of the elastic bandage inhibits swelling and discourages exudation of serum. If the patient is suffering from severe shock débridement can be dispensed with and the dressings as described are applied directly to the burnt surface. As a rule uneventful healing occurs, but scarring is more extensive than in cases where surgical measures can be adopted with safety. A prophylactic course of chemotherapy is usually advisable in order to discourage infection.

The dressing is left undisturbed for from ten to fourteen days, after which progress dressings are reapplied at weekly intervals, under rigid precautions against contamination by all in the vicinity of the patient

(ii) *Bunyan bag*—Severe burns of the extremities, especially in the neighbourhood of joints are frequently treated by means of the Bunyan bag (Fig 19) After cleansing the limb is enclosed in a special silk envelope which is transparent The envelope has inlets and

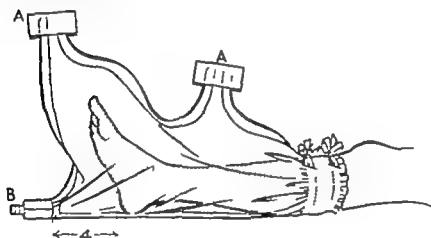

FIG 19—Bunyan bag for burn of leg A indicates inlets for introduction of irrigating solution, and B the outlet for drainage

outlets to enable the lesion to be irrigated with a flow of electrolytic sodium hypochlorite solution—Milton 5 per cent (Fig 19) This irrigation normally takes place twice a day The burn heals rapidly with a minimum of scarring and contractures are prevented by active movement of the parts affected

(iii) *Saline baths*—If the burn is very extensive and especially if on the trunk, the patient may be put in a saline bath at a temperature of 98° to 100° F This combats the shock, and allows the clothes to be soaked off Baths repeated twice daily yield excellent results, and on removal from the bath the patient is

placed on a sterile sheet, the affected surface is dried under a lamp and insufflated with sulphanilamide powder. The burnt area is then covered with vaselined gauze and a saline dressing, which is remoistened two hourly, and removed by soaking in the next bath. Those responsible for treatment should take precautions against infecting the burn by wearing a mask when the area is exposed.

Burns of the external genitalia are conveniently treated by the application of gauze impregnated with a sulphonamide ointment.

During the process of healing care must be taken to prevent contraction or stiffness of joints, and in some cases skin grafting is necessary. A high protein intake is indicated in order to compensate for protein lost by the outpouring of exudates and if necessary the diet is supplemented by infusions of plasma.

BITES

Insect bites are usually inflicted by wasps or bees. If anaphylactic symptoms arise 1 c.c. of 1:1000 adrenalin is urgently required. Bee venom is acid and should be neutralised by the application of soda or ammonia. On the contrary, wasp (and hornet) venom is alkaline, therefore vinegar or lemon juice is indicated.

Bites of animals such as the horse, cat and dog require the usual treatment of wounds. When there is the slightest suspicion of the animal's suffering from rabies, the bite should be freely excised or cauterised with carbolic acid, solid silver nitrate or the cautery. If possible the responsible animal should be kept under observation, or if it is killed Negri bodies may be found in the brain. Prophylactic treatment can only be obtained at a special Institute.

Snake bites should be treated by the immediate application of a tourniquet or constricting band proximal to the bite, after which the wound should be

excised and cauterised or packed with permanganate of potash crystals Strychnine and other stimulants are required for the collapse and an antiserum if available, should be injected

MISCELLANEOUS ACCIDENTS

Foreign Bodies

1 *The œsophagus*—If a food bolus is impacted it should be pushed on into the stomach by an œsophageal bougie When a tooth plate, coin safety pin small toy or piece of bone is lodged in the gullet, it should be localised by radiography as soon as possible, and removed immediately by means of the œsophagoscope

In the case of small fish bones the expanding probang may be employed This instrument is lubricated with a little glycerine introduced closed opened and then extracted

2 *Trachea and bronchi*—Foreign bodies in this situation should be localised by radiography and removed with the aid of bronchoscopy

3 *Larynx*—Generally the patient is black in the face and the condition requires urgent treatment. A finger should be passed into the pharynx and if the foreign body is felt it is hooked up If unsuccessful no time should be wasted but laryngotomy performed or high tracheotomy if the patient be a child The foreign body which is generally fixed in the glottis may now be recovered by inversion of the patient and slapping the back, or by passing a bougie gently up through the wound and so dislodging the foreign body

4 *Nose*—A unilateral blood-stained purulent nasal discharge in a child is practically always due to the presence of a foreign body If a speculum is introduced and reflected light employed it can usually be seen lying in the inferior meatus If syringing through the opposite nostril is unsuccessful it should be removed by means of a hook or bent probe passed

gently into the nose above and then behind the foreign body. A weak alkaline collunarium should be employed for a few days. Occasionally Rouge's operation of incising between the upper lip and jaw and turning up the nose is necessary.

E. Far—Not infrequently, foreign bodies are introduced into the external auditory meatus by children especially if they are solemnly warned that this is a dangerous procedure! Diagnosis is suggested by the history, deafness, tinnitus, vertigo, and sometimes discharge. This is confirmed by inspection through an aural speculum by means of reflected light. Removal can usually be accomplished by syringing along the roof of the meatus. If a prolonged trial is unsuccessful, the child is anaesthetised and the foreign body dislodged with the aid of a blunt hook.

Occasionally if the foreign body is impacted firmly the pinna must first be turned forwards by means of a posterior curved incision.

RUPTURE OF TENDONS

Quadriceps Extensor Tendon.—This tendon is ruptured just above its patellar attachment. At the site of rupture can be felt a gap which is increased by contraction of the muscle. Loss of power of extension is obvious. Treatment consists in open operation and suture.

Long Head of the Biceps.—Generally this is associated with osteo arthritis of the shoulder joint but not always in which case the rupture is usually near the union of muscle belly and tendon. The diagnosis is obvious for when the arm is bent, the swelling formed by the contracted biceps belly is nearer the elbow than usual and much more prominent. When osteo arthritis of the shoulder joint is present, no treatment is of avail as the tendon is thinned and frayed but in other cases open operation may be advised.

Tendo Achillis.—This usually results from sudden severe strain although it occasionally occurs during such mild exercises as dancing when the nature of the injury may not be appreciated. A gap can be palpated at the site of rupture and loss of function may be marked. Treatment is operative but when this is contraindicated or impossible the patient should be confined to bed for three weeks, the knee flexed at a right angle and lying on its outer side on a pillow and the ankle strongly plantar flexed and strapped in that position.

Plantaris Tendon is commonly ruptured during active games such as tennis. Sudden severe pain is experienced and local tenderness can be detected in the calf three or four inches below the knee joint. The calf muscles should be supported firmly with elastoplast and the patient is allowed to use the limb. Recovery ensues in about three weeks.

Supraspinatus Tendon occasionally ruptures especially in middle aged labourers. Also rupture is sometimes associated with dislocation of the shoulder. Unless the supraspinatus muscle holds the head of the humerus firmly in the glenoid cavity the deltoid is unable to abduct the arm and consequently contraction of the deltoid merely causes shrugging of the shoulder instead of abduction. Local tenderness is experienced over the insertion of the muscle. In early cases union will occur if the arm is fixed for 8 weeks in a position of right angled abduction and external rotation, otherwise suture is necessary if the full use of the limb is to be regained.

Mallet or Dropped Finger—This condition is a rupture of the extensor communis digitorum tendon near its insertion into the dorsum of the base of the terminal phalanx, resulting from a blow on the top of the finger. Sometimes the tendon does not give way but a fragment of bone is torn off at the site of insertion.

There is inability to extend the terminal phalanx, which is always flexed

Treatment consists in the application of a "base ball" or thumb splint. A more satisfactory method is to fix the finger at right angled flexion of the proximal interphalangeal joint, with hyper extension of the terminal interphalangeal joint, so that the central slip of the extensor tendon is relaxed. For this purpose the patient is shown how to press the thumb against the finger tip so that the correct position is maintained. A dry tube of plaster is then slipped over



FIG. 20.—The treatment of "mallet finger" (Collins Technique T. J. Smith & Nephew Ltd.)

the finger and the hand dipped in warm water. The wet plaster is then squeezed by the surgeon and the patient assumes the correct position until the plaster dries (Fig. 20). The patient conducts his usual occupation and the plaster is removed in six weeks.

Tennis or Golf Elbow—This is a painful condition which results from several different causes, such as rupture of some of the fibres of the supinator brevis muscle, traumatic fibrositis of the muscles attached to the external condyle and supracondylar

ridge especially the extensor carpi radialis and communis digitorum muscles. These muscles seem to be affected chiefly as a result of back hand play, whilst those attached to the internal condyle are sometimes affected by strong fore hand play and playing with a 'cut.' Tearing of the deep head of the pronator radii teres muscle results from efforts to impart 'top spin' on the ball. Other causes are periostitis at the site of muscular attachment and arthritis of the superior radio ulnar joint. There is usually pain on pressure over the affected spot.

Treatment—The part should be bathed with hot water and massaged after which it should be strapped in the following manner. Two pieces of strapping are cut, each $1\frac{1}{2}$ in wide. With the elbow flexed slightly and the forearm supinated the first band of strapping is placed round the forearm at the junction of the middle and upper thirds. The second piece is then applied so that it slightly overlaps the first. Before it is applied, it should have a semilunar portion removed so that the forearm may be strapped completely without limiting flexion. The process of massage and strapping is repeated daily for a fortnight.

Some cases seem to be due to nipping of the synovial membrane by the orbicular ligament and immediate relief follows manipulation.

More severe cases associated with arthritis and periostitis require the usual treatment of those conditions.

Rider's Strain—This is a tearing of the adductor muscles especially the longus resulting in severe pain on any attempt being made to grip with the knees. Extravasation is variable in amount, but may be very extensive whilst sometimes a small depression corresponding to the tear of the muscle, is seen and felt. Treatment consists in strapping the whole of the thigh from below upwards with adhesive plaster.

CHAPTER V

THE VASCULAR SYSTEM

HÆMORRHAGE

HÆMORRHAGE is either arterial, venous, or capillary. In arterial bleeding the blood escapes in spurts synchronous with the heart beats, unless the cut vessel is at the bottom of a deep wound in which case the latter rapidly fills with bright red blood.

When a vein is divided, the blood flows out in a steady dark red stream, spurring being absent except from the cerebral sinuses when it is synchronous with the pulse, and from the large veins of the neck, when the spurring synchronises with respiration.

Capillary hæmorrhage is typified by general oozing from the surface.

The general signs and symptoms of severe hæmorrhage are

- 1 Increasing pallor, especially affecting mucous membranes
- 2 Pulse—increasingly rapid and compressible
- 3 Steady fall of blood pressure
- 4 Restlessness
- 5 Dry lips and mouth, associated with thirst, which becomes intense
- 6 Air hunger
- 7 Tinnitus
- 8 Failing vision
- 9 Syncope
- 10 Temperature subnormal

Hæmorrhage may be **Internal** or **External**.—In the latter variety the escape of blood can be seen and the diagnosis is obvious, but in the former type the blood

vessel and occurs in such conditions as infected wounds or amputation stumps, peptic or typhoid ulcers, and phthisis. Radium necrosis is occasionally associated with secondary hæmorrhage, which is prone to occur when sloughs separate. Frequently a "warning" escape of bright red blood is noticed. Should this occur in a limb, a tourniquet should be arranged in position so that it can be tightened immediately if necessary. Should hæmorrhage be severe the wound is opened in the hope that the vessel can be ligated. Failing this, the wound is plugged firmly with gauze moistened with turpentine, which is gently removed about 4 days later. A fresh piece of gauze should be at hand, so that it can be inserted speedily if necessary. Recurrent bleeding requires ligation in continuity, and as a last resort the limb must be amputated.

THE TREATMENT OF HÆMORRHAGE

FIRST AID

1 **Direct digital pressure** on the bleeding vessel. This is the quickest method of arrest. The part is rapidly exposed regardless of circumstances and one or two fingers are thrust into the wound so as to compress the bleeding artery preferably against an adjacent bone. In the case of a limb a bystander or assistant can then apply a tourniquet.

2 **Pressure Points.**—For wounds in the scalp the severed artery is compressed against the bony skull. Anatomical pressure points are of little value on account of the rich arterial supply and extensive anastomosis. Classical sites are as follows:

HEAD AND NECK.—The *common carotid artery* is compressed backwards against Chassaignac's tubercle (i.e. the anterior tubercle of the 6th cervical costo-transverse process) which is about $2\frac{1}{2}$ inches above the inner end of the 1st rib and on the level of the cricoid cartilage.

UPPER EXTREMITY.—The *brachial artery* should be compressed in the middle of the arm in an outward and backward direction.

against the humerus. If the wound is too high to allow this the third part of the *axillary artery* may be compressed in a similar manner or if this is impossible the *subclavian artery* is occluded by pressure against the 1st rib in a downward and backward direction by the thumb above the clavicle or by some blunt article such as the handle of a padded door key. *Pulsation* hæmorrhage is dealt with by elevation and bandaging the hand over a door handle bandage cotton reel etc. The circulation in the forearm and hand can also be controlled by placing a pad in the bend of the elbow and flexing the latter over it.

LOWER EXTREMITIES—Hæmorrhage from the *external iliac artery* is controlled by pressure on the lower part of the *abdominal aorta* by the 1st the assistant standing on a chair if necessary so that he may bring sufficient weight to bear without undue fatigue.

The *common femoral artery* is compressed backwards and downwards against the horizontal ramus of the pubes at a point midway between the anterior superior iliac spine and symphysis pubis.

Hæmorrhage below the knee can also be controlled by putting a pad the size of a hen's egg at the back of the knee and fully flexing the joint.

(V.B.—The application of pressure to pressure points does not always stop hæmorrhage completely as the collateral circulation carries a variable quantity of blood past the site of pressure.)

8 Tourniquet.—An *emergency tourniquet* consists of a pad which is placed over the main artery of the limb and held in position by a handkerchief through which a stick or similar object is pushed. As the stick is twisted the handkerchief is tightened. When hæmorrhage ceases the stick is fastened to the limb. Emergency tourniquets should be loosened at half hourly intervals and all tourniquets are applied above the elbow or knee joint. The middle of the arm should be avoided as at this site the radial nerve lies close to the bone. A tourniquet must never be used to control venous hæmorrhage. Direct pressure with a pad and firm bandage is always adequate.

Samway's Anchor Tourniquet—This consists of a rubber tube, to one end of which is attached a metal anchor. The limb is well protected by a folded towel or several thicknesses of cotton wool and the tourniquet then applied tightly round the limb and the end of the tubing hooked round the anchor.

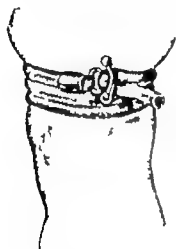

FIG 24.—Samway's chain and anchor tourniquet. (The customary towel is omitted for the sake of clearness.)

Esmarch's Elastic Bandage forms a very adequate tourniquet with little risk of deleterious pressure on nerves, and it is also used to render bloodless a limb to be operated upon. The elastic bandage is applied from below upwards, commencing at the fingers or toes and extending some distance above the operation site. At its upper limit, it is applied as a tourniquet, the bandage being removed except for the last few turns. An Esmarch's bandage can readily be improvised by cutting a suitable strip from the inner tube of a car tyre.

When used to prevent hæmorrhage during an operation, the application of a tourniquet is likely to be followed by much oozing, which can, however, be minimised by tight bandaging over a large dressing before the tourniquet is loosened, e.g. after removal of a cartilage from the knee joint. A sphygmomanometer is a very convenient and safe tourniquet for use during an operation. As the systolic pressure often rises as a result of operative interference, the pre-operative level plus 60 mm. is adequate and higher pressures merely encourage local damage to the tissues.

Venous Hæmorrhage—Any obstruction between the wound and the heart in the form of garters, etc., is removed, the limb is elevated, and a pad applied to the bleeding site, and fixed in position by a bandage which is applied from below upwards and includes all that part of the extremity distal to the wound

CAPILLARY HÆMORRHAGE

The methods of arrest available are heat, cold hæmostatics, styptics and pressure

Heat is applied in the form of hot saline at a temperature of 120°F and is very useful in uterine and bone hæmorrhage. It may also be used in the form of the cautery

Paquelin's thermo-cautery—This apparatus, before the advent of electro-cautery and diathermy, was in common use, but it is now almost obsolete

Galvano-cautery—This is a cautery, the heat of which is produced by the passage of an electric current through a loop of platinum wire in an insulated handle. On the handle is a button by means of which the circuit can be opened or closed.

Although the cautery is very useful in this connection the possibility of secondary hæmorrhage following the separation of sloughs produced by the burn, must be remembered

Diathermy—The coagulating current is useful in controlling bleeding notably from solid viscera such as the liver or pancreas

Cold can be applied in the form of cold water or ice and is useful in nasal, buccal and pharyngeal hæmorrhage

Hæmostatics and Styptics

A hæmostatic acts by causing contraction of divided arterioles while a styptic coagulates blood. The following amongst many others may be used

Adrenalin 1 in 1 000 solution (hæmostatic)

Liquor ferri perchloridi fortis (styptic)

Hamoplastin and serum (hæmostatics)

Wright's styptic, which consists of extract of thymus testis calcium chloride, sodium carbonate, and carbolic acid

Tinctura hamamelidis (hæmostatic)

Snake venom, obtained from the Russell's viper (styptic) A small crystal is dissolved in saline and applied to the bleeding surface It is particularly useful in hæmophilia

Pressure—Cavities may be packed from the bottom with ribbon gauze and a firm dressing applied The packing is removed after 48 hours In amputations the oozing surfaces are apposed and pressure applied in the form of a firm stump bandage.

REACTIONARY HÆMORRHAGE

Reactionary hæmorrhage is treated in the same manner as primary hæmorrhage

SECONDARY HÆMORRHAGE

If a wound of a limb is infected, and there is a possibility of secondary hæmorrhage a tourniquet should be loosely arranged above the wound and attendants and nurses should know how and where to apply it For psychological reasons the patient should be unaware of these preparations The dressing should be light the bandage firm and the part elevated whilst if the patient is having baths a careful watch should be kept as severe hæmorrhage into the bath can take place with no other symptom than a pleasant feeling of languor Should hæmorrhage occur treatment is conducted on the lines suggested (page 84)

THE GENERAL TREATMENT OF HÆMORRHAGE

The patient should be kept quiet and warm, and if the hæmorrhage has been severe the foot of the bed is

raised, to encourage an adequate blood supply to the cerebral centres, and the limbs bandaged from the distal ends to the trunk. If the patient is aware of an impending crisis he should be cheerfully reassured. This is not only humane, but fear or fright causes elevation of the blood pressure and so encourages bleeding.

Morphia is very useful in quieting the patient and preventing a rise of blood pressure and is especially valuable in pulmonary and gastro intestinal hæmorrhage in which surgical treatment may be impracticable.

Stimulants, oxygen, or infusion must not be given until the hæmorrhage has been arrested, except to tide the patient over a crisis pending operation.

Infusion.—The loss of fluid from the body may be replaced by fluid given by the mouth, rectum intravenously and subcutaneously.

1 *Mouth.*—The patient should be allowed to take plenty of fluids, and in many cases this is quite sufficient.

2 *Rectum.*—Saline may be administered continuously or repeatedly.

Continuous rectal saline is conveniently administered by the following method.

A rubber tube or catheter is passed into the bowel for about 6 inches and connected with the delivery tube of the apparatus a useful form of which to keep the saline at the necessary temperature of about 110° F is a Thermos flask, from the bottom of which leads the rubber delivery tube. This is provided with a clamp by which the rate of flow is regulated so that a pint of saline is allowed to flow into the rectum in about 1 to 1½ hours.

Repeated rectal saline injections may be given 4 hourly. If no chloride depletion exists owing to excessive sweating vomiting or other causes *tap water* is absorbed more speedily. The pelvis is raised

on a pillow and a rubber tube or catheter passed into the rectum a funnel is attached to the tube and saline at a temperature of 100°F allowed to run in. In a child of 1 year, 4 oz. may be given 4 hourly and in an adult, about $1\frac{1}{2}$ pints at similar intervals. The rate of flow should be about 1 pint in 20 minutes. If given more quickly, the injection may act as an enema.

Intravenous saline is described in the section on Minor Operations. The fluid may be given through a needle introduced subcutaneously into a vein, but if as sometimes happens after severe hæmorrhage it be impossible to see or feel a vein exposure by an incision will be necessary.

Subcutaneous saline (hypodermoclysis) may be given into the subcutaneous tissue of the abdominal wall, submammary region and thighs. The apparatus required is similar to that for continuous rectal saline administration with the exception that the rubber tube leading from the Thermos flask is connected with two rubber tubes carrying large sized needles. The whole of the apparatus and saline having been sterilised and the skin having been prepared for operation, the needles are pushed into the tissues to be infiltrated (for example, one needle below each breast or into each flank or thigh) and maintained in position by strapping the tubes to the skin. A sterile dressing should surround each needle whilst any resulting swelling from the injection should be lightly massaged.

It is important to see that the tubes and needles are full of fluid at the time of inserting the needles, and this is best ensured by allowing the saline to run from the needles as they are introduced. About one pint is injected in an hour and the saline may be given for many hours provided that a check is kept on fluid intake and out put, so that pulmonary œdema is guarded against.

In more severe cases of hæmorrhage blood trans-

fusion is of much greater value than saline infusion (page 147)

Tooth Socket —Bleeding from a socket after extraction is sometimes very troublesome and should be treated by removal of all clots and firm plugging with sterile ribbon gauze dipped in 1 in 1,000 adrenalin. A thick pad of gauze is then placed in the gap made by the absent tooth and firmly bitten upon by the patient, or a barrel bandage may be applied. Styptics such as Wright's or stypten may be used if necessary, or even the actual cautery.

Hæmophilia —Sometimes the patient is a hæmophile, in which case 10 c.c. of blood, horse serum, or diphtheria antitoxin may be injected subcutaneously and calcium chloride given intramuscularly and by the mouth. Blood transfusion is valuable, and if the bleeding surface is accessible stypten is applied.

The Lip —Bleeding from a cut lip may be very severe but is easily controlled temporarily by compressing the lip between the finger and thumb on each side of the cut. The bleeding point should be ligated and the lip sutured. The first stitch introduced should be a horse hair suture at the junction of skin and mucosa, after which the skin part of the wound should be sutured with horse hair and the ends left long so that they may be pulled upon to evert the lip and allow the mucosa to be sewn with catgut. Whitehead's varnish is applied as a dressing, one thickness of gauze being used on the skin if considered necessary.

The Tongue —Considerable hæmorrhage may accompany wounds of the tongue, and is controlled by pressing downwards and inwards at the side of the tongue with the fingers which at the same time pull the tongue forwards. Generally the bleeding can be permanently arrested by suturing the wound with chromic-gut stitches, which pass deeply into the substance of the tongue. Should the bleeding follow an

operation for excision of the tongue, the latter should be pulled forward in the manner described and a suture (if not already there) passed through the tongue to hold it forward. The bleeding points are seized with Spencer Wells's forceps and ligated or under run with a stitch. Secondary hæmorrhage, which sometimes follows the application of radium may be very persistent and if all other measures fail, the lingual artery must be ligated at its origin from the external carotid i.e. proximal to the dorsal branches to the tongue, or the external carotid artery is ligated.

The Face—Bleeding is often free, but can be controlled by the usual means. Wounds of the face unless very small, should be neatly sutured with horse hair to prevent a broad scar. The stitches are removed on the third or fourth day.

Cut Throat—Most commonly this is met with in attempted suicide. The larynx is involved much more frequently than the great vessels of the neck, because the would be suicide throws his head back just before cutting this rendering the larynx prominent. Also, the incision usually is made in the upper part of the neck where the larynx is superficial and the great vessels deep.

The size of the skin wound is no guide as to the severity of the condition, in that a wound extending almost from ear to ear may only involve skin and subcutis whilst a wound of 2 inches in length can involve trachea and œsophagus.

Cut throat must be treated according to the principles laid down for the treatment of any wounds.

If the air passages are not involved bleeding points should be ligated muscles sutured and the wound closed after insufflation with sulphonamide powder.

If the air passages are involved, the commonest site of injury is the **thyro-hyoid space**, in which case the pharynx is opened. Hæmorrhage may occur from the superior thyroid lingual, and facial vessels and

the hypoglossal and internal laryngeal nerves are sometimes divided, the former injury causing paralysis of the muscles of the tongue on the side affected.

Treatment—Hæmorrhage must be arrested nerves if possible repaired the thyro hyoid membrane carefully sutured and drainage provided in the form of a small tube. In severe cases, in which the thyroid cartilage falls away from the hyoid it may be necessary to suspend the former from the latter by means of strong sutures.

If the trachea is involved the contents of the carotid sheath may be divided as also the thyroid gland recurrent laryngeal nerves, and inferior thyroid veins. Death is apt to occur rapidly from hæmorrhage or suffocation due to the passage of blood into the trachea.

Treatment—This follows along the usual lines. In addition a tracheotomy tube should be introduced through the wound in the trachea and the latter sutured (if necessary) round the tube.

When the thyroid cartilage is divided the usual treatment of a wound is carried out and the mucous membrane of the larynx and the thyroid cartilage carefully sutured. If the wound is contaminated or comes under treatment many hours after infliction a high tracheotomy should be performed.

Important points in the after treatment include flexion of the neck, by suitably arranged pillows and the general treatment of shock and hæmorrhage. A prophylactic course of sulphonamide or penicillin is often prescribed in order to forestall infection. After the immediate danger has passed bronchopneumonia may ensue. Surgical emphysema is uncommon and requires no treatment.

Infection of the wound may occur and is sometimes complicated by œdema of the glottis or mediastinitis. Free drainage must be provided and tracheotomy may be necessitated by glottic œdema.

The Scalp—Hæmorrhage in these cases is usually severe and owing to the attachment of the vessels to the fibrous subcutis, it is usually impossible to apply a ligature. Bleeding is however, always easily controlled by under running the vessel with a stout silk worm suture on a curved needle and tying it tightly.

Punctured Wounds of the Wrist—Not infrequently window-cleaners people who bottle mineral water, and others suffer from wounds of the radial and ulnar arteries at the wrist. These may heal leaving a weak cicatrix in the vessel wall which yields later with the formation of an aneurysm, or the extravasated blood may clot peripherally leaving a cavity communicating with the lumen of the artery a condition described as a false traumatic aneurysm.

Treatment—A tourniquet having been applied the aneurysmal sac is exposed and removed, and the artery is divided and ligated proximally and distally.

Intercostal Arteries.—These lie in grooves along the inferior borders of the ribs their position preventing the simple application of a ligature.

As a temporary means for the arrest of hæmorrhage a piece of aseptic gauze is pushed between the ribs and strips of gauze packed into the pocket formed, until the latter is too big to be withdrawn. When pulled upon it exerts pressure on the bleeding point. If necessary, subperiosteal resection of a piece of rib allows exposure and ligation of the divided artery.

VARICOSE VEINS

Varicose veins commonly give rise to no symptoms or complications. Treatment may be required on account of an associated sensation of weight or fatigue for cosmetic reasons or to control such complications as dermatitis.

Treatment—(i) Palliative (ii) Injection (iii) Simultaneous ligation and injection, (iv) Excision.

Each of these forms of treatment has its indications

and contraindications and sometimes a combination of methods is desirable

(1) *Palliative treatment* is adopted if the predisposing cause is transitory, e.g. pregnancy, or if the deep veins have been occluded by thrombosis. In the latter case, the patient will recall an illness or pregnancy in which the leg became swollen and painful, necessitating immobilisation in bed. Not infrequently some permanent swelling of the limb persists. In such a case the varicose veins are the main channels for the return of blood, so injection or operation is harmful, and certain to be followed by recurrence as other compensatory collateral veins develop.

Palliative treatment consists in avoiding any constriction, such as tight garters, and the application of a crêpe bandage which is applied from below upwards. Porous elastic stockings are useful, but rubber bandages or stockings interfere with the evaporation of perspiration and so predispose to dermatitis.

(2) *Injection*—This method yields good results if valves are competent, a state of affairs which can be ascertained by means of Trendelenburg's test. The patient is recumbent and the leg is elevated so that superficial veins are emptied. The saphenous vein just below the opening is compressed either digitally or by means of a piece of medium sized rubber tubing (Fig 25, 1). The patient stands (Fig 25, 2) and the occlusion is then removed. Rapid filling of varicosities from above downwards indicates valvular incompetency (Fig 25, 3) and combined ligation and injection is necessary. Slow filling of the veins from below indicates that the valves are efficient and injections alone can be carried out with confidence. The protection afforded by the valve at the upper end of the external saphenous vein can be tested in a similar manner by applying pressure over the veins as it dips into the popliteal fossa to join the popliteal vein.

60 mm of mercury. When the veins are prominent, the recumbent position is assumed and the skin over the selected site of injection is cleaned with spirit. The filled syringe is taken, the needle inserted into the vein and a little blood withdrawn, indicating the position of the needle in the lumen of the vein. The sphygmomanometer pressure is released, the vein above the needle is emptied upwards by massage and the injection is made. Small or medium sized veins are injected while the patient is standing, but large veins should be treated by the "empty



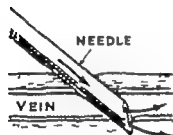

WRONG



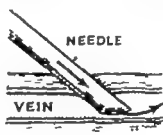

RIGHT

FIG. 26 — A common cause of perivenous injection.

vein' technique. This method permits the maximum concentration of solution to be brought in contact with the intima, and the formation of bulky and knotty clots is avoided. After the needle is withdrawn the puncture is compressed with a swab moistened with spirit, and a strip of elastoplast dressing is applied for a few hours.

The first injection is made at the lowest point in the group and succeeding ones progress from below upwards. The initial dose should not exceed more than 1 c.c. of quinine and urethane solution, lest the patient be unusually susceptible to the substance. Subsequently the amount is increased up to 8 c.c. or more than one injection of a smaller amount at

different points may be given at the same sitting. It is essential that the injection be strictly intravenous. Perivenous extravasation may lead to severe local irritation infection and ulceration. It is sometimes due to the bevel of the needle being partially outside the vein. In all intravenous injections the needle should be introduced so that the bevelled extremity is parallel to the wall of the vein (Fig 20). Should extravasation occur the barrel is detached from the needle refilled with normal saline 2 or 3 c.c. of which is injected into the affected area so as to dilute the solution and minimise the irritating effects. Injections are usually given at weekly intervals.

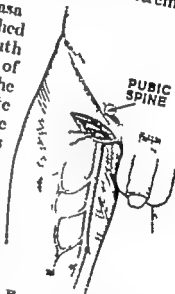

FIG 20—Ligation of the internal saphenous vein as a preliminary to injection.

Ligation-Injection.—Under suitable anaesthesia an oblique incision up to 2 inches in length is made over the saphenous opening the centre of the incision being vertically below the pubic spine (Fig 27). The vein is exposed and the absence or presence of duplication is noted. All tributaries entering the vein are carefully ligated. The vein is then divided between ligatures and it is a wise precaution to ligate doubly the proximal end. There are no valves in the veins between the ligatures and the right auricle so post operative venous congestion e.g. coughing results in a sudden engorgement of the vein at the site of ligation. Serious venous hæmorrhage has followed slipping of a single ligature. Some surgeons prefer transfixion of the vein in order to avoid this complication. The lower ligature is not divided immediately.

as it is useful for exercising traction on the vein and a suitable injection is then introduced into the distal part of the vein. If varices are present in the lower part of the thigh they can be conveniently treated by the introduction of a ureteric catheter through a snick in the wall of the vein. The catheter is insinuated along the lumen and injection is made at the desired level. The ligature on the distal end of the vein is then divided, the wound is closed and an adhesive dressing is applied. No rest in bed is required after the operation, and subsequent further injections are given as necessary. As previously mentioned, ligation of the external saphenous vein is occasionally required. The position of the vein should be previously marked on the skin, either by means of silver nitrate or a suitable dye. A vertical incision is made over the vein, the popliteal fascia is divided and the vessel is ligated close to its entry into the popliteal vein.

(iv) *Excision of veins* is undertaken for the following conditions:

(a) *Varices* — A large single varix or multiple varices are unlikely to respond to injection therapy.

(b) *Massive veins* — These may be as thick as a finger. Even if the "empty vein" technique is used aseptic thrombosis causes considerable discomfort, and some months may elapse before resolution is satisfactory.

(c) *Failure of injection therapy* — Some veins appear to be irresponsive to injection. Recanalisation is apt to occur if treatment is incomplete, or if some degree of valvular incompetency exists, a condition which may be difficult to detect in a fat thigh. However symptoms are often relieved even if recanalisation occurs, owing to thickening of the venous wall by fibrosis.

(d) *Ectasia* — This term is applied to increase in the size of the vein following valvular incompetence. It

differs from varicosity in that the vein is straight and the walls are thick. Ectasia commonly occurs in young athletic males, and even if injection causes temporary improvement, recanalisation is the rule.

VARICOSE ULCERS

Most varicose ulcers heal eventually, if treated by elastic compression of the leg and adequate treatment of the varicosities. The ulcer is cleansed with spirit the skin is shaved if necessary, and an adhesive plaster is applied in a spiral fashion from the root of



FIG. 28.—Carcinoma supervening on a varicose ulcer of twenty years duration.

the toes to just below the knee joint each turn of the bandage overlaps the preceding turn by half to two thirds of its width. The degree of firmness with which the bandage is applied is a matter of experience but if oedema is present a little extra tension is advisable as exudate will absorb as a result of pressure. If tightness is distressing to the patient, a few hours elevation of the leg will relieve the discomfort. The treatment is ambulatory, and the bandage is changed when laxity or foulness of the discharge renders the procedure necessary. If the adhesive plaster causes dermatitis Unna's zinc gelatine paste should be applied and covered with an elastic bandage. Viscopaste bandages are a useful substitute

Even in these enlightened days, some patients, either through neglect or dread of hospitals, ignore even such a condition as a foul and discharging varicose ulcer. In such cases the underlying bone may become involved with resulting periostitis, or eventually carcinomatous changes are apt to supervene on the chronically infected ulcer (Fig 28)

CHAPTER VI

CELLULITIS AND ABSCESS

CELLULITIS is a spreading inflammation of the subcutaneous or other cellular tissues usually due to infection by the streptococcus pyogenes which has gained entrance through a wound sometimes so small as to be invisible.

The incubation period in very acute cases may be 2 or 3 hours whilst in less severe types it is about 2 days.

The symptoms are general manifested by rise of temperature pulse and respiration rate headache, malaise and sometimes a rigor and local, consisting of redness swelling heat and pain surrounding the wound. (Edema is present and the part which at first is brawny may later become soft. The red blush passes gradually into the surrounding tissues and is not sharply limited as is usual in erysipelas. Acute inflammation of the lymphatic glands draining the part is usually present. In the very severe cases which are predisposed to by debility and fasting repeated rigors may occur and if the toxæmia is intense, the patient's temperature may be subnormal.

Treatment.—The general treatment of acute inflammation should be carried out including rest under the best hygienic conditions light nourishing diet aiding the excretion of toxins by the judicious administration of aperients diuretics and diaphoretics. A sulphonamide preparation e.g. sulphadiazine four tablets (2 gm) initially followed by a maintenance dose of two tablets four hourly for three or four days. A copious fluid intake is desirable and if the treatment

is prolonged, or requires repetition, examination of the leucocytes is necessary in order to exclude damage to the white blood cells

Chemotherapy may require the awakening of a sleeping patient. If such is necessary for this or other causes, violent measures such as shaking should be avoided. A patient who awakes with a "start" is mentally and physically irritated and considerable time must elapse before he regains his

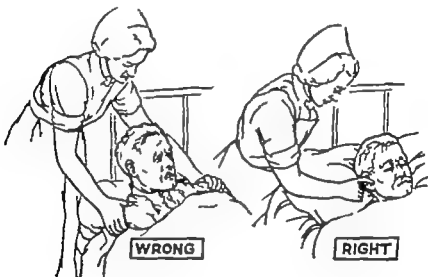

FIG. 20 —Waking a sleeping patient

composure. The ideal method of arousing a sleeping patient is by increasing digital pressure on the tragus as a result of which the patient wakes up quietly and sometimes even with a smile!

If vomiting prevents oral administration some intravenous preparation such as soluseptasine, is prescribed. Penicillin should be administered if the response to chemotherapy is not satisfactory.

Locally hot fomentations, hot baths or Bier's passive hyperemia all have their uses. Incision is harmful until pus forms for premature interference will merely open up paths of infection which the

patient in attempting to obstruct by a leucocytic barrier, and incisions enhance the liability to septiæmia

If diffuse suppuration occurs, multiple deep free incisions are made parallel to the main blood vessels and nerves. This is followed, if the limbs are involved, by hot hypertonic saline baths for limited periods. Prolonged soaking renders the skin sodden and diminishes its vitality.

Cellulitis of the Scalp—Nearly always follows a wound of the scalp and may affect either the subcutaneous or the subaponeurotic tissue the so-called 'danger space'. In the former, the inflammation remains localised and resembles cellulitis affecting other subcutaneous tissues but in the latter, pus forms beneath the aponeurosis being limited by the attachments of the latter and therefore able to extend as far forward as the *superciliary ridges*, backwards to the superior curved line, and laterally to the *zygomata*. It is at these attachments that swelling and oedema are most marked and abscesses usually point rarely the whole scalp actually floats on the pus. There is severe constitutional disturbance. General treatment is instituted and if incisions are necessary they should be parallel to the main vessels sufficiently deep to open up the areolar space beneath the epicranial aponeurosis.

If suppuration occurs, the need for early surgical interference is obvious as necrosis of skull, sinus thrombosis and meningitis are possible sequelæ.

Cellulitis of Orbit—Most commonly this is due to extension of suppuration from ethmoid disease. It may also follow perforating wounds, osteomyelitis, or compound fracture.

The orbital tissues become infiltrated and swollen proptosis results the eye being fixed and painful. Oedema and congestion of the lids and conjunctiva are present (chemosis) together with diplopia and

diminished vision. Corneal ulceration and panophthalmitis may follow, and if suppuration occurs—there is danger of cavernous thrombosis and meningitis. General disturbance is present but variable in degree.

Treatment consists in the immediate application of general measures. If necessary an incision is made

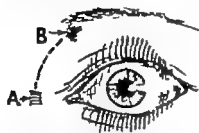

FIG. 80.—Orbital cellulitis secondary to ethmoid disease. The incision lies between B (the trochlea) and A (the tendo-oculi).

over the place of maximum swelling and may be through the conjunctival fornices or lids. When the condition is secondary to ethmoid disease, the incision is made at the supero-internal angle of the orbit through the lid and palpebral fascia between the trochlea of the superior oblique tendon and the tendo-

oculi (internal tarsal ligament) (Fig. 80). A small rubber-glove drain is inserted. Fomentations are then applied. If suppurative panophthalmitis occurs, the globe should be freely opened by a crucial incision. This is safer than enucleation, as the latter entails a greater risk of meningitis.

Cellulitis of Axilla.—This is due either to an infected wound of the upper limb or extension from an axillary lymphadenitis. The axillary tissues become firm and brawny and redness and oedema extend over the chest and back to a variable degree. Pain is severe and aggravated by attempts to abduct the arm. Suppuration tends to spread under the pectoral muscles and may also involve the shoulder joint, causing a suppurative arthritis.

Treatment—If suppuration is suspected an incision is made through the skin of the floor of the axilla parallel to its anterior fold. The deep fascia is incised and sinus forceps are introduced pus being

evacuated. If necessary, the incision is enlarged to ensure free drainage.

Stiffness of the arm is avoided by keeping the arm partly abducted, and passive and active movements are encouraged when the acute inflammation has subsided.

Cellulitis of Neck.—This may follow pharyngeal, tonsillitic, or dental infection osteomyelitis of the mandible, cervical lymphadenitis, inflammation of the submaxillary salivary gland and wounds.

A brawny swelling develops the skin becoming red and oedematous. Pain is severe the head fixed and inability to open the mouth dysphagia, and dyspnoea are common symptoms. Severe general constitutional disturbance is usually present.

(Edema of the larynx and spread of infection beneath the deep cervical fascia to the mediastinum or pericardium are serious complications.)

Treatment—If pus is suspected a suitable exploratory incision is necessary. Pentothal is suitable for most cases.

Tracheotomy instruments must be at hand ready for immediate use. A careful incision is made over the site of greatest swelling and tenderness down to and through the deep fascia. A director or sinus forceps is passed through the opening in varying directions until pus if present is found and the abscess is drained.

When the condition affects the submaxillary region and spreads forwards beneath the chin involving the floor of the mouth and base of the tongue it is known as Ludwig's angina. (Edema of the larynx is especially liable to supervene therefore operative interference is urgently called for.)

ERYSIPELAS

Erysipelas is a spreading inflammation of the skin and subcutaneous tissues due to infection by one of

the streptococcus pyogenes group. The organisms frequently gain entry to the tissues through a small or neglected wound, but in some cases no breach in the skin is discoverable. The general health of the patient is usually below par, and debilitating diseases, the extremes of life, and poor hygiene are prominent predisposing conditions.

Symptoms.—The patient notices that the skin in the vicinity of a scratch or abrasion has become irritable and feels stiff. After a few hours general symptoms of toxæmia supervene which usually increase in severity until the patient is obviously ill or even delirious.

Signs.—If the infection commences in a wound this will exhibit an unhealthy appearance, and from the margins a rose pink rash extends over the adjacent skin. The edge of the rash is definite a feature which is often more easily appreciated with the finger than the eye. The colour of the rash and its definite edge are important points in distinguishing a true erysipelas from cellulitis. As the rash extends vesicles appear, which burst and discharge serum.

Considerable swelling occurs when lax tissues are involved particularly the orbit and the scrotum, which may become as large as a foetal head. The rash gradually fades and for some weeks a brown discoloration of the skin remains due to pigment set free as a result of destruction of red corpuscles. Adenitis invariably accompanies the infection, but suppuration of the glands is unusual.

In some cases the infection wanders about the body perhaps for months (erysipelas migrans).

Treatment.—Erysipelas is a contagious disease and therefore the patient should be isolated or at all events removed from a surgical ward. Care must be taken during dressings to prevent contamination and those who dress the wound must use gloves for their own as well as others safety. Surgeons and

accoucheurs must be particularly careful, as organisms are apt to be conveyed to other patients, even after every precaution, sometimes with tragic results.

General treatment is directed towards improving the health of the patient in every possible way. A suitable diet, mild aperients, adequate ventilation, sulphapyridine, and stimulants all receive due consideration. Anti streptococcal serum is rarely necessary, as most cases respond readily to chemotherapy or penicillin. Collosol manganese injections are useful in recurrent or long-standing cases.

Ichthyol ointment is commonly used as a local application and relieves pain and stiffness. Gauze soaked in a saturated solution of magnesium sulphate is also a very satisfactory dressing.

ABSCESS

An abscess is a localised collection of pus, and is either acute or chronic. The former is most commonly due to the staphylococcus pyogenes but may result from infection by the streptococcus, pneumococcus bacillus coli communis and other organisms. A chronic abscess is usually due to the tubercle bacillus. The signs and symptoms of *acute abscess* are general and local. The former including increased temperature, pulse, and respiration rate, malaise, loss of appetite, and constipation. and the latter redness, swelling, heat, pain and loss of function, according to the position of the abscess.

There is only *one* definite physical sign, on which can be diagnosed the presence of pus and that is fluctuation in two planes it being remembered that fluctuation can normally be obtained across but not in the line of, a muscle.

Other points which help in determining the presence of pus are (a) the pain becomes throbbing in character (b) superficial oedema is marked and increasing (c) the temperature tends to 'swing' (d) leucocytosis

(c) the duration of the condition—if inflammation does not subside in four or five days, pus is probably present

Treatment—The usual general treatment of acute inflammation is carried out

As a general rule pus is evacuated as soon as its presence is diagnosed. There are certain exceptions to this, e.g. hypopyon or pus in the anterior chamber of the eye, and, according to many surgeons, selected cases of appendicular abscess. It must constantly be remembered that the administration of penicillin and chemotherapy can mask the presence of pus which although more or less symptomless, should in most cases be evacuated without undue delay.

The skin of the patient having been prepared in the usual way and rigid asepsis being maintained an adequate incision is made into the abscess, the pus evacuated and a finger introduced, septa being broken down and a multilocular converted into a single cavity. A drainage tube corrugated rubber, or piece of rubber glove drain is inserted.

If the position of an abscess is such that during operation important structures are endangered, e.g. in certain abscesses of the neck, axilla, groin and popliteal space Hilton's method should be employed.

An incision is made through the skin and subcutaneous tissue down to the deep fascia, which is then carefully opened. A grooved director or sinus forceps is passed through the opening in the deep fascia in the direction in which pus is suspected and as soon as the pus escapes the aperture is enlarged. If necessary a finger is introduced and any septa broken down. Suitable drainage is obtained by means of a rubber tube corrugated rubber or a glove drain.

The primary focus may require treatment, e.g. an abscess of the neck is commonly secondary to infection

of the tonsils or teeth in which case tonsillectomy, extraction or filling will be indicated

Abscess of Neck.—This is a very common condition generally occurring in the upper part of the neck. Most frequently the anterior triangle is concerned, the abscesses being *submental* secondary to infection of the chin, lips, gums, and teeth, *submaxillary* secondary to infection of the maxillary and mandibular skin areas teeth, tongue, and gums (frequently the abscess does not originate as a suppurative lymphadenitis but results from extension of an external alveolar abscess) *upper deep cervical* i.e. behind and below the angle of the jaw partly under cover of the sterno mastoid secondary to infection of the tonsils, face ear. Certain members of this group are situated a little higher and are due to infection from the nose and pharynx. Abscesses in the upper part of the posterior triangle are common, being due to infection from the scalp. Pediculi capitis were formerly a common cause.

In dealing with these, Hilton's method is usually applicable

Incisions are made where possible, in the creases of the neck, so that in the anterior triangle they will tend to be horizontal

In the posterior triangle abscesses in the upper third may be opened by horizontal or vertical incisions in the middle third by an incision running downwards and backwards in the line of the external jugular vein and in the lower third by an incision along the posterior border of the sterno-mastoid or horizontally just above the clavicle

Retropharyngeal Abscess.—The acute form is found in children and is due to infection of the retropharyngeal lymphatic glands which drain the naso-pharynx and pharynx. These glands atrophy after the age of 2 years. The diagnosis must always be borne in mind if a small child who has had a cold develops dyspnoea and dysphagia. If an abscess is present examination

in a good light will reveal a red elastic swelling and later, fluctuation Unless promptly opened, death is possible either from œdema of the glottis, asphyxia,

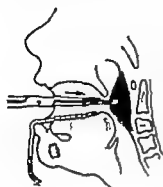

FIG. 31.—Opening a retropharyngeal abscess.

or aspiration pneumonia should the abscess rupture spontaneously The patient should be enveloped in a blanket and placed in the supine position, with the head hanging over the end of the table The mouth is opened with a gag, no anæsthetic being administered The surgeon requires a head lamp and a spatula to depress the tongue The points of a pair of angled sinus forceps are

plunged into the swelling (Fig. 31) and the infant is immediately held up by the legs so that pus runs out of its mouth and nose

Quinsy or Peritonsillar Abscess.—This should be opened at a point on a line between the base of the

uvula and the last upper molar tooth a little nearer the former than the latter It should be remembered that the tonsil is often pushed forwards by the abscess consequently the tonsil is frequently explored instead of the abscess cavity

Two methods may



FIG. 33.—The dotted line indicates the incision for opening a quinsy

FIG. 32.—Opening a quinsy with sinus forceps.

be employed (a) that of pushing in a pair of angled sinus forceps (Fig. 32) or (b) that of incising upwards

and inwards (i.e. in the line of the anterior pillar of the fauces) with a sharp pointed curved bistoury guarded to within a third of an inch of its point (Fig 37) whichever method is used, anaesthesia can be produced by the application of 10 per cent cocaine on a soft brush, several times at intervals of about 2 to 3 minutes. Simus forceps are rather safer than a bistoury and they are pushed backwards and upwards under the base of the uvula towards the upper part of the posterior pillar of the fauces. When pus is found the forceps are opened widely and the patient's head held forwards. Warm gargles are prescribed. The painting of the tonsillar region with liquor ferri perchloridi fortis seems occasionally to abort a peritonsillar inflammation which is threatening to suppurate.

Abscess of Axilla.—An axillary abscess is opened by Hilton's method as described on page 110.

Abscess of Iliao Glands.—Suppuration can occur without obvious enlargement of the inguinal glands, owing to infection having 'jumped' this latter group of glands. Psoas spasm is common and a mass is palpable above Poupart's ligament. The condition has been mistaken for an appendix abscess. Pott's disease and arthritis of the hip joint. When suppuration is suspected the abscess is carefully opened by an extraperitoneal incision above Poupart's ligament.

Abscess of Groin.—There are two common types. One occurs over the inner part of Poupart's ligament, and is a suppurative condition in and around the medial set of the horizontal chain of superficial inguinal glands. It is usually secondary to infection of the external genitalia or anal region. The other is below Poupart's ligament and involves the vertical chain of glands and follows infection of the toes, dorsum and inner side of the foot, front and inner side of the leg and entire thigh. The former is treated by an oblique incision down

wards and inwards, the latter by a vertical incision which gapes when the thigh is flexed, so that drainage is unhampered

Popliteal Abscess — This is not common and when it occurs, is usually secondary to infection of the outer side of the foot, or of the leg. It is opened by Hilton's method through a posterior vertical incision, and although swelling may have been negligible owing to the strong transverse fascia, nearly a pint of pus may be evacuated

Some surgeons advocate an incision on the outer side of the space in front of the biceps tendon

Popliteal aneurysms occasionally occur especially in elderly people. An uncomplicated aneurysm is unlikely to be misdiagnosed but a hæmatoma resulting from slight leakage may become infected. Therefore a popliteal 'abscess' in a patient past middle age must be approached with caution

Prepatellar Suppuration.—This frequently commences as an infective bursitis of the prepatellar bursæ spreading through the wall of the latter and involving the surrounding cellular tissue. Other causes include abrasions and cuts of the overlying skin. A free vertical incision is required although sometimes it is wiser to replace this by two lateral incisions. It is advisable to warn the operator of the possibility of a carelessly made incision involving the joint and causing a suppurative arthritis

In more severe cases, where there is a sympathetic effusion into the joint, the extremity should be slung with the knee slightly flexed in a Thomas's knee splint and extension applied to the leg. The patient's discomfort is thus diminished

Mammary Abscess.—This is most often observed during the first few weeks after parturition and usually results from infection by organisms (generally staphylococci) through a sore nipple. Most cases are due to the unnecessary swabbing of the baby's gums. Small

abrasions are thus caused, which become infected and consequently the child inoculates the mother. Treatment consists in weaning the baby, withdrawal of milk from the opposite side with a breast pump, and evacuation of the pus.

It is probable that some early cases are aborted as a result of chemotherapy, support to the breast and such local applications as antiphlogistine or hot compresses of magnesium sulphate. In any case the scalpel should be withheld until there is some evidence of localisation. In a buxom breast the presence of pus is indicated by localised tenderness, induration of the breast and œdema of the overlying skin. The advent of fluctuation must not be awaited although this may be an early sign if the abscess is near the surface.

When the presence of pus is suspected an anæsthetic is administered and pentothal is ideal. A free incision radiating from the nipple is made over the site of the abscess and is so situated as to secure dependent drainage. A finger is introduced, all pockets and loculi being thrown into one cavity. When all the pus has been evacuated a large rubber drainage tube is secured in position by a silkworm gut suture, and the wound closed around the tube. Through the large tube a smaller one is inserted so as to form a 'two way' tube (Fig 84). The skin is covered with vaseline-smear and the dressings kept in place with a many tailed bandage. This method allows irrigation of the cavity with eusol about 4 ounces being syringed through the small tube every 4 or 6 hours. The dressing requires changing only once or twice each 24 hours. This closed method of drainage is labour-saving and the patient is not disturbed by frequent dressings. The risk of secondary infection is minimised, and cases heal more quickly than if treated by open drainage. The tubes

are shortened after 3 or 4 days, and can usually be removed after a week.

The preceding remarks concerning the treatment of *intramammary abscess* apply in the case of the *submammary* type excepting that this may sometimes be treated by an infero-lateral incision in the thoracomammary groove.

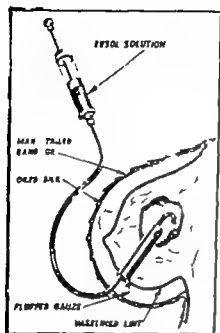

FIG. 34 — The "Closed method of treating a breast abscess. Eusol is injected along the small tube every 4 hours. The overflow runs out of the large tube and is absorbed by the gauze. The layer of vasolined gauze protects the skin from the irritating effect of the fluid.

In the case of *supramammary* suppuration an incision is necessary but the direction is immaterial as the pus is superficial to the breast tissue. Sometimes a *supramammary abscess* is the superficial part of an hourglass-shaped abscess, the deep portion of which forms an *intramammary abscess*. This possibility must always be borne in mind and careful search made for any deep communication.

Alveolar Abscess — An alveolar abscess usually results from a carious tooth infection spreading from the pulp chamber through the foramen at the apex of the fang. Pus forms and may escape between the alveolus and tooth perforate the inner or outer table or pass downwards into the body of the jaw. The typical alveolar abscess forms beneath the external periosteum of the alveolus the pus having pierced the thinner outer table or passed

over its edge. Pain œdema of the face and swelling are generally well marked, constitutional disturbance is variable and may be severe, whilst trismus some times prevents the patient from separating his teeth for more than half an inch. Fluctuation is usually obtainable inside the mouth over the alveolus outside the mouth or both.



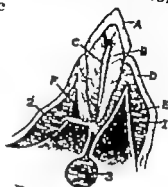

FIG 35—Alveolar abscess

- a = enamel.
- b = dentine.
- c = pulp cavity.
- d = pulp.
- e = inner table of alveolus.
- f = thinner outer table of alveolus.

- 1 = alveolar abscess formed under the periosteum on the inner side of the alveolar process the pus having passed from around the root up between the teeth and inner table over the edge of the latter.
- 2 = external alveolar abscess, in which the pus has pierced the outer table.
- 3 = infection spreading downwards from the tooth into the jaw producing an abscess therein.

Treatment—It is essential to evacuate the pus in order to relieve the condition and prevent the abscess from bursting externally and it is also necessary to treat the cause. Usually this will mean extraction of the tooth, which in many cases is all that is required. Sometimes however the abscess does not appear to drain well and may be pointing inside the mouth at some little distance from the tooth, in which case it should be freely opened. When the abscess is pointing externally and is almost through the skin an external excision is unavoidable. If the condition is not very urgent and there is a possibility of saving the tooth, especially if this is an incisor or canine the abscess should be well opened and the patient transferred to a dental surgeon.

N.B.—Alveolar abscesses should not be fomented as the liability for them to point externally is increased. Warm mouth washes should be prescribed. **Chronic Abscesses** in the great majority of cases are tuberculous in origin but a few are due to the organisms previously mentioned in connection with acute

abscess. The essential difference between them is that tuberculous abscesses have a lining membrane containing giant-celled systems and tubercle bacilli, whilst the "pyogenic" have no such membrane being merely surrounded by granulation or fibrous tissue. It is therefore obvious that in the former, radical treatment should include removal of the lining membrane, whereas in the latter a simple incision is usually all that is required.

The Treatment of a Tuberculous Abscess.—The usual *general* treatment of tuberculosis is carried out and includes fresh air, sunshine or heliotherapy, plenty of good food, cod liver oil and malt combined with tuberculin injections, if considered advisable.

Locally the primary condition must, of course, receive attention, e.g. if the abscess is secondary to tuberculous arthritis of the knee joint, the joint must be moved from the position of greatest ease to that of maximum utility for ankylosis, immobilised in that position by a suitable splint or plaster and interosseous pressure avoided. The abscess itself is treated as follows:

1 It is ignored and if the initial cause yields to treatment absorption will occur. If the abscess enlarges in size so that rupture and consequent secondary infection are threatened, or if it is submucous as in the case of a retropharyngeal abscess then aspiration or evacuation is necessary. The injection of iodoform emulsion may be combined with the aspiration which can be repeated from time to time as may be necessary.

2 It is incised the contents evacuated, all tuberculous granulation tissue gently removed with the sharp spoon and any underlying condition such as a piece of dead bone or glandular debris beneath the deep fascia, dealt with. Haemostasis is effected, a little B.I.P. is rubbed in lightly and the wound sutured, a large dressing being applied firmly. If

the skin overlying the abscess is involved, the affected part may be removed, and if suturing is then impossible the resulting wound is packed with vaselined gauze and covered with an elastic bandage. Tuberculous abscesses should not be allowed to reach this stage.

3 Some abscesses are treated by evacuation and removal of the underlying cause such as a tuberculous gland or part of a rib. The wound is either closed or drained for twenty four hours if oozing renders drainage advisable.

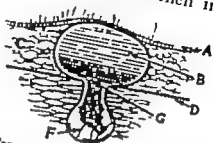

FIG. 36.—Collar-stud abscess.

- a = skin.
- b = pus in superficial portion of abscess.
- c = subcutaneous tissue in which lies the superficial half of the abscess.
- d = the deep fascia.
- e = hole in deep fascia.
- f = gizzards or debris which may be partly calcified.

CARBUNCLE

A carbuncle is due to gangrene of the subcutaneous tissues. It is predisposed to by diabetes debility and alcoholism. General treatment is directed to combating any predisposing cause, and an adequate course of chemotherapy in order to combat infection. Penicillin may be advisable if the causative organisms are sensitive. Sedatives are necessary in order to relieve pain and to provide sleep.

In the early stages local treatment is directed to promoting hyperæmia. Fomentations are inadvisable in that they encourage infection of adjacent hair follicles. Hypertonic saline or a 12 per cent aqueous solution of sodium sulphate is useful in the early stages and if the surrounding skin is protected by some antiseptic preparation, such as ung. hyd. nit. dil. auto-inoculation will be discouraged. Some surgeons endeavour to prevent extension of a carbuncle

by injecting blood around the periphery. Gas and oxygen or pentothal are administered, and 20 c c of blood is withdrawn from the patient into a syringe containing 2 c c of 2 per cent sodium citrate. The blood is injected at various points each injection commencing in the subcutaneous tissue and terminating in the necrotic area. In order to prevent autoinfection a clean needle should be used for each injection. In some cases X ray therapy relieves discomfort and appears to limit spread of infection.

When suppuration has occurred ichthyol (10 per cent) in glycerine or Morison's paste (glycerine 11 parts, desiccated magnesium sulphate 30 parts) are among the best preparations for the promotion of healing.

In some cases when induration is pronounced and pain severe excision of the affected area, under anaesthesia, with a cautery or diathermy knife, gives profound relief and probably limits extension. The resulting cavity is packed with vaseline gauze or flavine emulsion.

Carbuncles of the face and upper lip are extremely dangerous as thrombosis of veins may extend to the cavernous sinus. The patient must be confined to bed and provided with a bowl of hot hypertonic saline so that he can almost continually bathe the affected area. Chemotherapy or penicillin is prescribed and every attention is paid to his general health.

As in the case of infected wounds squeezing is strongly to be deprecated, and the patient should be warned against this common practice. Squeezing may express some pus (which will in any case discharge in due course) but it traumatises adjacent tissues and encourages extension of infection along interstitial planes.

ceding by $\frac{1}{2}$ to $\frac{3}{4}$ (Fig 37) If the circumference of the part is not uniform throughout, the bandage will require to be reversed



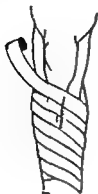

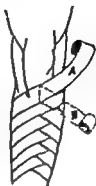

FIG 37.—Simple spiral bandage. FIG 38.—The reverse bandage

2 *The Reverse*—This consists in turning over the bandage as in the diagram (Fig 38) whilst the thumb of the other hand keeps the upper border of the spiral bandage in the correct position After the reverse has been made, the bandage is carried round the limb and another reverse made higher up and in the same line as the first The reverses should lie on the antero-lateral aspect of the limb and be continued as long as the changing calibre of the limb necessitates



FIG 39.—Figure of eight to knee seen from behind.

3 *The Figure of Eight*—This is an excellent method for bandaging joints but can also be used for those parts in which a reversed bandage is indicated It consists of a number of loops applied to the part in the form of a figure of eight the loops being well open A turn or two is made with the bandage below the joint after which it crosses the flexor aspect of the latter and is made to encircle the limb above it this process being repeated as required

4 *The spica*—This is a figure of eight in which the loop round the proximal part is bigger than that round the distal part. It is chiefly used for bandaging the shoulder, groin, thumb and toe. ('Spica' is a Latin word meaning an ear of corn. The individual grains alternate on the ear in a manner which resembles the pattern where the turns of the bandage cross each other.)

Head Bandages

1 *The triangular*—The bandage is laid on the head, so that the base lies along the forehead and the apex hangs down over the back of the neck. The two ends of the base are drawn back tightly round the sides of the head, cross below the external occipital protuberance superficial to the apex, and pass forwards round the sides of the head to be tied in front on the forehead. The apex is now pulled upwards and fixed in position by a safety pin.

2 *Capeline*—This is a double headed bandage which can also be applied to an amputation stump. Two bandages are tied together and the surgeon places the knot below the occiput. He then passes the two heads around the sides of the cranium making them cross below the forehead, then carrying the lower head upwards and forwards in the middle line whilst the upper head is continued round to the occiput where it binds down the other head which is now carried backwards to below the forehead there being fixed again by the encircling bandage. By these means the whole or part of the head can be covered.

3 *The recurrent* bandage for stumps (page 125) may also be used for the head, but the ends of the revers



FIG 40.—Capeline bandages.

must come well down below the occipital protuberance and forehead

4 The *T bandage*, described under Perineum, is very useful for the head, the horizontal limb of the T passing round the forehead and below the occiput, whilst the vertical limb or limbs pass over the scalp

5 The *4 tailed bandage* is described under Fractured Jaw

Spica of Shoulder—The bandage is applied round the upper arm from within outwards, until the axilla is reached, the bandage then passing forwards beneath the axilla, upwards over the anterior fold and shoulder, then round the back of the chest beneath the opposite axilla across the front of the chest

Spica of Thumb—Two or three turns of bandage are applied round the wrist, after which the bandage is passed round the thumb as high as possible, then round the wrist, then the thumb until the part is covered

Figure of Eight for the Elbow-Joint.—The joint is put in the position in which it will be maintained after bandaging, and the bandage is applied to the point of the elbow, one or two turns being made. Gradually increasing loops of a figure-of-eight bandage are now applied round the arm and forearm, the site of crossing being in front of the joint

Spica of Groin—The application of this bandage is rendered much easier by the employment of a pelvic rest, which is placed transversely beneath the sacrum. Two or three turns are taken round the upper part of the thigh (which is a little flexed and abducted) from within outwards

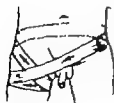

FIG. 41.—Ascending spica of groin

with reverses if necessary after which the bandage is carried outwards along the groin round the back of the false pelvis, across the pubes to reach the upper part of the thigh around which a turn is

taken followed by another round the body. Each succeeding turn is a little higher than the preceding one. It is important to keep the bandage below the level of the iliac crest.

The leg and thigh are bandaged by a combined spiral and reverse, whilst the knee and heel may be conveniently covered by a figure of eight, as described for the elbow joint.

If it is necessary to bandage the whole of the lower extremity, a simple spiral could be applied to the foot with reverses on the dorsum when necessary. It would include the ankle and heel by changing to a figure of eight, would cover the lower part of the leg as a simple spiral, the calf as a reversed figure of eight, the lower thigh as a spiral, the upper thigh as a reversed figure of eight, and the hip as a spica.

Recurrent Bandage for Stumps.—Two turns of bandage are applied firmly to the stump. The bandage is then carried backwards and forwards over the end of the stump the reverses being held in position by the finger and thumb of the other hand. When the stump is covered the reverses are fixed in position by several turns of the bandage round the stump.

The recurrent method may be conveniently employed during the bandaging of a finger or big toe to cover the end.

The Perineum.—Dressings are generally kept on the perineum by a double T bandage of which the horizontal limb is applied round the waist and the vertical passes downwards and forwards over the perineum splits to avoid the scrotum and penis in the male the two ends being tied or pinned to the pelvic band.

The Breast Bandage.—Two turns of bandage are passed round the chest below and away from the affected breast after which it passes up



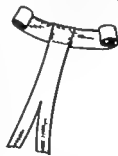

FIG. 42.—Perineal T bandage

wards in front of the breast over the opposite shoulder, across the back to the starting point, then round the chest, the turns being repeated until the breast is covered.



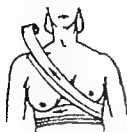

FIG. 43.—Breast bandage

Both breasts can be covered by a simple modification of this bandage. This consists in passing the bandage round the chest, then over one breast the opposite shoulder, round the back of the neck, over the front of the chest across the uncovered breast.

Another useful method is a bandage which passes round the chest and then crosses one breast above the nipple, round the back, the opposite breast above the nipple, the first breast below the nipple, round the back, the second breast below the nipple, and so on.

Many-tailed Bandage—This is particularly useful for abdominal work, and the best pattern consists of a longitudinal piece of flannel to the side of which are sewn pieces of flannel in such a way that when applied round the abdomen or limb, the one above overlaps the one below and pieces of opposite sides overlap each other to the extent of half the circumference of the part. It is applied so that the tails overlap from below upwards.

Unna's Bandage.—This method was formerly the standby in the treatment of varicose ulcers and is still useful if the patient's skin is intolerant of plaster. The limb is cleansed and dried a bandage is applied after which Unna's paste melted by heating in a water bath, is rubbed in another bandage applied and more paste rubbed in. It forms a firm but light support for the leg and if the ulcer requires frequent dressing a window may be made by cutting away the bandage from over the ulcer. The bandage usually requires changing fortnightly. Unna's paste consists of a mixture of gelatin 5 parts zinc oxide 5 parts glycerine 8 parts water 6 parts, boric acid 1 part.

This method has been superseded to a great extent by the use of an adhesive, elastic bandage.

SLINGS

1 The Triangular Sling—A triangular bandage is placed in such a position that the right angle is in the axilla of the affected side and one end of the base (hypotenuse) lies over the opposite shoulder. The forearm is now placed across the chest so that the wrist is at a higher level than the elbow in order to encourage venous drainage. The inferior angle of the triangle is lifted up over the forearm and shoulder of the affected side and tied to the other end of the base. The right angled end is now brought forwards and pinned over the front of the forearm. The forearm may also be slung by a piece of bandage which is fixed to the limb by a clove hitch or it can be suspended by pinning the sleeve to the lapel of the coat.



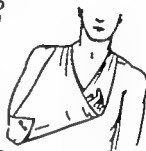

FIG. 44—Triangular sling.

2 Collar and Cuff Sling—This very useful sling consists of a collar preferably made of leather to which is attached a vertical strap which is itself attached to the cuff. The vertical strap is adjustable so that the elbow can be flexed to almost any extent and the position changed from day to day if required. It is extremely useful in the after treatment of fractures round the elbow joint (see Supracondylar Fractures).

KNOTS

The reef knot is the one most widely used by surgeons and generally speaking meets all ordinary requirements. A granny knot should never be used. When it is necessary temporarily to tie a knot which on pulling never slips but gets tighter although it can always be readily loosened the clove hitch should be used.

The *surgeon's knot* is very useful when a ligature is being tied at the bottom of a deep wound or if a suture under tension is being tied.

A *Staffordshire knot* is especially indicated for



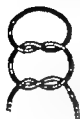

FIG 45
Reef knot



FIG 46
Granny knot



FIG 47 —To complete the clove hitch the second loop is passed in front of the first.



FIG 48.—The surgeon's knot.



FIG 49 —First stage of
Staffordshire knot



FIG 50 —Third stage
merely consists in tying to-
gether a and b.

ligating vascular pedicles. A double threaded pedicle needle is made to transfix the pedicle the needle being withdrawn and the loop passed over the stump. One end of the ligature is slipped through the loop tightened and the two ends then tied.

remain ambulatory is by means of elastoplast or similar adhesive bandages

Boils commonly abort if covered with two or three layers of elastoplast in the early stages, and strapping is a useful adjunct in the treatment of carbuncles



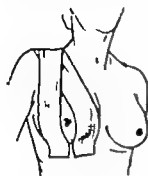

FIG 53.—Strapping applied to support the breast

*Bedsore*s in the early stages, should be protected by a double layer of elastoplast applied with out stretching. The plaster is untouched until loosened by discharge, which may be from one to several days. The sore is then gently swabbed with a mild antiseptic and the plaster reapplied.

By this means granulations are undamaged by frequent dressings, and possibly the retained pus possesses a proteolytic property which liquefies dead tissue.

Warts commonly disappear if covered by strapping. The strapping is removed weekly, and the macerated horny epithelium removed by scraping. The majority of cases are cured after 1 to 3 weeks' treatment.

Approximation of Wounds—Wounds can be approximated by cutting a hole in one piece of elastoplast, and threading a narrower piece through the aperture. This resembles the old fashioned hare lip plaster, and is also useful for the approximation of small, clean cuts.



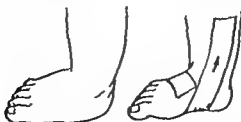

FIG 54.—Correction of early talipes by means of strapping

Deformities, such as hallux valgus and early talipes, after correction can be maintained in position by the appropriate application of strapping

Medicated Plasters—Some plasters are medicated for anodyne (belladonna) counter irritation and other purposes When however counter irritation and pressure are required perhaps the best method consists in strapping applied over strips of lint on which is spread Scott's dressing (ung hydrarg eo)

CHAPTER VIII

HERNIA

NON-OPERATIVE TREATMENT

There are two essential factors in the causation of hernia the first being weakness either congenital or acquired of the abdominal wall, and the second, increased intra-abdominal pressure. The first is treated by operation or relieved by the wearing of a truss the second by treating the cause.

Increase of intra-abdominal pressure results from abdominal distension associated with rickets straining at micturition owing to a stricture or an enlarged prostate straining to defæcate following constipation or a rectal polyp bronchitis, and many other causes. It is of the greatest importance to determine the particular cause or causes and to treat them appropriately.

Inguinal hernia is the commonest type to appear in children. It is best treated by the wearing of a

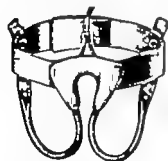

FIG. 55.—Horse-shoe truss.

rubber truss which is of practically the same shape as the steel spring inguinal truss, to be described later. It is worn day and night, and the patient should possess two so that when one is being cleaned the other can be used. A truss is kept on during bathing and it is essential that the hernia is never allowed to 'come down.' When the truss is

being changed a finger or thumb is applied to the inguinal canal.

Another useful truss for babies is the *horse shoe*. It is made of rubber and has a horseshoe-shaped

inflatable pad, held in position by rubber pelvic and perineal bands. It is particularly indicated for double inguinal hernie

If a hernia continues to descend after the end of the second year operative treatment should be advised. If a hernia has not appeared for one year, the truss can be discarded

The life of a rubber truss is about 6 months but will be considerably shorter if ointment and greasy substances are allowed to soil it. Unless some very definite contraindication exists hernie occurring from the age of two years to adult

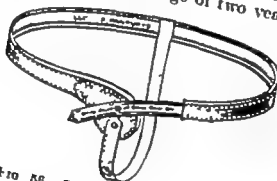

FIG. 56.—Stool-spring inguinal truss.

life are treated by operation. Trusses are unsuitable for children and adolescents also growth of the patient necessitates constant refitting

For adults the best form of truss is a *steel spring* which passes round the body between the trochanter and the iliac crest and presses a pad against the site of hernial protrusion. The spring reaches as far forward as the opposite anterior superior iliac spine and is then continued on as a strap which is fastened to the upper small stud on the pad. The latter is usually made of horse hair and covered with leather or rubber but may be vulcanite wood or filled with fluid. Attached to the truss on the affected side is a perineal band, which passes round the back of

the thigh to the inner side and thence to the lower of the two studs on the pad. It should prevent the latter from slipping upwards, but should not be tight enough to inconvenience the patient. Both the internal ring and the inguinal canal are covered by the pad, which will almost reach, but not press upon, the pubic bone.

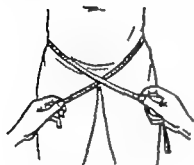

FIG. 57.—Method of measuring patient for truss.

When ordering a truss, the surgeon should measure closely round the pelvis, midway between the iliac crest and the great trochanter, and should inform the instrument maker as to whether the hernia is inguinal or femoral, right or left, bubonocoele or scrotal, direct or indirect, its size

and the patient's age and occupation. If possible it is more satisfactory for the instrument maker himself to measure and fit the patient.

A useful test for deciding if a truss is efficient is to ask the patient to sit on the edge of a chair, with his legs apart and extended, and to cough vigorously. If the hernia does not escape under these conditions, it is obviously well supported.

Rat tailed truss (scrotal truss).—When a rupture (usually scrotal) cannot be kept up by the simple spring truss, the pad is continued downwards in the form of a tail, which is continuous with the perineal band. This is usually successful, but not always; the rupture sometimes escaping from the inner side of the pad in which case a *forked tongue truss* may be necessary. It consists of a rat tailed truss of which the pad is extended across the middle line and fastened to the spring.

Hinged-cup truss (Fig. 58).—This is a special truss for the treatment of a large irreducible scrotal hernia.

downwards somewhat sharply, and the perineal strap is attached to the spring a little in front of the anterior superior iliac spine, more or less encircling the thigh. The pad must be of the correct size and should not press on the pubic spine medially, nor the femoral vein laterally. For a large hernia, the pad may with advantage be prolonged downwards and incorporated in a thigh piece.

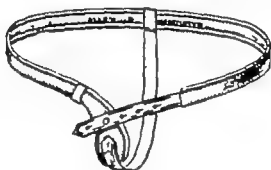

FIG. 59.—Femoral steel-spring truss.

A truss for a femoral hernia is, however, less satisfactory than one for an inguinal hernia, for two reasons.

1 During flexion of the thigh, as when seated the pad tends to be lifted off the sac, whereas in the inguinal type it is more closely apposed.

2 A femoral sac is surrounded by condensed extra peritoneal fat (often erroneously termed a 'lipoma'). This prevents compression of the sac; also it is somewhat sensitive to pressure.

It is generally agreed that a truss is not advisable for a femoral hernia, unless there exists some definite contraindication to operation.

Umbilical Hernia.—*In children.*—The child should be placed on the back, and one end of a piece of strapping $1\frac{1}{2}$ inches broad and 5 inches long is applied to the abdominal wall lateral to and a little below the umbilicus. The hernia is reduced and a penny covered by two thicknesses of lint placed over the navel and

fixed in position by pulling on the piece of strapping and fixing it to the abdominal wall above and on the opposite side of the pad. Another piece of strapping is applied over the pad almost at right angles to the first piece. The strapping is changed every two weeks. A rubber truss, consisting of a rubber pad and encircling rubber band, can also be used for children. If the child attains the age of 2 years and the hernia is still present, operation should be advised.

In older patients—A large pad is applied in front of and somewhat below the hernia and is fastened to a smaller pad over the spine by means of a steel spring and strap which encircle the body midway between the iliac and last rib. The abdominal pad may be conveniently combined with an abdominal belt in fat patients with a sagging abdomen. If irreducible as is commonly the case after middle age operation should be advised in order to forestall incarceration or strangulation.



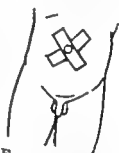

FIG. 60—Strapping an umbilical hernia in a child.

COMPLICATIONS OF A HERNIA

- 1 **Inflammation**—The hernia becomes red and painful but is not tense and no obstructive symptoms follow. The patient is confined to bed and fomentations are applied and the inflammation usually subsides.
- 2 **Irreducibility**—Hernial contents may become adherent to the sac especially if inflammation has previously occurred. Deposition of fat in the contents especially omentum sometimes prevents reduction. Provided there are no contraindications all irreducible herniæ should be operated upon even if a prophylactic support is subsequently necessary as irreducibility is associated with the constant risk of strangulation.

■ **Incarceration**—This term implies interference with the onward passage of feces, but the blood supply is unhampered. It is likely to occur if large bowel containing semi solid feces is present in the sac, and therefore is most commonly a complication of umbilical hernia, owing to the contained transverse colon. The hernia is doughy in consistency, and a slight impulse on coughing is still felt. If untreated it gradually passes into a condition of strangulation.

Copious high enemata are given which, combined with massage of the hernia, result in alteration of the consistency of the feces from putty to mud. The semi-solid mixture can then negotiate the neck of the sac, and symptoms are relieved. It must be remembered that incarceration merges into strangulation, and if doubt exists as to the exact condition operation is imperative.

‡ **Strangulation**.—In this condition the blood supply of the hernial contents is obstructed, and gangrene follows if untreated. The hernia becomes tense, tender and impulse on coughing is lost.

The essential treatment of strangulated hernia is to relieve the constriction as soon as possible and if necessary deal with the contents of the sac according to circumstance. Two lines of treatment are taxis or operation.

Taxis may be used in carefully selected cases and under certain conditions but the following contra indications must be remembered.

1 **Previous Irreducibility**—In these cases the sac cannot be emptied and therefore there can be no guarantee without operation that the strangulation has been relieved.

2 **Length of Time**—Convention has fixed an arbitrary time limit of 6 hours after which taxis should not be attempted owing to risk of gangrene. It must be emphasised however that small herniae which are tightly nipped by the constricting agent

may become gangrenous in four hours, whereas the contents of a large hernia with a wide neck can retain their vitality for much longer than six hours

II *Type of Hernia*—Most surgeons consider that femoral herniæ should never be subjected to taxis, as owing to the comparatively tortuous path of the sac (downwards forwards, and upwards), taxis is only a misnomer for ill-directed pressure

In cases of strangulated umbilical herniæ irreducibility is usually present and hence taxis is inadvisable. Therefore for practical purposes, taxis is only suitable for inguinal herniæ, provided that the strangulation is recent and the hernia previously reducible. If taxis is safely and successfully performed, the following advantages are gained

(i) The case can be reviewed regarding subsequent treatment, i.e. truss or operation

(ii) If an operation is necessary, it can be performed when the patient is properly prepared

(iii) The time and place of the operation can be arranged so as to suit the convenience of all concerned

TAXIS AS APPLIED TO AN INGUINAL HERNIA—

1 The head is raised and the thigh flexed to relax the abdominal muscles the leg should be rotated inwards to relax the external abdominal ring (Fig 61)

2 The contents of the sac which last escaped should be returned first, thus the neck is embraced and supported by the left thumb and fingers while steady pressure is applied to the fundus with the right hand.



FIG 61—Applying taxis in the case of inguinal hernia. Note that the thigh is flexed and internally rotated.

¶ Only moderate steady pressure must be used so that such calamities as "reduction en masse" or rupture of the bowel are impossible. However, reduction into an interstitial loculus is a possibility even when taxis is applied correctly, in which case symptoms persist although the swelling has disappeared.

If taxis attempted on these lines is unsuccessful then preparations should be made for operation, and meanwhile the patient is put to bed with the foot of the bed raised, morphia is given, and a linseed meal poultice or ice bag applied. A very useful method to encourage return of gut in children consists in tying the legs to a framework over the bed so that the buttocks are raised off the bed.

When preparations for operation are completed, it is frequently found that reduction has occurred spontaneously. If however such is not the case and the hernia is still within the time limit of safety taxis is again attempted and often successfully. If taxis still fails an anæsthetic is given and in exceptional circumstances taxis may again be applied, this should only be done if there is a definite contra-indication to operation. This contra-indication may be on general grounds, such as diabetes, tabes or environment or with special reference to the hernia e.g. chronic bronchitis or very large hernial orifices, when recurrence is probable. In other cases operation is performed so that the contents of the sac may be scrutinised and the radical cure of the hernia attempted.

Although taxis applied under the above principles is reasonably safe, yet the modern tendency which is strongly recommended is to operate immediately in all cases provided adequate facilities are available and the condition of the patient is suitable.

OPERATIVE TREATMENT OF HERNIA Inguinal Hernia

If operative treatment is advisable an incision is made half an inch above and parallel to Poupart's ligament from the internal abdominal ring to above the pubic spine. The skin and fasciæ are divided including the superficial epigastric, and usually the superficial external pudic arteries. The external oblique aponeurosis is split in the line of the fibres and the intercolumnar fibres divided exposing the spermatic cord lying in the inguinal canal. The cord is raised from its bed and the sac identified by its whitish colour. It is separated from the cord opened, and any contents freed and returned to the abdomen unless omentum is present and has numerous adherent fringes in which case it is often easier to ligate and divide the omentum at the neck of the sac. If the sac is empty a probe must be passed through the neck into the abdominal cavity in order to distinguish it from a loculus. The sac is then separated up to its neck, which is recognised by the encircling collar of yellow extraperitoneal fat also in old-standing cases a constriction exists at this point. The neck is transfixed with chromic catgut and the sac removed. The internal oblique and conjoint tendon are now sutured to Poupart's ligament either in front of or behind the cord. Floss silk is excellent for this purpose but if the muscles are in poor condition some surgeons prefer a fascial graft. Sulphanilamide powder is dusted into the wound and the external oblique and skin are closed in layers. A firm spica bandage is applied, and the patient should remain in bed for 3 weeks and no vigorous work undertaken for 3 months. During convalescence sea voyages are forbidden as vomiting is particularly dangerous.

STRANGULATED INGUINAL HERNIA

The sac having been exposed and opened, it is slit up to the neck. In adults the constricting agent is the thickened neck of the sac. A hernia director is passed through the sac, which is divided in an upward and inward direction, so that, whether the hernia is direct or indirect the incision is parallel to the deep epigastric artery. Contents of the sac are withdrawn and treated according to circumstances. Thus, if viability is assured the bowel is returned. Should small intestine be gangrenous resection and anastomosis is usually performed, but if large gut is gangrenous resection and drainage of both ends by means of a Paul's tube is essential. The continuity of the bowel is restored when the patient has recovered from the obstruction. The sac is removed and radical cure completed as described. In children the constriction is sometimes caused by the pillars of the external abdominal ring which are relaxed when the intercolumnar fibres are divided.

Femoral Hernia

Differential Diagnosis

(i) *Inguinal Hernia*.—The neck of the femoral hernia lies below and to the outer side of the pubic spine whereas that of an inguinal hernia is above and internal to that prominence. If a large femoral hernia has turned up in front of Poupart's ligament distinction may be difficult.

(ii) *Psoas Abscess*.—This yields an impulse on coughing, but the abscess can also be palpated above Poupart's ligament, and other signs of tuberculosis of the spine are present.

(iii) *Saphenous Varix*.—On coughing a thrill can be detected, as distinct from an impulse. Other varicosities are usually present.

(iv) *Other Swellings*.—An enlarged gland a lipoma,

an enlarged psoas bursa, etc may resemble a femoral hernia but characteristic features usually serve to diagnose the condition

Operation.—In uncomplicated cases the method advocated by Lockwood is satisfactory. A vertical incision may be made over the swelling but an oblique one superimposed over Poupart's ligament gives similar exposure, heals more readily and lies in a natural crease. The fasciæ covering the sac are divided and the sac is opened. The contents are dealt with and the sac freed to the neck, which is transfixed and ligated. The canal is obliterated by suturing Poupart's ligament to the fascia over the pectineus muscle. Care must be taken that undue pressure is not exerted on the common femoral vein, which might result in cedema of the leg

STRANGULATED FEMORAL HERNIA

The operation must be planned so that exposure of the hernia is adequate and access may be gained to the peritoneal cavity in case resection or drainage of the gut is necessary which procedures cannot be satisfactorily performed below Poupart's ligament. An incision is made over the inner half of Poupart's ligament and the skin and fasciæ are retracted downwards to expose the sac. This is opened and cleared up to the neck. The constricting agent is Gimbernat's ligament which is divided by passing a hernia director without the sac on its inner aspect, i.e. between the neck of the sac and Gimbernat's ligament. Two or three nicks are made in the ligament or in many cases the outer part can be avulsed from its attachment by firm digital pressure after which the contents of the sac can be readily with drawn. If suitable for return hernial contents are reduced, and sac is transfixed ligated and removed radical cure being achieved by suturing Poupart's

STRANGULATED INGUINAL HERNIA

The sac having been exposed and opened, it is slit up to the neck. In adults the constricting agent is the thickened neck of the sac. A hernia director is passed through the sac, which is divided in an upward and inward direction, so that whether the hernia is direct or indirect the incision is parallel to the deep epigastric artery. Contents of the sac are withdrawn and treated according to circumstances. Thus if viability is assured the bowel is returned. Should small intestine be gangrenous resection and anastomosis is usually performed but if large gut is gangrenous resection and drainage of both ends by means of a Paul's tube is essential. The continuity of the bowel is restored when the patient has recovered from the obstruction. The sac is removed and radical cure completed as described. In children the constriction is sometimes caused by the pillars of the external abdominal ring which are relaxed when the intercolumnar fibres are divided.

Femoral Hernia

Differential Diagnosis

(i) *Inguinal Hernia*—The neck of the femoral hernia lies below and to the outer side of the pubic spine whereas that of an inguinal hernia is above and internal to that prominence. If a large femoral hernia has turned up in front of Poupart's ligament distinction may be difficult.

(ii) *Psoas Abscess*—This yields an impulse on coughing, but the abscess can also be palpated above Poupart's ligament and other signs of tuberculosis of the spine are present.

(iii) *Saphenous Varix*.—On coughing a thrill can be detected as distinct from an impulse. Other varicosities are usually present.

(iv) *Other Swellings*—An enlarged gland, a lipoma,

an enlarged psoas bursa, etc., may resemble a femoral hernia but characteristic features usually serve to diagnose the condition

Operation—In uncomplicated cases the method advocated by Lockwood is satisfactory. A vertical incision may be made over the swelling, but an oblique one superimposed over Poupart's ligament gives similar exposure, heals more readily, and lies in a natural crease. The fasciæ covering the sac are divided and the sac is opened. The contents are dealt with and the sac freed to the neck which is transfixed and ligated. The canal is obliterated by suturing Poupart's ligament to the fasciæ over the pectineus muscle. Care must be taken that undue pressure is not exerted on the common femoral vein, which might result in œdema of the leg.

STRANGULATED FEMORAL HERNIA

The operation must be planned so that exposure of the hernia is adequate and access may be gained to the peritoneal cavity in case resection or drainage of gut is necessary which procedures cannot be satisfactorily performed below Poupart's ligament. An incision is made over the inner half of Poupart's ligament and the skin and fasciæ are retracted downwards to expose the sac. This is opened and cleared up to the neck. The constricting agent is Gimbernat's ligament, which is divided by passing a hernia director without the sac on its inner aspect, i.e. between the neck of the sac and Gimbernat's ligament. Two or three nicks are made in the ligament or in many cases the outer part can be avulsed from its attachment by firm digital pressure, after which the contents of the sac can be readily withdrawn. If suitable for return, hernial contents are

ligament to the fascia over the pectineus, as already described (Lockwood)

If gangrenous bowel is present, so that resection or drainage of bowel is necessary the method advocated by Lotheisen is advisable. The gangrenous loop of bowel is wrapped in gauze and left on the groin. The skin is then retracted upwards and the external oblique divided, exposing the inguinal canal. The arching fibres of the internal oblique and conjoined tendon are retracted upwards and the transversalis fascia and peritoneum divided above Poupart's ligament. The peritoneal cavity is carefully packed off and the gangrenous loop is gently withdrawn along the crural canal and brought out on the abdominal wall. Drainage or anastomosis is performed as required. Forceps are then passed from above under Poupart's ligament, the fundus of the sac is grasped and the sac withdrawn along the crural canal, brought out above Poupart's ligament and ligated. The incision through the peritoneum is closed and radical cure achieved by suturing the conjoined tendon to Cooper's ligament i.e. the fascia covering the pectineus muscle at its origin from the ilio pectineal line. The aponeurosis of the external oblique is sutured and the wound closed.

Umbilical Hernia

Operation is performed by Mayo's method, the surrounding skin and fat being excised through a transverse elliptical incision. The sac is opened at the neck, the contents are removed and returned, and radical cure performed as described in connection with strangulated umbilical hernia.

STRANGULATED UMBILICAL HERNIA

A transverse elliptical incision is made above and below the sac, of sufficient length to allow subsequent

suture without tension, tissue forceps are applied to the fundus of the enclosed mass in order to steady it and allow traction in required directions. The incision is deepened until the rectus aponeurosis is reached, when subcutaneous fat is dissected up from the aponeurosis to the neck of the sac (Fig 62). The sac is drawn upwards and the lower half of the neck of the sac is then divided and extended by a short incision through the linea alba and the peritoneum on either side. The upper half of the neck of the sac is now utilised as a hinge, so that the sac is everted and drawn

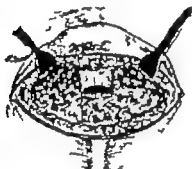

FIG 62.



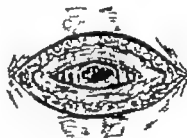

FIG 63.

upwards over the contents, thus exposes the strangulated structures at the neck of the sac, which are then examined and dealt with as is most expedient. The sac, with the ellipse of skin and subcutaneous tissue, is then removed (Fig 63). The peritoneum is adherent to the back of the rectus sheath, and the elliptical gap is closed by the method suggested by Mayo. Mattress sutures are introduced to draw the upper portion of rectus aponeurosis and peritoneum underneath the lower (Fig 64). The free upper border is then stitched down to the linea alba by interrupted chromic catgut sutures (Fig 65). Sulphonamide powder is applied and the skin and subcutaneous fat are approximated by deep silkworm or nylon sutures.

A drain is inserted down to the rectus aponeurosis at either end of the wound, in order to allow escape of exudates should infection occur



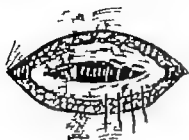

FIG 64.

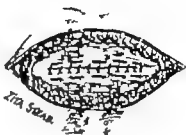

FIG 65

Interstitial Herniæ are associated with an undescended testicle in over 50 per cent. of cases. The presence of this type of herniæ may account for continuance of symptoms after apparently successful taxis in a case of strangulated inguinal hernia owing to bowel being displaced into the interstitial loculus. As these herniæ cannot be controlled satisfactorily by means of a truss they should be subjected to operation.

CHAPTER IX

MINOR SURGICAL OPERATIONS

B A R E NORRISH, F R C S

BLOOD TRANSFUSION

Blood transfusion has in recent years become a routine therapeutic proceeding in both medicine and surgery it is sometimes accessory to other treatment and is often demanded as a life-saving measure. It has, however certain dangers and should always be used with discrimination and care. The operation has a definite mortality and in its performance the same scrupulous asepsis must be studied as is accorded to all surgical procedures, whether major or minor

Indications

In the treatment of dangerous hæmorrhage blood transfusion is a logical measure, often attended by remarkable success a blanched and pulseless patient may in a few minutes revive, and by this means is snatched from the dead. Sometimes, as in rupture of an ectopic gestation, the source of hæmorrhage can be controlled transfusion merely replacing that which has been lost from the circulation. At other times, as in hæmorrhage from a peptic ulcer transfusion has a definite hæmostatic action the result of a fresh supply of coagulating agents which are thus introduced. There is little danger of increasing the bleeding by this means provided the rate of transfusion is controlled. When the hæmoglobin has fallen to 40 per cent. in acute or chronic

hæmorrhage, life is endangered and transfusion must be carried out

- 5) In the treatment of shock, if associated with bleeding timely restoration of the blood volume is of vital importance. Of recent years the value of transfusion with blood or an allied substance has been increasingly appreciated and its use is discussed on page 157

- 6) When anæmia is present particularly if it is due to small but repeated hæmorrhages, to chronic infection or to neoplasm, blood transfusion is of great value and should always precede or accompany serious surgical operation especially when the chances of hæmorrhage are considerable. When given during an operation it may allow the completion of a long or difficult procedure which would not otherwise be possible. Post operatively it may successfully combat dangerous shock following loss of blood and surgical manipulation

- 7) In severe infection, as in acute osteo-myelitis or in septicæmia, transfusion of blood by the dilution of toxins the combating of anæmia, and the introduction of antibodies may be of especial benefit as a subsidiary treatment. Such transfusions are of relatively small amounts, 50-100 c.c. and can be repeated several times

Contraindications

The intravenous administration of blood is attended with danger if used indiscriminately. As with such infusion generally it must be avoided where congestion of the venous side of the circulation is in evidence, and where the right side of the heart is embarrassed. Thus it is contraindicated when pneumonia, bronchitis, and allied pulmonary conditions are present, also transfusion may not be performed where renal disease is evident, and especially when uræmia is threatened. In such cases, any added strain on the

kidney by the most minor degree of incompatibility may be fatal

Preliminary Requirements

Certain preliminary conditions must be fulfilled. The donor must be free from serious communicable disease. Thus syphilis, tuberculosis, and malaria are excluded by careful investigation of the prospective donor, who should be in sound general health. His blood must be proved to be compatible serologically with that of the recipient. The addition of incompatible blood results in the adherence together of the added corpuscles in clumps and masses (agglutination), whose presence in the circulation of the recipient is productive of embolism of the smaller blood vessels with especial damage to those of the kidney. Thus hæmoglobinuria, petechial cutaneous hæmorrhages and bleeding from the bowel may be accompanied by rigor from the presence of foreign material in the blood stream and uræmia is apt to follow. In addition hæmolysis of the introduced corpuscles may be associated with severe or even fatal jaundice.

Blood Grouping.—There are four main groups, as indicated in the Moss classification (until recently in general use in this country). They are Groups 1, 2, 3 and 4. At the present time the International Classification describes these as AB, A, B and O. Of these Group O is most frequently met with, Group A is next, Group B is uncommon and Group AB is rare. The corpuscles of an individual of Group O are miscible with the blood serum of a recipient of any of the groups without agglutination and such is a universal donor. The blood serum of a recipient of Group AB can receive the blood of a donor of any of the groups without the corpuscles of the latter being agglutinated and such is a universal recipient. The corpuscles of a donor of Group A can be received by a

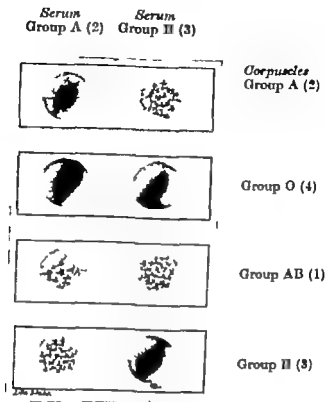

FIG 60.—Blood grouping

recipient of Groups AB and A but not one of Groups B and O those of a donor of Group B can be received by a recipient of Groups AB or B but not one of Groups A or O

Compatibility between the donor's corpuscles and the recipient's serum is usually all that is required. In cases of severe anæmia, where the volume of the transfused blood will form a significant proportion of the recipient's blood volume it is desirable for the donor's serum to be compatible with the recipient's corpuscles as well as vice versa, i.e. donor and recipient in such cases should belong to the same blood group.

To ascertain the blood group of a given person a

drop of stock blood serum of Group A and another of Group B are placed side by side on a slide. A drop of blood from the ear obtained by prick from a sterile needle is added to each and after standing for five minutes is examined microscopically. If clumping of corpuscles is seen in the serum of Group A, then the corpuscles are those of an individual of Group B. If in the serum of Group B, then the corpuscles are from Group A. If clumping is present in both then the corpuscles are from Group AB, and if in neither they are from Group O.

Cross Matching—Having grouped both donor and recipient, and proved that the former is in other respects suitable, it is wise before transfusion to test directly the miscibility of the two bloods together. Except in emergency, this should always be done, for certain sub-groups exist, so that minor degrees of incompatibility may be present, even within like groups. A few cubic centimetres of blood are removed from the patient and allowed to stand so that the clot will form and the serum separate. A drop of the latter is placed on a slide and tested directly with a drop of the blood of the donor, when no clumping should be seen.

Transfusion with incompatible blood is a serious accident and will lead to hæmolysis with the appearance of hæmatin in the urine. While alkaline hæmatin is soluble acid hæmatin is not, and it will be precipitated in the renal tubules thereby damaging the kidney. It is important therefore if hæmolysis occurs as the result of transfusion, to render the urine alkaline by immediate administration of citrates or bicarbonates in sufficient doses.

Rigors after blood transfusion sometimes occur even though the blood of the donor is wholly compatible with that of the recipient. The cause of these rigors is believed to be the presence of minute particles such as dead bacteria or other foreign material

These particles are called Pyrogens, and water can be freed of their presence by triple distillation. It is of the greatest importance that all solutions of saline and citrate for intravenous use should be prepared with water which has just been trebly distilled and they should then be autoclaved immediately to prevent any chance of fresh contamination. Similarly before sterilisation all tubing, needles, cannulae, and containers should be well washed through to rid them of pyrogens.

Taking Blood from the Donor—Direct transfusion from donor to recipient by way of a two-way syringe is no longer practised. Instead, the donor is bled into a bottle containing sodium citrate, which prevents clotting. The "blood bottles" of the Medical Research Council make very convenient receptacles and are in general use in this country. Into such a bottle of 540 c.c. capacity is placed 100 c.c. of sterile 3 percent sodium citrate in pyrogen free water. It should be noted that the Medical Research Council bottle bears a mark at 180 c.c., the amount of anticoagulant originally recommended, but this mark is no longer relevant as it is found a smaller amount suffices. A small bore French needle is attached by rubber tubing to a cork, as shown in Fig. 68, and the whole



FIG. 67.—French needle.

apparatus is sterilised. Before use it is carefully washed through with citrate solution, and the cork is fitted to

the blood bottle. The donor lies on a couch and a sphygmomanometer is applied above his elbow. The pressure is maintained at about 80 mm. so that veins are compressed without interference to arterial flow. Thus venous congestion is produced which is increased by the donor clenching and unclenching his fist. A preliminary intradermal wheal of 2 per cent procaine is made over the antecubital vein, and a

minute nick in the skin is made with a scalpel. The needle is now introduced into the vein and blood flows into the bottle, which is gently shaken the while. When the blood reaches the 510 c.c. mark, the pressure in the sphygmomanometer is released, the needle



FIG. 68.—Apparatus for taking blood

withdrawn and a firm pad applied over the elbow. The donor should not be allowed to sit up for at least ten minutes lest faintness and syncope follow, and he should be given coffee as a stimulant before departing. One bottleful of blood is the usual amount to be taken at a sitting but from a robust and willing donor two can safely be collected.

Storage of Blood.—Blood taken as described into a screw topped Medical Research Council bottle may be stored at a temperature between 2° and 6° C. for about three weeks. It must on no account be allowed to freeze. Adding 20 c.c. of sterile 15 per cent dextrose in pyrogen free water to the 100 c.c. of citrate solution in the bottle improves its keeping properties. The dextrose solution must be autoclaved separately from the citrate solution. The corpuscles in stored blood will be found to settle at the bottom of the bottle. A tolerably distinct line of demarcation between this layer of corpuscles and the overlying slightly turbid layer of plasma indicates that hæmolysis has not occurred and that the blood is fit for use. If the contents of the bottle are uniformly pigmented with hæmoglobin the corpuscles have hæmolyzed, and the blood must be discarded. Stored blood must be well shaken and warmed to body temperature before administration to a patient.

Transfusion to the Recipient.—The apparatus shown in Fig 69 is both simple and convenient. It should previously have been sterilised and then well washed through with sterile citrate solution. From an elevated upturned blood bottle the blood flows through a drip-feed bulb to a Luer Kaufman syringe, the rate of flow being controlled by a screw-clip.

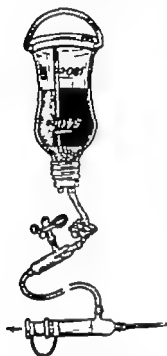

FIG 69—Apparatus for giving blood.

A handful of sterile glass beads added to the bottle will collect at the neck, and provide a convenient filter for the blood. With the glass plunger of the syringe withdrawn (as in Fig 69) blood is allowed to flow through the apparatus until it is filled when pushing home the plunger checks the flow. Venepuncture is then performed, withdrawal of the plunger for the first few millimetres confirms its success by aspiration of blood from the vein while further withdrawal allows the flow from the side tube to recommence. An antecubital vein is usually chosen and the arm should be splinted during transfusion. The syringe should

be securely strapped in position with a swab tucked beneath it to maintain a suitable angle with the limb. Any type of intravenous needle can be substituted for the syringe, but a little more dexterity will be required to enter the vein accurately and to avoid an air lock. When the bottle is exhausted another may be substituted the tube being compressed while the cork is transferred.

In children collapsed patients and others with veins unsuited for venepuncture, it will be necessary to expose a vein. The same apparatus is used, but with a cannula in place of the syringe. The internal saphenous vein, as it crosses the subcutaneous surface of the tibia just above the ankle is the most suitable. Under local anaesthesia a one inch incision is made at right angles to its course, and a double ligature of cat gut is passed beneath the vein. The distal ligature is tied, and held to steady the vein while a nick is made to insert the cannula. The cannula (Fig 70) has a shoulder

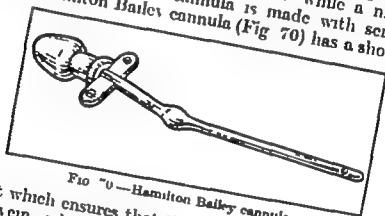

FIG 70—Hamilton Bailey cannula.

on it which ensures that the proximal ligature round the vein when tied retains the cannula in place. Two apertures on the 'wings' enable it to be stitched to the skin for greater security.

The usual rate at which blood is transfused is about 45 drops a minute. This may be exceeded if it is desired to raise the blood pressure rapidly as in the presence of shock (q.v.) but it must be remembered that increasing the volume of blood on the venous side throws an increased strain on the heart. The transfusion should be stopped before the last few cubic centimetres of blood are emptied from the bottle in order that air does not enter the vein. The needle or cannula is withdrawn, and a firm dressing applied. If the vein has been exposed through an incision a skin stitch will also be needed.

SHOCK AND RESUSCITATION

Shock is a term that includes a variety of conditions still poorly differentiated. It is used here to connote a condition following injury or operation characterised by weakness, pallor, and raised pulse-rate and in advanced cases by subnormal body temperature, sweating, low blood pressure, rapid thready pulse, vomiting and intense thirst. The constant pathological feature in shock is a *reduction in blood volume*, which may be due to actual loss of blood (i.e. hæmorrhage) or to loss of plasma which leaks out of the blood stream into the tissues, or to an increase of the capillary bed from splanchnic vaso-dilatation. The reduced blood volume leads to general vasoconstriction in an effort to maintain the level of the blood pressure. Vasoconstriction means decreased tissue circulation, intensified if the blood pressure falls as well, and tissue anoxia. Prolonged anoxia produces permanent damage, and ultimately death.

Treatment.—It cannot be emphasised too strongly that treatment of shock must begin early if possible "before its onset". By far the most important single need is the restoration of blood volume and thereby of tissue metabolism which is considered in the next paragraph. The more important points concerning accessory therapy are as follows. Morphine is given to relieve pain and restlessness. Warmth is applied by means of hot water bottles, blankets or a radiant heat cradle. Hot sweet drinks are of great value if swallowing is not contraindicated. A few words of reassurance help to allay fear. Any continuing hæmorrhage is arrested, but further operation must be postponed until the blood volume has been restored. Raising the foot of the bed on blocks gives the vital centres of the brain as great a share as possible of the reduced tissue circulation. Administration of oxygen

of plasma and serum, whether fluid or reconstituted from the dried product, appears to be much the same.

The method of giving these fluids is the same as for blood (p 154). The glass bead filter is most important. Enough fluid should be given to raise the blood pressure to above 100 mm of mercury, and to maintain it at that level. Three or four pints may succeed where one or two fail. The first two pints can be administered rapidly if necessary under pressure, but after that a careful watch must be kept lest pulmonary oedema develop.

Burns and crush injuries produce a type of shock characterised by a concentration of the blood in addition to a reduced blood volume. Plasma or serum should be used in these conditions in preference to whole blood for the normal dilution is thus re-established at the same time as the blood volume.

Operations on shocked patients should be postponed until the blood volume has been restored. A blood pressure of over 100 mm of mercury is a reasonable criterion and the only exception should be to control hæmorrhage. Gas and oxygen with ether if necessary is the best anæsthetic to use or failing this, open ether. Local anæsthesia, where practicable is excellent. Care must be taken that cyanosis is not allowed to develop. Chloroform and spinal anæsthesia are contraindicated.

SIMPLE DEHYDRATION

Simple dehydration arises when the fluid intake of the patient fails to balance the fluid output. The normal intake by the mouth may be diminished because of difficulty in swallowing or if drinking is undesirable for therapeutic reasons, as for example, after an operation on the stomach. The fluid output is sometimes excessive on account of persistent vomiting or diarrhoea. Anæsthesia temporarily renders the heat regulating mechanism of the body

ineffective, and if it is prolonged there may be a considerable loss of fluid by surface evaporation more especially if abdominal viscera are extensively exposed at operation. The adverse water balance occurs at the expense of the tissue fluids. When the reserves of tissue fluid are exhausted, the normal blood volume can no longer be maintained and so shock supervenes (cf p 156).

The minimum fluid intake of a normal adult is about 3 pints a day. If a patient is unable to take this amount by mouth, or if his fluid output exceeds the normal and the excess cannot be balanced by increasing his drinks, then he will need fluid by another route. If it is a deficiency not only of water but also of chlorides then a saline solution should be given. Rectal infusion, preferably using ordinary tap water will sometimes permit the absorption of relatively large amounts of fluid but it is uncertain in action and should not be relied upon if it is desired to introduce more than 2 pints in 24 hours. Intravenous infusion is a certain method of introducing fluid.

Intravenous saline is thus indicated in simple dehydration. Its use in shock is discussed on p 157. Heart failure and pulmonary congestion are contra indications. Normal saline (0.85 per cent) which is isotonic with blood, is used, and it is important that it should be prepared from chemically pure sodium chloride and freshly distilled pyrogen free water and then sterilised on the same day. Once sterilised it can be stored in a properly sealed container for several months. It is conveniently put up in pint bottles from which it is administered in the same manner as is described for blood transfusion on p 154 except that filtration is unnecessary. The 'Vacoliter' is a proprietary apparatus of a very similar type and bottles can be obtained containing any of the standard intravenous solutions sterilised and ready for use. The amount of saline and the rate at which it is

given will be determined by the estimated fluid deficiency which it is intended to restore. A large dose of saline can be introduced quickly to combat an emergency, but it is usually preferable to give a slow continuous drip. A rate of 50 drops a minute equals 1 pint in 4 hours. Provided pulmonary oedema does not develop there is no objection to continuing a drip infusion for three or four days if the patient is unable to take fluids by mouth. If oral ingestion of fluids is impossible for any length of time, it is often an advantage to add dextrose to the infusion, thereby providing some nutriment. A pint of 5 per cent. dextrose with 0.85 per cent. saline can be given alternating with a pint of normal saline.

Infusion in Uræmia.—Administration of intravenous fluids produces diuresis and in uræmia advantage may be taken of this to encourage increased excretion of waste products, such as urea. In Bright's disease infusion is better avoided as there is an alteration of the plasma proteins associated with albuminuria but in uræmia due to 'surgical disease' of the kidney intravenous saline or, better still isotonic sodium sulphate (4.285 per cent.) may be a life saving procedure.

Infusion in Head Injury—Hypertonic solutions are sometimes given to diminish cerebral oedema, and to reduce the pressure of the cerebro-spinal fluid. For this purpose up to 100 c.c. of 50 per cent. sucrose solution is given intravenously. A less effective alternative is 4 to 8 ounces of 50 per cent. magnesium sulphate given rectally combined with a minimum of fluid intake by the mouth.

LUMBAR PUNCTURE

This is carried out for diagnostic purposes as in meningitis and neurosyphilis when the cerebro-spinal fluid is to be examined, or in spinal tumour when lipiodol is injected for its radiological localisation. It

is used in treatment, as when penicillin or serum is injected in certain types of meningitis, for reduction of a raised intracranial pressure, and for the induction of spinal analgesia (pp 405-407, chapter on Anaesthetics)

The patient is placed in the left lateral position, the knees fully drawn up, and the spine and head flexed. A line connecting the highest points of the iliac crests cuts across the 4th lumbar spinous process. The space above or below this line is chosen, and a small wheal of local anaesthesia raised in the middle line, after appropriate preparation of the skin (Fig 71). The trocar and cannula are next introduced in a forward direction, with a slight



FIG 71.—Lumbar puncture (The site of puncture is usually between the 3rd and 4th lumbar spinos.)

inclination upwards in conformity with the slight downward slope of the spinous processes. The trocar is pushed steadily onwards, the resistance of the ligamenta subflava and dura is noted and overcome, and the subarachnoid space is reached at a depth usually of $2\frac{1}{2}$ to 3 inches from the surface. The trocar is withdrawn and clear fluid drips slowly from the cannula. If the procedure is for the purpose of diagnosis the fluid is collected in a test tube and the pressure of flow estimated by manometer attachment. If for therapeutic injection, a Barker's blunt-ended cannula is passed along that already *in situ* and a small graduated syringe attached. Aspiration of a few cubic millimetres of clear fluid ensures the position of the cannula in the subarachnoid space, before the

slow injection of the drug is carried out (see Spinal Anæsthesia)

Difficulties may be encountered in the performance of lumbar puncture. The trocar sometimes encounters bony obstruction, this may be due to insufficient flexion to osteo arthritis, or to inaccurate direction of insertion. The trocar is withdrawn to just below skin level, the spine fully flexed and reinsertion made with a slightly increased or decreased inclination. With osteo-arthritis the 2nd or 4th space may be attempted but failure when this condition is present is not uncommon. The sitting position with the feet supported on a chair at the side of bed or operating table, may sometimes be used the spine being well placed and the patient supported.

The trocar may be pushed too far and penetrate the dura on the anterior surface of the spinal theca. Thus, if no cerebro-spinal fluid flows from the cannula after apparently successful insertion, the trocar should be reinserted and the cannula withdrawn for a few millimetres. If blood flows instead of cerebro spinal fluid, the plexus of veins on the posterior surface of the vertebral bodies may have been reached, and the cannula should be withdrawn and reinserted. It is important that the instrument should not lie in this plexus when a drug is injected, hence the importance of aspiration before injection.

In performing lumbar puncture in the very young the 4th interspace is chosen and the 3rd never used, for the spinal cord at birth reaches to the lower border of the 3rd lumbar vertebra and recedes gradually in succeeding years to its final point of termination at the lower border of the body of the first lumbar vertebra.

CYSTS—BURSÆ—TUMOURS

Sebaceous cysts can occur anywhere on the surface of the body except upon the palms of the hands and upon the soles of the feet where sebaceous glands are

absent. Their most common site is on the scalp, where not uncommonly they are multiple. They are treated by excision, and this is carried out either by transfixion or by dissection. By the former method, a long curved scalpel is passed beneath the cyst, perforating the skin on one side its point emerging on the other. By cutting outwards, the cyst is bisected. The sebaceous material is wiped away and the two halves of the cyst wall removed. One or more sutures close the skin incision (Fig 72).

By dissection, a small elliptical incision is made over the swelling, and the cyst removed whole, together with the overlying skin by blunt dissection.



FIG 72.—Excision of sebaceous cyst by transfixion.

Dermoid cysts may occur deeply in many parts of the body. Superficially, they often present just above and outside the outer canthus of the eye, being here attached to the periosteum deeply or to the dura mater. Their removal is delayed until puberty by which time any intra-cranial connection is usually separated. Excision is carried out through a small incision in the line of the eyebrow, care being taken in separating it from its deep attachments.

Cysts of the Breast.—Many varieties of cyst occur in the mamma. Solitary cysts are frequently so tense that they resemble solid tumours. They are commonly associated with interstitial mastitis but are occasionally due to obstruction of lymphatics or of a galactiferous duct. They should be excised under local or general anaesthesia through a small incision radially placed to the nipple, together with the immediately

surrounding breast tissue. Alternatively, a large swelling may be removed through a curved incision in the line of the outer and lower attachment of the breast, the latter being turned upwards and the swelling removed from its deep aspect. The scar is thus concealed.

Single solid innocent tumours, such as fibroadenomata, may be removed by similar methods.

Pilonidal sinus is a sinus of developmental origin in the post anal region. Its opening on the skin surface lies in the mid line of the natal cleft near the tip of the coccyx, and will admit a probe. Its track passes upwards for an inch or so in the subcutaneous tissue, to end blindly in the region of the sacro-coccygeal joint. It has no connection or association with the anus, and the direction of the track, upwards and superficial to the coccyx, differentiates the condition from anal fistula. The track is lined by squamous epithelium, and often contains a "nest of hairs" from which the name 'pilonidal' is derived. The sinus may remain undetected, or a purulent discharge may attract attention. Alternatively the opening may become blocked with epithelial debris, so that a cyst is formed the so-called post anal dermoid. This cyst may become infected and, pointing directly through the skin is readily mistaken for a boil, unless the mid line opening is sought with a probe. All "boils" at the upper end of the natal cleft call for a search for such an opening, which may be 2 inches or more distant, but always in the mid line. Anything short of total excision of all the epithelial lining will be followed by recurrence. It is convenient to inject a dye, such as indigo-carminé along the track with a syringe and blunt cannula. The stained area is then widely excised and if excision is adequate no dye will be seen in the operation field. The skin is carefully sutured, and deep tension stitches tied over a roll of dressing, maintain pressure on the wound and discourage the

formation of a hematoma. The patient should be nursed on his back for the same reason.

Bursæ

Chronic bursitis, dependent upon repeated minor traumata producing persisting distension of the sac with fluid is commonly seen in the prepatellar and olecranon bursæ and occasionally in that overlying the tuber ischi. Adventitious bursæ sometimes develop, e.g. the bunion over the metatarsal head in cases of hallux valgus. The treatment of such a swelling is usually excision.

Prepatellar Bursitis.—Comparatively early cases, with a still thin bursal wall are sometimes cured by aspiration followed by the application of a pressure bandage. The process can be repeated if required and 1 to 2 c.c. of 2.5 per cent sodium morrhuate



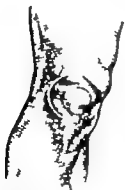

FIG 73.—Excision of prepatellar bursa.

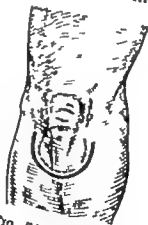

FIG 74.—Excision of olecranon bursa.

Should this fail to cure the condition, and in all older examples excision is carried out under local or general anaesthesia. A curved incision is made on the *outer* side of the swelling so as to avoid the infrapatellar branch of the long saphenous nerve (Fig 73). The flap so made is

turned inwards, the bursa excised, and the flap sutured in position. A small drainage wick is brought out at the lower end of the incision.

The olecranon bursa is similarly treated when chronic swelling is present, the base of the flap being proximally placed (Fig 74).

A bunion is due to infection of the adventitious bursa over the prominent head of the first metatarsal in cases of hallux valgus. With its removal is combined excision of the underlying exostosis or a more radical operation for hallux valgus (see p 206).

Ganglion

The swelling is due to mucoid degeneration of the fibrous sheath of a tendon or joint. It is usually small, firm, and discrete, but occasionally it is large, diffuse, and soft. The treatment of choice is excision, and this is carried out under local or general anaesthesia. The incision passes across the swelling, the edges are undercut, and the ganglion defined by blunt dissection. It is of importance that every deep ramification should be removed, especial care being exercised in tracing the deep connection with tendon sheath or joint cavity. This latter connection is ligated and the pedicle cut short, when the capsule is finally removed.

Treatment by injection and by the use of seton, is usually followed by recurrence.

Compound 'ganglion, a term which should be avoided, is a tuberculous infection of the tendon sheaths of the wrist and fingers. Free excision gives the best prospect of speedy and permanent cure.

Lipoma

Lipomata occur anywhere in the body where fat is deposited. The subcutaneous variety are commonly situated on the trunk, especially in the scapular region, and on the more proximal parts of the limbs.

and in the neck. Their situation, lobulation and definite edge render diagnosis usually simple. In the abdominal wall it should be remembered that a small hernial sac may lie beneath the mass, especially in mid line swellings and in the region above the iliac crest, the triangle of Petit. Large lipomata require excision either for cosmetic reasons or by virtue of their inconvenience at or near areas subjected to pressure. Small swellings at other sites require no treatment. An elliptical incision is made over the tumour under local or general anaesthesia the edges undercut, and the tumour is shelled out. Drainage is provided for 24 hours.

Multiple small and tender lipomata occur sometimes in association with cutaneous sensory nerve endings, and in children mixed fatty and vascular tumours occasionally occur.

Papilloma

Simple papilloma of the skin is cured by the application of one drop of strong nitric acid, which is applied by a match-stick, and confined strictly to the wart. On the tongue cheek, and lips excision must be carried out by means of an elliptical incision surrounding the swelling. Multiple infective warts are of several types and are usually cured by electric cauterisation.

Fibroma

Fibromata of the subcutaneous tissues are either simple or associated with fat and occur in many and diverse situations. They are frequently multiple occurring along the course of the smaller nerves (von Recklinghausen) but occasionally are single and of moderate size. The interdigital cleft is a not uncommon situation for such a swelling. The treatment of single fibromata is excision, removal under local anaesthesia being a simple proceeding.

Angioma

Small and localised capillary nævi in infants frequently disappear spontaneously, and thus active treatment should be withheld in the early stages. If they persist, and especially if the tumour be situated on the face, the application of carbon dioxide snow is the treatment of choice. For cavernous angioma in this situation electrolytic methods should be used. Elsewhere in the body where the swelling is localised and excision is practicable, surgical removal is required. It is of advantage to wait until the patient has passed the infant stage before this is carried out, and in mid line nævi of the scalp of cavernous type the frequency of venous connections with the intra cranial sinus must be borne in mind.

Excision is usually carried out under general anaesthesia. With cavernous angiomata, and nævo-lipomata the incision surrounds the swelling and is carried down to the deep fascia, then by blunt dissection, the deep vascular connections are defined and tied and the mass removed *en bloc*. The skin edges are mobilised by undercutting and the wound closed with sutures.

Carbon dioxide snow is prepared by allowing liquid carbon dioxide to escape from the cylinder into the air expanding as it does so. For this purpose a



FIG. 75.—Mould and rammer for making carbon dioxide snow penell.

special type of cylinder is used which stands vertically on a flat base and has a tube inside so that liquid CO_2 is delivered to the valve from the bottom of the cylinder. The ordinary cylinder of an anaesthetic machine

is designed to deliver gaseous CO_2 from the top of the cylinder, but if it be held upside down then liquid CO_2 will escape from the valve and snow will be produced. The snow is collected in a bag of flannel or chamois leather and transferred with a teaspoon to a wooden mould (Fig 75), into which the rammer presses the snow down to form a 'pencil'. A more expensive but more portable apparatus is obtainable, in which the CO_2 is derived from a miniature 'Sparklet' cylinder.

The pencil is applied with a firm pressure for some 10 or 15 seconds according to the size of the lesion. No anæsthetic is necessary. After the application the part is white and hard and appears to be frozen, after a few minutes thawing occurs. About half an hour later a wheal develops and still later vesicles may appear the contents of which can be evacuated under sterile conditions. A crust of necrosed tissue forms beneath which healing occurs and this should be complete within a fortnight.

Cysts THE LIPS AND MOUTH

Cysts in this situation are not uncommon. They are usually retention cysts of mucous glands, though a dermoid variety is sometimes found beneath the tongue.

Upon the lips and inner surface of the cheek, a mucous cyst presents as a small rounded bluish swelling which may occasionally discharge its contents and subside to recur later. On the floor of the mouth and beneath the tongue such swellings are larger being there derived either from mucous glands or from the sublingual ducts (of Rivini) or from the glands of Blandin and Nuhn. The larger cysts in this situation are referred to as *Ranulae* and contain a clear mucoid substance.

The treatment is excision by reason of the constant inconvenience which is caused. This is usually carried out under local anæsthesia, infiltration beneath and around the swelling with procaine (2 per cent.) being adequate. In some situations where tissues are lax, such as the floor of the mouth, infiltration is likely to obscure the cyst wall. It is then wiser to use a surface application of cocaine (5 per cent.), but if the cyst is large or the patient nervous, light general anæsthesia is preferable. An attempt is made to remove the whole of the cyst, and if this is done, the wound is closed by catgut suture. Sometimes a part of the wall of the cyst is left behind, being adherent and often unrecognisable on account of the general oozing of blood. In such case the wound is only partly closed, the centre being allowed to granulate from the bottom, so as to discourage recurrence of the cyst.

Salivary Calculi

These may occur in connection with any of the larger salivary glands, being most common in the submaxillary system. The stone is either within the gland or at any point along the duct the commonest site being in the latter within an inch or so of the orifice in the floor of the mouth. They result in obstruction to the outflow of secretion with swelling of the gland and duct and subsequent infection and abscess formation behind the stone. With each meal, or with the anticipation of food, increased swelling of the gland and pain in its vicinity render the diagnosis evident. The orifice of Wharton's duct is usually swollen and displaced and a little pus may be expressed. The calculus is often felt by palpation in the floor of the mouth. An X ray examination reveals the position of the stone.

The treatment is removal of the calculus. This is readily carried out under local procaine infiltration,

when the stone is situated in the floor of the mouth or close to it. A small incision is made on to the stone, and after removal of the latter, the wound is left open. Difficulty may be encountered when the calculus is placed near the commencement of the duct, and if it cannot be palpated through the mouth, it is preferable to excise the submaxillary salivary gland. If possible, however, it is wise to allow a little time to elapse for the stone may pass on to the more accessible oral part of the duct. It should be remembered that more than one calculus is sometimes present and so a preliminary radiograph is advisable.

Papilloma

Papilloma of the cheek or tongue is treated by removal, a small elliptical incision being made around the swelling, which is excised with the mucosa surrounding its base.

Other innocent neoplasms occur somewhat rarely upon the tongue or within the cheek, such as angioma, lymphangioma or lipoma though many of these by virtue of their diffuse nature may not be amenable to surgery. If small and localised, excision may be practicable.

Epulis

This is a general term given to several distinct swellings which occur in relation to the alveolar process. A common type the granulomatous epulis arises at the side of a tooth or from a socket and is associated with local suppuration. It consists of a spongy mass of granulations and is treated by removal of the infected tooth, the cleaning out of the socket and excision of the swelling itself, together with all tissue at and immediately surrounding its base. The presence of such an epulis on an edentulous jaw strongly suggests the presence of a buried stump. A fibrous or fibro-sarcomatous epulis is sometimes

encountered. The teeth on both sides are removed, an incision made through the mucous membrane in front and behind, and the swelling excised, together with the surrounding mucosa and a generous wedge of underlying alveolus the whole being removed in one piece. The bone is cut with a chisel, or small saw. Should the tumour, on histological examination prove to be a sarcoma, deep X ray treatment is to be considered.

Dental Extractions

The removal of teeth, though properly the province of the dental surgeon, must occasionally be carried out in emergency by the medical practitioner who should be reasonably proficient in the art. In dental practice a variety of forceps are used, differing with the tooth to be removed and thus is of course, ideal. For straightforward extractions however a medical practitioner can proceed with two pairs one for the upper and one for the lower jaw. The former are of 'universal' type and are straight, the latter are hawk's bill the blade being at right angles to the handles (Fig 76).

Local anaesthesia, nasal or oral gas is administered. In the former 2 per cent procaine with adrenalin is injected beneath the mucosa of the alveolus on the inner and outer surfaces infiltrating up to the dental margins and a little is introduced at a similar level between the tooth to be removed and those adjacent to it.

Slightly varying manipulations are to be remembered depending on the particular tooth

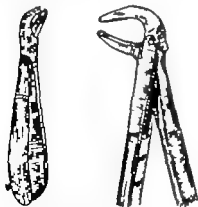

FIG 76.—Forceps for upper and lower dental extractions.

to be extracted. The operator stands in front of the patient and slightly to his right, in dealing with all teeth excepting the right lower group, for these he stands behind and to the right. It must be emphasised that pressure into the socket is all important that traction plays but little part and that only in the last phase. The left hand is used to steady the lower jaw to keep the lips, cheek and tongue aside, and to adjust the initial position of the forceps. A rubber-covered dental gag being placed in position, the blades of the forceps are introduced, one on the oral and the other on the buccal or labial aspect of the tooth and thrust towards the roots. Steady pressure results in the "starting" of the tooth from its socket between the blades of the forceps by which it is now gripped to a point well below its middle region. The final traction is combined with subsidiary movements as follows.

For lower molars which carry two roots, anterior and posteriorly placed a slight inward and outward rocking movement completes the extraction. For upper molars with their two buccal and one palatal root, an outward tilt should be added at this stage for upper canines and incisors and for lower premolars and canines a slight rotation is indicated since these teeth carry single conical fangs for upper premolars (bifid roots) a slightly outward movement is added and for lower incisors whose single roots are flattened from side to side an antero posterior rocking is necessary.

Complications.—Elevators are sometimes required for the removal of a root which has broken, or for the extraction of a wisdom tooth. The presence of an adjacent empty socket facilitates the former operation the elevator being thrust through the dividing partition and displacing the root which may then be grasped with forceps. Occasionally a root may be driven into the maxillary

antrum, it is removed by enlarging the opening, packing the cavity with ribbon gauze and with drawing it, when the fragment emerges with the strip.

Hæmorrhage, either primary or reactionary, may be persistent. If a bleeding vessel is seen a stitch may be sometimes passed round it or a fragment of mucous membrane sutured on to it. Such measures not infrequently fail. If this is the case or if the point is indistinguishable the socket is washed out and plugged with ribbon gauze soaked in adrenalin or turpentine oil, alternatively, snake venom is applied in the same manner. Should hæmorrhage still persist in spite of the above measures, an electric or a Paquelin's cautery can be used under gas and oxygen anæsthesia. (Ether must of course be avoided.) Occasionally blood transfusion is required.

Alveolar abscess may result from apical infection a swelling of varying degree presenting on the side of the alveolus and extending up to its margin. Infection is apt to spread beneath the mucosa to the soft tissues around the body of the lower jaw or beneath those of the face. Fluctuation should be awaited and an incision under gas anæsthesia is then made within the mouth as near the tooth as possible. The dental condition is dealt with subsequently.

TRACHEOTOMY

In cases of urgent respiratory obstruction a high tracheotomy is performed in preference to a low operation as the upper part of the trachea is more superficial, risk of mediastinitis from subsequent infection is less, and fewer important structures are endangered.

A tracheotomy for diphtheria is accomplished as follows. If an anæsthetic is desirable chloroform gas and oxygen or cyclopropane should be given as ether is irritative and so apt to cause spasm of the glottis. The child is pinned in a blanket so that a sudden

movement of the arms may not embarrass the surgeon. When preparations are complete a small sand bag is inserted behind the neck, and an assistant keeps the head strictly in the mid line.

The surgeon stands at the right side of the patient and places his left index finger on the upper border of the cricoid cartilage and makes an incision vertically downwards for one and a half inches, dividing the skin fascia platysma pretracheal fascia and passing between the infra hyoid muscles. If seen, the 15th mus of the thyroid gland is pushed downwards. Hemorrhage is ignored. A cricoid hook is then inserted under the cricoid cartilage and grasped in the left hand. The hook steadies the trachea and brings it to the surface of the wound. The trachea is incised with a scalpel, the second and first rings being divided from below upwards. A tracheal dilator is inserted through the wound, the cricoid hook removed and the edges of the tracheal wound are gently separated, the surgeon placing a swab over the wound so that the violent expiratory effects which follow do not spray infected membrane mucus and blood over himself and assistants. When respiratory efforts have become less violent a tracheotomy tube on a pilot is inserted into the trachea the dilator is removed, and the surgeon keeps his finger on the tube while the assistant ties the attached tapes around the patient's neck. The inner tube is then fixed in position and one or two silkworm-gut stitches are introduced if necessary. Anti-diphtheritic serum is given and a nurse remains in constant attendance a bronchitis kettle being provided to prevent chest complications and also a feather or pipe cleaner with which to clear the tube should membrane or mucus cause obstruction. The inner tube is removed and washed in sodium bicarbonate solution every four hours, or more often if necessary, and the tracheotomy tube itself can usually be dispensed with in four to seven days.

THE UMBILICUS

Congenital Lesions are of frequent occurrence at the umbilicus

Hernia of this region may vary from a large sac with deficient abdominal wall (exomphalos) evident at birth and often incompatible with life, to a tiny protrusion seen only when the infant cries. These are true umbilical hernæ, as also are the minor bulges resulting from a weakening of the scar. Hernia in this situation in adults is usually acquired, being paraumbilical above or below through the linea alba.

Lesions resulting from imperfect closure of the vitelline duct may be a sinus fistula, or cyst and the occurrence of a fibrous cord running from the deep surface of the umbilicus to the lower ileum may only be evident at laparotomy. Rarely a sinus fistula or cyst may remain from imperfect regression of the urachus.

Infection in this region results from imperfect local hygiene, and varies from a superficial eczema to a localised abscess, which may discharge and leave a sinus, which is very resistant to treatment.

Neoplasms at the umbilicus are usually secondary in type extending from the liver via the falciform fold, the primary focus being in the gastro-intestinal tract. Occasionally a primary neoplasm may arise in a urachal remnant, or an epithelioma or rodent ulcer from the surrounding skin.

Various Excrescences sometimes arise, these may be small adenomata from Meckelian remnants or bunches of granulations associated with local supuration. The everted mucosa of a sinus or fistula may suggest a tumour but a small aperture indicating the lumen becomes evident when a search is made.

Treatment of Umbilical Hernia (Figs 62 63 64 and 65)

In infants and young children this condition is usually cured by the use of an inflatable rubber truss

small lateral perforations. They are available in lengths varying from 1 to 3 inches, and the outer extremity carries a flange for the attachment of fine rubber tubing. They are inserted with the help of a trocar.

The patient's bladder having been emptied by catheter, the skin of the lower abdomen is shaved and surgically prepared. He is placed in the dorsal, half sitting position on his bed, and the area of dullness between the umbilicus and pubic symphysis is confirmed by percussion. A small intradermal wheal of procaine solution is made in the mid line, half way between the two points. The appropriate Southey's tube being selected and sterilised, its rubber tubing is attached, the trocar pierces this and is passed into the cannula. A small incision $\frac{1}{4}$ inch in length is made in the wheal of procaine, and the trocar and cannula pressed firmly through this at right angles to the surface, into the abdomen. Removal of the trocar is followed by the escape of ascitic fluid, the small lateral puncture in the rubber tubing closing automatically. The cannula may be strapped or otherwise fixed in position the rubber tube leading to a collecting vessel at the side of the bed. A half to one pint of fluid escapes per hour through one such cannula. Two or more may be inserted if required.

A flannel binder, or towel, of such breadth that it covers the abdomen to a point just below the umbilicus, is passed around the abdomen being continually tightened as the fluid escapes. The lowering of intra abdominal pressure is thereby further attenuated.

Where a Southey's tube is not available, a small trocar and cannula may be utilised the rush of ascitic fluid being arrested after each half pint has been removed, by pressure over the end of the cannula.

The proceeding must be carried out with a technique which is fully aseptic throughout.

THE RICTUM AND ANAL CANAL

The Anatomy of the Ano-rectal Region

The mucosa of the lower rectum consisting of a columnar epithelium with numerous tubular glands passes into the upper part of the anal canal and is continuous with the stratified epithelium of the modified skin of the lower half of that canal. A series of vertical folds each an inch or more in length the columns of Morgagni extend down from the rectum their lower extremities being joined by small semilunar mucosal folds the anal valves of Hall in the upper part of the anal canal (Fig 77).

Beneath the skin of the anus and extending slightly into the canal the external hæmorrhoidal venous plexus is placed draining outwards through the inferior hæmorrhoidal vein and connecting upwards with the internal hæmorrhoidal plexus. This latter is situated beneath the inner lining of the anal canal and lower rectum between it and the subjacent muscle and drains upwards in a series of radicles placed in the columns of Morgagni to the superior hæmorrhoidal vein above. These radicles collect first into three main channels placed generally with two on the right of the rectum and one on the left, before their union to form the major vein above. Thus in general, three columns of blood ascend in the general position of 8 7 and 11 o'clock in relation to the circumference of the lower rectum. These veins are devoid of valves.

The circular muscle of the rectum thickens towards the lower end, to form the internal anal sphincter the upper part of which is placed within the rectum. The longitudinal muscle placed outside this descends into the anal canal being joined by many fibres of levator ani. The mode of termination of this group below has an important bearing on the course of certain fistulous tracks. The main insertion is into the skin of the anal canal drawing in a circumferential groove about half way along this. This may be palpated, and is known as the intermuscular septum. Below and



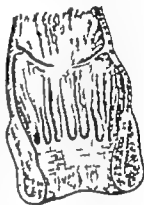

FIG 77.—The anal canal showing the columns of Morgagni and the valves of Hall

lateral to this the external anal sphincter is placed being subdivided into three subsidiary parts by two offsets from the intermuscular septum which reach the anal margins below. Thus the external sphincter is divided into three the subcuticular superficial and deep portions separated from each other by fibrous partitions representing the termination of the longitudinal muscle fibres (Fig 81 3). Outside this on each side the ischio-rectal fossa is placed

Examination of the Rectum and Anal Canal

This must always be carried out in routine order, inspection—palpation—proctoscopy, being followed when required by sigmoidoscopy. The abdomen should always be examined in addition. Inspection may reveal external tags of skin including the sentinel tag of a fissure, areas of pruritus openings of fistulae, peri anal suppuration, occasional parasites or prolapsing structures from above. On passing a finger a fistula or an abscess or a neoplasm may be felt. A polyp within the rectum is usually palpable though uncomplicated hæmorrhoids are not felt. Warning of a fissure may be given, when digital examination is attempted and the procedure causes pain. In addition extra rectal structures such as the prostate the urethral bulb the base of the bladder the vagina, uterus and adnexæ, and the contents of the pelvic part of the peritoneal cavity are investigated as is also the coccyx in case of trauma.

By Proctoscopy hæmorrhoids and polypi are examined and sometimes treated, and neoplasm and various types of proctitis may be studied. With the patient in the left lateral or knee-elbow position the warmed and lubricated proctoscope is passed gently and firmly forward and upward through the anal canal, with the obturator in position the procedure should be painless.

Sigmoidoscopy must always be employed when a source of rectal hæmorrhage has not been located in the lower part of the bowel by the foregoing methods.

In addition it is used in the study of colitis, of benign and other neoplasm, and especially for biopsy. Preliminary preparation of the rectum is required. At the end of a day on light diet, a mild, non irritating laxative such as magnesia is given, and after the bowel has acted on the following morning the rectum is gently washed out with saline until the washings are clear.

A sigmoidoscope carrying a distal light within a groove in its barrel is convenient (Strauss' pattern). With the patient in the left lateral position, the well-lubricated instrument is introduced with the obturator in position. The direction is forwards and upwards until the anal canal is passed, then upwards and slightly backwards. The obturator is then removed and the lens piece carrying the light slipped in position. The hand bellows being attached, the gentle introduction of air opens up the bowel and the end of the sigmoidoscope is advanced under vision, being thus made to negotiate the bends and folds of the rectum without injury to the wall. By this means the rectum and lower pelvic colon are examined. The whole process must be carried out gently, and inflation of the bowel must be minimal. The rectal wall and contents are noted both during introduction and removal of the instrument. An anæsthetic is not necessary but some preliminary sedative is desirable for nervous patients.

Hæmorrhoids

External Piles are non vascular skin projections which may become inflamed, oedematous, and be the starting point of a pruritus spreading round the anus. They are treated by excision, local anæsthesia being adequate.

An **ANAL HÆMATOMA**, sometimes referred to as an external hæmorrhoid is a small bluish swelling at the anal margin produced by the rupture of an external

hæmorrhoidal vein In the early stages, the application of lead lotion locally usually results in resolution. In more persistent examples, a small amount of procaine 1 per cent solution is injected beneath the swelling which is then incised and the clot turned out. The overhanging edges are trimmed away, leaving a small flat wound with a broader outer than inner extremity. Daily dressing with eusol or flavine is followed by granulation and healing.

Internal Hæmorrhoids are enlarged venous radicles placed beneath the mucosa of the upper part of the anal canal, projecting from the columns of Morgagni and leading up towards the superior hæmorrhoidal vein above. Being devoid of valves, pressure on the system above, whether by an extra rectal tumour such as that of pregnancy or of fibroids, or by chronically retained feces in a constipated bowel, results in the dilatation of the lower extremities of the veins. This may also result from portal obstruction above, such as a cirrhotic liver, and from obstruction to the venous return by a rectal carcinoma. Thus, in all cases of piles a careful and routine abdominal and rectal examination must be made before treatment of the hæmorrhoids is instituted.

Intermittent straining at a constipated stool is the common underlying cause of hæmorrhoid formation. Thus prophylaxis consists in the proper attention to diet, to exercise, and in the occasional dose of liquid paraffin.

Injection Therapy—This an ambulatory and painless proceeding is the treatment of choice. Hæmorrhoids must be uncomplicated and unassociated with other rectal or anal lesion, hypertension or obstruction to the portal drainage. Epithelialised piles where the squamous epithelium of the lower anal canal has spread on to the surface of the projection (as shown by a grey spreading area over the lower pole of the hæmorrhoid) and fibrotic prolapsed piles are not suited to injection.

In such partial and temporary success only are to be expected, and the condition will recur

The bowel is emptied on the morning before injection is to be carried out. The patient assumes preferably the knee-elbow position, for the rectum thus falls away from the end of the speculum when this is introduced, instead of prolapsing a little into it, as in the left lateral position. The proctoscope carries conveniently an attached internal distal light, though if this is not available, a head light is worn. The injection syringe is of a special pattern (Fig 78). It can be used with one hand, and the needle is attached by a firm catch, lest the pressure required for the injection of an oily medium suddenly and forcibly project the needle from the syringe. The needle is long and is provided with a shoulder so placed that too deep a penetration of the rectal wall is rendered impossible.

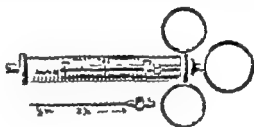

FIG 78.—Gabriel's syringe for injecting hemorrhoids

A solution of phenol 5 per cent in almond oil is used and 2 to 5 c.c. are injected at once. Alternatively a 10 per cent solution is used, but of this not more than 10 to 15 minims for one hemorrhoid. The former solution is to be recommended.

The warmed and lubricated speculum being introduced, the obturator is removed, and the positions of the hemorrhoids are noted. Usually three larger, primary piles are present situated at 8, 7 and 11 o'clock around the circumference, 12 being the anterior median position, and between these, one or two smaller swellings may be seen. The exact position of the former piles being noted, the speculum is

advanced the needle is inserted immediately above one of them through the mucosa, the bevel being faced outwards, and the appropriate amount of solution is injected. A rounded submucosal swelling results, this is repeated for one of the other swellings at the same sitting. The injection is thus perivenous and above the hæmorrhoid. Examination one week later, when the next "sitting" takes place, reveals a firm indurated area, with disappearance of the varicosity.

Radical Treatment of Hæmorrhoids.—This is required where hæmorrhoids are epithelialised, prolapsing, or are associated with some other benign anal lesion. Ligation and excision is the operation of choice.

The bowel is prepared during the three days previous to operation by the taking of a light diet, a rectal washout being given about two hours before going to the theatre. Low spinal or local anaesthesia following a morphine-scopolamine injection are both satisfactory modes. Otherwise a general anaesthetic including ether is required. For local anaesthesia, the patient is placed in the right lateral position with the knees drawn up and the buttocks projecting over the edge of the table. A wheal of procaine 1 per cent is made subcutaneously in the mid line 1 cm in front of the anus and another 1 cm behind it. A finger is then passed into the anal canal and a long needle attached to a 20-c.c. syringe containing 1 per cent procaine is entered through the posterior wheal. Guided by the finger in the anal canal, the needle is made to pass into the external sphincter and 5 c.c. of solution is injected on each side so that the posterior half of the muscle is infiltrated. The same procedure is adopted for the anterior half of the sphincter 20 c.c. in all being used. Usually this gives sufficient relaxation and anaesthesia for the excision of piles though a small additional injection may be required into the tissues around large hæmorrhoids.

The patient being now placed in the lithotomy position, the anal sphincter is slowly dilated digitally. Excessive stretching is unnecessary. The three primary piles are dealt with first of all, commencing with the most posterior. A pair of pile forceps is placed upon the projection and the muco-cutaneous junction is divided with scissors. If a redundant skin tag is present this is included in the first incision. A short pedicle containing the dilated vein and its accompanying artery with some areolar tissue is obtained. This is transfixed with catgut (No. 2 chronic), and then firmly ligated. The projecting hæmorrhoid is excised, leaving a generous cuff of tissue below the line of ligature. The remaining two primary, together with any enlarged secondary, piles are similarly treated. It is of importance that, when the operation is completed, a strip of intact mucosa should separate adjacent ligated vessels. An ounce of sterile vaseline is introduced into the rectum, and a small tube carrying a length of ribbon gauze wound around its middle third is introduced through the anal canal. It is so placed that with sphincter tone returning the gauze-covered area is gripped and comes in contact with the area of operation, diminishing oozing therefrom, and allowing the passage of flatus.

After-care—An injection of omnopon is given post-operatively and repeated occasionally during the first 86 hours. Fluids only are taken by mouth until the end of the second day, when the first full dressing is done. Four or five ounces of sterile and warmed olive oil is injected through the tube into the rectum. A few minutes later the tube with surrounding gauze is removed. An aperient is given on the fourth day and the diet increased as the bowel becomes regular. The anal canal is irrigated daily with saline and after each action of the bowel. Sitz baths are given daily after the fifth day, and liquid paraffin is taken by mouth.

Should hæmorrhage occur shortly after the operation, and the bleeding point not be evident the rectum should be packed around a firm rubber tube so that even pressure is exerted upon the area of operation. Retention of urine not infrequently follows the operation (p. 238)

Prolapse, Thrombo-phlebitis, and Strangulation of Internal Hæmorrhoids

Prolapsed piles must be replaced by steady pressure with the vaselined finger. Strangulated and thrombosed hæmorrhoids must on no account be treated by



FIG. 70 —
Strangulated internal hæmorrhoids with thrombosis.

active surgery. If it is impossible to replace them, rest in bed with the foot raised is required, fomentations being applied to the mass at the anus. Fluids only are given by mouth and liquid paraffin is administered, the œdema usually subsiding and the piles becoming reducible though sloughing occasionally occurs (Fig. 70). Subsequent injection, when the condition has subsided, will be required, this bringing about the final fibrosis of the degenerate hæmorrhoid.

It is important to remember that operation in the acute stage of strangulation and thrombosis encourages local infection, and may initiate portal pyæmia.

Fissure

A fissure in ano is an extremely painful ulcer within the anal canal. It is frequently in the mid line posteriorly, and its site is marked by a small œdematous tag at its lower end at the anal margin, the 'sentinel pile' (Fig. 80 1). In its early stages a fissure is shallow and may be little more than a split in the inner lining of the canal, later however it becomes

surrounded by induration, with hardened edges and acutely sensitive base. The anal sphincters are in tight spasm, and the diagnosis is made on the history, for local examination without anesthesia may be well nigh impossible.

In its early stages a fissure can be cured by the

FIG. 80.—The operation for anal fissure.

injection of proctocaine into the sphincter beneath it. A small pledget with cocaine 10 per cent having been inserted for a few minutes into the anal canal a wheal of procaine 2 per cent is made one inch posteriorly. Into this a needle attached to a 10-c.c. syringe containing proctocaine solution is passed, a finger being introduced into the anal canal as a guide. The needle enters the external sphincter deeply, 2 c.c. being injected beneath the fissure and 2 c.c. on each side.

The spasm of the muscle is felt to diminish at once, and pain is relieved. By this means not only is pain abolished for a prolonged period but locally rest is obtained for the inflamed area by the relaxation of the sphincter. Fissures not yet indurated heal by this means, though two or more "sittings" may be required. In the intervals, pure ichthyol is applied to the base of the fissure on alternate days. The older method of simple stretching of the sphincter under anesthesia is occasionally a useful measure, where injection is not available, or where the sphincters have become fibrotic from long-continued spasm.

Radical Treatment (Fig. 80) is carried out in fissure of a slightly later stage, when induration around and hardened edges render healing unlikely by other means where an œdematous sentinel tag is present, or fistula complicates it. Local, low spinal, or general anesthesia is employed, as described for hæmorrhoids. With the patient in the left lateral or lithotomy position, the sphincter is gently stretched, until the fissure becomes evident. The ulcer is excised, the wound going down usually to the sphincter. The outward extremity of the wound is continued beyond the anal margin broadening for a short distance into the surrounding skin. All hard indurated irregular, or overhanging edges are trimmed away the indurated superficial sphincter fibres are divided and a flat and smooth area remains which heals by granulation. A tube is inserted into the canal and a small flat dressing of gauze tucked in between the tube and the wound.

An application of 40 per cent tannic acid in flavine solution or one of flavine with liquid paraffin is applied daily and is inserted within the anal canal.

The general routine after operation resembles that following a hæmorrhoid operation.

Fistula in ano

In anal fistula results from imperfect drainage of an abscess in the region of the anal canal. An abscess here may be situated superficially at the anal margin and is then peri anal it may be submucous, within the canal, or it may be ischio rectal within the fossa. In the last situation the lesion is usually acute of *B coli* origin though occasionally a tuberculous abscess arises from the breaking down of an ischio rectal gland. An active tuberculous lesion is then usually present elsewhere in the body, and occasionally a pelvi rectal abscess above the levator ani occurs.

An acute abscess requires adequate drainage as soon as diagnosed otherwise the development of fistula is certain.

A Peri-anal Abscess (Fig 81, 5) needs cruciate incision the corners of the flaps being cut away, leaving a perfectly flat surface without overhanging edge to heal by granulation. A submucous abscess requires similar treatment after dilatation of the sphincter. In addition in the former case the wound must be prolonged outward beyond the anal margin for a short distance into the surrounding skin, as in operation for fissure.

An Acute Ischio-rectal Abscess (Fig 81, 1) is opened under general or spinal anaesthesia. A generous cruciate incision is made over the swelling the pus is evacuated fibrous septa within the cavity are broken down the corners of the flaps are excised and the wound is rendered as flat and open as possible. The healing of the lesion is carefully watched dressing by plugging being avoided lest pockets or deep tracks form. Daily irrigation with hydrogen peroxide solution and eusol is followed by the laying on of gauze soaked in the latter so that even granulation from base to surface is encouraged. Failure to drain a collection in this region results in the

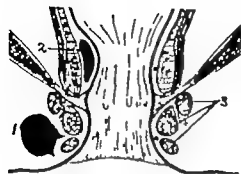

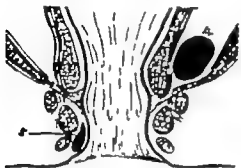

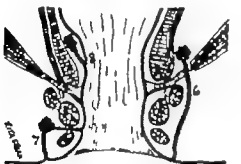

FIG 81.—Ano-rectal abscess and fistula resulting from it

- 1 and 7 ischio-rectal abscess.
- 2 and 8 submucous ano-rectal abscess.
- 3, the external sphincter
- 4 and 6, peri-rectal abscess.
- 5, peri-anal abscess.

discharge of the abscess contents through one or more tracks constituting an anal sinus or fistula (Fig 81, 7)

Fistula

A sinus, or blind fistula, has one opening only, and this may be situated within the anal canal or at the margin of the anus

Frequently more than one opening is found. A simple type, resulting from perianal or submucous infection has one opening within the canal and one at the margin, the track being superficial to the sphincter. This is the submucous or subcutaneous variety. In another type the track passes from an opening within the canal often at the anal intermuscular septum through the

external sphincter; running between two of the muscle subdivisions of the latter to an outer opening by the anal margin. This is the anal variety.

The inner opening is not uncommonly found in the

mid line posteriorly, the track passing through or above the external sphincter, round the anal canal to a point at one side. This is sometimes complicated by a second track passing from the same inner opening around the other side of the canal two openings externally being thus present, one on each side of the anus. This constitutes a horse-shoe fistula, and those tracks having external openings in relation to the posterior half of the anus tend to be of this type.

Additional openings or tracks are sometimes present. An abscess above levator ani pelvi rectal, may result in a track passing through the muscle and through the ischio rectal fossa to the surface.

The treatment of an anal fistula frequently requires careful planning. It is carried out under general or low spinal anaesthesia, with the patient in the left lateral or lithotomy position. The sphincter being dilated a grooved director with a broad blunt end explores the distribution of tracks and openings.

A blind fistula passing superficially to the external sphincter is rendered complete by thrusting a director along it and causing this to perforate the mucosa of the anal canal. The track is then laid open on to the groove from end to end and the edges and base of the track are excised. The wound is prolonged into a broad outer extremity into the skin around the anus the whole being left smooth and flat.

A complete submucous fistula is similarly treated. A fistula penetrating the external sphincter must be carefully approached. If a portion only of the muscle is below the track, the latter is laid open from end to end upon a grooved director with division of the muscle fibres involved. As before the edges and base of the track are excised and the wound extended outwards. If more than one third of the sphincter is below the track, a two-stage operation should be done. The first division of all or a major part of the muscle result in the retraction of the cut ends, with their

subsequent union by loose fibrous tissue, and incontinence result

The Two-stage Method —At the first operation the track is laid open from its outer end only as far as the edge of the sphincter, which remains intact across the rectum. The outer part of the track is excised and the wound prolonged outwards, as above. A length of No. 4 silk is passed along the remaining inner end of the fistula by aneurysm needle and the strand is tied around the sphincter just sufficiently tightly to constrict it. By its presence during the succeeding week or ten days, the strand provokes local inflammatory reaction with adherence of the sphincter fibres to surrounding tissues. At the end of that time, a little local anæsthetic is injected and the inner end of the fistula divided by cutting through the sphincter fibres at the site of the ligature. The track is now completely laid open and retraction of the divided sphincter is avoided.

In horse shoe fistula, a similar process is used. Each lateral track is opened up widely, from the outer opening, the edges and base of the track being carefully excised. One or more silk ligatures are passed round the sphincter where this is penetrated, and the latter is divided some days later. An extensive wound usually heals well if it is rendered as flat and smooth as possible.

Complicated fistulæ may require three or more operations before all tracks can be safely laid open. Wounds must not be plugged dressings of eusol or iodoform being laid on daily. Fistulæ resulting from levator infection passing to the exterior through the levator ani cannot be opened completely for division of the inner sphincter is followed always by incontinence. The track is excised upwards from the lower aperture a wide opening being made below the diseased track is followed and removed until the levator ani is passed. The upper part is cauterised.

ACUTE INFECTIONS OF THE HAND

The Anatomy of the Mucons Sheaths and Fascial Spaces

The spread of septic infection in the hand and its surgical treatment are governed by definite anatomical considerations, and the disposition of synovial sheaths, fascial spaces and planes must be briefly described.

The *digital sheaths* of the index, middle, and ring fingers extend from the base of the terminal phalanx, proximally into the palm, to the metacarpal phalangeal joint. That of the little finger is continued as the *ulnar*, or *main palmar bursa*, broadening at the level of the middle of the metacarpals, and reaching up to a point 1 inch above the anterior annular (transverse arpal) ligament. That of the thumb is continued proximally as the *radial bursa* beneath the anterior nular ligament to a similar level.

Frequently the two bursae communicate beneath the ligament (Fig 82).

Two main *fascial spaces* are present. They are the thenar space and the middle palmar space. The *thenar space* is bounded behind by the adductor pollicis by which it is separated from the first interosseous space on the outer side by the radial bursa surrounding the flexor longus pollicis and on the medial side by a strong septum passing obliquely backwards into the palm from the lateral border of the palmar aponeurosis in front by the muscles of the thenar eminence on the outer side and the index tendons on the inner side. It communicates distally with small



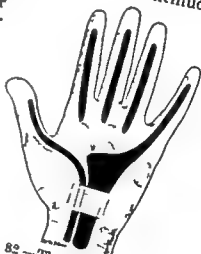

FIG 82.—The tendon sheaths of the hand.

fascial canals along the two lateral lumbrical tendons, being closed proximally and continuous with the first interosseous space between the thumb adductors

The *middle palmar space* is placed behind the ulnar bursa which surrounds the flexor tendons in front of the fascia covering the metacarpals and interossei lying laterally to the hypothenar muscles and medially to the thenar space, and being separated from the latter by the strong fascial septum described above. It is continuous distally with fascial canals along the two medial lumbrical muscles and proximally beneath the anterior annular ligament with the deep space of the forearm

A *dorsal sub-aponeurotic space* is present beneath the extensor tendons as these lie upon the metacarpus

The Treatment of Acute Infections of the Hand

This often demands a judgment of the highest degree. The correct time to operate (if at all) the placing of the incision, the degree of surgery to be practised, and the management and after-care—each of these must be carefully studied if the best result is to be obtained. Indeed failure in one of these respects sometimes results in disaster

The type of infection is of prime importance. *Streptococcus pyogenes* and *staphylococcus aureus* are responsible most frequently. The former often arises in minor wounds such as pin pricks and abrasions and is the more serious. The latter has its origin in local lesions such as follicular infection and is productive of a rather less severe condition. *Streptococcal infection* so often a spreading lymphangitis or cellulitis produces pus when localised by the rising resistance of the patient, a process which occupies a variable time. There is frequently no localisation of pus and incision of such a lesion is quite useless and may be dangerous through the spreading of the infection to areas uninvolved already

The use of penicillin, 15 000 units three hourly, by intramuscular injection will bring about the subsidence of many streptococcal and staphylococcal lesions, and the localisation of others as an abscess which is cured by its evacuation as an abscess therapy is also of great help in this Sulphonamide

Staphylococcal infections localise with pus formation at an earlier stage and there is less tendency for the development of a generalised blood infection. In all cases, pus formation must be awaited before incision is made, and it is in the judgment of the right time for this that skill is especially required.

When surgical methods are to be adopted incision as full as possible, commensurate with the local anatomy must be carried out so that the widest exit is given to the abscess.

After incision has been made, the edges of the wound are kept open by the aid of a short soft rubber drain such as a piece of rubber glove. This is kept in for about 30 hours before removal, and there after no further drainage material should be used. Rubber tubing must be avoided. Further all forms of through-and-through drainage between different incisions should be omitted in the hand this being both unnecessary and productive of adhesions.

Gas and oxygen or pentothal are adequate for small superficial abscesses including those of the pulp of the finger but otherwise incisions in the hands and digits should be made under general anaesthesia other than nitrous oxide. Complete relaxation of the forearm muscles is required and the operation should not be hurried. A procaine block around the base of a finger may be employed for incision of the pulp but other than for this all local anaesthesia, including ethyl chloride spray is to be avoided on account of the devitalising effect upon the adjacent tissues.

Erysipeloid is a common, though infrequently described lesion of the fingers. It occurs in those who.

handle raw meat or fish, and is said to be due to the Bacillus supestifer which enters the skin through a scratch. Around the scratch is an ill-defined swollen erythematous area, associated with itching and a sensation of heat. suppuration does not occur, nor are there constitutional symptoms or lymphangitis. The red area tends to migrate to the base of the finger, to the web and even to an adjacent finger. The condition may persist for two or three weeks and then disappear, but recurrences are not uncommon. Treatment usually advised is the application of warm moist dressings, but this appears to have little or no effect on the course of the disease which is self limited. Surgery is contraindicated, as there is no pus for which to provide drainage. Sulphonamides are useless, but penicillin hastens recovery.

Whitlow

Infection of the finger is either subcuticular, subcutaneous, periosteal or thecal.

Subcuticular whitlow is treated by trimming away the raised epithelium. If, as frequently happens a small opening from the subcutaneous tissues is found, treatment of the deeper infection must be carried out.

Subcutaneous whitlow is an infection of the pulp of the finger. The pulp is subdivided by fibrous trabeculae into numerous compartments, and suppuration

is early associated with a rise in tension in the part. Thus the bony phalanx may be early attacked and may necrose and delay in treatment or injudicious incision is liable to spread infection to the tendon sheath. Subcutaneous whitlow is treated by a laterally placed vertical incision on a level with the anterior surface of the phalanx terminating a little below the distal joint



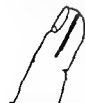

FIG 83—The incision for subcutaneous whitlow

(Fig 83) An incision on both sides may be required, and these are sometimes joined across the end of the finger in a U-shaped incision. The latter addition is if possible avoided for the flap so formed retracts and the terminal scar may be broad and incapacitating. The fibrous trabeculae are broken down with sinus forceps.

Paronychia is a variety of subcutaneous whitlow requiring special treatment. It may arise from small wounds at the side of the nail pus forming around and beneath this. If pus is present beneath the nail, this is avulsed, and a small vertical incision is made on each side from the medial and lateral corners of the nail bed proximally into the subcutaneous tissues. By this means a small flap is raised a strip of rubber glove is placed beneath this and changed daily. Where one side is affected only the nail is split vertically by passing the blade of sharp-pointed scissors beneath it and the affected half removed. One incision from the corner of the nail bed being required. Where the distal part of the nail is intact the nail is divided transversely and the proximal part and root only avulsed. A flap is raised as before. The patient has thus saved to him the useful function of the nail while the new structure is growing.

Thecal Whitlow—Infection of the tendon sheath commonly arises by extension from a subcutaneous whitlow or from penetrating injury of the finger. It may occasionally result from injudicious incision into the pulp of the finger especially by a badly placed ventral incision carried too far proximally. The finger becomes uniformly swollen, the swelling extending into the palm. The part is reddened and painful both flexion and extension of the finger at all joints being resisted. Incision is carried out on the side of the finger nearer the palmar than the dorsal surface the whole length of the sheath being laid open from the terminal joint up into the palm for fully an inch

above the root of the finger. Sometimes the incision is interrupted at the level of the proximal interphalangeal joint, thus preserving the skin flexure at the level of that joint (Fig 84, 4 and 6)

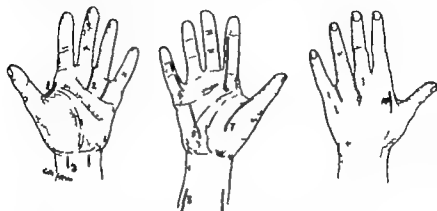

FIG 84—Incisions for infections of the hand.

- | | |
|---|-------------------------------|
| 1 and 10, for thecar abscess. | 5, for ulnar bursitis. |
| 2, for middle palmar space infection. | 7 for radial bursitis. |
| 3, incision of upper extremities of radial and ulnar bones. | 8, for deep space of forearm. |
| 4 and 6, for thecar abscess. | 9 for humeral abscess. |

Ulnar or Palmar Bursitis (Fig 84 5)

Infection of the tendon sheath of the little finger may readily spread to the ulnar bursa, with which it is continuous. In such case the digital swelling and tenderness is continuous into the palm, which is swollen below the anterior annular ligament, and may extend above this for an inch or more. Flexion and extension of all four fingers is extremely painful and actively resisted. There is cedema of the dorsum of the hand.

When the whole bursa, including the sheath of the little finger is affected the digital part is opened throughout its whole length on the inner side and the incision prolonged into the palm to a point just distal to the anterior annular ligament. The superficial palmar arch crosses the ulnar bursa in a

transverse line crossing the palm at the level of the web of the fully abducted thumb and should be secured. A further incision may be made vertically from the proximal border of the anterior annular ligament (corresponding to the distal skin crease at the wrist) upwards for an inch in line with the foregoing incision (Fig 84, 3). The bursa is thus laid open above and below the ligament, and can be irrigated through with normal saline. It is sometimes found that the distal part only is involved, thus being the result of a narrowing of the bursa as it passes beneath the anterior annular ligament, adhesions forming at this point. Incision is then confined to the distal part of the bursa.

Radial Bursitis (Fig 84, 7)

The whole or part of the radial bursa is sometimes acutely infected and organisms may reach it by extension from a subcutaneous whitlow of the thumb or by penetrating wound or by extension from the ulnar bursa. The latter route of infection is unusual, for communication between the two bursae is small and present in only about 50 per cent of subjects. The thumb is uniformly tense swollen and painful; the terminal phalanx is held partially flexed, the middle extending to the radial side of the palm and sometimes above the anterior annular ligament to the lower forearm. All thumb movements especially flexion and extension are painful and actively resisted and there is tenderness all along the palmar aspect. The bursa is opened through an incision commencing at the level of the distal joint of the thumb on the inner side and passing upwards to the palm along the inner side of the thenar eminence. It must terminate at a point not less than 1 inch distal to the lower crease at the wrist lest the branch from the median nerve to the thenar muscles be divided. This crosses the radial bursa just beyond the anterior

annular ligament. When the infection has reached the proximal end of the bursa, a further incision is required above the ligament vertically placed an inch in length and extending to the distal wrist crease on the radial side of the middle line (Fig 84, 8)

Infection of the Thenar Space (Fig 84 1 and 10)

A radial bursitis if unrelieved by incision, may spread to the thenar space, in the lateral boundary of which the bursa is placed. From this point pus may spread backwards between the two parts of the adductor pollicis to the first interosseous space or distally along the two lateral lumbrical tendons to the dorsum of the hand at the base of the index finger. Infection of the thenar space may also result from subcutaneous infection of the hand or from penetrating wound. There develops a tense and painful swelling to the medial side of the thenar eminence filling out the web between thumb and index finger and producing marked oedema of the dorsum of the hand.

A vertical incision is made on the outer side of the second metacarpal on its dorsal aspect, forceps being passed forwards through the interosseous space into the thenar compartment. Alternatively an opening may be made along the web between the thumb and index finger on the ventral aspect, forceps being thrust upwards into the space in front of the adductor pollicis. A disadvantage of this incision is that a degree of contraction of the scar may lead to a subsequent limitation of the freedom of thumb movements. An abscess within the first interosseous space is opened by the same incision.

Middle Palmar Space Infection (Fig 84 2)

This condition results from direct spread from an unrelieved ulnar bursitis from rupture of an infected digital sheath, or following wounds of the palm. There is produced the typical "fat hand" tensely

swollen and generally painful in the centre with filling out of the interdigital clefts oedema of the dorsum, and immobility of the fingers.

The space is opened through parallel vertical incisions starting at the webs on each side of the middle and ring fingers and extending into the palm for 1½ inches. Forceps are thrust upwards into the middle palmar space.

As in the case of infection the process in the middle space may spread along the medial two lumbrical tendons to the dorsal aspect of the hand, pus present on either side of the base of the middle or ring fingers. This constitutes a lumbrical abscess and is opened through a vertical dorsal incision over the swelling extending up to the base of the web (Fig 84 9).

Infection of the Dorsal Sub-aponeurotic Space

Pus in this position is uncommon though swelling and oedema are very usual resulting from the presence of infection in the palm. A dorsal abscess arises from subcutaneous local infection as a result of open wounds or from spread from a lumbrical abscess. It is opened by an incision on one or both sides of the extensor tendons vertically placed.

Deep Infection of the Forearm (Fig 84 8)

An unrelieved ulnar or radial bursitis or a middle palmar space infection sometimes spreads proximally in which case an abscess forms beneath the flexor sublimis digitorum and upon and between the flexor profundus and the flexor pollicis longus. This is opened through an incision on each side of the forearm on a plane level with the anterior surfaces of the radius and ulna, forceps being passed into the abscess from each side beneath the superficial tendons.

After-treatment

Rest in all cases is demanded both before and after operation and whether this is carried out or not

Thus immobilisation of a finger by a light malleable aluminium splint in a partially flexed position is to be recommended in thecal infection. This is the position of comfort for the patient, and allows the later mobilisation for the breaking of adhesions to be more effectually carried out. In palmar infection, a small and light plaster dorsal splint may be used, the wrist being very slightly dorsiflexed and the aluminium finger-splint incorporated in this. Splintage should not be used unless it brings comfort for the patient.

The great value of penicillin in the pre and post-operative phases is repeated and emphasised.

Local applications have little benefit and are unnecessary if incision has been adequate. After removal of the rubber drain a sterile paraffin dressing is applied, being changed every two or three days. The less dressing and inspection of the wound the better. An occasional hypertonic saline bath may clear away crusts and allow the exit of a localised collection of pus, but they should be infrequent. Bier's passive congestion is unnecessary in a patient whose normal reparative processes are active and whose resistance has risen sufficiently to form pus.

In thecal and palmar infection, when the condition is subsiding steadily after incision, active finger movements are encouraged after the fifth day and passive movements given after the seventh. If residual stiffness is marked, the fingers should be put through a full range of movement under general anaesthesia.

Sloughing of tendon may be the cause of delay in healing or of sinus formation and is treated by removal of the affected tendon. The finger is thereby rendered much less useful, and may require amputation later should it incapacitate the patient in his work. Necrosis of a phalanx is treated by sequestrectomy at the appropriate time with, if required, a suitable trimming of the finger.

OTHER MINOR OPERATIONS ON THE HAND

Dupuytren's contracture is a deformity due to contracture of the palmar fascia. It usually affects the ring finger first though the little and middle fingers may also be involved later. The metacarpophalangeal and proximal interphalangeal joints are flexed but the distal interphalangeal joints are unaffected. Although the results of operative treatment are disappointing, and recurrence of the deformity readily occurs multiple subcutaneous division of the contracted fascial bands does sometimes prove satisfactory. General or local anaesthesia may be used. A point is chosen where the skin is not adherent to the fascia and a small tenotome is inserted between the two, dividing the thickened band from before backwards. The knife must not be carried too deeply, or the flexor tendons may be damaged. Too much straightening of the finger at once is to be avoided, as the skin easily tears and it is best to divide the fascia in five or more places at a time. After operation a splint should be worn for a week or so when exercises can be begun and the splint only worn at night. Recurrence up to long intervals after an initially successful operation is not uncommon. For the more severe degrees of contracture a more major procedure may be needed the scar tissue being freely excised, the fingers straightened and the resulting defect filled by a whole thickness graft.

Foreign Bodies

The removal of foreign bodies from the hand and elsewhere presents a problem different in each individual case and no set procedure can be recommended. The line of approach must be planned with due regard, lest some important anatomical structure be damaged. Operation is apt to be of unexpectedly prolonged duration and this must be remembered in

Operation is required chiefly for secondary arthritic changes or for a painful bunion. A tourniquet is applied above the knee and an incision is made along the inner border of the toe, exposing the metatarsophalangeal joint. The ligaments of the joint are divided and the base of the proximal phalanx is dislocated into the wound and then excised with bone forceps. The osteophyte on the inner side of the metatarsal head is chiselled away, and the toe is straightened. A small amount of redundant skin can be excised and the wound is closed. The toe is bandaged to keep it straight, and afterwards suitable shoes with straight inner borders must be provided. This radical operation is indicated when there are arthritic changes present but if a bunion is the sole disability, it is often wise, especially in the elderly, to neglect the valgus deformity and to restrict operation to removal of the bunion and underlying osteophyte.

Hammer toe is a deformity in which the proximal phalanx of the toe is dorsiflexed and the middle phalanx is plantar flexed while the distal phalanx may be either dorsal or plantar flexed. As a result the 'knuckle' of the proximal interphalangeal joint projects upwards, and a callosity develops on the dorsum of the joint. The second toe is that most commonly affected. Early cases can sometimes be treated by strapping the toe down to a splint, and providing suitable footwear. Operative treatment in later cases must be delayed until any local infection has subsided. The callosity is then excised by an elliptical incision with its long axis transverse. The extensor aponeurosis is divided transversely the joint is opened and the head and neck of the proximal phalanx are removed with bone forceps. Repair of the aponeurosis is unnecessary and suture of the skin completes the operation. The toe is bandaged as to keep the toe straight. The lining is

General

AMPUTATIONS

Amputations in the distal parts of the limbs are most commonly required following an injury. Modern surgery has made great progress in the treatment of wounds, and also in bone-grafting and skin-grafting so that primary amputation is indicated with far less frequency than hitherto. Conservatism should be the general rule, though if the blood-supply has been irretrievably damaged this is a positive indication for amputation. Less frequently amputation may be needed in cases of infection and of new growth.

The level of the amputation requires careful consideration in relation to prosthesis. An artificial hand is a poor substitute for the natural hand, so that there one should aim for the minimal sacrifice of tissue, keeping especially as much of the thumb as is possible. In the lower limb on the contrary the aim is to provide the ideal stump for one of the standard types of artificial limb.

Amputation flaps are so shaped that their blood supply is adequate, that they cover snugly the end of the bone without either tension or redundancy, and that the resultant scar lies where it will not be exposed to friction from the artificial limb. In length they should be $1\frac{1}{2}$ times the diameter of the limb at the amputation level, and they should consist of skin, superficial fatty tissue and deep fascia only. It is convenient to use a tourniquet in most cases the limb being elevated for a few minutes before its application. The periosteum of the larger bones such as the radius and ulna should be removed from the terminal inch of the bone, and the edges left smooth and regular. Nerve trunks, including digital nerves should be drawn down and divided as high as possible. The larger amputation wounds are always drained; this is not essential below the wrist or in the case of the toes.

Amputation through the Fingers

This should, if possible be carried out through the bone distal to a joint, rather than through the articulation, so that flexion and extension of the terminal fragments are retained. If infection is present, a trans articular amputation should be performed. The exact levels of the joints of the fingers and thumb should be studied.

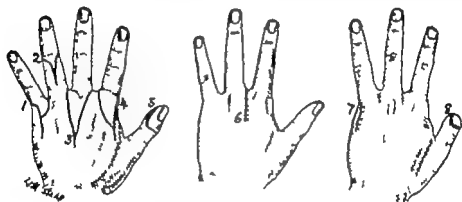

FIG. 86 —Amputations through fingers and thumb

- 1 and 7, lateral flap for index or little finger
- 2, dorsal racquet for finger
- 3 and 6, racquet for middle or ring finger conserving interdigital cleft.
- 4, racquet (dorsal-lateral) for index.
- 5 and 8, palmar flap for distal phalanx ventral.

The Terminal Phalanx (Fig. 86 5 and 8)—A single palmar flap is cut by transfixion. The scalpel is passed through the finger from side to side at the level of the terminal joint, on the ventral aspect of the bone and directed distally. The flap is cut. The proximal ends of the incision are then joined across the dorsum of the digit the joint is opened and the amputation completed. The flap is sutured in position.

The Middle of the Finger—This is conveniently carried out through an oval incision forming a single palmar flap. The point of section of the bone is marked on the surface and the incision begins at this

level dorsally, it passes obliquely across each side of the finger going down to the bone, and is completed on the ventral surface so that the length of the flap is a little greater than the diameter of the finger. The flap is dissected up, and the phalanx divided just below the base leaving the flexor and extensor tendon attachments. If it is impossible to save the base of the second phalanx, the dorsal and ventral tendons are cut a little below the joint and turned aside the articulation is cut through and the tendons sewn together over the end of the proximal phalanx. Thus an extension deformity of the stump is avoided. If this cannot be done the amputation must be at the level of the metacarpo-phalangeal joint.

Alternatively to the above oval incision, double antero posterior or lateral flaps or a racquet (Fig 86, 2) may be employed, according to available tissue.

At the Metacarpo-phalangeal Joint—This is conveniently performed through a racquet incision passing ventrally round the finger at the level of the joint and being continued into a vertical dorsal limb on the metacarpal head and shaft. The flap is raised front and continued around the sides of the finger until the joint is reached. The tendons are divided the joint cut through and the finger removed. In non-manual workers where strength of grip is not the primary consideration, the metacarpal head is removed the bone being sawn through its neck. The hand is thereby rendered more shapely.

A modification of the racquet for the middle and ring fingers is that described by Sherwood. The incision passes round to the sides of the finger crossing the web on one side close against the finger to be removed, and through the other web against the base of the adjacent sound finger. The vertical limb of the racquet is dorsally placed ventrally the cut dips proximally in a short V. The metacarpal is divided at its neck, and accurate suture of the wound results

in the reconstruction of the interdigital cleft. A better cosmetic result is obtained (Fig 86, 3 and 6).

In the cases of the index and of the little finger, a single U shaped flap may be used with advantage, placed on the radial side in the former and on the ulnar side in the latter (Fig 86, 1). The incision commences over the dorsal surface of the metacarpal neck, passes downwards well on to the side of the proximal phalanx, then turning forwards and up again to a point on the palmar aspect opposite to that of the commencement. An incision connecting these two points is made around the base of the finger through the web. The cut is carried firmly down to the bone, the flap is dissected up and the metacarpal head with the finger is removed.

Alternatively, in these digits a racquet may be used the vertical limb being on the radial side in the index, and on the ulnar side for the little finger.

Amputation of the Thumb through the Metacarpal

This is carried out, if possible, by the use of a wide semicircular palmar flap cut from the thenar region of the hand. The scar is thus brought well back to the dorsum. The flap is raised, a connecting cut is made across the web the adductor, short flexor and short abductor of the thumb are divided near their insertions and the metacarpal sawn through. The above muscles are then sutured to the extensor expansion on the dorsum over the stump of the divided metacarpal and the flap stitched in position.

Amputation through the Hand

No set procedure can be described. The conservatism that is essential in dealing with injury here necessitates a special treatment for each case, depending on the extent of the lesion.

Amputation at the Wrist

Disarticulation at the wrist leaves a bulbous stump. It has the advantage that supination and pronation are retained, by virtue of the intact lower radio ulnar joint. A function of definite advantage where an artificial appliance has to be worn.

Where possible, the effort should be made to conserve part or all of the carpus, and the result is improved where the bases of these metacarpals with tendon insertions are retained in addition. If the latter is impossible attachment of the flexor and extensor tendons to the carpal bones is of advantage. The movement at the wrist and carpal joints, which is thus preserved is of great advantage, whether an artificial hand is to be fitted or not.

The operation is carried out by using, if possible, a single flap cut from the palm though injury may necessitate the utilisation of irregular flaps.

Amputation through the Forearm (Fig 87)

A stump measuring 7 to 8 inches from the tip of the olecranon gives the best results. Division of the ulna leaving less than its upper 8 inches, gives a stump to which the fitting of an artificial limb is impossible for in flexion it scarcely extends beyond the level of the anterior surface of the arm. In the lower third of the forearm the flaps are often ill nourished and there is a tendency to union between the divided ends of the radius and ulna.

It is convenient to use double flaps, equal in length, which give a terminal transverse scar. In making the bone section, the limb should be in a position of full supination so that the radius and ulna are divided at the same level. Section of the bones below the level of the pronator radii teres leaves a stump in which pronation and supination are possible. Division above this level results in a permanent state of supination. In making the bone section the re

traction of the muscle upwards is conveniently made with a three tailed gauze retractor, the centre tail being passed between the bones. The periosteum is removed from the lower $\frac{1}{2}$ inch of the ends of the



FIG 87 — Amputation through forearm. Level of bone section is indicated

bones, and the edges rendered smooth. The ulnar, median, radial, anterior and posterior interosseous nerves are drawn down injected with alcohol crushed and divided. The flaps are sutured in position.

Amputations in the Lower Limb

The amputation of toes is carried out through a dorsal racquet incision in a manner similar to that used for fingers. The heads of the metatarsals are always retained.

Amputations at a higher level must be considered in relation to prosthesis. Syme's amputation, which gives an end bearing stump is the only exception. Artificial limbs are now standardised and amputation through the tibial or femoral site of election will produce the optimum stump on which to fit respectively a below knee or an above-knee limb. Amputations at other intermediate levels are consequently no longer practised and are only of historic interest.

Syme's amputation may be employed in gross injury to the foot distal to the malleoli where sufficient skin remains posteriorly for the fashioning of a

flap It produces a good end bearing stump with a tough well nourished skin flap For this reason it may be preferred in a working man who does not wish because of expense or occupational hazard to rely upon an artificial limb The stump however does not admit of fitting a proper artificial foot, and a disc of leather ('elephant boot') is all that can be worn Consequently it is often better to amputate through the tibial site of election so that a good prosthesis be fitted



FIG 88.—Syme's amputation

The patient lies on his back with the lower 1 of the leg and foot projecting beyond the end of the table, and a tourniquet is applied around the lower thigh The surgeon stands at the end of the table and makes an incision across the under surface of the heel from the tip of the external malleolus to a point $\frac{1}{2}$ inch below and behind the tip of the internal malleolus This incision goes right down to the bone, and its line lies about $\frac{1}{2}$ inch more posteriorly than the direct path between these two points The foot is now fully plantar flexed and the ends of the incision are united by a further incision straight across the front, severing everything down to the ankle joint The ligaments of the ankle are then divided at first in front then at the sides and finally posteriorly strong plantar flexion being maintained meanwhile This leaves the foot only attached by the posterior heel flap and careful dissection, with the blade of the knife turned always towards the bone is required to free the flap from the os calcis without button holing it The soft structures surrounding

the stump are then drawn upwards, and the lower end of the tibia with the malleolus and the fibular malleolus are removed by a transverse saw-cut immediately above the articular surface of the tibia. The posterior and anterior tibial nerves are pulled down, crushed, ligated and divided as high as possible. The anterior and posterior tibial vessels and the saphenous veins are tied and the tourniquet is removed. The flap is finally sutured in position, with a small drain inserted into each corner of the wound for 24 hours.

Amputation at the Tibial Site of Election

The site of election for amputation through the tibia is 7 inches from its upper end or "a good hand's breadth" below the tibial tubercle. A stump longer than 7 inches is of no advantage in fitting an artificial limb and its relatively poor blood supply may be a constant source of trouble even calling for subsequent reamputation. Less than 4 inches of tibia does not provide sufficient leverage for the prosthesis and amputation through the thigh is preferable.

The resultant operation scar must not be situated over the anterior aspect of the tibia. Antero-posterior flaps with the anterior twice the length of the posterior give the most satisfactory result. If lateral flaps have to be used because of the nature of the wounds they should be unequal, the external being preferably longer than the internal, but care must be taken to see that the resultant scar is well below the internal tuberosity of the tibia. A long single flap is apt to slough at its extremity.

A tourniquet is applied above the knee, and the proposed site of tibial section is marked on the skin. With their base at this level the flaps are cut, so that their combined length is slightly in excess of the diameter of the limb. They consist of skin superficial fascia and deep fascia only and their corners are

rounded. The muscles are divided just above the level of bone section, and the soft parts are drawn up by a three-tailed gauze retractor. The periosteum is stripped with a raspator from the bones at the amputation level and for an inch above. The fibula is sawn through first, so that it will be divided 1 inch higher than the tibia. Next an oblique cut, downwards and backwards, is made in the anterior border of the tibia to a depth of $\frac{1}{2}$ inch. The saw is then withdrawn, and a fresh transverse cut $\frac{1}{2}$ inch lower down divides the tibia. Between these two cuts a small wedge of bone is thus removed, thereby beveling the sharp anterior border of the tibia. The anterior and posterior tibial arteries are secured, and then the tourniquet is released and any further bleeding points are dealt with. The main nerves are crushed, ligated and divided at as high a level as possible. The flaps are sutured with a small rubber drain inserted in each angle for 24 hours. The stump should be immobilised on a back splint for a week after operation.

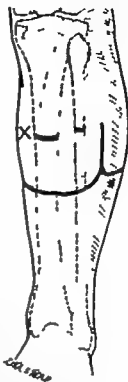

FIG 89—Amputation at site of election in lower limb

Amputation at the Femoral Site of Election

The site of election for amputation through the femur is 10 or 11 inches below the tip of the great trochanter. Longer stumps have a poor blood supply and also lead to difficulty in fitting an artificial knee. Shorter stumps are practicable, though less efficient, and if very short, will require the tilting table type of limb. It is best to use a single anterior

oval flap, which will result in a posterior transverse scar lying about $1\frac{1}{2}$ inches above the bony stump. In this situation the scar will not become abraded by friction of the limb as it would if it were in front. The hamstring muscles are divided 1 inch above the skin cut, so they shall not become adherent to the overlying scar. When the bone has been divided the linea aspera should be carefully bevelled, so that a protuberant spike of bone is not left posteriorly. The femoral and profunda vessels will require ligature and the sciatic nerve should be pulled down, injected with alcohol and divided as high as possible. The angles of the wound are drained, and the stump is suitably splinted. Flexion of the stump by elevation on a pillow after operation is to be avoided as persistent flexion will interfere later with the satisfactory use of an artificial limb.

CHAPTER X

GENITO URINARY SURGERY

By A. W. BADENOCH, M.A., M.D. Ch.M., F.R.C.S.

INSTRUMENTATION OF THE URETHRA

Anatomy.—The male urethra varies from 0 to 10 inches in length. It commences at the internal urinary meatus at the base of the bladder, and in its first part is surrounded by the prostate gland. It then passes through the triangular ligament lying in the perineum, and becomes incorporated in the corpus spongiosum of the penis. It traverses the ventral aspect of the latter organ to open on the glans at the external urinary meatus. It is arbitrarily divided by the compressor urethrae into anterior and posterior parts. There are three sites at which the urethra narrows: at the external meatus, at the fossa navicularis just internal to this, and as the canal passes through the triangular ligament. At any of these points an instrument may be arrested.

Instruments.—It is of great importance to have a proper selection of instruments in correct gradation and sound condition. Apart from those used in endoscopy, there are two types, hollow and solid.

The hollow instruments, or catheters, are of many shapes, most of which vary only in slight degree. They are made of rubber, gum elastic web or metal. The most generally employed are gum elastic. There are three main types of these: (a) olivary tipped (Fig. 90), (b) coudeé (Fig. 90), and (c) bi-coudeé (Fig. 90). For catheterisation of the normal urethra, (a) or (b) may be employed. In the presence of a

stricture, an olivary tipped is necessary, and in a case of enlarged prostate a coudé or bi coudé. A Harrison's whip catheter (Fig 91) may be an invaluable instrument in dealing with a stricture with false passages

FIG 90—Gum elastic catheters, olivary coudé, and bi-coudé



FIG 91—Harrison's whip catheter



FIG 92.—Tieman's catheter

The solid instruments are known as bougies or sounds the latter term referring to pre-endoscopic days when the instrument was used to sound or explore the urethra and bladder. They are made of metal or gum elastic web and are arranged in sets. It is essential that a series should be graduated and complete. Gum elastic bougies are straight, firm but flexible, and are olivary tipped. Metal bougies are curved at the tip, and have some degree of tapering,



Sc 3

FIG. 93 — Buxton Browne's bougie.



Sc 3

FIG. 94 — Clutton's bougie.



FIG. 95 — Lister's bougie.



Sc 3

FIG. 96 — Guyon's or Béniqué's bougie.

usually through four French or two English sizes. The commonest types in use are those designed by Buxton Browne, Clutton, and Lister (Figs 93, 94, and 95). The Béniqué type has a double curve and is of advantage in certain cases of vesical neck obstruction.

CALIBRATION OF INSTRUMENTS

The size of urethral instruments is rather confusing since there are several calibration scales. Those most

generally used are the French and English. The former is preferable since each size represents the diameter in thirds of a millimetre. The English scale is arbitrary. The following is a comparison of the two scales.

<i>French</i>	<i>English</i>	<i>French</i>	<i>English</i>
1	00	14	7
2			
		15	8
3	0	16	
4			
		17	9
5	1		
		18	10
6	2	19	
7			
		20	11
8	3		
		21	12
9	4	22	
10			
		23	13
11	5		
		24	14
12	6	25	
13			

It will be seen that the sizes can only be roughly compared with each other, and generally speaking the English size is about twice that of the French. When dealing with narrow tight strictures it is advisable to use a French calibrated series since the English increases in size too quickly.

The normal adult male urethra takes an instrument from 10 to 14 English, or from 18 to 25 French size.

Instrumentation.—The patient lies on a couch with the head resting comfortably on a pillow the legs being flat and slightly abducted. The penis is swabbed with an antiseptic lotion such as biniodide

1 2,000 or oxyanide of mercury 1 0,000 The prepuce is retracted and the glans and meatus are thoroughly cleaned In passing a rubber catheter, great attention must be paid to asepsis, since the catheter is in contact with the operator's hands throughout its whole length

The tip of the instrument is thoroughly lubricated—liquid paraffin (sterile) or preferably a water-soluble lubricant, being employed The penis is grasped just below the glans between the fingers and thumb of the left hand, and is held almost vertically In passing a gum elastic instrument the tip is inserted into the meatus and gently threaded along the urethral canal Very little force should be necessary If the instrument passes as far as the triangular ligament and is then felt to be obstructed spasm is probably the cause By waiting a short time and then applying a little pressure the spasm almost always relaxes and the instrument slips through the prostatic urethra into the bladder

In passing a metal instrument, on account of the curve, the manoeuvre is slightly different The penis is lifted up as before, but the instrument is held with the shaft lying horizontally and parallel to the right Poupart's ligament, the tip being downwards The latter is now passed through the meatus and threaded along the canal The handle of the instrument sweeps at first upwards and towards the mid line, but as the beak passes beneath the pubic arch, it is tilted downwards between the thighs Obstruction sometimes occurs at the triangular ligament This may be due to tilting downwards before the tip has entered the membranous urethra or to spasm If due to the latter patience and gentle pressure will succeed.

After instrumentation sulphonamide should be given—sulphacetamide 0.5 gm t.d.s for 7 days This applies after cystoscopy as well as after the passage of bougies and catheters

IRRIGATION

(a) **The Urethra**—This used to be employed as a routine in the treatment of urethritis. It is still of value in non-specific infection which does not respond to chemotherapy. The apparatus consists of a reservoir connected by a length of rubber tubing to a nozzle. The flow from the reservoir should be controlled by a clip on the tubing. The nozzle is rounded at the tip and is provided with a shield to prevent splashing (Fig 97). Various lotions are employed, those commonly used being potassium permanganate in various dilutions from 1 : 20,000 to

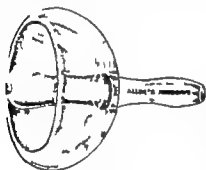

FIG 97.—Harkness's urethral irrigator nozzle

1 : 4,000 and oxycyanide of mercury 1 : 10,000 to 1 : 6,000. The lotion should be warm, 100° Fahrenheit, and the nozzle should be firmly, but not forcibly applied to the external meatus. During the irrigation the flow in the tube is controlled by pressure with the thumb and the index finger. When the anterior

urethra is being washed out, the reservoir should not be more than 2 feet above the level of the meatus. In irrigating the posterior urethra, it should be raised a further 1 to 2 feet.

(b) **The Bladder**—This may be washed out, employing the technique as for the posterior urethra. If



FIG 98.—Irrigating nozzle with stop-cock.

FIG 99 — Thomson Walker's bladder syringe

however there is any residual urine, a catheter must be passed. This may be of any type but obviously, the bigger the lumen the better the wash. Either a syringe (Fig 99) or an irrigator with a pointed nozzle (Fig 98) should be used. It is better to introduce small amounts (3 to 4 oz) frequently than to fill the bladder once or twice. Various lotions are employed over cyanide of mercury 1 : 6000 or a saturated boracic lotion being the commonest used.

ANÆSTHETISATION OF THE URETHRA

Gentle manipulation is probably the most effective contribution to anæsthesia in urethral instrumentation. There are, however, some patients who are extremely sensitive, and in certain procedures such as cystoscopy a local anæsthetic will help. No solution at present in use produces complete loss of sensation. Almost equal in their effect are 5 per cent. novocaine or percaine or Ryall's solution.

Cocaine hydrochloride	gram 0.5
Sodium bicarbonate	" 0.5
Chlorbutol	" 0.25
Distilled water	c.c. 100

Ten cubic centimetres of the solution are introduced into the anterior urethra using a syringe with a suitable nozzle such as that designed by Ogier Ward (Fig 100). The penis is compressed at the end between the thumb and forefinger and the

lotion is then milked along the canal through the compressor and into the prostatic urethra. Another 10 c.c. of the solution is introduced and the penis is clamped just below the glans (Fig 101). The anæsthetic solution is left in the urethra for fifteen minutes. Its efficacy is greatly diminished if it is not allowed sufficient time to act. A sacral block anæsthesia is more efficient than the above method since it diminishes the discomfort—often severe—which is felt on straightening the urethra. For this purpose, a needle 3 to 4 inches long, a 20-c.c. syringe, and 30 c.c. of 1 per cent. novocaine or percaïne are required. With the patient in the prone position the boundaries of the inferior outlet of the sacral canal are identified. These are usually easily felt and consist of the tubercle forming the spine of the 4th sacral segment above and the cornua one on each side of the middle line, below. The point of the needle is inserted midway between the two cornua and a small

amount of anæsthetic is introduced. The needle is now pushed in an upward direction so as to enter the sacral canal. It passes along the canal until its point is felt to impinge on the anterior bony wall, usually at a distance of some 11 inches. The piston of the syringe is withdrawn to make sure that a vein has not been entered and 80 c.c. of anæsthetic is slowly injected. Anæsthesia will occur within 10 minutes. This method of



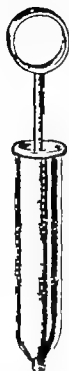

FIG 100—
Ogier
Ward's
urethral
syringe



FIG 101—
Thomson
Walker's
urethral
clamp

anesthesia is rather apt to be followed by pain in the region of the sacrum for 24-48 hours

METHOD OF TYING IN A GUM ELASTIC CATHETER

Unless a catheter is tied in aseptically and precautions are taken to avoid urethritis and an ascending infection the tied in catheter becomes one of the most dangerous methods in urinary therapeutics. Sterile hands, sterile apparatus, and draping the area with sterile towels are essential requirements. If facilities for such are not available, the method should not be employed.

The glans penis is cleansed the urethra washed out and a catheter passed in the usual manner. Sulph. anilamide powder is then dusted on the glans, especially about the meatus. A "penile jacket" is easily made with gauze and tape (Fig 102). It is boiled before use and wrung out in flayine. This is passed on to the penis containing the catheter and the tapes are tied. Over this three sterile pipe cleaners are fixed in the manner shown in Fig 103.

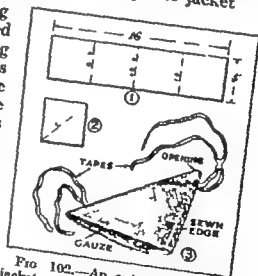

FIG 102.—An antiseptic "penile jacket" made from gauze and tape

On no account should the catheter be allowed to drain into a bed bottle. A well fitting sterile connection permits the attachment of rubber tubing which can be led off to a water seal bottle. In all cases of acute and chronic retention, the bladder in the first instance should be decompressed and there is no better method than

to employ the dropper of a continuous saline apparatus for this purpose (Fig. 103)

URETHROSCOPY

The urethroscope consists of a metal tube cannula through which the urethra can be examined under direct vision. The Swift Joly instrument, which

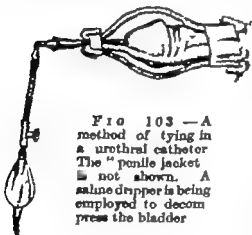

FIG. 103 — A method of tying in a urethral catheter. The "penile jacket" is not shown. A saline dropper is being employed to decompress the bladder.

is the best for routine examination, consists of (a) a series of straight cannulae of different sizes, each fitted with an obturator and a combined optical and lighting system to be attached to the outer end of the cannula after the latter's insertion. The fitting of the two parts is airtight, and there is a tap on the side

of the viewing end to which a bellows can be attached and through which the urethra can be gently distended with air.

Examination.—The patient is prepared as for urethral instrumentation. No anæsthetic is necessary, as the examination, though perhaps uncomfortable, is rarely painful. The urethra should not be irrigated beforehand. A cannula with obturator is selected, so that it will snugly fit the external meatus. It is lubricated and introduced. It should slide in quite easily by its own weight. The obturator is then removed; a sterile swab on a probe is passed and the urethra is mopped dry. If any blood is seen on the swab the examination should be postponed to a subsequent occasion since there is a danger if the urethra is distended, of death occurring from air embolism.

The optical system, which has previously been tested, together with the bellows, is attached to the cannula. The anterior urethra is now gently distended and the canal inspected throughout its whole extent as the instrument is slowly withdrawn.

Indications for Urethroscopy

- 1 As a routine test for cure after urethritis
- 2 When acute urethritis has been treated for 5 to 6 weeks without resolution
- 3 Repeated difficulty in instrumentation when the presence of a false passage is suspected
- 4 Haemorrhage from the penis unassociated with micturition (Note danger of air embolism)
- 5 Foreign bodies in the urethra

The commonest pathological lesions are (a) soft infiltrations (Fig 104 2) and (b) hard infiltration or stricture formation. Soft infiltration when seen at the stage of urethritis when urethroscopy is indicated appears as small pale areas varying in size from a pin head to a lentil, which stand out from the normal mucous membrane, and are therefore better seen in profile. The number varies from one or two, in slight cases up to dozens in a severe case, when the whole mucous membrane may be studded with them. The pouting orifices of the ducts of Littre may be seen, and occasionally a small Littre's abscess.

When a definite stricture has formed it is readily identified (Fig 104 1) as a small opening usually in the central field, with a pale circumference. The latter stands out against the dark background of the deeper urethra.

CYSTOSCOPY

The cystoscope consists of (a) a sheath containing the lighting system with a beak at the end which carries the lamp and (b) a telescope containing the

optical system. The lamp is illuminated from a battery of 6 to 8 volts which is attached to the sheath by a flex.

The bladder may be examined either in the dorsal or lithotomy position. A sand bag not less than 8 inches high should be placed under the buttocks to tilt the bladder more into the horizontal position. The penis is cleansed, and towels are placed around. In some cases an anæsthetic is not necessary, but a local may be given as already described. A low spinal anæsthetic is very satisfactory. The instrument should always be tested immediately before use. The light is fixed at the necessary strength, the telescope thoroughly cleaned and the beak well lubricated. In the female it is easily introduced once the external urinary meatus has been located. The beak is dipped below the symphysis pubis and the urethra straightened. In the male it is a more difficult procedure and requires considerable practice. The penis is held up at right angles to the pubes, and the point of the cystoscope inserted into the meatus. The instrument is then allowed to slide along the urethra almost by its own weight, care being taken that the beak points towards the roof as shown by the indicator or knob at the eye piece. When the compressor urethra is reached, progress is arrested. The eye piece is now gently depressed often below the horizontal when the beak is found to slip past the triangular ligament into the prostatic urethra, and thence into the bladder. The telescope is removed and the faucet inserted. The bladder is irrigated with an antiseptic lotion. When the returning fluid is clear as seen when tested in a glass held up to the light, 6 to 8 oz. of lotion are introduced. If more fluid is used the illumination will not be so good. The faucet is removed and replaced by the telescope. the light is switched on and inspection begun.

FIG 104

- 1 Well marked stricture of urethra
- 2 Numerous soft infiltrations of urethra
- 3 Papilloma of bladder

- 4 Two phosphatic stones in bladder
- 5 Carcinoma of bladder
- 6 Tuberculous cystitis.

optical system. The lamp is illuminated from a battery of 6 to 11 volts which is attached to the sheath by a flex.

The bladder may be examined either in the dorsal or lithotomy position. A sand bag not less than 8 inches high should be placed under the buttocks to tilt the bladder more into the horizontal position. The penis is cleansed, and towels are placed around. In some cases an anæsthetic is not necessary, but a local may be given as already described. A low spinal anæsthetic is very satisfactory. The instrument should always be tested immediately before use. The light is fixed at the necessary strength, the telescope thoroughly cleaned and the beak well lubricated. In the female it is easily introduced once the external urinary meatus has been located. The beak is dipped below the symphysis pubis and the urethra straightened. In the male it is a more difficult procedure and requires considerable practice. The penis is held up at right angles to the pubes and the point of the cystoscope inserted into the meatus. The instrument is then allowed to slide along the urethra almost by its own weight, care being taken that the beak points towards the roof as shown by the indicator or knob at the eye-piece. When the compressor urethræ is reached progress is arrested. The eye piece is now gently depressed often below the horizontal when the beak is found to slip past the triangular ligament into the prostatic urethra, and thence into the bladder. The telescope is removed and the faucet inserted. The bladder is irrigated with an antiseptic lotion. When the returning fluid is clear, as seen when tested in a glass held up to the light, 11 to 8 oz. of lotion are introduced. If more fluid is used the illumination will not be so good. The faucet is removed and replaced by the telescope. the light is switched on and inspection begun.

FIG 104

- | | |
|--|------------------------------------|
| 1 Well marked stricture of urethra | 4 Two phosphatic stones in bladder |
| 2 Numerous soft infiltrations of urethra | 5 Carcinoma of bladder |
| 3 Papilloma of bladder | 6 Tuberculous cystitis. |

optical system The lamp is illuminated from a battery of 6 to 8 volts which is attached to the sheath by a flex.

The bladder may be examined either in the dorsal or lithotomy position A sand bag not less than 8 inches high should be placed under the buttocks to tilt the bladder more into the horizontal position The penis is cleansed, and towels are placed around In some cases an anæsthetic is not necessary, but a local may be given as already described A low spinal anæsthetic is very satisfactory The instrument should always be tested immediately before use. The light is fixed at the necessary strength, the telescope thoroughly cleaned, and the beak well lubricated In the female it is easily introduced once the external urinary meatus has been located The beak is dipped below the symphysis pubis and the urethra straightened. In the male it is a more difficult procedure and requires considerable practice. The penis is held up at right angles to the pubes and the point of the cystoscope inserted into the meatus The instrument is then allowed to slide along the urethra almost by its own weight, care being taken that the beak points towards the roof as shown by the indicator or knob at the eye piece. When the compressor urethræ is reached, progress is arrested The eye piece is now gently depressed often below the horizontal, when the beak is found to slip past the triangular ligament into the prostatic urethra, and thence into the bladder The telescope is removed and the faucet inserted The bladder is irrigated with an antiseptic lotion. When the returning fluid is clear as seen when tested in a glass held up to the light, 4 to 8 oz. of lotion are introduced If more fluid is used the illumination will not be so good The faucet is removed and replaced by the telescope the light is switched on and inspection begun.

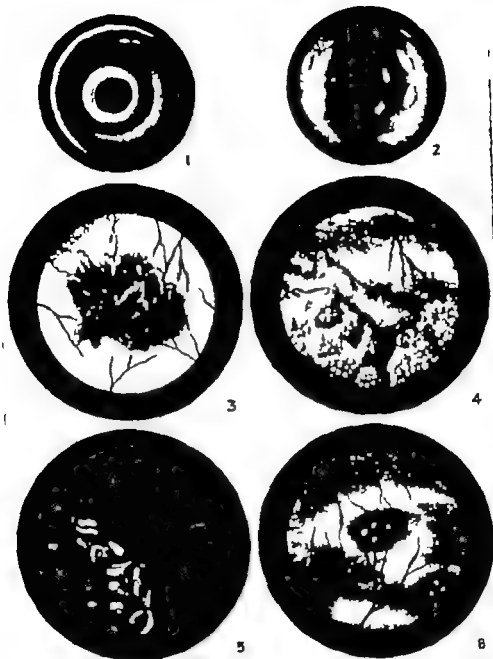

FIG 104

- | | |
|--|------------------------------------|
| 1 Well marked stricture of urethra | 4 Two phosphatic stones in bladder |
| 2 Numerous soft infiltrations of urethra | 5 Carcinoma of bladder |
| 3 Papilloma of bladder | 6 Tuberculous cystitis. |

There are three movements which can be imparted to the beak of the cystoscope. These are (a) introduction and withdrawal (b) rotation, and (c) pendulum or see saw. It is best to begin by examining the posterior wall and trigone since it is the most easily seen, and the part most commonly affected with pathological processes (Fig 105). The cystoscope is turned so that the indicator, and therefore the beak is pointing downwards—the six-o'clock position. It is then withdrawn until the internal urinary meatus is reached. This is shown by the field becoming dark.



Fig 105—View of the interior of bladder showing trigone with internal meatus, ureteric orifices, and inter-ureteric bar.

The cystoscope should now be introduced a short way and slowly rotated to one or other side. The right or left ureteric orifice will come into the field at about seven and five o'clock. Both openings should be inspected and also the area between them. By employing a combination of the movements the whole of the posterior wall should then be examined. This should be followed by an examination of the lateral walls and as much of the anterior wall as possible. The internal meatus should then be examined by a rotary movement of the instrument. The main indications for cystoscopy are

- 1 Haematuria in the absence of casts
- 2 Chronic cystitis
- 3 Suspected calculus or foreign body
- 4 Frequency of micturition, especially in the young
- 5 Enlargement of the prostate. In this condition it is always advisable to perform the examination as

an in patient, in view of the risk of precipitating acute retention

The most frequent pathological lesions are

1 Cystitis, which is shown by reddening and congestion of the mucous membrane with occasionally small ulcerations (Fig 104, 6)

2 New growths either villous papilloma or infiltrating carcinoma (Fig, 104 B and 5)

3 Calculus, which may be single or multiple (Fig 104, 4)

4 Diverticulum

CARE AND STERILISATION OF INSTRUMENTS

All metal and rubber instruments can be sterilised by boiling. Modern cystoscopes are also boilable but these can be adequately sterilised by immersion in oxycyanide of mercury 1 : 6,000 for 30 minutes. Gum elastic instruments are in rather a different category. The most satisfactory method of sterilising these is by formalin vapour. This is the method of choice in institutions where these instruments are in daily use. There are however, reliable gum elastic bougies which can be boiled for one minute at a time up to thirty to forty times. This is the method advocated when the use of these instruments is occasional. The boiling should be timed by a watch and on removing the instrument from the steriliser it should be immersed in cold oxycyanide solution, when it will be found to have regained its stiffness. These instruments can also be rendered sterile by immersion for 30 minutes in oxycyanide of mercury 1 : 6,000 or bichloride of mercury 1 : 2,000. After use all instruments should be washed care being specially taken with hollow instruments to see that the lumen is clear. Flushing under a tapered tap is the best method of effecting this. The instrument should then be dried and resterilised.

COMPLICATIONS OF INSTRUMENTATION

Catheter Fever—After the passage of instruments along the urethra a certain proportion of cases develop fever and rigors. This is due to the invasion of the blood stream by bacteria. If ordinary surgical precautions are taken their occurrence is limited to cases

in which there is already an infection of the urinary tract. The fever appears to depend on two factors—(1) the number of organisms in the urine, and (2) the degree of trauma produced. It usually commences immediately after the first natural micturition following the instrumentation. It manifests itself by a shivering attack, pyrexia, sweating, and a feeling of malaise. Rarely, septicæmia results from the infection.

In the large majority of cases it can be prevented by (1) careful and gentle instrumentation and (2) adequate irrigation of the bladder either before or after instrumentation in all cases of infected urine.

Treatment—The patient should be kept warm, given urinary antiseptics and copious fluids. The bacteræmia usually lasts for only a few hours.

Hæmorrhage.—In a considerable proportion of cases there is a speck of blood after instrumentation, but in certain cases, especially when the surgeon has been rather vigorous, there may be a profuse hæmorrhage. This may also occur if the prostate is enlarged. The patient should be kept at rest on a couch, and usually within half an hour most of the bleeding will have subsided. He should be warned that there is likely to be some blood the next two or three times he passes water but that, provided he can pass water, there is nothing about which to be alarmed. Rarely the bladder fills with blood and the patient develops a clot retention (p. 241).

Injury to the Urethra.—There is always a minor degree of trauma in dilating a stricture. Occasionally in the passage of a metal instrument, when sufficient care is not taken the instrument perforates the urethra, and there have been cases when the tip of a sound or cystoscope has entered the rectum. In such cases immediate cystostomy should be performed.

STRICTURE OF THE URETHRA

A stricture is the replacement of the normal mucous membrane of the urethra by scar tissue. It results from two causes—infection, which is much the commoner, and trauma. The stricture is either single or multiple and in severe cases may affect the greater length of the canal. Certain strictures are easily dilatable, others are dense or cartilaginous and do not respond to this form of treatment.

Diagnosis of Stricture—The patient complains of difficulty in passing urine, that the stream is fine and sometimes that there is some alteration in its shape. The usual age period is 30 to 50 years. There is not much increase in the frequency of micturition but there is usually a history of past urethritis or injury. If a stricture is suspected a urethroscopy will make the diagnosis certain (Fig 104 1), but its presence may first be shown by obstruction to the passage of a moderate-sized instrument. When dealing with the stricture for the first time, it is advisable to use gum elastic bougies. Urethroscopy will have given some indication as to the size of the lumen, otherwise this must be found by trial of different-sized instruments. There are various methods of treating a stricture, but the two simplest are by intermittent or continuous dilatation.

1 **Intermittent Dilatation.**—This, when applicable, is the method of choice. Having passed an instrument, the stricture is dilated through a further four to five sizes. A week later another treatment is given starting two sizes lower than the maximum previously reached. The stricture is again dilated four or five sizes. After reaching 20 French size with gum elastic instruments, metal bougies should be passed. This course of treatment is pursued at weekly intervals until a full size is reached. A good estimate of the latter is given by the external meatus. The average-

sized urethra will take a 14 English or 20 French bougie. When the stricture is fully dilated the period between treatments should be gradually extended, and by trial it will be found that this period may be from 1 to 6 months and sometimes even a year. It is never wise to discharge a patient, although those cases which require to attend only at yearly intervals are probably cured.

In a case where there are one or more false passages and considerable difficulty is met with in introducing an instrument a Harrison whip bougie (Fig 91) is of great value since the stricture can be dilated to a reasonable size by the one instrument.

2 Continuous Dilatation—Occasionally it is found that the stricture will not dilate more than one or two sizes and in succeeding treatments no progress is made. The patient is admitted to hospital and a gum elastic instrument is tied in (Fig 103). If the stricture is very narrow a fine bougie is used, and it will be found that micturition can occur alongside the instrument. The latter is changed daily and the stricture will usually dilate a few sizes each day. An instrument of less size than the largest passed should be selected for tying in. When the lumen has reached a sufficient size a catheter is substituted for the solid instrument. If the stricture responds to this form of treatment, it is usually found that full dilatation is achieved in a week's time. The patient is subsequently treated by intermittent dilatation.

STENOSIS OF THE EXTERNAL URINARY MEATUS

This is not uncommon in children, when it is either congenital or follows an injury to the glans at circumcision. In adults it is rarer and results from urethritis or a meatal chancre. The treatment is simple, consisting of the production of a minor degree of hypospadias (Fig 106).

Under anæsthesia either local or general a tenotomy

knife is inserted in the pin hole meatus and the glans is cut in the mid line almost to the frenum. The lips of the opening are everted on each side by a stitch which picks up the cut edge and the glans near the corona. The meatus should be dilated daily for



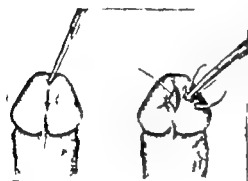

(a)

(b)

FIG 106—Meatusotomy

- (a) Insertion of tenotomy knife
(b) Everting stitch.

a fortnight with a pointed glass rod. In children this usually effects a cure, but in adults it is necessary to continue periodic dilatation.

COMPLICATIONS OF STRICTURE

Acute Retention.—

This may be the presenting symptom in the case. It may occur from neglect in the continuation

of treatment on the part of the patient, or sometimes from too forceful instrumentation. A considerable proportion of patients have increased difficulty in micturition for a period of 24 to 48 hours after the passage of bougies. This is due to congestion of the urethral lining at the site of the stricture.

Treatment—An attempt should be made to pass an instrument. Gentleness and patience are of great importance. The position and approximate size of the stricture should be identified with the urethroscope or a moderate-sized bougie when dealing with a case for the first time. It is advisable in the first instance to use only gum elastic instruments. A small instrument should now be passed (8 French or 3 English). If this should pass comparatively easily further instruments should be passed in series to 11 or 12

French or 6 English and a catheter passed, tied in, and the bladder emptied

If a No 8 French instrument cannot be passed Nos 1, 2 and 3 French filiform should be tried by introducing three or more filiform bougies and manipulating each

in turn, with patience one of them can often be made to pass the stricture (Fig 107)

If one is successfully passed it should be tied in and it will be found that urine drips alongside it, gradually relieving the distension. In dealing with a narrow stricture it is always wise to be satisfied with the passage of even a small instrument and the operator should not be encouraged to attempt bigger and better things since after the removal of the small bougie it may be impossible to introduce any other instrument. If the size of the stricture is known from previous recent instrumentation an olivary tipped catheter one to two sizes smaller than the stricture should be introduced. If the passage of an instrument is found to be impossible, drainage of the bladder must be established in some other way. This can be done either by external urethrotomy which though difficult is probably the better method or by supra



FIG 107.—The "fagot method" of using filiform bougies in the endeavour to pass through a narrow stricture

ACUTE RETENTION OF URINE

Mechanical Obstruction

- 1 In lumen of urethra, (a) calculus
(b) foreign body
- 2 In wall of urethra, (a) urethritis
(b) stricture
(c) meatal stenosis and
phimosis
(d) rupture
- 3 Pressure from outside Tumours impacted in the
pelvis
- 4 Prostatic obstruction, (a) Simple enlargement
(b) Fibrosis
(c) Abscess
(d) Calculus
(e) Carcinoma
- 5 Bladder conditions, (a) Clot (blood)
(b) Calculus
(c) Growth

Non mechanical

- 1 Reflex—post-operative.
- 2 Pathological nervous disease
- 3 Hysteria

When acute retention develops the patient is in severe pain which spasmodically becomes worse

Examination—A careful history should be taken and the duration of urinary symptoms noted. He should be asked about previous frequency, especially nocturnal, difficulty, and delay and whether there has been any hæmaturia stone, or gravel. He should be questioned as to the incidence of venereal disease, either old or recent. It will frequently be found that the patient has held his water too long owing to some social obligation or that he has been guilty of excess in alcohol coitus or exercise. He should be questioned as to the state of his bowels and his appetite, and

whether or not there has been any recent increase in thirst

The abdomen is inspected. A rounded swelling rising from the pelvis can often be seen and always palpated. It is tender on pressure and dull to percussion. Look at the tongue—if it is moist and clean, the renal function is probably good. Examine the external genitals for evidence of urethritis or hæmaturia. Palpate the perineum when a thickening will indicate the presence of a stricture. Atrophy of a testis will suggest an old syphilitic infection. The pupils and their reaction, together with the responses of the deep reflexes should be noted. Rectal examination with a gloved finger should be made. The prostate is normally flat, smooth, and firm and the median groove between the two lobes is just appreciated. In simple enlargement one or both lobes may be felt as a rounded smooth projection into the rectum. This is elastic to feel and the mucous membrane moves easily over it. The gland is movable, and the median groove is more prominent. In carcinoma one or other of the lobes is hard and irregular, and can be felt fixed to the lateral wall of the pelvis. If the prostate feels boggy or soft and tender, there is an acute prostatitis or abscess.

Treatment—Prostatic obstruction an attempt should be made to pass a catheter. A No 18 French (8 English) coué should be well lubricated and gently introduced. A No 18 or 20 Tieman's catheter (Fig 92) is often easily passed and may of course be sterilised by boiling. If this fails a bi-coué of the same size should be tried. No force should be used, since the prostate is very congested and the catheter may easily penetrate its substance, producing a false passage and causing considerable bleeding. Method gentleness and patience are of the utmost importance. If unsuccessful, smaller sizes of bi-coué should be tried and it may help to soften one in some warm lotion, or

alternatively, to thread a curved wire introducer into the catheter. Finally if all these fail, an attempt should be made to pass a metal instrument with a larger curve, the so-called prostatic catheter.

In the majority of cases an instrument can be passed. If the retention is only of a few hours duration, and general examination shows no evidence of renal insufficiency, the bladder can be emptied. If instrumentation is easy the catheter should be removed and if necessary reinserted later. If, however, instrumentation is difficult, or the patient very intolerant, it is better to tie the catheter in for 48 hours (Fig 108). A metal catheter should not be left in the urethra.

Stricture—See p 282

Failure to Pass an Instrument.—If the patient is not very uncomfortable, it may be advisable to give morphia, gr $\frac{1}{4}$, a belladonna suppository or pethidine, and trying the effect of a hot bath. Should this fail, or the condition be urgent, then supra pubic drainage must be performed. The method of supra pubic puncture of the bladder with a needle or small trocar and cannula is advocated by some surgeons. This is not free from

FIG 108.—Riches supra pubic tube and introducer

danger, since, unless the obstruction is relieved very soon afterwards, there may be leaking through the puncture and consequent extravasation of urine, followed by a para vesical and pelvic cellulitis. A method introduced by Riches has greatly lessened the risk. He uses an introducer with a retractable knife at the end (Fig 108). The method is simple and, provided the direction of introduction is obliquely downwards, there is little danger of untoward damage, and decompression can be obtained better by this method than by a formal cystostomy. It is, however, safer to expose the bladder through a small supra pubic incision and insert a self retaining tube either through a stab wound or through a large trocar. Self retaining tubes are of many types those most commonly in use are the de Pezzer, Malecot, or White's.

Supra-pubic Cystostomy—The supra pubic region is shaved and the skin is prepared. The patient is anaesthetised. An incision, 1 to 2 inches long depending on the obesity of the patient, is made in the mid line through the skin and subcutaneous tissue down to the rectus sheath. This is divided in the mid line, and the two muscles separated. The pre vesical fascia is carefully incised horizontally and the peritoneum stripped up from the bladder by gauze dissection. The bladder is easily identified by the large tortuous veins which run in a vertical direction on its anterior surface. The organ is now fixed with a tissue forceps, a stab made, and a tube inserted on a straight introducer. The wound is closed around the tube and the latter is fixed to the skin with a stitch.

Clot Retention—This is usually due to vesical or prostatic haemorrhage, but may result from too violent instrumentation of the urethra. A catheter should be passed, a syringe is attached to the end of the catheter, and by alternately aspirating and introducing an ounce or two of lotion, an attempt should be made to clear the bladder. A Bigelow's catheter

is extremely useful in this emergency. If the bladder cannot be emptied by these means a cystostomy must be performed and the clot removed.

Retention from bladder stone or growth should be relieved by catheterisation and the cause subsequently treated.

Acute Urethritis.—Retention occasionally occurs in acute urethritis. This is usually due to spasm rather than obstruction. An anterior irrigation should be given with a weak solution—1 10 000 of potassium permanganate. The temperature of the lotion should be 100° to 105° Fahrenheit. An attempt is now made to run the lotion into the posterior urethra. If this succeeds, the patient can then usually pass urine normally. If this fails a soft rubber catheter 7 or 8 English, must be passed.

Prostatic Abscess.—A catheter should be passed. This is usually quite easy and frequently the passage of the instrument causes the abscess to burst into the urethra, and thus natural drainage is established.

Impacted gravid uterus, fibroids etc., should be relieved by catheterisation, and the cause dealt with at a later date.

Non-obstructive Retention.—This occurs frequently after certain operations, such as hæmorrhoidectomy, excision of fistula in ano, excision of rectum, repair of hernia, and gynaecological conditions. It is believed to be reflex in origin. Hot applications should be applied to the hypogastrium, the patient encouraged and the following mixture administered.

Pot. cit.	gr lx
Tinct. hyoscyam.	℥ xx
Tinct. belladonna	℥ x
Infus. Buchu	ad ʒi

This frequently produces relief. If it fails 1 c.c. of Moryl (carbachol) should be given subcutaneously. In

over 70 per cent of cases, the patient voids urine normally within an hour. If these methods fail a soft rubber catheter is introduced and the bladder emptied.

Chronic Retention.—This is usually due to prostatic obstruction, but also occurs in certain diseases of the central nervous system. There is always a lengthy history of difficulty of micturition. The tongue is dry and furred. The patient looks toxic and complains of thirst. There is frequently an overflow incontinence as shown by his wetting the bed at night, and his trousers through the day. In these cases, the bladder must not be immediately emptied, but should be decompressed very slowly. The sudden release of back pressure on the kidneys may lead to renal hæmorrhage or anuria. If possible, the patient should be encouraged to drink six pints of fluid in the 24 hours, and a watch is kept on the rate of emptying by frequent palpation in the supra pubic region. Complete emptying of the bladder should be accomplished in 2 to 3 days. As soon as possible a blood urea estimation is made and if this is greatly raised or if the patient is showing signs of uræmia as exhibited by restlessness, great thirst, and diminished output, intravenous drip infusion of 5 per cent. glucose, or isotonic sodium sulphate (4.285 per cent.) should be given.

HYDROCELE OF THE TUNICA VAGINALIS

Fluid accumulates in the tunica vaginalis in association with well recognised conditions—the symptomatic hydrocele. More frequently this occurs without any recognisable cause—the idiopathic hydrocele. It may be either acute or chronic.

Acute Hydrocele.—This is usually symptomatic and occurs as a result of (1) inflammation of the testis or epididymis, (2) new-growth of the testis, (3) direct trauma, (4) injury to the spermatic cord as, for example, after operation for varicocele or torsion.

Chronic Hydrocele.—This may follow the acute phase, but in the majority of cases there is no obvious causative factor.

On examination there is a fluctuant swelling which is pyriform in shape. The swelling, when small, is confined to the scrotum but if large invades the inguinal canal. The spermatic cord can be felt to be normal in size and consistency above the swelling. In acute cases there may be tenderness but as a rule this is due to the underlying cause. The swelling can be found to transilluminate.

Treatment. (a) *Palliative*—This takes the form of intermittent tapping with a trocar and cannula. The dictum of the ship's captain (in less technical language was that there were two kinds of swellings in the scrotum "those that were tapped and produced no effect" and those that were tapped and produced no effect) did well, but those that were tapped and produced no effect did badly. The swelling must therefore always be transilluminated. Besides confirming the diagnosis this will show the position of the testis, and therefore the part to be avoided with the trocar. The skin is cleaned with spirit and the hydrocele rendered tense by compression with a hand in its upper part. Several veins will be seen to stand out just below the skin. Avoiding these, a small, sharp trocar and cannula is rapidly pushed into the hydrocele. The trocar is withdrawn and the hydrocele is allowed to empty, this being facilitated by pressure with the hand on the scrotum. The cannula is then withdrawn and pressure applied to the opening for a few moments. As a rule, it is not necessary to apply any dressing but if there is a slight venous ooze, a wisp of cotton wool and collodion may be applied.

(b) *Injection*—The treatment of hydrocele by injection is very old, dating from the second century. A large number of solutions have been used including red wine, port wine, caustic potash, sea water, mercuric tannin, and iodine. At the present time, quinine

and urethane, and sodium morrhuate are the commonest employed. The former is probably the better of the two, and it causes less pain.

Technique —The skin of the scrotum is prepared as for tapping. A point is selected in the upper portion of the hydrocele in the least vascular part. A 2 to 3 inch needle (19 gauge) is inserted well into the sac, and the contents aspirated with a 20-c.c. syringe. Care must be taken to empty the sac, and to prevent the point of the needle from slipping out. When the hydrocele is completely emptied 3 to 4 c.c. of quinine hydrochloride and urethane is injected. The needle is withdrawn and the opening is sealed with a wisp of cotton wool and collodion.

In practically every case, there is a sharp attack of pain which lasts for about a minute. The pain is usually in the lower abdomen, on the side of the injection. In dealing with a moderate-sized hydrocele a suspensory bandage should be fitted. Fluid soon reaccumulates—often more than the original amount—and at the end of a week, a further injection is given in a similar manner. Two subsequent injections should be given at three-weekly intervals. If the hydrocele is not then cured it is unlikely to respond to further treatment by this method. The advantages of the sclerosing injection are, that it is simple and that it avoids institutional treatment. It causes considerable pain and in a small percentage of cases it is complicated by epididymo-orchitis. It is uncertain in its result and is only applicable to small and moderate sized swellings. It should not be used in secondary or congenital hydroceles.

(c) *Radical Cure* —This should be advised in the majority of cases. The scrotum and pubic region are shaved and the skin is cleaned. A short incision is made, either in the groin upwards and outwards from the pubic spine, or in the scrotum. The arguments raised against the latter incision are that the wound

takes longer to heal, and is more easily soiled. In practice, however, it is satisfactory, and allows of more accurate hæmostasis. The hydrocele sac, having been exposed is pressed into the wound, and opened with a scalpel, the contents being collected in a receiver. The edges of the tunica are now grasped with forceps, the sac and testis are pulled out of the wound and carefully dissected from the surrounding tissues. All bleeding points are picked up and ligated. This is very important, as owing to the lax nature of the scrotal tissues, veins will continue to bleed and may form a large hæmatoma. The tunica vaginalis, being now fully exposed, can be dealt with in either of the following ways

(1) If small and especially if thin walled the best method is to evert the testis through the hole in the tunica and fix the latter in this position with a few sutures on the posterior aspect of the cord and epididymis.

(2) If the parietal tunica is large and bulky most of it should be removed. This is quite easy, but there

are numerous vessels in the membrane and these bleed freely. If the line of section is almost flush with the visceral part, it is advisable to under-run the cut margin with a continuous stitch. It is usually easier to leave about $\frac{1}{4}$ inch of parietal tunica on each side and then approximate and stitch the two edges with a continuous suture behind the spermatic cord and epididymis.



FIG. 109.—Operation for hydrocele. The testis has been invaginated and the edges of the tunica are sutured behind the epididymis.

The testis is now returned to the scrotum, a piece of corrugated rubber being inserted and left in for 24 hours. The wound is closed, and if the incision has been made in the scrotum it is more comfortable for the patient to employ catgut as suture material.

VARICOCELE

This is a comparatively common condition and is much more frequently found on the left side. In the large majority of cases no cause can be found for the condition. Rarely a tumour of the kidney, a carcinoma of the recto-pelvic junction or a retroperitoneal sarcoma may cause obstruction to the venous return and produce a comparatively acute varicocele. In these cases the patient frequently notices the swelling, but otherwise the condition is mainly symptomless and is usually discovered at routine examination.

Operation for symptomless varicocele is entirely unjustifiable. Even when the condition is giving rise to symptoms, if these are carefully analysed, it will be found that they are mainly of a psychological nature. The fear of impotence is not uncommon, as is the belief that sexual excess has played a big part in the development of the condition. If explanation and suggestive treatment prove of no avail, and especially if the scrotum is very pendulous or the patient is prevented from entering one of the services then it is probably advisable to treat the condition by operation. This is quite a simple procedure.

Operative Treatment.—The pubic region is shaved and cleaned. A short incision is made upwards and outwards from the pubic spine, and the spermatic cord is exposed throughout its length between the scrotum and the external inguinal ring. It is not necessary to open the inguinal canal. The cord is gently lifted out of its bed and its surrounding fascia, together with the cremaster muscle, is divided longitudinally. The pampiniform plexus is now seen, and

the vas deferens is identified as it lies behind the main mass of vessels. It can be felt as a firm cord like structure between the finger and thumb. The vas, together with its artery and several venules of the plexus should be carefully separated. It is important to leave adequate veins with the vas since, if this is not done, hydrocele of the tunica vaginalis or atrophy of the testicle is apt to develop. The spermatic artery should also be identified and preserved. The main mass of veins is now gently separated from the other structures for a distance of 2 to 3 inches. This may be longer in a very pendulous scrotum. The plexus is ligated at the upper and lower limits of the cleared portion. The intervening mass is removed, care being taken not to cut too near the ligature in

case the latter slips. A further ligature is applied to each cut end and the last two ligatures are tied to each other and thus sling up the testis. The coverings of the cord are reunited by two or three sutures and the wound is closed (Fig 110).

The patient should be kept in bed for 5 or 6 days, and when allowed up must wear a suspensory bandage for some weeks.

FIG 110.—Operation for varicocele. Note the veins left along side the vas.

SPERMATOCELE

This is a cystic condition occurring in

association with the testis or epididymis. It is usually met with in elderly men and is then a reten

tion cyst in one or more of the tubules of the mediastinum testis and epididymis. It occurs less commonly in young males from degeneration of vestigial structures or partial failure of the urogenital union. There are usually several cysts and these are found most often at the upper and back part of the testis, but may occur anywhere in the epididymis. The size varies from that of a pea to a hen's egg and characteristically they are rounded translucent swellings.

Treatment—When small, they rarely give rise to symptoms and therefore require no treatment. When large, they may be treated by intermittent tapping or by excision. Cysts may recur after the radical operation. Excision is quite easy, and should be done through an incision similar to that employed in the treatment of hydrocele. It is usually necessary to incise the tunica vaginalis, and in this case the testicle should be inverted through the opening as in the cure of hydrocele. The thin walled cyst is carefully dissected from the surrounding epididymis and all bleeding points are caught and ligated. The wound is closed a piece of corrugated rubber drain being left in for 24 hours.

FOREIGN BODIES IN THE URETHRA

These may be divided into three main groups

- (a) Fragments of instruments, such as catheter or bougie accidentally broken off and left behind.
- (b) Foreign bodies introduced by the patient. These are of infinite variety and include pencils, crayons wax tapers, pins needles, grass, etc. They are usually inserted for masturbatory purposes, but occasionally in children out of curiosity.
- (c) Calculi which have passed from the bladder or prostate.

As elsewhere when a foreign body is impacted in a mucus lined canal, extraction by the natural passage

is the method of choice, if this can be carried out without producing serious injury. The extraction may be rendered urgent by the presence of retention of urine, repeated hæmorrhages, intense pain or swelling of the penis and perineum indicating extravasation. It is rarely justifiable to wait for spontaneous natural expulsion. The line of treatment, therefore, is quite clear. First, try to remove the foreign body by the natural passage, and if this proves impossible, perform an external urethrotomy.

The Removal of Smooth or Cylindrical Objects.—The following simple plan should first be tried.

Compress the meatus between the finger and thumb and ask the patient to attempt to pass water. When the urethra appears well distended, release the pressure and occasionally the rush of fluid will expel the object. If this fails, manipulation by milking should be tried. It is important, however, in doing this, to fix the object and prevent its passage towards the bladder by pressure with a finger or thumb immediately behind the foreign body. If these methods fail, a urethroscope should be passed and an attempt made to seize the object with urethral forceps, hook or curette.

Removal of Rough or Irregular Objects.—If these are dealt with by manipulation, considerable injury may be caused to the urethra. They should therefore be removed with forceps through a urethroscope or urethral speculum.

Removal of Sharp Objects.—Ordinary pins or hair pins are usually introduced head or loop first. The point is therefore directed towards the meatus. Any attempt to extract the object by external manipulation or blindly with forceps will merely bury the point more deeply and cause further laceration. They should therefore be removed under direct vision and it is better to attempt this method first. If it fails, version is a sure and easy method although it

causes bleeding and some injury to the wall of the urethra (Fig 111(a))

Method of Version —The head of the pin is felt by

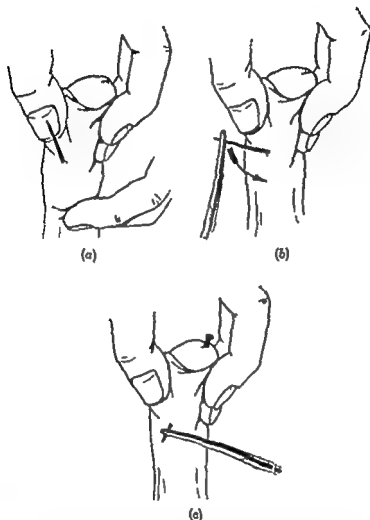

FIG 111 —Removal of pin from urethra.

(a) Forcing point of pin through wall of urethra and body of penis. (b) Seizing point with forceps. (c) Rotation.

the tip of the index finger of the left hand. The penis is bent at the position where the point is embedded and pressure is applied to the head. This

forces the point through the urethra substance of the penis and skin. A forceps is now applied to the protruding point (Fig 111(b)), which is rotated until the head points towards the meatus. With a little pressure accompanied by threading of the penis, the head emerges (Fig 111(c)) and the pin is easily extracted. A needle may be dealt with in much the same way, but it can be extracted after the point has been made to protrude through the wall of the penis.

Calculus Impacted in the Urethra.—The commonest sites for impaction are (a) in the prostatic urethra just behind the triangular ligament, (b) at the fossa navicularis, and (c) at the external meatus. A stone may be impacted anywhere in the anterior urethra behind a stricture.

The patient usually presents himself with a history of a sudden, severe stabbing pain in the urethra. There may or may not be retention of urine.

Treatment—A stone at the external meatus can be seen or felt. It should be lifted out with a pair of forceps. If farther down the penile urethra, the manoeuvre of compressing the meatus and attempting to flush the stone out on a gush of urine should be tried. When dealing with small or elongated calculi when there is some space between them and the urethral wall an attempt should be made to extract with suitable forceps or a curette. In the presence of a stricture an external urethrotomy is necessary. If the stone is in the prostatic urethra, a metal bougie should be passed and this will usually push the stone back into the bladder from where it can be subsequently removed. After relieving the urgent symptoms the patient should be investigated for evidence of lithiasis elsewhere in the urinary tract.

PHIMOSIS

1 **Circumcision in an Infant.**—The penis is cleansed with soap and water. The tip of the foreskin

is grasped on each side by Spencer Wells' forceps, and enough traction is made to permit a probe being introduced for the purpose of separating adhesions between the glans and the foreskin. For success with this method this step of the operation is of paramount importance. Exercising traction on the now freed prepuce, bone forceps are applied with their V shaped surface towards the glans. After applying pressure for three minutes, the superfluous tissue is severed with a sharp scalpel just distal to the instrument. There is no hæmorrhage, and the skin and mucous membrane are sealed by the pressure throughout the circumcision. What remains of the foreskin is gently placed behind the corona with a probe. A wisp of wool soaked in tinct. benzoin oil is the only dressing required.

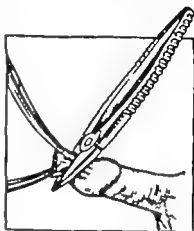

FIG 112.—Circumcision using bone forceps.

2 **Circumcision in a Child.**—The prepuce is drawn well forwards, and a sinus forceps is applied to it, at an angle, distal to the glans (Fig 113). Care must be taken to exclude the latter.



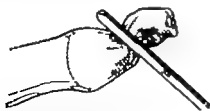

FIG 113.—Circumcision in a child.
Line of application of forceps

With a sharp pair of scissors, the prepuce is cut off along the distal side of the forceps. The cut skin edges now retract, and the mucous membrane is gently freed from the glans. It may be necessary to excise a further small amount of the

mucous part The cut mucous and skin edges are now sutured together with a continuous No 0000 catgut. A ribbon-gauze dressing dipped in Friar's balsam, or flavine and paraffin, is wrapped round the wound, and a sundry applied. After 2-3 days the dressing should be allowed to soak off in a bath. It is important to avoid injury to the glans, and the removal of too much prepuce.



(a)



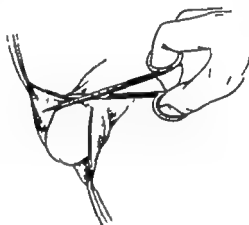

(b)



(c)

FIG 114.—Circumcision in an adult

(a) Infiltration of prepuce with local anesthetic. (b) Excision of prepuce. (c) Anchor dressing

3 Circumcision in an Adult—This can be performed under local anæsthesia. A ring is infiltrated with 1 per cent novocaine just proximal to the level of the corona (Fig 114(a)). The needle is then inserted at the muco-dermal junction in the mid line dorsally and the skin infiltrated down to the ring. Along this line the prepuce is cut with scissors to within a $\frac{1}{4}$ inch of the corona (Fig 114(b)). The cut edges are held up with forceps and the prepuce is cut away. All bleeding points are picked up and ligated. The edges of the skin and mucous layers are reunited with interrupted sutures of No 0 catgut. The ends of each suture are left long and are used to anchor a dressing of ribbon gauze dipped in Friar's balsam or flavine (Fig 114(c)). It is advisable for the patient to remain in bed for 2 to 3 days, and he should be given pot. brom gr xv t.i.d. to diminish the tendency to erection. The dressing can be removed in seven days.

PARAPHIMOSIS

When a tight prepuce is pulled back over the glans and allowed to remain there, it produces a constriction



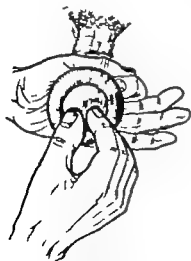

FIG 115A.—Manual reduction of a paraphimosis.



FIG 115B.—Cutting the constricting band.

which causes progressive oedema of the glans and prepuce. In severe degrees, the swelling is enormous, and it is difficult to distinguish the constricting band. The paraphimosis must be reduced, and this can usually be done by manipulation.

Technique—It may be necessary to administer an anæsthetic. A piece of white lint, dipped in normal saline, is wrapped round the penis so that only the glans is protruding. The body of the penis is gripped in the left hand, and the right thumb pushes firmly on the glans (Fig 115A) when reduction should occur.

If manipulation fails, the constricting ring must be severed with a scalpel (Fig 115B). This may be by no means easy on account of the oedema. After reduction, the glans and prepuce are irrigated with normal saline, three times per day, and dusting powder applied until the swelling has subsided. The penis must also be supported.

BALANITIS

Inflammation of the glans may follow trauma, or infection in the presence of a phimosis. There may be an accompanying epithelioma, chancre, or chancroid. If the prepuce is very tight, it is necessary to perform a dorsal slit in order to provide adequate drainage. An uncomplicated balanitis readily clears up. The part should be gently irrigated three or four times per day with a normal saline solution followed by the application of dusting powder.

PREPUTIAL WARTS

These are not uncommon and are usually multiple. They appear as small papillomata, usually at the corona, but may be on the prepuce or glans. The meatus should always be inspected. The wart is destroyed by applying a small crystal of trichloroacetic acid on a fine probe.

EPIDIDYMO ORCHITIS

This is either acute or chronic. The acute is usually caused by infection with the gonococcus, coliform bacillus, or staphylococcus the chronic by the tubercle bacillus. The acute condition is very painful, and is frequently accompanied by marked general symptoms such as malaise, anorexia, and pyrexia.

Treatment—The patient should be put to bed. The scrotum is supported either with pad or a sling of strapping between the two thighs. Heat, in the form of antiphlogistine or hot bottles, or cold, in the form of an ice-pack, should be tried. The pain is usually eased by one or other of these. Sulphanil amide should be administered. After a few days the condition begins to improve. A suspensory bandage should be worn until the inflammation has completely subsided. In a small number of cases an abscess will form. This will require drainage through a small incision.

CHAPTER XI

THE EYE, EAR AND NOSE

Foreign Bodies in the Eye—The ocular conjunctiva and cornea should be carefully examined, a lens being used if necessary. It is often possible to see a foreign body embedded in the cornea by looking obliquely at the latter when direct vision has revealed nothing. When a foreign body is present, 4 per cent. cocaine solution should be dropped into the eye the patient being seated with the head thrown backwards. After two minutes the cocaine drops are repeated. The globe is then fixed by gentle pressure with the left index finger through the lower lid, and an attempt is made to brush off the intruder with cotton wool wound



FIG. 116.—A spud.

around a glass rod. If this fails the foreign body must be displaced with a spud or a dissection needle. If the foreign body is embedded in the cornea a needle should be used as a spud is apt to cause an extensive abrasion. Care must be taken not to perforate the cornea. Sometimes a little rust remains after the removal of a steel chip and should not be touched. Acriflavine emulsion (1:2000) or castor oil is introduced and a pad of gauze bandaged over the eye for 12 hours. Severe irritation calls for the application of atropine ointment.

If no foreign body is seen on the cornea or the ocular conjunctiva, the palpebral conjunctiva should

EPIDIDYMO ORCHITIS

This is either acute or chronic. The acute is usually caused by infection with the gonococcus, coliform bacillus, or staphylococcus, the chronic by the tubercle bacillus. The acute condition is very painful, and is frequently accompanied by marked general symptoms such as malaise, anorexia and pyrexia.

Treatment—The patient should be put to bed. The scrotum is supported either with pad or a sling of strapping between the two thighs. Heat, in the form of antiphlogistine or hot bottles, or cold, in the form of an ice-pack, should be tried. The pain is usually eased by one or other of these. Sulphanil amide should be administered. After a few days the condition begins to improve. A suspensory bandage should be worn until the inflammation has completely subsided. In a small number of cases an abscess will form. This will require drainage through a small incision.

sulted. It should be remembered that a central corneal scar seriously affects vision.

A course of chemotherapy is often useful in the treatment of a corneal ulcer, especially if the condition is associated with infection of the conjunctival sac.

Burns — These are often due to lime or strong acids, and all require similar treatment namely the instillation of olive oil, castor oil, paroline, or cod liver oil. An anæsthetic is given and any remaining foreign bodies removed, after which more oil is instilled, and a pad and bandage are applied. A very guarded prognosis should be given on account of the probability of corneal opacities and symblepharon, but the risk of adhesions is minimised by the daily passage of a probe between the ocular and palpebral conjunctivæ.

Acute glaucoma is a condition which requires immediate diagnosis and prompt treatment. In some cases vomiting is a prominent symptom in which case an unwary clinician may consider the patient to be suffering from some abdominal condition associated with a "cold in the eye."

Acute glaucoma most frequently occurs in the evening, and is ushered in with severe periorbital pain, which is sometimes associated with nausea or vomiting. On examination the cornea appears greyish green in colour and circumcorneal congestion is apparent. Palpation of the globe through the upper lid reveals a rise of intraocular tension. Emergency treatment consists in the instillation of eserine (one per cent in castor oil). This is repeated three times during the first hour and then at hourly intervals until either tension subsides or operation is performed. The application of heat or short wave diathermy helps to relieve pain. As in the case of increased intracranial pressure the intravenous injection of some hypertonic solution such as glucose (100 c.c. of fifty per

cent), is often beneficial in reducing intraocular tension

If these measures fail then operative treatment will be required and either the sclera is trephined or iridectomy performed. During the preliminary stages of treatment, eserine should be instilled into the opposite eye in order to prevent it from becoming similarly afflicted

Penetrating Wounds of the Eye—If the *cornea* is involved with prolapse of the iris, the latter should be pushed back with a fine probe after the conjunctival sac has been well washed out with boric lotion. If the wound is peripheral, eserine should be instilled, and if central, atropine

When the iris cannot be replaced, 2 per cent cocaine solution should be instilled, and the prolapsed portion gently drawn out with very fine forceps and cut off with iridectomy scissors. Atropine is instilled and if the iris is adherent to the wound, it should be freed with a fine probe. Should iritis supervene, atropine and hot fomentations are employed

Wounds of the *sclerotic and conjunctiva* call for the usual thorough washing out of the conjunctival sac with boric lotion. If sufficiently extensive they are stitched with fine silk. A pad and bandage should be worn

Wounds of the *dangerous region* of the sclerotic i.e. within $\frac{1}{4}$ of an inch behind the sclero-corneal junction, may be complicated by cyclitis particularly if there is any prolapse of the ciliary body. Owing to the great danger of sympathetic ophthalmia, wounds of this region, accompanied by loss of sight to the extent of only perception of light remaining, should be treated by immediate excision of the globe. Excision should also be considered if the eye remains inflamed and painful.

The remaining injuries of the eye for which excision is indicated are

1 Rupture of the globe Tension is lost and excision remains the only treatment

2 Compound dislocation of the lens

3 Injuries, in which loss of sight has or definitely will occur especially if the eye is painful

4 An irremovable foreign body or one the removal of which would totally destroy vision

Excision of the Eyeball.—In cases which are not urgent a culture should be taken from the conjunctival sac, and infection, if present, suitably treated. A

general anæsthetic is administered or in the case of a placid patient cocaine will be sufficient. The patient is in the supine position and the surgeon stands behind the patient's head.



FIG 117.—Excision of globe. Speculum in position and globe is steadied by fixation forceps.

The speculum is introduced and widely opened the conjunctiva then being picked up with forceps and divided just behind the sclero-corneal junction. This division is continued all round, after which Tenon's capsule is opened and a strabismus hook inserted under the external rectus muscle which is divided with scissors the remaining three recti muscles being similarly treated. When the speculum is pressed backwards, the globe will project forwards and blunt pointed scissors slightly curved on the flat are passed well back on the inner side of the optic nerve which is divided. The eyeball is now drawn forwards with a finger and the oblique muscles and any remaining tissues divided close to the globe which is removed. The socket is irrigated with hot saline and pressure applied by bandaging a pad of gauze firmly over the closed lids.

THE EAR

Foreign Bodies in the Ear—Small objects, such as buttons or beads, are not uncommonly introduced by children especially when they are warned not to do so! Deafness occurs followed by a purulent discharge. Ceruminous plugs occasionally form in the external ear, and often rapidly swell after bathing owing to absorption of moisture. Deafness follows, and if the meatus is completely blocked tinnitus and even vomiting may occur.

Attempts to remove the wax or foreign body are made by syringing the ear the stream of mildly antiseptic lotion being directed along the upper wall. The lotion must be between 90° and 100° F otherwise unpleasant though transient giddiness is likely to occur. A few drops of liquid paraffin instilled 10 minutes before syringing will soften a hard plug of wax. If this fails a speculum and a small blunt hook may be used, and an anæsthetic is required in the case of a fractious child. If a foreign body is tightly impacted, and other methods fail, a mastoid incision is made and the auricle displaced forward so as to facilitate removal.

Hæmatoma of the auricle is apt to result in unsightly deformity if ignored an extreme example being the "cauliflower" ears of pugilists. In addition infection is apt to supervene unless the blood is evacuated. In early cases the fluid blood can be aspirated with a syringe and a wide bore needle after which strapping is firmly applied in order to prevent further oozing. If more than a few hours have elapsed a small incision is necessary through which clot and serum can be expressed.

Rupture of the Drum.—Is sometimes due to the barbarous practice of "boxing the ear" loud explosions or attempts to remove foreign bodies by the unskilled. It is a common complication of fracture of the base of



3 Examination of the drum shows perforation or swelling if the middle ear is inflamed. In cases of otitis externa the introduction of a speculum causes pain, and the drum is either normal or only slightly congested.

Acute Otitis Media.—This condition usually extends along the Eustachian tubes from the naso-pharynx, and therefore commonly follows diphtheria, tonsillitis, etc. Edema around the orifices of the tubes causes retention of secretion in the middle ear, which further predisposes to infection. The condition occasionally extends from the external ear through a perforation or rent in the tympanic membrane, and may also arise as a blood-borne infection in which case the pneumococcus is commonly the causative organism.

The patient complains of severe pain, deafness, or tinnitus and vomiting may occur in young children. Post-auricular edema is common (*vide supra*). If an abscess forms over the mastoid process the auricle is displaced forwards as the pus is beneath the perosteum. This sign distinguishes a mastoid abscess from suppuration of the post-auricular glands. Constitutional symptoms and signs of infection are present.

Treatment consists in the application of warmth, attempts to relieve congestion around the Eustachian orifices by astringent nasal sprays, confinement to bed, and the administration of a sulphonamide preparation such as sulphadiazine. Four tablets (2 g.) are given immediately, and two tablets at four hourly intervals for twenty-four hours following which 1 tablet is given every four hours until the temperature remains normal for twenty-four hours. The majority of cases abort under this regime but progress must be watched by frequent aural examinations. The temperature may fall to normal and symptoms abate although the middle ear is full of

pus If the drum bulges, or if pain persists, then the drum should be incised in order to relieve tension and provide drainage

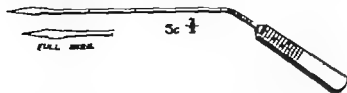

FIG 118.—A myringotome.

MYRINGOTOMY requires a general anæsthetic and a good light The meatus is cleansed with mild anti septic, and the bulging drum is seen through a speculum, reflected light being used for illumination The tym

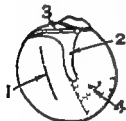

FIG 119.—1 Line of incision. 2. Malleus. 3 Chorda tympani nerve 4. Shrapnell's membrane

panic membrane is incised with a myringotome the lower and posterior quadrant being selected, which allows easy drainage, and avoids injury to the chorda tympani nerve (Fig 119) Mucopurulent fluid escapes and relief is immediate provided that an adequate incision has been made Fomen

tations are continued for 2 or 3 days, and the discharge rapidly becomes serous and ceases in about a week. This minor operation should be performed more frequently than is customary in order to relieve symptoms, prevent mastoiditis, and obviate the ragged hole which results if pus is allowed to erode the drum

THE NOSE

Foreign bodies are a common cause of unilateral discharge in children who should not have access to small objects which they can introduce into natural orifices Frequently there is no history obtainable of the introduction and a small child may be quite

unaware of its misdemeanour. Once the foreign body is lodged in the nostril, œdema of the adjacent mucosa results in impaction. As the foreign body is nearly always in the inferior meatus, it may be seen on direct inspection if the nose is tilted upwards. Otherwise the introduction of a Thudichum's speculum reveals its presence.

The time honoured practice, so frequently advocated in successive editions of surgical books, of syringing fluids through the opposite nostril is to be deprecated. The procedure is frightening for a child of tender years, and is most unlikely to disimpact the object. Moreover, as infection has probably super-vened contaminated fluid is likely to be forced along the Eustachian tubes or into accessory nasal sinuses. Under local or general anaesthesia, according to the amenability of the patient a bent probe or Eustachian catheter is gently passed along the middle meatus. When the point of the instrument is felt to be behind the object the handle of the instrument is tilted upwards and gentle manipulation disimpacts and delivers the foreign body.

Fracture of the nasal bones results in unsightly deformity either from depression or lateral deviation unless reduction is meticulous. Also associated fracture of the septum is a common complication, and unless this is corrected unilateral nasal obstruction will result and the patient may be condemned to a submucous resection at a later date. Reduction of the fracture should be accomplished as soon as possible after the injury as facial bones rapidly consolidate. Either local surface anaesthesia is obtained by the insertion of gauze moistened with cocaine (5 per cent) or pentothal is administered. The blades of a pair of sinus or Spencer Wells' forceps protected by rubber tubing are inserted into the nostrils. Any existing lateral deviation of the septum is first corrected after which the nasal bones are

elevated and manipulated into their original position. Much swelling may obscure the final position of the fragments, in which case an X ray should be taken so that adequate reduction can be confirmed. No splint is necessary but a piece of firm strapping applied for two or three days provides the patient with confidence.

Nasal polypi are of two varieties—fibrous and mucous. Fibrous polypi are fibro-sarcomatous growths which arise in the roof of the nose and are usually discovered on routine examination following recurrent attacks of epistaxis. Removal demands an extensive operation beyond the scope of minor surgery.

Mucous polypi arise from one of the ethmoid bones and are regarded as excessive granulation tissue. They denote underlying infection of the bone and mere removal of polypi is followed by recurrence sooner or later but the patient is relieved of his obstruction in the meantime. Being hygroscopic they swell when the atmosphere is moist so obstructive symptoms in this country are more troublesome in the winter months. On inspection through a speculum with the aid of reflected light, polypi present greyish, glistening swellings. Removal of the polypi can be effected under surface anaesthesia. The affected area is sprayed with a mixture of equal parts of cocaine (ten per cent) and liq adrenalin B P and the polypi are either removed with a snare or avulsed with suitable angled forceps.

Radical treatment of the underlying ethmoiditis or sinusitis necessitates a major surgical operation.

Hæmorrhage from the Nose—Before considering whether active measures are required or desirable for the treatment of epistaxis, consideration must be given as to the cause of the condition. Thus patients suffering from hyperpiesis not uncommonly lose blood from the nose (or from piles) and as a result symptoms are relieved. Unless bleeding is excessive this

physiological "blood letting" is beneficial to the patient, and he should be informed of the fact. Children at puberty often suffer from transient epistaxis, which usually ceases spontaneously.

If treatment is required any clothes which constrict the neck are removed, and the patient remains supine. If bleeding is occurring from the anterior part of the septum it is usually controlled by pinching the nostrils with the finger and thumb. Cold or iced water is applied to the root of the nose. If bleeding persists a piece of gauze moistened with 1 in 1,000 adrenalin solution is inserted into each nostril and digital pressure is repeated. If these methods fail, the surgeon should examine the nasal cavities by means of a speculum and reflected light and will sometimes see a bleeding point, which is often on the anterior and inferior part of the septum (Little's area). After cocaineisation it should be touched with the galvano-cautery. If this form of cautery is unavailable immediately. If this form of cautery is a satisfactory substitute or pure carbolic acid is often very effective.

If no obvious bleeding point is seen, the anterior nares should be packed with sterile ribbon gauze dipped in 1 in 1,000 adrenalin solution, the gauze being passed well into the nose. If this is insufficient and blood is seen running down the back of the throat the packing should be removed and the posterior nares plugged. This is conveniently performed in the following manner. The loop of a double thread is passed through a rubber catheter, the end of which has been cut off. The catheter is now passed through the anterior nares along the floor of the nasal fossa downwards behind the soft palate and the loop of thread made to project into the bucco-pharynx, where it is seized and pulled out of the mouth the catheter now being withdrawn from the nose. A piece of

gauze about the size of a walnut is firmly attached to the loop and is pulled up behind the soft palate into the posterior nares as the thread at the anterior nares is pulled upon. The nose is then packed from the front. It is nearly always possible to stop epistaxis in this manner. Dangerous epistaxis following fracture of the base of the skull has been successfully treated by ligation of the ethmoidal arteries which are exposed on the inner wall of the orbit.

TONSILLECTOMY AND REMOVAL OF ADENOIDS

Enlargement and infection of the lymphoid tissues of the naso-pharynx constitutes the most frequent morbid condition in this region. The remarkable distribution of this tissue in what has been described as Waldeyer's ring reflects its protective function at the entry to the alimentary canal, and the greater frequency of its hypertrophy and infection in children is in accord with the incompletely developed natural resistance of the child.

Waldeyer's ring is constituted by the two palatine, the pharyngeal, and lingual tonsils, with extensions in a variable direction and degree in the naso-pharynx, particularly toward the Eustachian openings. Enlargement of the pharyngeal tonsil upon the back of the naso-pharynx, often reaching to the roof is frequently marked and receives the general name 'adenoids'. Such hypertrophy may partially fill the naso-pharynx, obstructing the posterior nares or the Eustachian orifices and may be associated with infections of part or of the whole respiratory tract. Infection of the palatine tonsil varies widely in degree and results, and the organ may be large and spongy nearly meeting its fellow in the middle line as so often seen in the child or smaller and buried with a flattened surface and fibrous peritonsillar tissues as frequently seen in the adult.

Tonsillectomy

The operation is carried out either by the use of the guillotine or by dissection. The latter method is undoubtedly the better for it offers to the average surgeon a more precise mode and a better chance of complete removal. In expert hands, and with correctly chosen cases often equally good results can be obtained however, by the guillotine.

Tonsillectomy by Dissection.—In adults possessing the correct temperament, this is carried out conveniently under local anaesthesia, the patient being in the sitting position. The anterior and posterior pillars and the upper pole are injected with procaine 2 per cent with adrenalin. The surface is painted with 10 per cent cocaine solution.

For others, and in children, general anaesthesia with gas, oxygen and ether is frequently used. A Boyle Davis gag combining the uses of a tongue depressor and gag and carrying a tube for the delivery of anaesthetic, is of value. It should be remembered that in the choice of a tongue piece for this it is better to err on the large size. The patient is in the dorsal position, a small pillow under the shoulders, and the head well extended. Anaesthesia should be of the third stage with disappearance of the swallowing reflex before the gag is introduced. In placing the latter, the tongue must be central, and care must be exercised lest it be caught by the lower incisor teeth when the gag is opened. Adequate lighting must be ensured by a spot light or by one on the operator's forehead. The gag is held forward by the anaesthetist or may be fixed to a support strapped on the patient's chest.

The tonsil is grasped with dissecting forceps of suitable length and a vertical incision is made through the anterior pillar 2 or 3 mm from its tonsillar margin (Fig 120). The correct plane is recognised by the pearly white colour of the capsule of the tonsil,

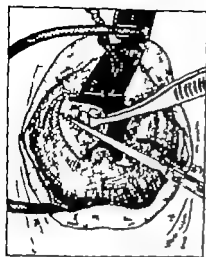

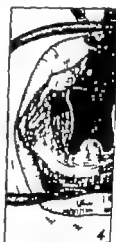

FIG 120.—Enucleation of tonsils by dissection.

and the incision is enlarged by blunt dissection upward on to the base of the tongue and downward to the soft palate. The tonsil being grasped in holding forceps, it is drawn medially and the enucleation proceeds by gauze or forceps dissection which separates the organ from the muscle of the pharynx. A snip with scissors frees the palatine extremity of the

anterior pillar from the tonsil and the latter is then peeled from the posterior pillar towards the tongue. The lingual attachment alone remains, and care must be taken that no part is here left behind when final separation is made. It is advisable to crush the final attachment with forceps before it is twisted off for bleeding from this is not uncommon. A snare may be used for this purpose. A spurting vessel is sometimes seen in which case it is grasped by a hæmostat and ligated with catgut. An adrenalin swab is then packed into the fossa and attention is turned to the opposite side. When the second tonsil is enucleated its fossa is similarly treated, and after a few moments both sides are seen to be dry. Troublesome hæmorrhage rarely persists if gentle and accurate dissection in the correct plane has been carried out. Should the pillars should be sutured with two catgut sutures over a swab placed in the fossa. On the next day the sutures are cut and the swab removed.

Tonsillectomy by Guillotine—This method is unsuitable for buried tonsils and for those with a flat surface which cannot be made to project from the pharyngeal wall. It is better suited to children with rounded and prominent structures and in many of these a practised operator obtains a result equal to that from dissection. The speed with which it can be carried out and the small amount of anæsthetic required are its main advantages.

A closed Doyen's gag is inserted the child is anæsthetised preferably with ethyl chloride to such a depth that the cough reflex is just present. He is then turned on to his right side the gag is opened and the left forefinger is pressed against the anterior pillar of the fauces in a backward and outward direction pushing the right tonsil inwards. Holding the guillotine (of Mackenzie's type) in the right hand the ring is slipped over the projecting tonsil and while main

taining firm pressure with this in position the shaft of the instrument is brought upwards to the opposite corner of the mouth, so as to dislocate the tonsil from its bed. The blade is then thrust sharply home and the tonsil removed. The extirpation of the left tonsil is carried out with all movements reversed, and using opposite hands. Hæmorrhage, which may for a few moments be brisk, rapidly stops with the application of iced water to the face, and removal of adenoids, when present, is then proceeded with.

The assistance of the anæsthetist in steadying the head should be sought, and the table should be tilted slightly, feet upwards.

Excision of Adenoids

The operation usually is performed after the tonsils have been removed. The stage of anæsthesia should be such that the cough reflex is just present without that of deglutition being strongly established. Aspiration of fragments of adenoid tissue and of blood is thus guarded against and the free operation of the curette is unimpeded by the contraction of the pharyngeal wall. The patient is placed in the dorsal position the head being extended by placing a sand bag under the shoulders or by dropping the top flap of the table. A Doyen's gag is introduced and opened. a finger is passed into the naso-pharynx and the exact distribution of the lymphoid tissue is ascertained.

Undue prominence of the anterior tubercle of the atlas is noted and very occasionally an abnormality such as *meningocele* is discovered. In the absence of such irregularities the operation is a straightforward one. The tongue being depressed by a spatula held in the left hand a St. Clair Thomson's caged curette is introduced in the mid line the curved part being directed towards the larynx, until the posterior pharyngeal wall is reached. The instrument is then rotated through 180 degrees and the handle is raised

the cutting edge thus slipping behind the soft palate and coming in contact with the upper part of the nasal septum. Using a firm and steady stroke the edge is drawn across the roof of the naso pharynx and down its posterior wall, finishing with a very slight jerk which detaches the adenoid mass. The main mass being removed, outlying portions on the lateral pharyngeal walls or behind the Eustachian openings are removed by a few careful strokes of the curette. The child must then be turned upon his side and the face and mouth sponged with iced water when hæmorrhage rapidly ceases.

The operation is an easy one when carried out with precision and without haste, though time must not unnecessarily be lost. The amount of force must not be great its degree is readily learned by experience.

CHAPTER XII

FRACTURES AND DISLOCATIONS

By F P FITZGERALD, F.R.C.S.I.

*Surgeon Orthopaedic Department, Royal
Northern Hospital*

CLAVICLE J

THE majority of fractures of the clavicle occur as a result of indirect violence, due to a fall on the shoulder or on the outstretched hand. In children the fracture may be of the greenstick type.

1 **The Junction of the Middle and Outer Thirds** is the commonest site.

The outer part is displaced downwards by the weight of the limb. The sternomastoid muscle holds up the inner fragment. The fragments may overlap.

In adults the diagnosis is simple. Often it can be made by inspection alone—swelling and bruising may be seen, palpation makes it certain as the broken ends may be felt. Crepitus can be obtained but attempts to elicit this are painful and may be dangerous. In children the fracture may not be obvious, but within ten days a palpable swelling due to callus will be noticeable.

2 **The Inner End.**—Displacement is rare.

3 **The Acromial End.**—A fracture at this site is uncommon, and is caused by direct violence.

These conditions should not be mistaken for dislocations of the ends of the clavicle.

4 **Between the Coraco-clavicular Ligaments.**—A fracture in this position is also rare, and displacement does not occur. Localised tenderness and an X ray picture indicate the diagnosis.

5 **Separation of the Epiphysis** may occur. The centre appears at about the eighteenth year in the sternal end, and joins the shaft at twenty five years of age. The sharp edge of the outer fragment distinguishes the condition from anterior dislocation of the sternoclavicular joint with its rounded appearance.

Treatment

There are two essentials (a) The weight of the upper extremity must be supported (b) The shoul

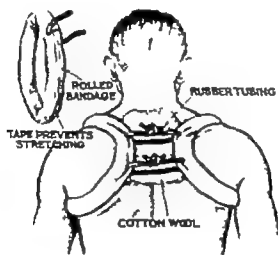

FIG 121.—Modified three-sling method.

ders must be braced backwards and maintained in this position.

Perfect splintage for this fracture does not exist. This is obvious when one considers the many methods of treatment described. One method only will be discussed here.

'*Three Slings*' with Collar and Cuff—Cotton wool is enclosed and sewn into a wide bandage to

form a quoit like ring. Two such rings are used. Two holes, 2 inches apart, are bored through each ring posteriorly. Two pieces of rubber tubing are passed through the holes.

The patient sits on a chair. The rings are applied above the shoulder joint and over the outer end of the clavicle on either side. The operator places his knee between the shoulder blades posteriorly and braces back the shoulders. The rubber tubing is tied under tension over a wool pad (Fig. 121). A collar and cuff sling is applied underneath all clothing.

The rubber tubing helps to maintain the tautness necessary to hold the fracture in position, while the collar and cuff tied close to the chin elevates the outer fragment. It is essential that these patients should attend for examination twice weekly. The slings become uncomfortable if not adjusted and severe chafing in the axilla and oedema of the arm may develop.

Sayre's Method (Fig. 122) may be useful in fractures in children.

Three weeks' fixation is sufficient in ordinary cases. A month is advisable in severe fractures.

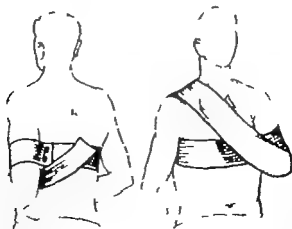

FIG. 122.—Sayre's method, showing position of limb and application of strapping. The skin surfaces of the chest and forearm should be separated by a layer of wool.

Rehabilitation

Exercises on overhead pulleys, when the fixation has been removed, will overcome any stiffness in the shoulder joint (Fig 123)

Most patients are fit for work at the end of 4-6 weeks

Complications

These are rare and result usually from direct violence. The axillary vessels may be injured producing a haematoma, an aneurysm, or even gangrene.

The brachial plexus especially the 5th and 6th cervical fibres may be injured. Callus may involve the suprascapular nerve.

Excessive drooping of the arm in the case of gross mal-union may cause stretching of the lower trunk of the brachial plexus over the first rib.

Non union is rare and if very troublesome is treated most effectively by excision of the outer fragment.



FIG 123.—The overhead pulley. This exercises the shoulder and elbow joints and discourages swelling.

HUMERUS

1 Anatomical and Surgical Neck Fractures.

—Fractures of the *anatomical* neck are usually the result of direct violence. They occur in the elderly and are uncommon.

Fractures of the *surgical neck* region (Fig 124) are usually the result of indirect violence. They may occur at any age, and are common.

The region of the shoulder joint is swollen and tender. All movements active or passive are resisted on account of pain. Shortening up to an inch may be present. Crepitus is rare owing to impaction.



FIG. 124—Fracture of the surgical neck of the humerus.

The fracture is generally impacted. If there is angulation the angle points forwards in the lateral plane. The lower fragment may be adducted or abducted. If the fragments are not impacted, a weight hanging plaster (Fig. 125) will maintain the position, provided the patient is ambulatory.

Splintage for this fracture is an unnecessary encumbrance. The patient is given a sling for a week. Radiant heat eases the pain.

Rehabilitation

Active exercises are encouraged from the beginning. If the force of gravity be eliminated by forward bending and a sling (Fig. 125) pain

on movement is reduced and the patient's co-operation achieved. Overhead pulleys (Fig. 128) may later be used and continued until a full range of movement has been obtained. Rotation movements are carried out most effectively by encouraging the patient to place the hand behind the neck and the back.

These patients can resume heavy work at the end of three months

Complications

Fracture Dislocation — This is diagnosed from simple dislocation by the fact that the tuberosities do not rotate with the shaft.

Treatment — (a) Strong steady traction with the arm almost vertical in a relaxed patient may reduce the dislocation and fracture

(b) If this method is unsuccessful open reduction is necessary. The shoulder is approached through an anterior incision, and the head is either levered back into the glenoid cavity or excised. Kocher's method of reduction (p 855) should never be attempted if there is a question of fracture-dislocation.

The axillary nerve may be damaged either at the time of the injury or by the subsequent manipulations causing paralysis of the deltoid muscle. This should be treated by placing the arm on an abduction splint.

Separation of the Epiphysis — This is usually a result of indirect violence, and resembles a surgical neck fracture. The epiphyseal line between the head



FIG 125 — Exercising the shoulder without straining a fracture of the humerus. The patient bends forward and downwards. The elbow is held at a right angle and suspended from the neck by a padded bandage. Plaster is used for fractures of the shaft of the humerus where weight traction is necessary. In this position all shoulder movements below a right angle can be performed painlessly.

and shaft of the humerus is often mistaken for injury in X ray photographs

The displacement is reduced by traction and a flexion of the extended arm. This is best performed with the patient lying on the floor. The operator sitting on a low stool in line with the patient grasps the wrist firmly, places his stockinged foot on the superior aspect of the shoulder joint, and applies forcible traction. Sometimes there is marked adduction backwards. This is reduced by placing the clenched fist behind the shoulder joint as a fulcrum and levering the abducted arm backwards.

2 Greater Tuberosity—These fractures are due to indirect violence, over 80 per cent. occurring as a complication of subglenoid dislocation.

An X ray picture is essential to clinch this diagnosis. Even then, care must be taken in the reading of the film to differentiate between a displaced greater tuberosity and calcification in the supraspinatus tendon.

In injuries to this region Codman's syndrome is present. There is a tender spot at the site of the injury to the greater tuberosity. The pain is referred to the insertion of the muscle way down the deltoid muscle. The arm can be abducted actively only through 40 degrees from the side. Passive movement is possible almost to the vertical position, but the patient winces as the arm passes from 90 degrees to 120 degrees, that is, as the tender spot rubs on the acromion.

The treatment is the same as in surgical neck fractures—that is, assisted active movements from the beginning—provided the fragments are not separated widely. If painful, the treatment may be supplemented by a course of radiant heat to the shoulder joint. If the pain is so severe in the early stages that active movements are interfered with, 5 to 10 c.c. of 2 per cent. novocaine are injected into the tender region, and full movements performed immediately afterwards. In intractable cases of Codman's syndrome the outer part of the acromion is excised.

These patients can resume their full work at the end of two months

The only notable complication of this injury is the stiffness that results if the joint is immobilised as part of the treatment. If this occurs, the shoulder is manipulated under a general anæsthetic unless pain is marked "Never manipulate a shoulder until the patient can sleep on it"

3 Shaft.—These fractures occur as the result of direct or indirect violence.

The history, pain and tenderness at the fracture site, the appearance, and the abnormal mobility make the diagnosis obvious. An X ray indicates the position of the fragments.

A detailed description of the position taken up by the fragments as a result of muscular actions is unnecessary nowadays, when X rays should always be available before a fracture is treated.

A plaster is applied from the axilla down to and including the elbow joint (Figs 126 and 127). A sling is provided.

Reduction is seldom necessary as the weight of the plaster and limb brings the fragments into line in almost every case. The forearm may be included if extra weight to reduce the fracture is desired or weights may be included or attached to the plaster.

During the time the fracture is immobilised, it is absolutely essential to prevent joint stiffness. The fingers



FIG 126.—A 3-inch U-shaped slab extends from the axilla round the elbow to the acromion. It is fixed by one gauze and two plaster bandages.

and wrist are free, and active movements of these joints are vigorously encouraged. The shoulder joint is exercised with the patient stooping forwards (Fig 125). This is painless and does not interfere with the alignment.

If the fracture is uncomplicated the patient can return to heavy work at the end of four months.

Complications

(1) *Radial Nerve Injury* —Weakness of dorsal flexion of the wrist may occur immediately from contusion or

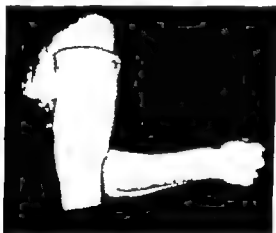

FIG 127 —Plaster completed.

division or as a sequel by involvement of the nerve in callus. The immediate treatment is the application of a cock up splint. Later exploration may be necessary.

(2) *Non-union* —This occurs more frequently here than in any other long bone, except the tibia. It is commonest when the fracture is through the middle third. This condition is treated by chip grafts from the ilium and an onlay from the tibia graft followed by efficient splintage.

4 *Lower End.*—Several types of fractures occur at the lower end of the humerus. From the point of

view of treatment and prognosis, it is essential to differentiate between them

Supracondylar

The fracture is just above the line of the condyles
(a) *Children*—The deformity depends upon the mechanism of the injury. A fall on the outstretched hand with an extended elbow causes the common backward displacement, or an *extension* fracture. A fall on the point of the elbow causes anterior displacement, or a *flexion* fracture.

(b) *Adults*—Falls on the point of the elbow causing *flexion* fractures are more common

Transcondylar

This is a fracture through the condyles in adults. In children it becomes an epiphysed separation. The epiphysis, with a flake of bone from the metaphysis, is displaced backwards.

The lower fragment is displaced backwards and inwards, and rotated medially that is, pronated.

It is impossible to differentiate clinically between these two types of fractures in children. They can, however, be distinguished from dislocations of the elbow by the fact that the three classical bony points—the two epicondyles and the point of the olecranon—have not changed their relative positions. The swelling, tenderness, and pain often prevent adequate examination. Hence X ray examination in all elbow injuries is essential.

Treatment

For both types a general anæsthetic is necessary.

Supracondylar—Any gross displacement is corrected. The elbow joint is flexed forcibly. This corrects the backward displacement. Then the flexion is decreased slightly and with finger and thumb on the epicondyles the lower fragment is manipulated medi

the flexion is reduced and the plaster is completed with the elbow at a right angle. The patient wears a sling to take the weight of the plaster.

The plaster is kept on for two months, but an interim X ray is taken at the end of a fortnight to confirm the position.

5 T- and Y-shaped Fractures.—These are really supracondylar fractures with a vertical line running through the lower fragment into the joint. They result usually from direct violence and are rare, and occur generally in adults.

Manipulation under the X ray control with powerful side to-side compression is attempted. If unsuccessful, open operation may be necessary.

6 Medial Condyle.—This fracture occurs usually as a result of direct violence. The line of fracture passes through the trochlea, and displacement, when it occurs, is downwards and backwards. The ulnar nerve may be injured.

The fragment can usually be manipulated back into position, and plaster is applied as in supracondylar fractures. If there is no displacement, active use is encouraged.

7 Lateral Condyle.—This usually follows direct violence. It may be due to indirect violence when the head of the radius is driven against the humerus. When there is no displacement, immobilisation is unnecessary and active exercises are recommended. When displacement is



FIG. 128.—Medial epicondyle included in joint

FIG. 129—Medial epicondyle reduced.

present, manipulation is attempted and, if unsuccessful, open reduction may be necessary.

8 Medial Epicondyle.—

This separation follows indirect violence from forcible abduction of the elbow joint. The flexor muscles are stretched and the epicondyle is avulsed from the humerus, and frequently pulled into the joint (Fig 128). The ulnar nerve is commonly involved.

Immobilisation in a sling is sufficient for slight displacement. If the fragment is in the joint, it must be replaced by manipulation or operation.

Method—Under general anaesthesia the extended elbow is abducted (Fig 130). This opens the inner



FIG. 130—Manoeuvre to reduce displaced medial epicondyle. The elbow is extended fully and the forearm supinated. The elbow joint is then forcibly abducted.

side of the joint and stretches the flexor muscles to which the epicondyle is attached. As a rule the

epicondyle "jumps" back into position (Fig 129)

Powerful faradism to the flexor group of muscles is sometimes successful

If these treatments fail, the fragment is either excised or stitched in position

10 Lateral Epicondyle.

—These fractures are rare, and seldom need any special treatment apart from immobilisation

10 Capitellum. — The capitellum may be displaced completely, and rotated by as much as 90 degrees (Fig 131)

Treatment

The patient is anaesthetised is adducted Then the joint

The extended elbow is grasped so that the fingers interlock on the inner aspect, and the two thumbs press upwards and inwards forcibly, so as to reduce the lateral rotation and displacement (Fig 132) The elbow is then immobilised for six weeks in plaster at a right angle, with careful moulding over the fragment (Fig 132) If the fracture is not reduced a grotesque



FIG 131.—The capitellum, with a flake of the diaphysis, is displaced and rotated laterally



FIG. 132.—Note the indentation in the plaster over the capitellum



FIG 133 —Old unreduced capitellum fracture.

appearance develops in later life (Fig 133)

Rehabilitation of Elbow joint Lesions

Patients should be encouraged to use the limb by taking part in games or pastimes, such as bowls, darts, carpentry and by the use of overhead pulleys (Fig 123) Massage, and passive or forced movements in the early stages, are contraindicated, as they lead to new bone formation, which may

limit permanently the movements of the joint. When there is no further fear of excessive bone formation, radiant heat and massage are helpful

Patients can usually resume their full work at the end of two months

Complications

- (1) Dislocation of the elbow
- (2) Nerve injuries, especially the ulnar nerve
- (3) Volkmann's ischaemic contracture
- (4) Myositis ossificans traumatica
- (5) Ossification in the ligaments.

ULNA

1 Olecranon —If the violence is direct, there is little separation of the fragments. If indirect, there is wide separation from the action of the triceps (Fig 134)

Diagnosis

Wide separation is obvious. In fractures resulting from direct violence, a small gap usually develops

This added to the swelling tenderness and pain on movement makes the diagnosis simple

Treatment

The gap (Fig 134) is closed by extension and manipulation (Fig 135) and a well moulded skin tight plaster applied with the elbow in full extension. A piece of thin adhesive felt is placed over the olecranon



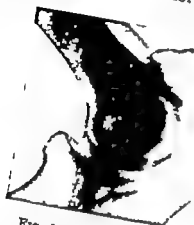

FIG 134.—Wide separation of the fragments following indirect violence.



FIG 135.—Same case treated in extension for eight weeks. There is firm union, and the patient, aged 77 obtained full movement.

area, and a plaster slab is fixed along the dorsal aspects of the arm forearm and hand by a gauze bandage 6 yards long. The cast is completed by two plaster bandages. During the application of the plaster and while it is setting the extension must be maintained and the fragments held together by firm pressure. The position is maintained for eight weeks. Then active movements help to restore flexion. Residual limitation of movement, which strange to say is very rare even in elderly people responds to manipulation. Active overhead exercises are essential to prevent circulatory trouble while in plaster (Figs 128 and 130)



FIG 136.—Another overhead exercise to prevent swelling and stiffness of shoulder

When there is no displacement, the fracture is treated in a sling for ten days. Operative fixation is seldom necessary. Excision has a certain vogue; it should never be performed if half or more of the olecranon is involved, as this would allow the elbow to dislocate forwards.

2 Coronoid Process.—

This is a complication of backward dislocation of the elbow joint. If the fracture is at the base of the coronoid process, the diagnosis is suggested by the fact that the dislocation readily recurs. If the tip only is fractured, an

X ray is necessary to discover the injury.

Treatment

The limb is incorporated in plaster. In fractures of the tip, the elbow is fixed in plaster at a right angle. If at the base, the elbow is flexed until the fragments are approximated, as shown by an X ray.

3 Shaft.—In isolated fractures of the ulna, the violence is direct.

Diagnosis

If the radius is intact, there is slight flexion of the upper fragment by the pull of the brachialis. The lower fragment is drawn towards the radius by the pronator quadratus. The posterior border of the ulna is subcutaneous and any fracture is palpable.

Treatment

The limb should be immobilised in plaster for six weeks. The method of fixation is discussed under fractures of both bones of the forearm.

In fractures of the upper third of the shaft where there is an anterior dislocation of the head of the radius (Monteggia) open operation may be necessary to reduce both satisfactorily.

4 *Styloid Process*.—Very rarely this is fractured without the radius being involved. It is diagnosed by a tender spot over the fracture, and pain at extremes of movements. If pain is severe it is treated in a plaster as for Colles' fracture. If the injury is old an injection of a few c.c. of novocaine is indicated.

RADIUS

The Head.—There are three types of displacement.

I The head may be impacted into the neck, so that the outer aspect is on a lower level than the inner but the upper table is unbroken.

II A vertical fracture through the middle or outer third of the head with or without downward and outward displacement of the outer fragment.

III Fragmentation of the head.

Diagnosis

Pain, swelling and tenderness over the head of the radius, with limitation of movement, especially extension and pain on pronation and supination are usually pathognomonic. The diagnosis should always be confirmed by X rays. It is essential that the antero-posterior X ray should be taken in full supination, and with as much extension as possible, so that a clear joint space is visible between the humerus and radius otherwise the fracture may be obscured.

Treatment

Type I—This is treated by encouraging active movements from the beginning. At the end of a week, the patient is usually able to return to work. It is impossible to reduce this fracture by ordinary manipulation.



FIG 137.—Type II showing downward displacement of outer segment of the head of the radius.



FIG 138.—Fragment replaced.

Type II (Fig 137)—The patient is given a general anæsthetic. The counter traction band is fixed over the arm. An assistant exerts traction by pulling on the fingers, with forearm fully supinated. The medial aspect of the elbow rests on a pad on a table. A piece of adhesive felt is fixed over the region of the fracture, and, using a blunt instrument, very forcible pressure

is exerted on the broken fragment in an upward and inward direction. It may even be necessary to use a broad punch and hammer to replace the fragment (Fig 139). The skin is not damaged by these manipulations, provided the felt is fixed accurately beforehand. Most cases can be reduced by this method provided the fracture is of recent occurrence (Fig 138 shows the position after reduction).

If manipulation fails or if the fracture has existed for some weeks the fragment can be elevated with a

Steinmann's nail or spike through a small incision over the head of the radius. If this is successful, the punch should again be applied in an attempt to impact the fragments.

Active movements are begun the next day.

Type III—Manipulation may be attempted, but usually the head will require excision by open operation.

In types I and II the patients can return to work within a week. In type III it depends upon the



FIG. 130.—The author's method. Traction is exerted on the supinated forearm. Counter traction by hand over the upper arm. The elbow rests on a pad of wool on a table. A piece of adhesive felt prevents skin damage from the punch.

severity of the injury. Limitation of movement is common. Osteo-arthritis progressing to ankylosis may occur in untreated cases.

Fracture of the neck of the radius can be elevated in the same way.

The Tuberosity—In this uncommon fracture the fragment is drawn upwards and forwards by the biceps and can be felt on the anterior aspect of the joint, especially when an active attempt is made to flex the elbow.

The arm is immobilised in the fully flexed and supinated position by strapping, the object being to relax the biceps and preserve supination.

The Shaft

(a) *Upper One third* —Above the insertion of the pronator teres the upper fragment is supinated by the biceps and supinator, and flexed by the biceps. The lower fragment is pronated and approximated to the ulna, thus usually causing an angle pointing inwards.

(b) *Middle and Lower One thirds* —Below the insertion of the pronator teres, the upper fragment is in the mid position. The lower fragment is pronated and both are approximated towards the shaft of the ulna. The treatment is discussed under Radius and Ulna.

RADIUS AND ULNA

1 *Upper and Middle Thirds* —With direct violence, the break usually occurs at the same level in both bones. In indirect violence, the ulna is frequently broken at a higher level than the radius. The fractures are commonly greenstick in children.

The displacement varies greatly according to the obliquity of the fracture, and the character and direction of the violence. The fragments are often approximated. Overlapping is common.

The diagnosis is easy on account of the abnormal mobility, the pain, tenderness and crepitus at the fracture site.

Treatment

In fractures of the upper third of the radius the forearm is put up in *supination*. In all others it is put up in mid position. The elbow joint is at a right angle and is included in the plaster.

Method —The patient is anaesthetised on a flat table. A counter traction band is placed over the arm close to the elbow joint. Manual traction is exerted

by an assistant pulling on the index, middle, and ring fingers with one hand, and the thumb with the other (Fig 140) Slipping can be prevented by painting



FIG 140 —Interosseous pressure \bar{P} exerted to separate fragments.

the fingers with mastisol and covering them with gauze, or by bandaging with elastoplast. Mastisol is easily removed with spirit. The operator's fingers and



FIG. 141 —The rods being applied over interosseous space to maintain separation of fragments.

thumbs then exert powerful pressure on the interosseous space, so as to separate the fragments (Fig 140) Separation is maintained by the application

over the plaster slabs of two wooden rods, each twice the thickness of an ordinary lead pencil and 4 inches long (Fig 141) The rods are pressed in forcibly on the slabs between the broken ends (Fig 142)

A slab is made from a 6-inch plaster bandage 5 yards long This is long enough to reach from the upper third of the arm behind the elbow to the knuckles It is applied directly to the skin and well



FIG 142.—Forelble pressure is maintained over the rods until the plaster has set.

moulded to the contour of the limb The edges at the elbow are nicked and folded over evenly One wooden rod is placed along the back of the slab between the bones at the fracture level Then a gauze bandage 6 yards by 6 inches, is rolled on to fix the slab and stick This bandage is not applied tightly but it must never be omitted as it leaves an area on the limb which is uncovered by plaster to allow for swelling

A short slab 4 inches wide, is applied to the volar aspect of the forearm from elbow to wrist, and another rod is placed along it and fixed by a circular plaster bandage While traction is maintained, forcible pressure is exerted on the two rods to separate the broken

ends. Two more circular bandages are now applied over the arm, forearm and wrist (Fig 142).

In fractures of one bone with overlap simple traction, however powerful may not be sufficient. An attempt is made to hitch the end of one fragment on to the other. This is done by forcibly angulating the fragments until the edge of one can hinge on that of the other and then straightening the angulation (Fig 144)



FIG 143.—A counter traction band with spreader is in position over the upper arm. Manual traction is exerted on the fingers. The plaster extends from knuckles to elbow.

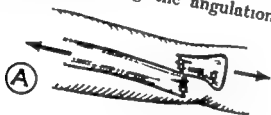

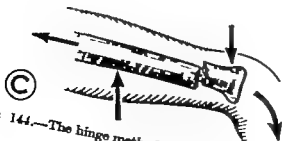

FIG 144.—The hinge method for reducing overlap.

2 Fractures of the Lower Third of the Forearm.—

The deformity is usually due to a backward displacement of the lower fragments with angulation pointing forwards. Occasionally the fracture is complete, with marked angulation and overlapping.

The history, tenderness and obvious deformity make the diagnosis simple.

In the greenstick type, the deformity can be corrected by manual manipulation. Even in small children powerful pressure is necessary. The operator should aim at over-correction which seldom does more than correct the deformity. It is a mistake to be gentle through fear of making the fracture complete. If it is complete, traction and manipulation, as for both bones at a higher level, are used, or the hinge method described above may be necessary. In greenstick fractures it is usually safe to leave the elbow free unless the distal radio-ulna joint is dislocated, when the elbow must be included and the forearm supinated.

Method—A slab is applied from elbow to knuckles, and fixed with a gauze bandage 8 yards by 6 inches and one circular plaster bandage. The index finger and thumb are separated by a pad of wool. In adults the elbow must be included as in fracture at a higher level.

COLLES' FRACTURE

This is a fracture of the lower end of the radius, the ulnar styloid being broken commonly (Fig. 145). It occurs usually as a result of a fall on the outstretched hand.

There are four elements in the deformity

- 1 Impaction
- 2 Backward displacement and rotation
- 3 Radial deviation
- 4 Supination

Comminution is common

FRACTURES



FIG 145 — X-ray of a typical Colles fracture.
Note the dislocation of the distal radio-ulnar joint

Dislocation or subluxation of the distal radio-ulnar joint is present to some degree in every case. The ulnar styloid is displaced laterally.

Diagnosis

The history and the 'dinner fork deformity' are classical. On palpation the radial styloid is at the same level or even higher than that of the ulna all movements are limited and painful swelling and tenderness may be severe. An X ray confirms the diagnosis. In cases a week or more old discoloration due to the hæmatoma is evident on the inner side of the elbow joint.

Treatment

The patient is anaesthetised with nitrous oxide. Local anaesthesia is indicated when a prolonged manipulation is necessary or when general anaesthesia is contraindicated. A counter traction band is placed over the arm above the elbow the other end being fixed to a hook in the wall. If a band is not available, a wide strong bandage can be used. A loop is made on one end for the arm, and the other tied to a door handle.

Traction



Flexion



Pronation



Ulnar
deviation



FIG 148

Reduction—Four movements are carried out to reduce the four elements in the deformity (Fig 146)

- (1) Powerful longitudinal traction.
- (2) Forceful volar flexion
- (3) Ulnar deviation
- (4) Pronation

Fixation

The thumb and lateral three fingers are then taken by an assistant, the thumb in one hand and fingers in the other, in a position of ulnar deviation, and strong traction is maintained as in fractures of the forearm. A more powerful pull is kept up on the thumb and it is so held that it makes a straight line with the radial border of the forearm and forces the wrist into ulnar deviation. The forearm is measured from the knuckles to the elbow, and a 6-inch plaster slab made to this measurement. It is applied to the dorsum of the forearm and wrist, being accurately moulded so that the narrowest part of the cast is at the wrist. A small piece of wool is now placed between index finger and thumb and the slab wrapped on by a gauze bandage. The plaster is allowed to set care being taken that the hand is in mid position, *not volar flexed*, and in *full ulnar deviation* (Fig 147)



The patient is warned about obstruction to the circulation and is examined next morning. If the fingers are very swollen, the gauze bandage is reapplied,

FIG 147—The dorsal slab extends from the knuckles to below the elbow. It is moulded accurately round the wrist. The hand is in full ulnar deviation.



FIG 148—The gauze bandage is replaced weekly and the wrist area strapped.

and the patient recommended to elevate the limb at home. If the circulation remains satisfactory, the bandage is changed in three days time.

Rebandaging

If a circular plaster bandage is applied over the gauze which holds the slab in place, the fracture will slip, because when the swelling subsides, the slab is no longer in firm contact with the limb. This difficulty is obviated by reapplying the gauze bandage very firmly twice a week. If circular strips of strapping are applied firmly over the bandage at the wrist, once weekly is sufficient (Fig 148).

In patients under 60 years, plaster is maintained for four weeks. In older patients it is maintained for six weeks.

Rehabilitation

It is impressed on the patient from the beginning that the following movements are essential.

The Shoulder Joint—The patient is encouraged to place the hand behind the head and behind the back, i.e. full external and full internal rotation.

The Elbow Joint—Extension and flexion are usually easily obtained. They are very important to prevent the stiffness occurring from the spreading hæmatoma on the inner aspect of the joint. Pronation and supination are more difficult, as the pronator quadratus and the distal radio-ulnar joint have been injured by the fracture. This movement must be

1 FRACTURES

305

performed with the elbow close to the side. It can be encouraged by turning a door knob or a special instrument.

Fingers—All the finger joints must be flexed and extended fully. The thumb is opposed so as to meet the little finger.

The patient is encouraged to use the hand as normally as possible. Preferably, he should do his usual work, or imitate it by similar or less strenuous exercises, such as typewriting.

These patients can usually return to work in seven weeks.

Complications are rare, they are

1 *Recurrence of the Displacement due to Faulty Splintage*—This is prevented by rebandaging the cast.

2 *Persistent Pain over the Fractured Ulnar Styloid*—A manipulation provided the fracture is three months old may give relief. If this fails a few c.c.s of novocaine are injected into the tender spot, and the patient encouraged to use the wrist while the anæsthetic is still acting. Finally, excision may be necessary.

3 *Rupture of the Extensor Pollicis Longus Tendon* occurs in 2 per cent. of cases from fraying over the proximal end of the lower fragment. It may be noticed as soon as the second week by the patient's inability to extend the terminal joint of the thumb. A simple means of restoring function is by a "gap" suture (Trevor). In this method the tendon ends are not approximated but are connected by a couple of strands of stout nylon. The patient can use the thumb safely in a fortnight. Suture of the distal end of the tendon to the abductor longus pollicis tendon, or transplanting one of the extensor tendons of the toes as a graft are also used.

4 *Sudeck's Osteoporosis* (Fig 149) is a condition in which rarefaction of bones of the wrist and hand is out of all proportion to the injury. There is persistent pain may be for months, narrowing of the joint spaces of the wrist, and sweating of the hand. The condition



FIG 149—Sudeck's osteoporosis, showing marked rarefaction of carpus

is said to be due to involvement of the dorsal interosseous nerve. It is best treated by immobilisation in plaster with active use of the fingers. Periarthral sympathectomy of the brachial artery has been used. The condition may take a year to disappear.

SEPARATION OF THE LOWER RADIAL EPIPHYSIS

The lower fragment is displaced and rotated backwards. Usually a flake off the dorsal aspect of the diaphysis remains attached to the epiphysis.

There is a slight 'dinner fork' deformity. Swelling is marked, crepitus is absent. Pain and tenderness are present at the site of the displacement. An X ray confirms the diagnosis.

Treatment—As for a Colles fracture. Swelling may be troublesome, and these children should always be examined on the following day.

THE CARPUS

Scaphoid.—Fracture is due to indirect violence.

Displacement.—In many cases the fracture consists of a crack running through from the carpal to the radial articular surface, without displacement. The displacement that occurs in complete fracture consists of a gap between the fragments. When however,

there is a fracture of the scaphoid accompanied by an anterior dislocation of the semilunar the proximal scaphoid fragment is displaced forward. When the dislocation has been reduced this should be remembered and the fracture reduced at the same time. To do this the thumb which has pushed forward the os magnum (Fig 202) should be transferred a little laterally to push the distal scaphoid fragment forward very forcibly.

Even nowadays with modern X ray facilities this fracture is not always recognised at first. Every crack in the scaphoid, especially if it traverses the width of the bone, should be treated with respect. A crack, if untreated will end as a well marked gap. Patients have been known to complain for years of slight pain on full radial deviation of the wrist, without a fracture being recognised. Tenderness in the anatomical snuff box and on the dorsal aspect of the wrist over the scaphoid together with pain on forced abduction or adduction of the wrist suggest a fracture of the scaphoid. De Quervain's stenosing tendovaginitis is often mistaken for a scaphoid fracture. In this however the pain and tenderness are always on the lateral side of the radial styloid and not over the anatomical snuff box. X rays are essential to corroborate the diagnosis. An *oblique* X rayed again at the end of a fortnight.

Treatment—The wrist after reduction is immobilised by a plaster cast as in the case of a Colles fracture and the thumb metacarpal is included. It is reinforced by one or two circular plaster bandages and fixed in a position of slight dorsal flexion and ulnar deviation.

In recent fractures with no separation, the plaster is removed at the end of two months. Where separation exists, it is retained for three months and further treatment governed by the X ray appearances.



FIG 150.—Note the tapering of the radial styloid indicating osteo-arthritis.

Old fractures, even after years will sometimes join if immobilised for long enough but there is a risk of wrist stiffness

Complications

Non union — This can be treated by prolonged immobilisation as above or by grafting. Excision of one or both fragments or of the whole proximal root gives a weakened wrist. Osteo-arthritis is liable to occur in neglected cases (Fig 150)

Patients with recent fractures treated efficiently are able to return to their work within three months

Fractures of the Other Carpal Bones are uncommon and are treated on the lines laid down for scaphoid fractures

METACARPALS

The displacement consists of angulation pointing backwards and shortening when the fracture is complete. Often the displacement is negligible.

The history, the shortening of the knuckle, the pro-



FIG 151 — Before reduction.



FIG 151A — After reduction.

trusion and swelling over the posterior aspect of the bone, and the localised tenderness suggest the diagnosis. An X ray is confirmatory (Figs 151 and 151A).

Treatment

If there is displacement, the patient is positioned as in Fig 152. Then strong manual traction is exerted on the finger corresponding to the broken metacarpal. In the common greenstick fracture at the neck



FIG 152.—Method of reducing fracture of neck of metacarpal. A counter-traction band is placed over the arm. Traction and hyperextension are exerted on the affected digit.

of the 5th metacarpal, powerful pressure must be exerted on the posterior aspect of the fracture with the thumbs, while traction and hyperextension are carried out on the finger (Fig 152). Although this hyperextension is forced, it never damages the ligaments. When the shaft is broken a long plaster as for a Colles' fracture and including the involved metacarpo-phalangeal joint is used. If the fracture is in the neck of the bone, a short plaster (Fig 153) is sufficient.

A plaster slab long enough to extend from the proximal interphalangeal joint to below the wrist, is applied to the dorsal aspect of the hand (Fig 153). The slab is cut away from the *unaffected* fingers at



FIG 153.—A short plaster is used for fracture of the necks of metacarpals. It allows for wrist and finger movements.

the level of the knuckles. This leaves the slab continuous on the dorsal aspect of the first phalanx of the affected digit. Traction is maintained on the finger while the plaster slab is fixed by a gauze bandage, which also fixes the extension of the slab on to the finger. Then, with the thumbs, the plaster is moulded forcibly on the posterior aspect of the broken bone to maintain the reduction of the angulation. The plaster is completed by one circular bandage. *The metacarpophalangeal joint is fixed in a position of semiflexion and the digit should be so rotated that when flexed it will point to the scaphoid tubercle*

If the joint is immobilised in a position of extension severe residual stiffness is the result. Elaborate measures, such as pin traction through the fingers, are unnecessary, unless marked shortening recurs after reduction of oblique fractures, and in the case of Bennett's fracture

BENNETT'S FRACTURE

This is a fracture of the volar pyramidal shaped process of the base of the first metacarpal together with a dorso-lateral dislocation of the metacarpal on the lesser multangular bone (Fig 154)

Treatment

A hole is bored through the base of the distal phalanx of the digit $\frac{1}{4}$ inch superior to the cuticle

from side to side. The finest drill available is used. A piece of very fine wire is then passed through the phalanx, the skin wire junctions are sealed with mastisol. The joint is positioned as in metacarpal fractures (Fig 155) and the thumb forcibly abducted and extended. This reduces the fracture (Fig 156). A plaster slab is applied as in a Colles' fracture but it is cut away over the lateral side of the hand and wrist leaving the fracture site free. A well padded Böhler's wire finger splint is fixed along the radial side of the thumb with a plaster bandage



FIG 154.—Bennett's fracture-dislocation.

wrist and back of the hand. It protrudes for 1 inch



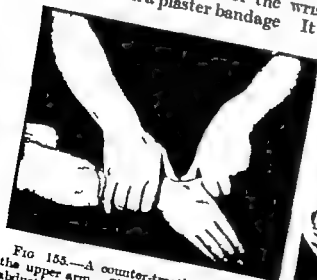

FIG 155.—A counter-traction band fixes the upper arm. Showing how traction in abduction, using thumbs as a fulcrum reduces the fracture-dislocation.



FIG 156.—After reduction

beyond the tip of the thumb. The wire is attached to the end of the splint (Fig 157). Thumb and splint are together forcibly hyperextended and strong



FIG 157—The plaster fixes the finger splint along the lateral aspect of the thumb. This is attached to the wire which passes through the pulp or preferably through the actual phalanx of the thumb

pressure is exerted on the dorso lateral aspect of the base of the first metacarpal to reduce the fracture dislocation

By this method of fixation all the unaffected fingers are free, and full range of movement, as in Colles fractures is possible from the beginning

PHALANGES

Fractures of these bones may be confined to the shafts or may involve the joints

The violence is either indirect or direct. In the terminal phalanx, fractures of the shaft are due to crushing injuries

Fractures of the shaft, due to



FIG 158—Typical angulation in fracture of shaft of phalanx.

indirect violence, show a typical deformity with the angle pointing forwards (Fig 158). Fractures due to crushing violence display a "burst" appearance. In fractures involving the joint, a condyle may be displaced. The extensor tendon is sometimes torn off the terminal phalanx, frequently carrying with it a flake of bone and causing mallet finger. The history and the appearance of the finger are usually diagnostic but the diagnosis should be confirmed by an X ray.

Treatment

Type 1—Where the shaft of the proximal or middle phalanx is involved

The patient is anaesthetised and a counter traction band placed in position as for a Colles fracture. A plaster slab is then applied so as to cover the affected digit and the back of the hand as far as the wrist. The prolongation of the slab should extend as far as the distal interphalangeal joint in fractures of the proximal phalanx to allow movement of the terminal joint. When the middle phalanx is involved the distal joint must be included. The slab is fixed with a gauze bandage. Then powerful traction and flexion are exerted on the affected finger, to correct the shortening and angulation. This position is maintained until the slab is set. The plaster is completed by another circular bandage.

This method has the advantage of leaving free the wrist the unaffected fingers and in many cases the terminal joint of the injured finger (see Metacarpals). It obviates the tiresome stiffness which so commonly follows fractures of the phalanges when treated in the extended position. Wire traction is rarely needed.

Type 2—Where a condyle is displaced. The fracture is manipulated under X ray control. Strong lateral or medial pressure is used and the finger put up in plaster. In an old case the fracture

is broken down first. If reduction is not maintained pin traction is used (see p. 310).

A dorsal plaster slab 8 inches wide is applied from elbow to knuckles and wrapped on with a gauze bandage. A 4 inch volar plaster slab is applied from the wrist to the elbow. A padded Böhler's finger splint (Fig. 150) is fixed along the front of this slab and volar aspect of the finger. It projects 1 inch beyond the tip of the finger and is maintained in position by a circular plaster bandage. Both finger and splint are semi flexed. The traction wire is fixed to the notch at the end of the splint.

FIG. 150.—The wire has been pushed through the pulp and fixed to the end of the splint. Finger and splint have then been flexed thus exerting traction and reducing angulation.

Then by increasing the flexion traction can be exerted on the displaced fragment, and the fracture reduced (Fig. 150). Radial or ulnar deviation may be necessary.

Type 3—Where the insertion of the extensor tendon has been avulsed causing a mallet finger. A plaster is applied as for metacarpals (Fig. 158) and phalanges, and extended to include the extremity of the finger. The tip is then firmly

pressed against the patient's thumb tip. The proximal interphalangeal joint is therefore kept at a right angle while the distal joint is hyperextended. This position is maintained until the plaster has set (Fig. 160). The plaster is removed at the end of six weeks.

Type 4—Where the terminal phalanx is crushed.

These injuries are often compound. The wound is excised and sutured where possible, and splinted in slight flexion. Closed fractures are treated by immo-

bilisation in semi flexion using narrow strips of strapping (see Fractures of Toes)

Severe finger fractures should be immobilised for one month

Throughout the period of fixation and until full movement is regained the patient is encouraged to exercise the remainder of the upper limb. Special attention is paid to finger pulleys and if possible exercises simulating the patient's work.

Patients should be able to return to their full work within six weeks

Complications

1 Stiffness of the interphalangeal joints is best treated by the 'push and pull' method.

Push and Pull Method—A dorsal cast is applied from knuckles to elbow and fixed by a gauze bandage. Then one end of a stout 4 inch linen bandage, 2 yards long is placed along the dorsal aspect of the cast, and fixed by a circular plaster bandage. The linen bandage is brought over the forearm and elbow round the back, over the front of the chest and the same shoulder and finally pinned to itself. The patient compresses the back of the fingers against the linen bandage by pushing thus increasing flexion. This method is gradual and does not produce the deleterious reaction so common after vigorous manipulations for stiffness



FIG 100—The distal interphalangeal joint is hyperextended. The proximal joint is flexed to a right angle. Both are held in position by plaster. This is an alternate method of applying the plaster. It is preferable however to incorporate the hand. This prevents the plaster from slipping

2 In compound fractures, the tendons may be severed. If the wound is clean excision and tendon suture is performed. Lacerated wounds are merely excised and the repair of the tendon postponed until the risk of sepsis has diminished.

SPINE

The common sites are the bodies and transverse processes of the vertebræ, especially in the lower dorsal and lumbar regions.

Fractures of the bodies of the vertebræ are due to hyperflexion. Fractures of the transverse processes are due to direct violence.

The bodies of the vertebræ may be comminuted or a simple wedging may result from the collapse of the upper part of the anterior wall. In fracture-dislocations a fragment is often torn off the upper anterior lip of the lower vertebra by the slipping forwards of the body immediately above.

The history, the localised pain and tenderness and the visible or palpable prominence of the affected spinous process suggest a fracture. The 'anvil' test, percussion of the spinous process is very helpful. This is confirmed by lateral and anterior X-ray plates.

Treatment

First Aid—Every patient with a suspected fracture of a lumbar or dorsal vertebra is placed and transported in the prone position. Fractures of a cervical vertebra are placed in the supine position with gentle traction on the head.

Reduction—The patient, wearing a stockinette vest, is placed on an operating table, face downwards. A stout 4-inch band is passed under his chest, and connected to an overhead block and tackle. By this means the shoulders and chest are gradually

raised off the table, thus hyperextending the spine. The end of the table is then let down (Fig 161). If the patient has been given a suitable injection of omnopon and scopolamine, this position is tolerated and anaesthesia is unnecessary. This procedure is sufficient to reduce the fracture without manipulation in most cases. Pressure on the spine may be necessary before reduction is achieved. If a block and tackle

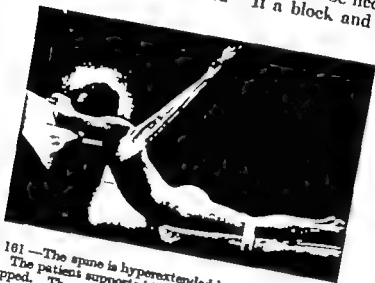

FIG 161 —The spine is hyperextended by a band with block and tackle. The patient supports himself on a padded chair. The legs are strapped. The stockinette vest in this case has been omitted.

are not available hyperextension can be obtained by suspending the patient between two tables. The patient is positioned as described and then the table is tilted so that the part under the patient's thighs is lowered that is into the Trendelenburg position. If possible a lateral X ray is taken after manipulation.

Pads of wool, which when compressed are $\frac{3}{4}$ inch thick, are applied over the iliac crests. A pad $\frac{1}{2}$ inch thick, is placed along the length of the spine. The pads are maintained in place by a gauze bandage. A plaster jacket is then applied.

Method—Lighten 6-inch bandages are required. Four circular bandages are applied. Over these four vertical slabs are placed—an anterior extending from the sternal notch to the front of the pubis, two lateral from the axillæ to below the iliac crests and one posterior from the first dorsal spine to the natal cleft. The slabs are fixed by four more circular bandages. Two long slabs are applied round the upper and lower borders of the cast, which is completed with four circular bandages. The cast is moulded accurately over four regions—the lumbar lordosis, the upper sternum, the symphysis pubis and the iliac crests. It is trimmed to allow free arm movement and flexion at the hips to 90 degrees. The edges of the stockinette vest are turned down and fixed with plaster cream or an additional bandage. The plaster is allowed to set, the traction released and the extension band removed.

Fractures of the cervical region are treated in a plaster jacket applied while traction is maintained on the head. The cast is moulded to the lower borders of the mandible and the occipital bone. Padding round the neck is essential. Cervical fracture dislocations need skeletal traction applied to the skull.

The patient who has been treated thus should get up at the end of a week. Then he is encouraged to take as much exercise as possible, preferably in a massage or rehabilitation centre. Exercises at first are gentle, such as straight leg raising with the patient lying down. He is taught to carry weights on his head and to put both upper and lower limbs through their full range of movement twenty times daily. Later the patient lies face downwards and lets his trunk flex forwards over a table with his legs held, until he can almost touch the floor, then slowly rises to the horizontal position again. The period of immobilisation is from four to six months.

Patients whose occupations are sedentary go back to work while in plaster. Those engaged in heavy work may not be able to return to it for many months.

Complications

1 *Fracture-dislocation* —If manipulation fails operative measures may be indicated. Paraplegia is common. Every case of a fracture of the spine must be examined for this complication.

2 If a fracture has been "missed" or the fixation discontinued too soon *Kummel's disease* results (Fig 102). This is simply a gradual increase in the wedging of the vertebra due to the body weight above the fracture. It is associated with aching



FIG 102.—Kummel's disease. Note that only the upper surface of the vertebral body is compressed.

pain in the back at the level of the injury. The treatment consists of immobilization of the spine in a plaster jacket as above, for four to six months. Spinal fusion may be necessary.

Fractures of the Transverse Processes —These are treated by early active exercises, and physiotherapy or injection of novocaine.

PELVIS

1 **Above the Acetabulum (False Pelvis)** —(a) Fractures of the blade of the ilium are due to direct violence. They are treated by rest in bed for three weeks. A binder is applied if the fragments are displaced laterally. The prognosis is good.

(b) Fractures of the anterior superior spines are due to direct violence. If displaced markedly they are pegged in position by open operation.

2. **Below the Acetabulum (True Pelvis)** —(a) The ischial tuberosity or one of the pubic rami is fractured as a

result of direct violence. The patients are kept in bed until the acute tenderness has disappeared, and are then encouraged to walk.

(b) Fractures of the lower part of the sacrum and the coccyx are usually the result of direct violence — e.g. kicks, falls, or parturition.

The patient complains of pain when sitting or on any movement of the pelvic diaphragm such as defaecation. Rectal examination is important.

Treatment — The patient is confined to bed until the acute symptoms disappear which usually takes a fortnight. If pain persists in spite of local measures such as diathermy it may be necessary to excise the coccyx, but this should only be done as a last resort as the results are not always satisfactory.

3 Fractures involving the Acetabulum.—Occasionally the head of the femur is driven inwards thus fracturing the acetabulum. This is reduced by exerting powerful traction on the lower limb while the pelvis is fixed. If possible, a Hawley table or Anderson's well leg traction is used. A lateral pull is exerted by means of a roller towel passed round the upper third of the thigh. This with the longitudinal pull reduces the central dislocation of the head of the femur and the fragments of the acetabulum are replaced.

Fissured or star-shaped fractures of the acetabulum may occur. They are diagnosed by X rays and the patient is allowed up at the end of three weeks.

In dorsal dislocations of the head of the femur the posterior lip of the acetabulum may be broken. The dislocation is easily reduced but readily recurs. It is treated by extension as in the case of complete fractures of the pelvis. Traction is maintained for at least twelve weeks.

4 Fracture-dislocations of the Symphysis Pubis.—The wide gap which exists between the two parts of the symphysis and which of necessity causes subluxation of one of the sacro-iliac joints is treated by a wide sling. This passes underneath the pelvis crosses over the abdomen to the opposite side, and is slung over a Balkan beam on either side by means of weights and pulleys.

5 Where the bony ring of the pelvis is broken, both pubic rami are involved together with a vertical fracture usually

FRACTURES

321

through the posterior part of the ilium lateral to the sacro-iliac joint, and sometimes on the opposite side of the pelvis.

The lateral fragment is displaced upwards carrying with it the lower limb.

The patient is shocked unable to stand and suffers from severe pain. Any movements of the limb on the affected side are very painful, and should be performed gently to avoid injuring the soft tissues. An X ray confirms the diagnosis (Fig 103)



FIG 103.—The ilium is fractured just lateral to the right hand iliac joint: it is displaced upwards. On the left side the ram of the pubis are broken. The symphysis is dislocated.

Treatment—A Steinmann's nail is driven through the crest of the tibia and the patient put to bed on a Braun's splint (see Method p 323). A stirrup is attached to the nail and ten pounds traction applied by a cord which passes over a pulley on a Balkan beam (Fig 108). If both sides of the pelvis are fractured two Braun's splints and a double Balkan beam are used. The foot of the bed is elevated on blocks to provide counter traction.

Complications—These are mainly injuries to the soft parts e.g. the urethra, bladder, rectum, and vagina. As a preliminary to any treatment in fractures of the pelvis a catheter must be passed. This is necessary to exclude rupture of the urethra or bladder. If hemorrhage is occurring from the urethra but a catheter can be passed and clean urine obtained the diagnosis of a partial rupture of the urethra is made and a soft rubber catheter tied in. On the other hand if it is impossible to pass a catheter rupture of the urethra is present

and an open operation for suture indicated. The patient is warned not to pass urine so as to limit extravasation. If no hemorrhage occurs from the urethra a catheter is passed to test for a ruptured bladder.



FIG. 164.—Impacted fracture of the femoral neck. Note the abduction or coxa valga.

FEMUR

Fractures of the Neck—These may be close to the head through the middle of the neck, or at its base. The lower fragment may be adducted or ab-

ducted in relation to the upper

Abduction fractures (coxa valga) are impacted. They result from a fall on the greater trochanter (Fig 164).

In adduction fractures (coxa vara) the violence is indirect, and the fragments are rarely impacted. The patient lies with the leg in external rotation. There may be an inch or more of shortening. The iliotibial band is slack. The greater trochanter is above Nelaton's line and the base of Bryant's triangle is shortened. X ray photographs in two planes are essential.



FIG 165—A short plaster spica. Note the moulding over the iliac crests and trochanter.

Treatment

Abduction Fractures—The fracture is treated by means of a close-fitting short plaster spica (Fig 165), and the patient is encouraged to walk from the beginning. No attempt is made to reduce the fracture, as the impaction will be broken down, and the fracture turned into the much more serious adduction type.

Adduction Fractures—If old or shocked the patient is put to bed on a Braun's splint with twelve pounds traction on a pin through the crest of the tibia until the acute symptoms have disappeared. A Smith Petersen pin is then inserted.

Method—A linen bandage is wrapped firmly round the oblique and upper horizontal bars of a Braun's splint. The bandaging begins at the proximal end and is made bow-string

tight as far as the angle of the splint. A clip holds the tension here temporarily. The bandaging is continued loosely for three turns along that part of the horizontal bars where the calf will rest (Fig 166). Another temporary clip is applied. Finally the bandaging is continued tightly to within 2 inches of the vertical upright. The bandage is sewn along the margins of the bars on both sides.

The limb is laid on the splint which rests on a "fracture bed" that is a bed in which boards have been placed under the lower half of the mattress.

The region of the tibial tuberosity into which the patellar tendon is inserted is made surgically clean by ether soap and

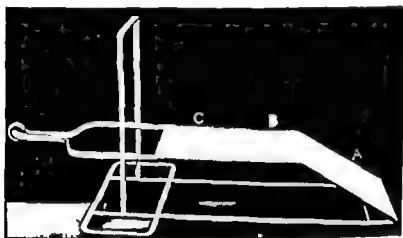

FIG 166.—The oblique bars of the splint are bandaged very tightly at A, to support the thigh. The bandage is applied loosely at B to allow for the contour of the calf. It is tightly applied again at C for the leg.

Dettol. The leg is elevated and the surgeon places a sterile towel along the splint, on to which the leg is lowered. Two more towels are placed transversely across the leg so as to leave exposed the tibial tuberosity.

Five cubic centimetres of 2 per cent. novocaine are injected into the tissues down to the bone on either side, $\frac{1}{2}$ inch behind the tubercle. The point of the Steinmann's nail is pushed through the anaesthetised skin down to the bone of the tibia (Fig 167). Then it is pushed or preferably hammered

through, until it appears at the outer side. A dressing of mastisol and balsam of Peru on wool covers the junction of nail and skin.

Böhler's U-shaped stirrup is then fixed to the nail. This allows movement between it and the nail without any movement taking place between the nail and the bone.

Many other types of stirrup and Kirschner wire suffer from the great disadvantage that if movement occurs the nail or wire must rotate in the bone. This encourages sepsis.

Morrison's type of Balkan frame is the best (Fig. 168). It is made from gas piping and can be assembled and dis-



FIG. 167.—The nail is lowered to the horizontal and driven through by means of a hammer.

mantled easily. A cord is fixed to the stirrup and brought over a pulley on the Balkan frame and the weights are attached. The line of pull must be in the line of the femur. Another cord is then tied to the outer part of the nail and the horizontal cross-bar of the overhead frame. By tightening the cord, external rotation is controlled.

In order to prevent foot-drop a piece of 3-inch strapping is placed along the sole of the foot, painted with mastisol, and fixed by a gauze bandage. The upper end of the strapping is then fixed to the horizontal cross-bar of the Braun's splint or to a weight over a pulley on the Balkan beam. The splint and Balkan beam are abducted to the desired angle, then the splint is fixed by cord to the foot of the bed.

Counter traction is obtained by the body weight. It is



FIG 188.—1 U-shaped tractor or stirrup. 2. Morrison's frame. 3 Spain's type of weight hanger and weights. 4 Cord controlling external rotation. 5 Cord and weight preventing drop-foot.

made to act by elevating the foot of the bed on blocks from 12 to 24 inches high, so that the patient tends to slip along the inclined plane towards the head of the bed. The middle of the patella must be opposite the angle of the splint except in supracondylar fractures of the femur. A box is placed between the sound foot and the end of the bed. By pushing against this the patient can regulate his position. He is encouraged to sit up on a bed rest and move as much as the position allows. These movements reduce the risk of embolism and chest conditions.

Adduction Fractures in healthy patients are reduced and fixed by a Smith Petersen pin or bone graft as soon as circumstances permit. The fracture is reduced by Leadbetter's method. The knee and hip are flexed and moderately powerful manual traction maintained. Then the thigh is internally rotated and extended. The heel is allowed to rest on the palm of the hand and if the fracture has been reduced, the foot will remain vertical. If not reduced it will roll out into the position of *external* rotation. The reduction is best carried out on some type of extension table such as a Hawley table. The position is then

fixed and a Smith Petersen nail, or bone graft, or a combined nail and graft inserted

Intertrochanteric Fractures.—These are caused by a fall on the greater trochanter. The lower fragment is displaced upwards and externally rotated.

The history, tenderness in the region of the greater trochanter and shortening of the limb, all indicate the diagnosis, which must be confirmed by an X ray.

The patient is treated on a Braun's splint, in wide abduction with "twelve pounds for twelve weeks." In old people a much longer period, even up to five months, of immobilisation may be necessary. Otherwise when weight bearing is begun a coxa vara develops.

Supracondylar Fractures and Fractures of the Shaft.—These fractures are treated on a Braun's splint,



FIG. 169.—The anterior curve of the femur is maintained by fitting bows to the oblique bars of Braun's splint. The splint is padded in the usual way.

with skeletal traction through the crest of the tibia. To prevent backward bowing and preserve the natural bend of the femur a modified Braun's splint is used (Fig. 169). A heavy weight may be used for a short time, but should never be allowed to cause separation of the bone ends. Russell traction may

be helpful (Fig 170). The lower fragment is flexed by the pull of the gastrocnemius. If the angulation is not reduced, the fragments are manipulated while traction is maintained. Care is taken not to injure the popliteal vessels which are stretched over the upper edge of the lower fragment. In

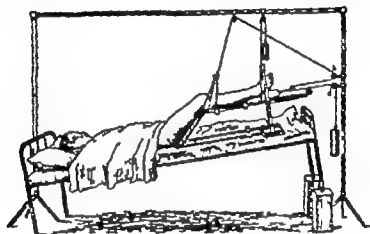

FIG 170

fractures of the shaft with overlap the hinge method of reduction (Fig 144) may be used. When angulation and shortening have been reduced exact anatomical apposition is not necessary in fractures of the femur. Supracondylar fractures are immobilised for eight weeks. Fractures of the shaft require twelve weeks' fixation.

Vertical or oblique fractures into the knee joint require special treatment. If one condyle is displaced upwards, an attempt is made to reduce it by forcible angulation with the knee in full extension. If the collateral ligament is intact, the fragment is pulled downwards. The limb is then plastered in the corrected position. Where the vertical limb of the fracture is a wide gap the condyles are compressed with a Thomas's wrench or a Böhler's redresseur. Fixation is maintained for eight to twelve weeks.

Separation of the Lower Femoral Epiphysis.—If manipulation fails, the separation is treated on the lines laid down for supra condylar fractures

Fractures of the Femur in Children

1 Up to the age of four these are treated by means of a gallows splint (Fig 171)

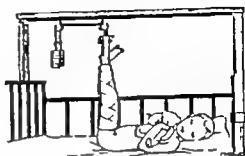

FIG 171.—Gallows splint.

Strapping extension is applied to the lower limbs from groin to ankle. A wooden spreader separates the strapping below and to it is attached a cord which passes over a pulley on the gallows. Sufficient weight is attached to the cords to lift the child's buttocks just off the bed. It is important to have an X ray of this fracture after ten days as the clinical appearance is most deceptive. If the position is not satisfactory the limb is manipulated under an anæsthetic, and a plaster applied over the strapping extension to maintain the correction.

2 Children *over four* are best treated on small Braun's or bent Thomas splints with strapping extension.

The strapping is applied in two parts: the first to the thigh as far as the knee; the second to the leg from knee to ankle. The strapping is fixed by one layer of gauze bandage over which mastisol is painted. This prevents the strapping from slipping. A wooden spreader is applied to the strapping so as to separate the two strips. To these spreaders cords are attached and brought over pulleys on the Morrison's frame care being taken to have the traction in the line of the femur and tibia respectively. Weights of 4 lb are attached to the ends of the cords. The end of the bed is elevated on 10 inch blocks.

PATELLA

With direct violence the typical stellate fracture occurs without separation of the fragments. Indirect

violence causes separation of the fragments as the lateral expansions of the quadriceps at the sides of the patella are torn. Separation is palpable, and the patient is unable to extend the knee. In other cases the history, the tenderness over the patella and the effusion into the knee joint point to the diagnosis. An X ray is confirmatory. A separate centre of ossification in the upper outer quadrant must not be mistaken for a fracture.

Treatment

1 Where there is no separation, but a large effusion the blood is aspirated from the joint under rigidly aseptic conditions. A thick layer of wool is then wrapped round the knee, and over this a domette bandage is applied firmly. The patient is encouraged to move the knee gently and is allowed up at the end of a week. At the end of three weeks an X ray is taken as in a small percentage of these cases where the expansions are partially torn in the first instance, separation of the fragments may occur. If this happens, the case must then be treated as one of separation.

2 Two methods of treatment are employed when the fragments are widely separated.

(a) The lateral expansions are accurately repaired with catgut. Frayed periosteum is excised from the edges of the broken bone. The two fragments are approximated by stout catgut sutures passing through the quadriceps expansion on the anterior surface of the patella and through the bone fragments. Passive exercises are begun after three weeks. Weight bearing is allowed when the patient can raise the limb voluntarily from the bed.

(b) The patella is excised, the fragments being removed completely. The edges of the quadriceps expansion are approximated over the front of the joint with catgut. The skin is sewn with silkworm

gut sutures. This method should only be employed when the patella has been extensively damaged (Fig 172). When small pieces have been torn off above or below, these may be removed to facilitate suture.

Those patients whose injury is due to direct violence can return to heavy work at the end of two



FIG 172.—Damage to the patella sufficient to warrant excision.

months. In other cases when a satisfactory range of movement and power have returned i.e. when the patient can lift twenty pounds with the knee extended

TIBIA

1 Upper End.—A fracture of one tuberosity is due to forced abduction or adduction of the knee joint. The lateral tuberosity is more commonly involved, due to the prevalence of the so-called 'bumper' fracture. When the outer side of the knee is struck violently

as with the bumper of a car the lateral femoral condyle is driven downwards on to the outer tuberosity of the tibia

The tuberosity is displaced downwards, and rotated so that its upper surface slopes downwards and outwards

Occasionally the upper articular plate of the tuberosity is impacted into the cancellous bone of the tibia (Fig 173)

Anatomical reposition of these fractures is extremely difficult.

Treatment

1 In the old patient or in minor degrees of displacement, treatment consists of early active exercises in bed. Weight bearing is not allowed for two months

2 In the young, with marked displacement, open reduction and wiring the fragments are necessary. A curved incision is made on both sides of the joint. Under direct vision the fragments are elevated



FIG 173 — "Bumper fracture"

Two holes are drilled through the head of the tibia a wire is passed through them, and tightened with a wire tightener on the inner side of joint (Capehery) Exercises are carried out while 7 lb traction is maintained for two months

If both tuberosities are broken, strong skeletal traction through the os calcis or tibia is usually successful in reducing the levels of the tuberosities. The fracture is then wired as described

- 1 *Joint Stiffness*—This usually disappears after a short time if exercises are performed regularly
- 2 *Deformity*—If severe genu valgum or varum results arthrodesis of the knee may be necessary

TIBIA AND FIBULA

Shafts.—When the violence is direct, the fracture is usually transverse, when indirect, oblique. The history, unnatural mobility, deformity and tenderness make the diagnosis obvious. In all cases with displacement a Steinmann's nail is inserted through the os calcis. Böhler's

shaped stirrup is fixed to the nail. The limb is placed in Böhler's screw traction apparatus (Fig 174). By means of the screw the traction is increased until the bone ends are felt in accurate apposition. The bone ends must *never* be overpulled or gangrene may result. This is verified by X rays. The leg and foot are then incorporated in a skin tight plaster

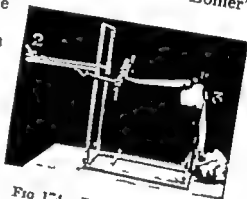

FIG 174—Böhler screw traction apparatus. 1 Nail through os calcis, attached by stirrup to hook. 2, Screw and wing nut. It is advisable to insert a spring balance to control traction. 3 Knee flexed to right angle over counter traction stop with a sorbo and large wool pad.

Method—A slab is made from a 8 inch bandage. It extends from one tuberosity of the tibia round the heel, to the other tuberosity. It is folded on itself to form a 8 inch slab and applied in the form of a U (Fig 180) and is incised to fit round the Steinmann's nail. The slab is maintained in position by a 6-inch gauze bandage 8 yards long. A second anterior plaster slab 8 inches wide, is made so as

to extend from the web of the toes, in front of the ankle to the knee. The edges of the plaster in front of the ankle are incised. Two 6-inch plaster bandages are then applied circularly. When the plaster has set, the limb is removed from the screw traction apparatus and laid on a properly padded Brauns splint (Fig. 100). A weight of 7 lb. is attached by a cord to the U shaped stirrup. The foot of the bed is elevated on 12 inch blocks. The limb is placed in the screw traction apparatus again at the end of three weeks. The plaster is removed and a new one applied. The os calcis nail is removed and the plaster elongated to the upper third of the thigh before weight bearing is allowed. In oblique fractures, nails are inserted through the crest and the lower third of the tibia. A new plaster is applied incorporating the nails. A rubber heel is made from two $\frac{1}{2}$ -inch pieces of sorbo rubber cut to the shape of the heel and held with an elastoplast or a plaster bandage.

In a transverse fracture through the middle third, union may be delayed. The other fractures of the tibial shaft have joined usually at the end of two or three months.

Fractures of the Leg Bones in Children.—No dis traction is needed in these cases. Adequate reposition can be obtained by manipulation, and the position may be maintained by a skin tight plaster as above. Children are not allowed to walk for three weeks. These cases have united as a rule at the end of two months.

While these patients are ambulatory they should be encouraged to do light work and exercises.

Non union occasionally occurs in transverse fractures through the middle of the tibial shaft. It may occur in any compound fracture of the tibia where much bone has been removed at operation, or where sepsis has intervened. Non union is treated by either onlay ' or chip ' grafts.

FIBULA

1 Shaft, and Upper End.—The history, site of the tenderness, and pain on "springing" the fibula make the diagnosis simple. To "spring" the fibula, it is compressed towards the tibia at some distance from the suspected site of the fracture. An X ray is confirmatory.

No reduction is necessary. If pain is slight, an elastoplast bandage is sufficient. If pain is severe, a walking plaster is indicated or the site of the fracture may be injected with 5 to 10 c.c. of 2 per cent. novocaine.

Patients are encouraged to use the limb from the beginning. Heavy work may be resumed after a month to six weeks.

A fracture of the neck of the fibula may involve the common peroneal nerve, with resulting foot drop.

2 Lower Third without Displacement.—Tenderness and swelling are present over the site, and after a few days the discoloration of a hæmatoma on the dorso-lateral aspect of the foot will be noticed. An X ray is taken in every case.

Treatment

Below the Ankle-joint Level—An elastoplast bandage to include the ankle joint is sufficient, and the patient is incapacitated for only a few days. The injection of 5 c.c. of 2 per cent. novocaine into the fracture hæmatoma relieves the pain. Rarely pain is severe and a walking plaster necessary.

Above or at the Ankle Joint.—If the internal lateral ligament is torn a skin tight walking plaster is always indicated. Occasionally even in plaster displacement may occur. If the internal lateral ligament is intact, 5 c.c. of 2 per cent. novocaine are injected into the fracture hæmatoma, and the patient encouraged to walk without any immobilisation.

Test for Torn Internal Lateral Ligament.—The ligament is palpated for deep tenderness. The heel is then grasped and forced laterally in eversion. If no pain or lateral mobility is noticed, the ligament is intact.

■ **Lower Third with Displacement**—These fractures must be reduced accurately even if the deformity is slight (see Pott's Fracture)

FRACTURES INVOLVING THE ANKLE JOINT WITH MARKED DISPLACEMENT

1 **Abduction External Rotation Fracture**—The patient slips, everts and externally rotates the foot forcibly. The foot is displaced laterally and backwards. The fibula is broken obliquely above the lateral malleolus. The internal lateral ligament is torn and its malleolus intact or the malleolus fractured and the ligament intact (Fig 175)

2 **Adduction Fracture.**—The patient slips in such a way that the foot is inverted. The astragalus



FIG 175—Pott's fracture. The medial malleolus has broken at the joint level. The internal lateral ligament is intact.



FIG 176—After reduction the tibial joint line has been accurately reconstituted.

is forced inwards against the medial malleolus, which is broken close to the joint level. The lateral malleolus follows the astragalus and breaks where it joins the shaft of the fibula.

3 Dupuytren's Fracture—In this fracture the fibula is broken just above the lateral malleolus. The interosseous tibio-fibular ligament is ruptured, and the tibia and fibula are separated by the astragalus which is driven upwards between the two bones.

The history, the pain, swelling and tenderness in the ankle joint region, together with the deformity resulting from the displacements above described, indicate the diagnosis. An X-ray photograph is essential.

Treatment.—The patient is anaesthetised on a firm table. The knee is flexed to a right angle over the end of the table so that the foot hangs downwards. The surgeon sits on a stool so that the affected foot can rest comfortably on his knee.

One hand grasps the lower third of the leg. The heel is gripped firmly with the other hand. The operator's forearm lies along the sole of the foot (Fig 177). Pressure is exerted *medially* to reduce the lateral displacement. If the medial malleolus is broken off flush with the lower articular surface of the tibia, too strong pressure may over-correct the deformity. The foot is forcibly pulled forwards to correct the backward displacement. If the pos-



FIG 177—The left hand steadies the leg. The right hand grasps and pulls the heel forward. The forearm lies under the sole and dorsiflexes the foot.

terior edge of the tibia has been broken and displaced upwards, this correction is maintained, and the foot is strongly dorsi flexed by forcing the forearm upwards against the sole. During these manœuvres the



FIG 178 —Anterior marginal fracture with forward and upward displacement



FIG 179 —Same case as Fig 178 reduced by pin traction.

passive or 'leg' hand maintains counter pressure to the active or 'foot' hand.

In adduction fractures *lateral* pressure is necessary to reduce the medial displacement.

Screw traction may be necessary for Dupuytren's fracture or for fractures of the anterior or posterior margins of the tibia (Figs 178 and 179). When the

astragalus has been replaced, strong manual compression of the lower ends of the tibia and fibula is necessary.

Fixation—A plaster slab long enough to reach from the lateral tuberosity of the tibia, round the heel, to the inner tuberosity is made from a 6-inch bandage, 3 yards long. It is folded on itself so that the width is 3 inches. This is applied to the medial and lateral surfaces of the leg and under surface of the heel (Fig 180). The slab is fixed by a gauze bandage which is 3 yards by 6 inches. Another posterior plaster slab, long enough to reach from the knee along the posterior surface of the leg and the back of the ankle to the tip of the toes, is made from a 6-inch bandage 3 yards long. The edges are incised on either side at the heel. Two circular plaster bandages of similar measurement are applied. The bandaging begins above, and two fingers breadth separates the tops of the turns. The position of reduction must be carefully maintained until the cast has set.



FIG 180—The plaster loop made from a 3-inch slab is in position along the inner and outer aspects of the leg.

The patient is put to bed on a Braun's splint for twenty-four hours. The foot of the bed is elevated on 12 inch blocks to discourage swelling.

When circulatory troubles have been obviated, a walking heel is applied.

A plaster heel is simply a plaster bandage which is partially unwound and fixed beneath the heel.

A rubber heel is made from two pieces of $\frac{1}{2}$ -inch sorbo rubber as wide as the sole of the cast and one third its length. The pieces of rubber are bound together by a few turns of



FIG. 181.—The upright bar of the iron heel is in the line of the leg. It must not tilt backwards or forwards.

the plaster bandage and then fixed in position with the remainder or with elastoplast when the plaster has dried.

An iron heel is applied exactly in the line of the leg and not tilted backwards or forwards (Fig. 181). It extends $1\frac{1}{2}$ inches below the plaster. A turn of a 6-inch plaster bandage is taken round the anterior cross bar. The bandage then passes behind the calf to the anterior part of the opposite cross-bar thus forming a posterior sling. An anterior sling is formed by reversing this manoeuvre. The soft cross-bars are moulded firmly against the cast and two turns of the bandage fix them. The bandage is continued down the leg around the iron shaft to the ankle. The attenuated bandage is passed through the loop of the iron and anterior and posterior slings are again formed, care

being taken to ensure that the iron is still in the line of the leg. Preferably these heels are made from duralumin to avoid X-ray difficulties.

A control X-ray is taken before an opaque iron heel is applied and check X-rays are taken at the end of each month.

The plaster is retained for three months. During this period the patient is encouraged to carry on with his normal duties as far as possible.

OS CALCIS

There are eight types of os calcis fractures (Böhler).

The common cause of the injury is a fall from a height on to the heels, or violent impact from below as in a torpedoed ship.

Displacement.—The bone is broadened due to a longitudinal fracture and downward compression. The tuber joint angle is decreased.

The history of a typical injury, and the broadening and tenderness in the region of the os calcis are diagnostic. An X ray must be taken in two planes, lateral and axial

Treatment

1 The duck bill fracture (Fig 182) needs open operation to reduce the displaced fragment (Fig 181) Active movements are started when the stitches have been removed

2 All other types have immediate treatment This consists of heat massage and active exercises especially inversion and eversion These latter movements are helped greatly by alternating



FIG 182—"Duck bill" fracture of os calcis.



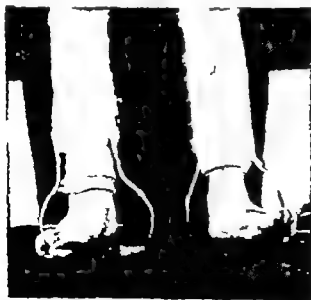

FIG 183—Girdlestone walking irons to allow subastragaloid movement.

faradism When the swelling has been massaged away the broadening of the os calcis is reduced by a redresser.



FIG 184—"Duck bill" fracture reduced.

Weight bearing is not allowed for three months. To be confined to bed for three months on account of this injury is very irksome. To overcome this a plaster and iron heel has been devised by Girdlestone (Fig 183). This allows the patient to be ambulatory and does not limit subastragaloid movement.

3 In type 6, where the subastragaloid surfaces are no longer in apposition (Fig 185) reduction is necessary as well as clamping (Fig 186). If this fails arthrodesis is indicated.

ASTRAGALUS

Fractures of the astragalus with out displacement are treated in a walking plaster for six weeks. Where displacement is present it should be reduced by manipulation or if necessary by means of the screw traction apparatus. If the fracture is at the



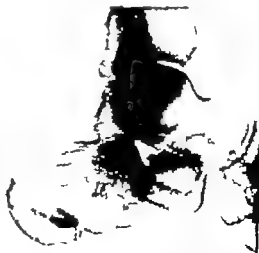

FIG 185—Type 6 os calcis fracture. The upper surface articulates with astragalus only at its extreme upper tip.



FIG. 180—Same case as Fig. 183. Reduced by a back pin.



FIG. 187—Tarsometatarsal dislocations. All the metatarsals are displaced laterally.



FIG. 188—Same case as Fig. 187. The bases of the metatarsals have been reduced. The wire is too low in the fourth metatarsal.

junction of the head and neck, the foot is maintained in plantar flexion in plaster for three weeks, and then in a walking plaster with the foot at a right angle for six weeks.

Other Tarsal Bones.—These are treated in a walking plaster for six weeks followed by a course of radiant heat and massage.

METATARSALS

The violence is direct, with the exception of the base of the 5th metatarsal, and occasionally the necks of the 2nd and 3rd metatarsals where the violence is due to a twist of the foot.



FIG. 189.—March fracture at neck of the second metatarsal. No history of injury.



FIG. 190.—Fracture of the distal phalanx of the great toe. Hallux rigidus at metatarsophalangeal joint.

The history, and the tender spot which is present on palpation over the fracture site are indicative of the diagnosis. An X ray photograph is always taken, even when there is no history of injury as there may be a march fracture present (Fig 180)



FIG 101.—The upper edge of the plaster shoe follows the lines of a walking shoe. Ankle movements are free.

When the arch of the metatarsals is grossly displaced or in tarso metatarsal dislocation (Fig 187) reduction is necessary. This is accomplished by means of distraction, using a nail through the os calcis and a fine wire through the necks of the metatarsals (Fig 188) with Böhler's upper limb traction apparatus. Where the deformity is slight, but pain severe, a plaster shoe (Fig 101) is applied and retained for two weeks then an elastoplast bandage is applied for three weeks.

When the plaster has been removed these patients are put on a vigorous course of exercises such as sculling cycling and skipping. If necessary, physiotherapy is prescribed. If swelling is severe, exercises on an inverted friction bicycle or Mennell's treatment (faradic stimulation of the calf muscles under a firm Esmarch bandage) are helpful. These patients should be able to return to heavy work in three months.

PHALANXES

The swelling tenderness and hematoma at the site of the injury are usually diagnostic. An X ray is confirmatory (Fig 100). Where no displacement is present, the toe is

strapped (Fig 192) Where gross displacement is present, it is reduced by manipulation and immobilisation in plaster Where pain is very severe, and the toe very swollen, this is usually due to a hæmatoma under the nail It is treated by boring a small hole through the nail This is best done by a rotatory



FIG 192—Narrow pieces of strapping, which interlock along the dorsal aspect of the toe are used for phalanges of feet and hands.

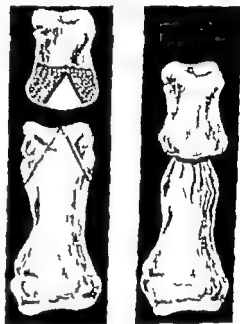

FIG 193—Hing spike arthrodesis. An awl is used to bore a hole in the base of the phalanx. The spike is fashioned with small bone forceps.

movement with a straight-cutting needle held between finger and thumb (Griffiths) a plaster shoe (Fig 191) is then applied for ten days

These patients are able to return to heavy work in two months

Complications

1. Limitation of movement is treated by a course of massage and toe stretching If this fails manipulation is performed

2. Persistent pain often follows fractures involving the

FRACTURES

Interphalangeal joints. It is treated by arthrodesis. Higgs
spike operation is the best procedure (Fig 193)

317

Ribs

These fractures are caused by direct, indirect, or muscular violence. In some nervous diseases, e.g. tabes, very slight trauma may cause a fracture of the rib. One fragment may be driven inwards and injure the underlying structures.



FIG 194.—Six-inch wide strapping being applied over lower ribs. Both sides of the chest are strapped.

The history, signs of local trauma, and pain referred to the fractured site when the chest is gently compressed antero-posteriorly indicate the diagnosis. Deep breathing or coughing causes pain at the site of the injury.

Treatment—The patient sits on a stool with his back to the surgeon, who passes a piece of 6-inch wide strapping around the front of the patient's chest at the level of the lower ribs (Fig 194). The patient takes a deep breath, exhales fully and holds his

strapped (Fig 102) Where gross displacement is present, it is reduced by manipulation and immobilisation in plaster. Where pain is very severe, and the toe very swollen, this is usually due to a hematoma under the nail. It is treated by boring a small hole through the nail. This is best done by a rotatory



FIG 102.—Narrow pieces of strapping, which interlock along the dorsal aspect of the toe, are used for phalanges of feet and hands.

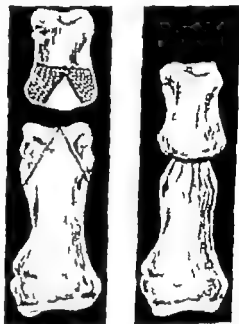

FIG 103.—Higgs spike arthrodesis. An awl is used to bore a hole in the base of the phalanx. The spike is fashioned with small bone forceps.

movement with a straight cutting needle held between finger and thumb (Griffiths) a plaster shoe (Fig 191) is then applied for ten days.

These patients are able to return to heavy work in two months.

Complications

1 Limitation of movement is treated by a course of massage and toe stretching. If this fails manipulation is performed.

2 Persistent pain often follows fractures involving the

into the tissues. If a general anaesthetic is given, nitrous oxide and oxygen are used.

A strip of skin $\frac{1}{2}$ inch wide, is excised from the wound edge. The wound is then carefully examined, and any damaged tissues which may die if left, are removed. Dirty bone chips are removed. Any large clean pieces of bone, however, must be retained or non union may result. When it is certain that all dead or dying tissues have been removed, a fine catheter or piece of rubber tubing for penicillin is placed in the wound and fixed to the skin by a suture and the skin is sutured with loosely placed interrupted silkworm-gut stitches. Severe wounds are left open and packed lightly with glycerine and sulphathiazole.

The fracture is now treated as a closed one, and the technique described for the various bones is carried out. Penicillin is introduced through the fine rubber tube during the early stages. Full doses of penicillin are continued until approximately a million units have been given. The plaster if possible, is not changed for at least one month.

After treatment.—If a lower limb is involved it is placed on a Braun's splint, and the procedure for simple fractures followed.

Complications.—If gas gangrene develops, energetic treatment by sulphonamides and penicillin must be employed. Incisions into the infected part may be required, and occasionally amputation. Anti gas gangrene serum may also be employed.

DISLOCATIONS

Inspection

Deformity is usually obvious.

Signs of local trauma bruising and swelling may be present.

Alteration in length of the limb is common. In dorsal dislocation of the hip joint there is shortening

breath While the chest is thus in a position of expiration, the ends of the strapping are fixed along the back of the chest so as to overlap and the patient allowed to breathe again To strap one side, or the upper part of the chest, is ineffective If the upper ribs are involved, a second piece of strapping is applied as an oblique shoulder strap on the affected side.

If the fragments are depressed, strapping is not applied, but the patient propped up in bed and operative treatment undertaken if necessary

COMPOUND FRACTURES

The severity of the fracture depends on the injury When the violence is direct, such as a wheel going over a leg and crushing the skin and soft tissues as well as the bone, the injury is obviously more severe than in the case of indirect violence In the latter the bone end merely pierces the skin from within and may not come in contact with any external object.

Emergency operation is indicated and the choice of anæsthetic depends on the general condition of the patient.

General Treatment.—Every compound fracture must be given adequate doses of penicillin with A.T.S. and anti gas gangrene serum and chemotherapy if necessary If the patient is very shocked operative procedures are delayed for a short time while the usual resuscitative measures are employed

Local Treatment.—If shock is prolonged, a local anæsthetic, freshly sterilised 2 per cent. novocaine, is used The skin edges are carefully cleansed with ether soap, and painted with Dettol A 10-c.c. syringe and long fine needles are used The subcutaneous tissue is injected by a series of punctures round the wound The fracture is anæsthetised by injecting 10 to 15 c.c. of 2 per cent. novocaine between the bone ends This injection is not given through the wound but through intact skin, this avoids spreading infection

into the tissues. If a general anæsthetic is given, nitrous oxide and oxygen are used.

A strip of skin, $\frac{1}{2}$ inch wide, is excised from the wound edge. The wound is then carefully examined, and any damaged tissues, which may die if left, are removed. Dirty bone chips are removed. Any large clean pieces of bone, however, must be retained or non union may result. When it is certain that all dead or dying tissues have been removed, a fine catheter or piece of rubber tubing for penicillin is placed in the wound and fixed to the skin by a suture, and the skin is sutured with loosely placed interrupted silkworm-gut stitches. Severe wounds are left open and packed lightly with glycerine and sulphathiazole.

The fracture is now treated as a closed one, and the technique described for the various bones is carried out. Penicillin is introduced through the fine rubber tube during the early stages. Full doses of penicillin are continued until approximately a million units have been given. The plaster, if possible is not changed for at least one month.

After treatment.—If a lower limb is involved, it is placed on a Braun's splint, and the procedure for simple fractures followed.

Complications.—If gas gangrene develops energetic treatment by sulphonamides and penicillin must be employed. Incisions into the infected part may be required, and occasionally amputation. Anti gas gangrene serum may also be employed.

DISLOCATIONS

Inspection

Deformity is usually obvious.

Signs of local trauma, bruising and swelling may be present.

Alteration in length of the limb is common. In dorsal dislocation of the hip joint there is shortening

whilst in obturator dislocation of the hip there is lengthening of the limb

Palpation

The end of the bone is felt in an abnormal position

Movement is limited in characteristic directions

Crepitus may be elicited, and suggests fracture.

Pain is severe from damage to capsule and ligaments. Additional pain, numbness, and tingling are caused by involvement of neighbouring nerves.

A dislocation is best recognised by comparing the two sides and by careful palpation of bony landmarks.

Complications

- 1 Fracture
- 2 Injury to vessels.
- 3 Injury to nerves
- 4 Compound dislocations

1 It is often difficult to diagnose a fracture without the help of radiography. If the dislocation readily recurs after reduction this complication should always be suspected (see Fracture Section)

2 The remarks concerning injury to vessels complicating a fracture apply here

3 Injuries to nerves may occur and are complete or incomplete. They differ from the complication in relation to fractures in that the symptoms are seldom delayed

4 The treatment of a compound dislocation is similar to that of a compound fracture once the dislocation has been reduced, except that active movements are instituted as soon as the wound has healed.

If possible drainage is avoided. When it is necessary the drain is inserted down to, but not into the joint, except in very severe cases

Prognosis

Generally there is restoration of function if reduction is performed early. Stiffness of surrounding

muscles, or late arthritic changes, however, must be remembered. Fracture may prevent reduction or cause recurrent dislocation. Callus formation may limit movement and even produce ankylosis. Injury to nerves may cause paralysis of muscles, which delays the restoration of function. Injury to vessels naturally affects the prognosis.

In compound dislocations, if severe infection occurs, septicæmia, disorganisation of the joint, or ankylosis may follow.

Treatment

The dislocation should be reduced as soon as possible.

(a) *Manipulation*—The object is to make the head of the bone retrace its course. Reduction may be accomplished sometimes without the use of an anæsthetic. An injection of $\frac{1}{4}$ gr of morphia half an hour before manipulation is useful.

(b) *Traction*—This consists of tiring out the muscles by prolonged pulling so that replacement of the bone becomes possible.

(c) *Operation*—This is indicated when the above measures have failed or if the dislocation is complicated by ruptured vessels or nerves, or by certain types of fracture.

As a rule, reduction should not be attempted after eight weeks on account of the danger of tearing vessels and nerves or of fracture.

Treatment of Unreduced Dislocations

This depends upon the age of the patient, his occupation, the amount of movement present, and whether it causes pain. If the patient is elderly, or if there is sufficient painless mobility to allow him to follow his occupation, massage and movements are advised.

whilst in obturator dislocation of the hip there is lengthening of the limb

Palpation

The end of the bone is felt in an abnormal position.

Movement is limited in characteristic directions

Crepitus may be elicited and suggests fracture.

Pain is severe from damage to capsule and ligaments. Additional pain, numbness and tingling are caused by involvement of neighbouring nerves.

A dislocation is best recognised by comparing the two sides and by careful palpation of bony landmarks.

Complications

- 1 Fracture
- 2 Injury to vessels
- 3 Injury to nerves
- 4 Compound dislocations

1 It is often difficult to diagnose a fracture without the help of radiography. If the dislocation readily recurs after reduction this complication should always be suspected (see Fracture Section)

2 The remarks concerning injury to vessels complicating a fracture apply here.

3 Injuries to nerves may occur and are complete or incomplete. They differ from the complication in relation to fractures in that the symptoms are seldom delayed.

4 The treatment of a compound dislocation is similar to that of a compound fracture once the dislocation has been reduced, except that active movements are instituted as soon as the wound has healed.

If possible drainage is avoided. When it is necessary the drain is inserted down to, but not into the joint, except in very severe cases.

Prognosis

Generally there is restoration of function if reduction is performed early. Stiffness of surrounding

muscles, or late arthritic changes, however, must be remembered. Fracture may prevent reduction or cause recurrent dislocation. Callus formation may limit movement, and even produce ankylosis. Injury to nerves may cause paralysis of muscles, which delays the restoration of function. Injury to vessels naturally affects the prognosis.

In compound dislocations, if severe infection occurs, septicæmia, disorganisation of the joint, or ankylosis may follow.

Treatment

The dislocation should be reduced as soon as possible.

(a) *Manipulation*—The object is to make the head of the bone retrace its course. Reduction may be accomplished sometimes without the use of an anæsthetic. An injection of $\frac{1}{4}$ gr of morphia half an hour before manipulation is useful.

(b) *Traction*—This consists of tiring out the muscles by prolonged pulling so that replacement of the bone becomes possible.

(c) *Operation*—This is indicated when the above measures have failed or if the dislocation is complicated by ruptured vessels or nerves or by certain types of fracture.

As a rule, reduction should not be attempted after eight weeks on account of the danger of tearing vessels and nerves, or of fracture.

Treatment of Unreduced Dislocations

This depends upon the age of the patient, his occupation, the amount of movement present, and whether it causes pain. If the patient is elderly or if there is sufficient painless mobility to allow him to follow his occupation, massage and movements are advised.

Open operation is indicated in the young where a freely mobile joint is necessary or when pain is severe. The most useful operation is partial excision. After reduction the bone ends are maintained in the corrected position. Recurrence of the dislocation is unlikely. Exercises are commenced as early as possible.

LOWER JAW

Any act which causes the mouth to be opened too widely, such as excessive yawning, a blow, or dental extraction are the usual causes of mandibular dislocation.

The condyle of the mandible slips forwards under the articular eminence and becomes fixed in this position. It is impossible to close the mouth fully. The normal bite is altered. There is pain in the region of the temporo-mandibular joint. The condyle of the mandible is palpable in the displaced position and a depression is felt behind it. The dislocation may be bilateral. An X ray photograph is confirmatory.

Treatment—The surgeon's thumbs are carefully bandaged. They are introduced into the patient's mouth, and pressure is exerted downwards and backwards on the lower molar teeth.

After reduction care is taken not to open the mouth widely for a month.

CLAVICLE

1 *Acromial End.*—The clavicle is displaced upwards from the acromion. Both shoulders are examined together from the front. The displacement is obvious. The fact that it can be reduced by lifting up the shoulder girdle and depressing the clavicle, clinches the diagnosis.

Reduction is simple. Maintenance of reduction without recourse to operation is very difficult.

Method—Pieces of adhesive felt are placed on the outer end of the clavicle and the under surface of the olecranon. The clavicle is pressed down firmly and a piece of strapping fixed over it and around the elbow as a circular sling.

As the disability which follows this injury is not severe, and as the scar is unsightly, operation is seldom indicated.

2 Sternal End.—The common displacement is forwards. The rounded inner end of the clavicle is seen and felt in front of its usual position.

Reduction is effected by pulling the shoulders backwards, and pressing dorsally over the displaced bone. Three slings are then applied as in fractures of the clavicle. A thick pad of adhesive felt is placed over the end of the clavicle, and pressure applied on it by strips of elastoplast which pass obliquely across the root of the neck and opposite side of the chest. Fixation is maintained for a month. Plaster of Paris may be necessary to maintain the position.

Sometimes the bone must be anchored in place by operation, using a fascial sling (Bankart).

After a month the upper limb is exercised on overhead pulleys (Fig 128). The patient should be able to resume heavy work at the end of ten weeks.

SHOULDER JOINT

1 Simple Dislocation is due to forcible abduction of the arm, levering the head downwards out of the glenoid cavity.

2 Recurrent Dislocation.—Fairbank and Bankart have shown that this type is caused when the head of the humerus is forced forwards, as by a direct blow on the back of the shoulder. The glenoid labrum is torn off anteriorly.

In the simple type the head of the bone is first displaced downwards into the subglenoid position.

It seldom stays here, but takes up the *subcoracoid*, or rarely the *subspinous* or *subclavicular* positions. Very exceptionally it is displaced posteriorly.

Diagnosis

Inspection—When both shoulders are looked at from the front, the normal rounded contour is absent (Fig 195)

Palpation—Pressure is exerted with the fingers below the acromion process on either side. On the



FIG 195—Note the flattened outline on the right side due to an unreduced dislocation of the shoulder

affected side the resistance due to the head of the humerus is not felt. The head of the bone is prominent in the axilla or in the *subcoracoid* region.

Mensuration—The distance from the tip of the acromion to the prominence of the lateral epicondyle differs on the two sides.

Ruler stick Method.—A ruler is placed along the lateral side of the arm. On the affected side it will touch the tip of the acromion and the prominence of the lateral epicondyle.

Treatment

Kocher's Method—The patient is anaesthetised. Sufficient relaxation may be obtained by $\frac{1}{4}$ gr of morphia. The surgeon stands on the affected side, grasping the flexed elbow with one hand, and the wrist with the other. Gradually, using the forearm as a lever, the limb is externally rotated. This position is maintained while the elbow is steadily brought across the chest towards the mid line (Fig 196). When the limit to this movement has been



FIG. 196.—Kocher's method for reduction of a dislocated shoulder

reached the arm is gently rotated inwards, until the wrist comes in contact with the opposite clavicle. A reversed dislocation may be reduced by a reversed Kocher's manoeuvre, i.e. an internal rotation so that the hand ends behind the back.

"Heel in Axilla"—The patient is anaesthetised as before. The surgeon grasps the wrist of the affected side in both hands and places his stockinged heel in the axilla. Traction is exerted in the semi-abducted position and gradually increased as the limb is brought down towards the affected side. The heel pushes the head of the humerus back into the glenoid fossa.

Traction on the Abducted Arm—The wrist of the anaesthetised patient is grasped as above. The surgeon places his foot against the side of the chest

and scapula, and then exerts traction on the humerus, which is abducted to 90 degrees. Steady continuous tension is maintained for upwards of ten minutes. An assistant then pushes the head of the humerus into position. The continuous traction overcomes the muscular spasm and allows the dislocation to be reduced. There is some danger of damage to the axillary structures in this and the preceding method.

After treatment

Radiant heat is prescribed for the pain in the first week. The patient exercises the limb from the beginning using especially the overhead pulleys (Fig 128). He is encouraged to place his hand behind the head and back to assist rotation.

Heavy work may be resumed at the end of six weeks.

Complications

1 *Fractured Surgical Neck*

2 *Injury to the Axillary Nerve*—This is treated by supporting the limb on an abduction splint, combined with a course of electrical treatment for the deltoid muscle.

3 *Fractured Greater Tuberosity*—This is common and no special treatment is necessary. The patient is encouraged to move the limb as in simple dislocations.

4 *Tears of the Supraspinatus Tendon*—Pain is not in the shoulder joint, but is referred to the insertion of or half way down, the deltoid. There is a tender spot over the point of the shoulder. The patient is able to abduct the arm voluntarily to about 30 degrees. Passive abduction to 90 degrees is possible but cannot be maintained actively. The tenderness is increased and the patient winces as the arm is moved from 90 degrees to 100 degrees. This condition is treated by immobilising the limb on an abduction splint until active abduction is present, but suture is occasionally necessary.

5 *The Dislocation may be Compound.*

THE ELBOW JOINT

Displacement is commonly backwards and laterally

The diagnosis is usually obvious, but should be confirmed by X rays, in case of medico-legal complications

Treatment

(a) The patient is anaesthetised on a low table. The affected arm is abducted to a right angle. The surgeon places his foot on a chair grasps the wrist with one hand, and the arm with the other and flexes the elbow round his knee. Lateral displacement is usually corrected at the same time by pressure on the head of the radius.

(b) The elbow is hyperextended and then flexed. Both methods are effective. By hyperextension however, the damaged structures on the front of the elbow joint are further traumatised.

The elbow is immobilised in plaster for a fortnight. When the plaster has been removed the patient is encouraged to move the joint actively. Massage and passive movements are forbidden. Quiet pastimes such as playing darts or bowls, are encouraged.

Patients are able to return to heavy work at the end of two months.

Complications

1 *Myositis ossificans traumatica*, or new bone formation in the brachialis close to its insertion. This is best treated by immobilisation in plaster. Passive movements and massage are contraindicated as is early operative interference.

2 *Ossification in the ligaments* and stiffness are treated as above. Manipulation should not be attempted for six months.

3 *Displacement of the medial epicondyle and ulnar nerve into the joint.* This is a fairly common occurrence. The medial epicondyle can be replaced by manipulation. Operative interference may be necessary to reduce the nerve.

4 *Fracture of the coronoid process.* The elbow is immobilised in plaster for three weeks.

5 *Fracture of the olecranon* This occurs with forward dislocations

6 *Fracture of the head of the radius*

HEAD OF RADIUS

This is commonly displaced forwards when the upper third of the ulnar shaft is broken. A hollow is palpable at the normal site of the radial head, and the dislocation is obvious in an X ray.

Reduction—The counter traction band is placed over the upper arm, and strong longitudinal traction exerted on the fingers by an assistant. The head of the radius is pushed back into place and maintained by plaster. Full flexion at the elbow joint, once the bone has been replaced will prevent recurrence, but must not interfere with the circulation. Fixation is retained for a month.

"Pulled arm" is a subluxation of the head of the radius, produced by pulling roughly a child's hand. The child holds the forearm in the semi flexed and



FIG. 197.—Note the gap in the antero posterior view and the backward displacement in the lateral position.

semi prone position. Reduction is accomplished by full supination and flexion. No after treatment is necessary.

Dislocation of the Wrist—This is very rare. It is reduced by traction. Exercises are begun at the end of a week.

Dislocation of the Distal Radio-ulnar Joint (Fig 197)—This is reduced simply by supinating fully the

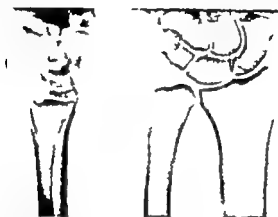

FIG 198.—Dislocation reduced by author's method of full supination.

forearm (Fig 198). Reduction is maintained in this position, with the elbow at a right angle for two months. Even old-standing cases can be cured by this method.



FIG 199.—Plaster applied holding wrist in full supination.

THE SEMILUNAR

The bone is rotated on a transverse axis so that the distal articular surface faces forwards or even upwards.



FIG 200—Anterior dislocation of the semilunar. Note the position of the os magnum behind the semilunar

The patient may complain of tingling along the distribution of the median nerve. Movements are painful. Pressure over the median nerve on the front of the wrist is uncomfortable. An X ray is essential (Fig 200).

Preliminary manual traction for ten minutes is always attempted. This is difficult to maintain. The following manoeuvre is helpful. Elastoplast is wrapped round the thumb and the fingers to prevent slipping. A counter traction band is placed round the arm above the elbow.

A pad of wool is fixed round the wrist. The operator grasps the fingers and thumb and pulls steadily in the supinated position. While this is maintained an assistant ties a loose knot with a domette bandage over the wool pad. The long ends of this bandage are tied round the operator's buttocks as a sling (Fig 201). By this means tension can be alternated with manual traction. The pronated position is desirable and the manoeuvre is best carried out under X ray control. When the shortening is seen to be overcome, gentle backward pressure on the semilunar may reduce the dislocation. If this fails the wrist

In a certain number of cases all attempts fail, and subcutaneous division of the glenoid ligament or open operation is indicated.

Other metacarpo-phalangeal dislocations require treatment along the same lines.

PHALANGES

Reduction of these dislocations is usually readily performed by traction in the hyperextended position, followed by flexion. The finger is fixed in semi flexion by narrow strips of strapping for a week.

HIP JOINT

Dislocation is rare. The head of the bone may pass posteriorly or anteriorly. In posterior displacement, when the obturator internus tendon remains intact, the head is prevented from travelling upwards. If the tendon ruptures the head lies on the dorsum ili. In anterior displacement the head of the femur comes to lie on the horizontal ramus of the pubis or on the obturator externus muscle. These four positions are classified as sciatic, dorsal, pubic, and obturator.

In posterior dislocations the limb assumes a position of flexion, adduction and internal rotation. The injured limb lies partly across the opposite thigh.

The position of the limb in anterior dislocations is one of abduction and external rotation. Shortening is most marked in the pubic and dorsal varieties. It is replaced by lengthening in the obturator type.

Treatment

The patient is anaesthetised lying on a mattress on the floor. The knee and hip are flexed to a right angle. The elbow is hooked under the knee and an attempt made to lift the patient off the floor while an assistant steadies the pelvis. Traction is maintained and the thigh fully flexed. In posterior dislocations

the thigh is then externally circumducted and straightened. In anterior dislocations a similar manoeuvre is performed, but the thigh is internally circumducted.

The patient is advised to rest in bed for three weeks, or if danger of myositis is feared, a plaster spine is applied for two months. Active exercises are encouraged.

Complications

(a) Fracture of the rim of the acetabulum may require further immobilisation.

(b) Arthritic changes may develop.

KNEE JOINT

Traumatic dislocation is rare, the diagnosis obvious, and reduction easily effected by traction and manipulation in flexion. The main importance of the condition is the liability to injury of the vessels and nerves in the popliteal space. One or both crucial ligaments are usually torn. A walking plaster is applied for two months. Pathological dislocation can be reduced even when of long standing, by Russell traction.

DERANGEMENTS OF THE KNEE JOINT

Tears of the Internal Lateral Ligament

Diagnosis

There is a history of violent abduction followed by sudden pain on the inner side of the knee. A tender spot is found on pressure over the attachments of the ligament to the femur or tibia. Pain is increased by abducting the joint.

The X ray is usually negative, but may show a detached flake of bone at either attachment of the ligament, and a widened joint space in complete tears.

Treatment

1 *Partial Tears* —A pad of adhesive felt is placed along the ligament, and is bandaged firmly with elastoplast, the knee being straight. Walking is allowed, and the bandage is removed at the end of a month. Full movements are then encouraged. If the case is not seen for several weeks after the injury and a tender spot is located along the ligament a few cubic centimetres of 2 per cent. novocaine are injected into the painful area and the patient encouraged to move the joint. A course of diathermy is helpful. If pain still persists, the knee is manipulated.

2 *Complete Tears* —The joint is immobilised in *semi flexion* by plaster of Paris for two months. Weight bearing is allowed.

Displaced Internal Semilunar Cartilage

Diagnosis

There is a history of external rotation of the leg and abduction with sudden sickening pain on the inner side of the joint. The knee cannot be extended fully immediately after the accident, and an effusion into the joint develops. Tenderness over the anterior horn of the cartilage can be elicited.

Inability to obtain the last few degrees of extension with a springy resistance to full movement suggests a bucket handle tear. In lesions of the posterior horn the clinical picture is not so clear.

Treatment

1 If locking is present the patient should be anaesthetised and the knee fully flexed. One hand grasps the ankle and holds the leg in full external rotation, the other is placed on the outer side of the knee, and the joint is forced into the position of abduction. It is then extended fully while the

abduction and internal rotation are maintained. This is the recognised method of reducing such displacement. But, the manœuvre actually consists of putting the joint through all its movements until the knee can be extended fully. A tight figure-of-eight bandage is applied over wool. Movements are restricted for about a week but weight bearing is allowed. A course of radiant heat and massage to the knee, and faradism to the quadriceps, is prescribed for a fortnight. In doubtful cases an arthrogram is helpful.

2. When the cartilage has been displaced more than once, operative removal is necessary.

Cysts of the External Cartilage

There is usually a history of injury. The patient complains of a swelling over the lateral aspect of the joint. Pain is variable. There is seldom a history of locking or effusion. Both knees are bent to right angles and observed from in front. A small swelling is noticed on the lateral aspect of the joint over the upper edge of the tibial condyle. It is tender to touch, and fluctuation may be elicited.

Operative removal of the cartilage and cyst is indicated.

CHAPTER XIII

ANÆSTHETICS

BY DONALD BLATCHLEY M.B. CH.B. D.A.

Anæsthetist Royal Northern Hospital etc

BROADLY speaking anæsthesia may be either general in which case the subject is completely unconscious and insensitive to pain or local in which sensation of pain is abolished from a localised area of the body

Selection of an anæsthetic for a minor surgical operation depends upon whether (a) the patient wishes to leave immediately afterwards and to continue his normal routine, (b) he can remain in bed for a period of twenty four hours or so following the operation (c) the operator has to work single handed. Obviously in the latter case only a local anæsthetic is indicated. In ambulant cases, either a local anæsthetic or an inhalation anæsthetic of short action with quick recovery can be used. When the patient is confined to bed local spinal or inhalation anæsthesia may be employed, but basal anæsthesia, i.e. with such drugs as the barbiturates or avertin is often a preferable addition a pleasant induction and a slow and peaceful return to consciousness being obtained.

CHOICE OF ANÆSTHETIC

In addition to the above general considerations, other factors must be taken into account. These include (a) the safety and comfort of the patient, (b) the patient's age and physical condition, (c) the type and duration of the operation.

(a) *Safety and Comfort of the Patient.*—The patient's safety is the primary consideration. There is always an element of risk in rendering a person unconscious, therefore local anæsthesia is the safest method, excluding idiosyncrasy to the drug employed, which is rare and accidental intravenous injection a contingency which can be avoided with care. In skilled hands and under completely aseptic conditions, spinal

anesthesia presents few dangers. The majority of patients however prefer to be unconscious during an operation and for this purpose in suitable cases nitrous oxide suitably administered is practically devoid of risk. Ethyl chloride is safe provided its use is not unduly prolonged as also is divinyl ether. Diethyl ether which causes a general metabolic upset and acts as an irritant to the respiratory tract cannot be classed as safe but as it has been used by many anesthetists for a long time with moderate freedom from after-effect it must therefore be included as a possible choice in cases requiring prolonged muscular relaxation. Chloroform is dangerous being the cause of the majority of anæsthetic deaths and has no place in minor surgery except where there is an explosion risk and local nitrous oxide trilene or basal anesthetics are not available. Trilene is a safe and suitable anæsthetic for minor surgery but will not produce muscular relaxation. Basal anesthesia is perfectly safe when administered with care in suitable cases but it is necessary that a competent person should watch the patient until consciousness returns which may be after several hours.

(b) **Age and Physical Condition.**—Local anesthesia is best administered to patients of all ages when in *extremis*. The primary choice of open ether for minor surgery is made only in the case of infants who are easily and safely controlled by a small amount of this drug but who react badly to ethyl chloride or nitrous oxide. Children take ethyl chloride divinyl ether trilene or a mixture of oxygen and nitrous oxide very well but react badly to nitrous oxide alone. Adults are quite suitable subjects for nitrous oxide ethyl chloride trilene or divinyl ether but the aged do not take well to the first two although the nitrous oxide-oxygen mixture trilene or the others may readily be used.

Intravenous basal anesthesia should be confined to adults for infants and children are not suitable subjects for intravenous injection but basal anesthesia by rectal injection can be safely and easily produced in infants children and adults. Ether and ethyl chloride are contraindicated in respiratory diseases and, in severe conditions such as acute bronchitis pneumonia or bronchiectasis either local or spinal anesthesia must be employed. In less severe conditions nitrous oxide and oxygen trilene cyclopropane or basal anesthesia may be used. In compensated cardiac disease ether nitrous oxide and

oxygen or basal anaesthesia may be employed. In decompensated cardiac conditions local anaesthesia or cyclopropane are indicated. Nitrous oxide basal spinal or local anaesthesia are best in diabetes but basal anaesthesia is contraindicated in liver or gross kidney disease although here nitrous oxide and oxygen local or spinal anaesthetics may be used. Any method but spinal anaesthesia may be used for cerebral and spinal diseases.

(c) **Type and Duration of Operations.**—Short operations such as the incision of an abscess reduction of minor fractures or dislocations or removal of a painful dressing require no more than the production of unconsciousness over a minimum period and nitrous oxide ethyl chloride trilethyl ether or divinyl ether may be used. Prolonged operations such as dissections of cysts or lipomata minor amputations or wound suture are indications for nitrous oxide and oxygen trilethyl ether local or basal anaesthesia. For manipulation of joints considerable muscular relaxation is required although the operation is of short duration and this indicates nitrous oxide and oxygen if the patient is a suitable subject otherwise sufficient ether to produce relaxation must be added to the gas or basal anaesthesia must be employed.

Certain operations requiring prolonged anaesthesia with muscular relaxation may be classified as minor surgical procedures e.g. herniotomy appendicectomy and tonsillectomy. For these local spinal (except for tonsillectomy) basal or inhalation anaesthesia may be used. The modern tendency however is to use a combination of methods to suit the particular patient and operation. The best choice for patients considered "bad surgical risks" is cyclopropane or local anaesthesia supplemented with nitrous oxide and oxygen. Spinal anaesthesia supplemented with nitrous oxide and oxygen is ideal for a large muscular athlete but for nervous or alcoholic patients induction by basal anaesthesia supplemented with nitrous oxide and oxygen plus sufficient ether to produce relaxation is the best choice.

PRE ANAESTHETIC EXAMINATION

Before giving any anaesthetic, the administrator should (1) examine the condition of the patient's lungs heart, and peripheral circulation (2) test or have a report on the urine

for the presence of albumin or sugar (3) examine the mouth for dentures (which must be removed before general anæsthesia) and for loose teeth or crowns which must be avulsed if a gag is subsequently to be used. During this examination every effort should be made to gain the patient's confidence and to reassure him regarding the anæsthetic.

PRE-ANÆSTHETIC PREPARATION

For local and spinal anæsthesia no preparation of the patient is required but for general anæsthesia a mild aperient should be given on the day before operation and if possible the patient kept resting and on an easily digested diet. No solid food may be taken for at least six hours before the anæsthetic but liquid such as soup or tea may be taken up to three hours before. All patients except diabetics, should take sugar freely for a day or two before operation. This is easily absorbed if taken in the form of barley sugar. Diabetics should receive insulin in conjunction with glucose before operation.

Ambulant patients who are to be given a short anæsthetic such as nitrous oxide ethyl chloride or divinyl ether do not require elaborate preparation but should be advised to starve for at least three hours before and immediately preceding the anæsthetic to empty the bladder remove any dentures and loosen any tight clothing.

In cases of emergency when food has been taken recently the stomach should be washed out. If this is not practicable, induction by means of an intravenous basal anæsthetic will render less likely the occurrence of vomiting during induction, with the concomitant risks of inhalation of vomited material.

PRE-MEDICATION

All anæsthetics except local and those of the single-dose type given to ambulant patients require some form of drug beforehand to assist the subsequent course. It is advisable to ensure a good sleep on the night before the operation by prescribing a sedative irrespective of the method of anæsthesia. When nitrous oxide and oxygen (with or without ether) or a spinal anæsthetic are about to be administered to adults a mixture of omnopon $\frac{1}{2}$ gr and scopolamine $\frac{1}{100}$ gr is given. This is hypodermically injected one hour before the operation and creates a drowsiness which allays apprehension.

reduces salivary and bronchial secretions, and assists the production of relaxation. The hypnotic is reduced for the aged or severely prostrated patients and replaced by an injection of atropine $\frac{1}{100}$ gr to $\frac{1}{8}$ gr and omnopon $\frac{1}{6}$ gr to $\frac{1}{2}$ gr according to the patient's condition.

Infants and children should be given thirty minutes before operation an injection of atropine $\frac{1}{200}$ gr to $\frac{1}{100}$ gr according to age. Paraldehyde given rectally in 10 per cent. saline solution, in doses of 1 drachm per stone of body weight some sixty minutes beforehand is a safe pre-anæsthetic hypnotic for nervous children as also is pentothal (see later).

Children up to 14 years of age may be given Nembutal or Seconal by mouth one hour before operation, in doses of 0.6 gr per stone of body weight up to a maximum of 3 grs. It is given in capsules which are pricked with a needle beforehand to prevent delayed absorption or the capsules may be emptied and the powder mixed with orange juice or jam.

Intravenous basal anæsthetics do not require any pre-anæsthetic drug, although their action is facilitated by hypodermic injection of morphine $\frac{1}{2}$ gr (or omnopon $\frac{1}{2}$ gr) and atropine $\frac{1}{100}$ gr fifty minutes beforehand.

AFTER TREATMENT

After short anæsthesia by nitrous oxide, ethyl chloride or divinyl ether the patient may leave the operating room as soon as consciousness returns. He is allowed to rest for a few minutes to regain his perceptions and stability after which he may resume his normal activities.

After prolonged anæsthesia by nitrous oxide and oxygen, trilene ether chloroform or basal anæsthetic, rest in bed for at least twenty-four hours is essential. The period until consciousness returns must be carefully watched. The journey from theatre to ward must be made speedily and with the patient well wrapped in warm blankets. The bed must be warmed with hot water bottles (which must not touch the unconscious patient) or by an electric blanket. The foot of the bed is slightly raised, and the patient kept on his side or on his back with the head turned to the side to allow secretions or vomit to run out. Until the reflexes return the tongue must be kept forward to prevent obstruction to respiration. The administration of carbon dioxide and oxygen

will quicken the return to consciousness and injection of cameline picrotoxin or koral will hasten the detoxication of local anæsthetic. No food should be given for at least three hours but thirst may be relieved by sips of water. Vomiting before consciousness returns needs no treatment other than attention to the airway but persistent vomiting may be treated by a draught of sodium bicarbonate 1 drachm in a tumbler of hot water. If it still persists it may be treated by washing out the stomach with a weak solution of sodium bicarbonate or by the administration of glucose and saline per rectum.

After spinal anæsthesia to prevent the onset of headache the patient must be kept flat on his back for six to twelve hours with the foot of the bed raised.

TYPES OF ANESTHETICS

1. INHALATION ANESTHETICS

(a) **Nitrous Oxide**—Pure nitrous oxide may be used to abolish consciousness lasting approximately for one minute. It has no unpleasant smell, and if given skillfully induces anæsthesia without discomfort. With a mixture of nitrous oxide and air anæsthesia without relaxation may be maintained for about five minutes using a mixture of nitrous oxide and oxygen in moderate relaxation the amount of relaxation obtained depends on the state of the patient and the skill of the administrator. Fortunately those patients for whom nitrous oxide and oxygen are especially indicated are often frail and consequently are easily controlled by this anæsthetic.

Nitrous Oxide and Air

Indications—Short minor operations not requiring muscular relaxation in comparatively healthy subjects.

Contraindications—In infants the aged, or patients with myocarditis or decompensated cardiac lesions,

oxygen must be given with nitrous oxide from the beginning of the administration

Apparatus—Only a simple apparatus is required (Fig 203) The cylinders must not be used alternatively, but one is kept in use until it is empty and then a change is made to the full one The stopcock contains valves A and B With A and B open the



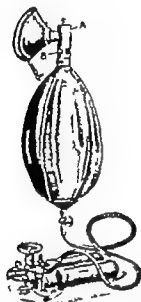

FIG 203— N_2O apparatus.



FIG 204
Dental prop



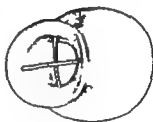

FIG 205—Oral prop

patient breathes to and from the air with A and B closed, the patient breathes into and out of the bag with A open and B closed the patient inhales from the bag and exhales to the air

Administration—It is best to use a face piece with a pneumatic edge which should be partly distended to ensure an accurate fit In bearded patients the hair on the face should be moistened with water A

patent airway may be ensured by placing a dental prop (Fig 204) between the teeth or a mouth prop (Fig 205) between edentulous gums.

Keeping valves A and B open the bag is partly filled with gas. B is then closed, and the face piece gradually approximated to the patient's face, so that the first few breaths are taken without a feeling of pressure. The face piece is then applied to the bridge of the nose and the chin with gentle downward pressure. After half a dozen breaths A is partly closed so that part of the patient's expirations pass into the bag and are re-breathed. On no account is the bag allowed to distend with gas until the patient becomes unconscious otherwise he will feel that he is being suffocated, but a steady flow is maintained by use of the foot key avoiding sudden gusts into the bag.

As the administration progresses the breathing, which is irregular at first, increases in rate and depth and becomes regular. The eyelids flicker and the eyes move about. Anaesthesia is announced by typical stertorous breathing the eyes becoming fixed and expressionless. The sense of hearing may not be abolished so absolute silence should be kept. As the patient absorbs the gas into his blood the skin and mucous membranes become cyanosed but the colour is no indication of anaesthesia, as the amount of cyanosis varies with the individual.

Overdose—If the administration is continued without the addition of air after the breathing becomes stertorous asphyxia supervenes. The skin and mucous membranes become a deeper blue and eventually black. Jactitating convulsions occur the breathing becomes shallow and jerky and finally ceases. Providing dilatation of the heart does not occur prompt artificial respiration or the administration of oxygen under pressure will revive the patient. If the face piece has to be removed to make way for

the surgeon, the administration must be stopped before jactitations occur as these will slow his performance and once partial asphyxia has set in the available period of anæsthesia is considerably reduced. With experience the anæsthesia may be slightly prolonged by allowing it to proceed to the appearance of the first jactitation then admitting air for a breath or two, then more gas. By this means, the patient is, so to speak, charged up with the maximum amount of gas. For operations away from the area covered by the face piece anæsthesia may be prolonged for about five minutes by the judicious mixture of air (one or two breaths of air to three or four breaths of gas according to the patient's requirements). After five minutes, the anoxæmia produced is harmful.

Dental Gas—For dental extractions, nitrous oxide and air should be used by the nasal route always, even for a single extraction, for the tooth may break, and searching for a stump in a bleeding cavity with a struggling patient returning to consciousness can be a difficult and trying operation.

Apparatus—The same simple apparatus as above may be used, substituting a nasal inhaler for the face



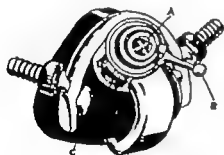

A CHARLES KING LTD

FIG. 206.—Karn's nasal inhaler

piece. There are various makes all fitted with an expiratory valve. Thus the stopcock may be discarded or if used kept with valves A and B closed, expirations to the air being controlled by the valve on the nose piece. Karn's nasal inhaler (Fig. 206)

has a lever for admitting air into the nose piece with other models air is admitted by lifting the inhaler off the nose or by opening valve B on the stopcock.

Some models have also a junction with a lead to a mouthpiece which can be used in inducing a patient who finds it difficult to breathe through the nose.

Administration—Before starting the patient should be impressed with the importance of breathing in and out through the nose, and he should be encouraged to this effect throughout the induction. A dental prop is inserted and the flow of gas into the bag controlled as before (p. 372). The nose piece is applied, an accurate fit being maintained by holding it steady with the finger and thumb of one hand. If the patient breathes through his mouth the mouthpiece is used or failing that the mouth is covered with the other hand. When unconsciousness occurs, the bag is distended with gas and kept so throughout the administration. As before, a judicious mixture with air will maintain anaesthesia without asphyxia, but if the patient breathes through his mouth as well as through his nose he will obtain too much air. This is counteracted by keeping a heavy pressure on the bag with the knee, and by placing a marine sponge or gauze pack in the mouth. The sponge or pack will also serve to prevent the entry to the larynx or oesophagus of any teeth which slip out of the forceps. Throughout the administration the anaesthetist should stand behind the chair and strive to keep the patient in view, keeping his hands and body out of the dentist's way, steadying the patient's head and preventing the nose piece from becoming dislodged by holding the jaw up if it becomes depressed by the manipulations lest obstruction to breathing result. Finally, a gag is kept ready and used when the dentist wishes to extract teeth from the side already occupied by the dental prop.

Anæsthesia for dental extractions may be maintained by nitrous oxide and oxygen provided that the machine used has some means of delivering the gases at increased pressure.

Nitrous Oxide and Oxygen

Indications—Any prolonged operation not requiring profound muscular relaxation

Method of Action—By the addition of pure oxygen instead of air atmospheric nitrogen is excluded from the mixture, and nitrous-oxide anaesthesia may be maintained without producing anoxæmia. The percentage of oxygen required varies from 8 to 15, according to the individual patient. The muscular relaxation produced is only moderate, and except in cases of severe shock, toxæmia, or hæmorrhage will be insufficient for abdominal operations. Owing to the production of slight suboxygenation, capillary bleeding is pronounced.

The anaesthesia may be deepened in a varying number of ways as follows

(1) *Reduction of Oxygen Percentage*—Will cause muscular rigidity, and must not be prolonged to a state of severe anoxæmia.

(2) *Secondary Saturation*—Consists of giving pure nitrous oxide almost to a state of complete asphyxia, resuscitating with pure oxygen under pressure, then continuing with a gas-oxygen mixture. Produces brief relaxation, but requires a special machine and considerable experience and must only be used in robust patients.

(3) *Efficient pre anaesthetic hypnosis or induction by basal anaesthetic*

(4) *Increase of Pressure*—Assists the absorption of the gases, and is done by increasing the rate of flow of gas and reducing the opening of the expiratory valve. Tends to increase the amount of bleeding.

(5) *Addition of Ether Trilene (or Chloroform)*

(6) *Combination with Local or Spinal Anaesthesia.*

Apparatus—All machines conform to one of two types—the continuous flow or the intermittent flow. Space does not permit more than a description of the principles involved in each type.

Continuous Flow—Cylinders of nitrous oxide, oxygen and carbon dioxide are fitted with reducing valves which maintain an even flow. The valves are connected to flow meters. Each gas flows at a constant rate, irrespective of the patient's respirations, the flow being regulated by a tap either on the reducing valve or on the flow meter. The gases may be diverted through a chloroform or an ether bottle and then flow into a bag. From the bag wide bore tubing carries the gases to the face piece which is fitted with an adjustable expiratory valve (Fig 207).

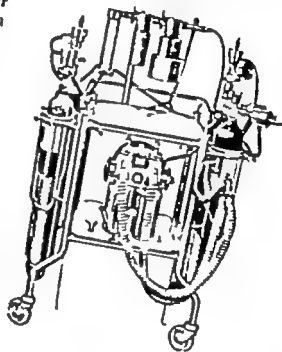

FIG 207—Boyle's continuous-flow machine (oxygen flow meters and BOC absorber)

Intermittent Flow—By suitable valves, the cylinder pressures of nitrous oxide and oxygen are reduced and equalised. Each gas flows to its own bag which when full exerts pressure on levers which shut off the supply. From the respective bags the gases enter a mixing chamber in proportion to the setting of a mixing valve. The mixing chamber is closed by a weighted valve which opens only when the bags are allowed to overdistend or when the patient inhales. A supply of carbon dioxide, an ether vaporiser and a re-

breathing bag are included. A tap on the oxygen inflow allows pure oxygen under pressure to be given to the patient (Fig 208)

Administration.—The induction is commenced with pure nitrous oxide, no rebreathing being allowed

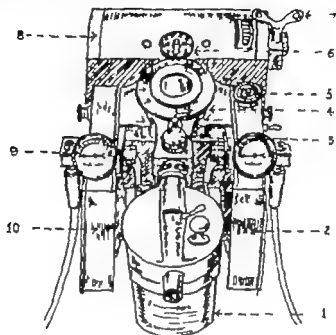

FIG 208 — McKesson Nargraf (Intermittent flow N_2O-O_2 apparatus)

1. Ether vaporizer.
2. Container for oxygen bag.
3. Control for adjusting pressure of mixed gases.
4. Mixing chamber with calibrated control.
5. Emergency oxygen button.
6. Dial for fine adjustment of oxygen percentage.
7. Spring adjustment of tension on rebreathing bellows.
8. Rebreathing bellows.
9. Reduced gas pressure gauge.
10. Container for nitrous oxide bag.

After half a dozen breaths the expiratory valve is adjusted so that the rebreathing bag fills without distension at each expiration. Carbon dioxide may be added to assist the induction especially if ether is to be used. At the first appearance of anoxæmia, oxygen is added gradually up to the requisite per

centage Clausen's harness (Fig 200) may be used to hold the face piece accurately and firmly in position.

Closed-circuit Administration—This is the most modern method of administering nitrous oxide and oxygen. The nitrogen in the patient's residual air is removed by allowing him to inspire from the machine and exhale to the air for about twenty breaths. The expiratory valve is then closed and the rebreathing bag allowed to fill with nitrous oxide and oxygen in correct percentages. The flow of fresh gases is now stopped, and the patient's respirations diverted through a filter containing soda lime. The nitrous oxide remains unchanged and is rebreathed back and forth. The oxygen lost by the patient's metabolism is made up by allowing a constant inflow of fresh gas, from 200 to 600 cc per minute. The carbon dioxide produced by metabolism is absorbed by the soda lime.

(b) **Ethyl Chloride.**—

This drug is considered by many to be the ideal agent for induction as a preliminary to open-ether maintenance or as a complete anæsthetic for short operations not requiring muscular relaxation. But many fatalities have occurred during its use and in no circumstances should it be used after the induction of unconsciousness as an overdose quickly produces paralysis of respiratory and cardiovascular centres. When used to the limit of safety, it will produce between sixty and ninety seconds' anæsthesia without relaxation.

A highly volatile liquid it is supplied in glass phials fitted with spring caps. In cold weather vaporisation will be facilitated by warming the phial in the hand.



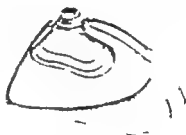

FIG 200—Clausen's harness.

Indications —Short minor operations in comparatively healthy subjects, not requiring muscular relaxation. As a preliminary to open ether.

Contraindications —Infants, the aged, and patients with cardiac disease. Operations where the explosion risk is present.

Administration by Open Method —This requires no apparatus other than a wire mask, gauze, and gamgee tissue and is therefore very convenient.

Technique —The mask is covered with six layers of gauze. Two pieces of gamgee tissue are taken and slits cut in the centres. One piece of gamgee is placed on the patient's face on top of that the mask is placed and covered with the other piece of gamgee. Modern ethyl chloride is flavoured with eau de Cologne, but is still very pungent, so the anæsthetic is commenced with a gentle spray on to the mask. This is followed by another few sprays, and then a continuous stream.

Induction is rapid a matter of seconds, especially in children but may be accompanied by breath holding at first voluntary, later involuntary. This is counteracted by the administration of carbon dioxide. Anæsthesia is announced by stertorous breathing and fixed eyeball, with dilated pupil. Three or four stertorous breaths are allowed then the administration is stopped. If maintenance is required an immediate change should be made to open ether the mask being saturated to ensure etherisation of the patient before the effect of the ethyl chloride has worn off. *Chloroform must not be employed after ethyl chloride* as the risk of cardiac failure is greatly magnified by a combination of the two drugs.

(c) *Divinyl Ether (Vinesthene)* —This is an anæsthetic with quick action rapid recovery and freedom from unpleasant after-effects. Its smell though powerful, has not the pungency of ethyl ether nor is it irritant to the respiratory tract. It is believed

to have toxic effects on the liver after prolonged administration, but may be used with safety for short anaesthesia. It will induce this with moderate relaxation in a time slightly longer than that taken by ethyl chloride, but with less likelihood of respiratory spasm. If used as a single dose only, anaesthesia will last about ninety seconds. The anaesthesia may be maintained by vaporising the drug with oxygen, or nitrous oxide and oxygen (see apparatus).

The drug is supplied in sealed ampoules of 3 c.c. a dose sufficient for induction, and in bottles of 25 and 75 c.c., but the larger quantities rapidly decompose on contact with air, and should not be used a second time.

Indications—Short operations not requiring profound relaxation where quick induction and rapid recovery are desired.

Contraindications—Operations lasting more than thirty minutes, patients suffering from liver disease, presence of the explosion risk.

Administration—May be performed by spraying on an open mask, but owing to the volatility of the drug the induction will be very wasteful and maintenance may be found difficult. Some closed method is desirable, and various apparatuses have been designed (see below). A point of difference from other inhalation anaesthetics is the behaviour of the eyes. The eyelids and eyeballs may move even when anaesthesia is present, and the pupils react irregularly with frequent changes in size.

Apparatus—Goldman's (Fig. 210) is suitable for single-dose administration. It consists of a rebreathing bag and face-piece, with a vaporising chamber between them. The chamber contains a sponge on to which 11 c.c. of



FIG. 210—Goldman's inhaler

the drug are poured. For maintenance, numerous vaporisers have been devised for attachment to a nitrous oxide-oxygen machine, but it is possible to administer the drug by vaporisation with oxygen or nitrous oxide and oxygen from the standard ether or chloroform bottle on the machine.

(d) *Diethyl Ether (Ether)*—This is the easiest drug for administration by the occasional anaesthetist, for with it anaesthesia is easily maintained and overdosage difficult to procure. Therein lies its safety. But it is a respiratory irritant, and causes toxic effects, the most common symptoms of which are post-operative vomiting and pulmonary congestion. The pulmonary complications are more liable to occur in adults because of the stronger concentration necessary to maintain anaesthesia.

Indications—Operations in infants, operations in children or adults requiring profound and prolonged muscular relaxation when other means of producing relaxation are not available.

Contraindications—Respiratory disease; operations where the explosion risk is present.

Administration.—The most satisfactory way of administering this drug is as a supplement to nitrous oxide and oxygen (see p. 375), whereby just enough ether is vaporised by the mixture to obtain the relaxation required. It may, however, be given by

The Open drop Method—This is suitable for induction of infants or for maintenance in other subjects when induction has been performed by other means, e.g. nitrous oxide and oxygen, ethyl chloride, divinyl ether, or basal anaesthetic. A gauze mask between two layers of gamgee tissue is used, and the induction commenced by dropping ether on to the mask at the rate of 1 drop per second. The mask is gradually lowered on to the patient's face and the rate of drop slowly increased until it is almost a continuous stream. Induction will be hastened and made free from respira-

tory spasm by the use of carbon dioxide. The patient passes through stages of excitement, struggling and breath holding, the degrees depending on the individual and the concentration of vapour used. Eventually, again depending on the individual patient and concentration of vapour, a stage of automatic regular breathing is reached with relaxed muscles and moderately dilated active pupil. This is surgical anaesthesia, and it may be maintained by allowing ether to drop on the mask at a steady and constant rate. The more robust the patient the faster the rate of drop required to maintain anaesthesia. Sporadic coughing of the mask is bad technique and will produce uneven results. When necessary the concentration of vapour may be increased by wrapping a piece of blanket or towel around the mask.

Overdose.—If the concentration of vapour is allowed to become too strong for the particular patient he will gradually pass into the stage of overdose. This is characterised by very shallow breathing becoming sighing and eventually ceasing. The pupil is now widely dilated and inactive to light, with absent corneal light reflex. The corneal reflex to touch is also absent, but must not be tested for the eye is easily damaged under anaesthesia. Cessation of respiration if untreated, is followed in a few minutes by cessation of the circulation.

(e) **Chloroform.**—This drug is the most toxic of all anaesthetics and care must be taken in its use both as regards the choice of case and the mode of administration.

Indications.—Operations where the explosion risk is present and other non-explosive anaesthetics are not available.

Contraindications.—Infants the aged patients with disease of heart or liver nephritis diabetes anaemia, shock, cerebral or spinal disease, following the use of ethyl chloride divinyl ether or basal

anæsthetic when adrenalin is to be injected into the tissues, as in conjunction with local anæsthetic or in nasal operations

Administration.—The most satisfactory way of administering this drug is as a supplement to nitrous oxide and oxygen whereby just enough chloroform is vaporised by the mixture to achieve the desired result. It may however be given by dropping on to an open mask, provided that oxygen is given at the same time, or a generous dilution with air is allowed by keeping the mask away from the patient's face. During induction with pure chloroform, cardiac failure is liable to occur if there is marked struggling or if the operation is started before anæsthesia is complete, therefore induction by this means should not be attempted. As a preliminary to open chloroform, nitrous oxide and oxygen open ether, or open C2E8 (2 parts chloroform to 8 parts ether) may be used. For induction with C2E8 and maintenance with open

chloroform a mask covered with lint is used. The eyes and face are protected with gamgee and the mask is held about an inch from the face the drug being dropped on at a rate sufficient to keep the surface of the lint moist without soaking it. Respirations will be quiet regular, and automatic, with relaxed muscles and contracted pupils. Chloroform anæsthesia may also

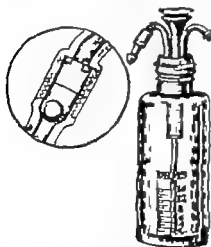

FIG 211 —Junker Bottle

be maintained by vaporisation with air or oxygen, the most commonly used apparatus for this being the Junker Bottle (Fig 211) or the Shipway (Fig 212)

Oxycelose—The symptoms of this condition are the same as with ether, except that they occur with less warning, and cardiac failure occurs simultaneously with or immediately following respiratory failure.

(f) *Cyclopropane* (C_3H_6)—This is an inflammable gas, an isomer of propylene, having an anesthetic

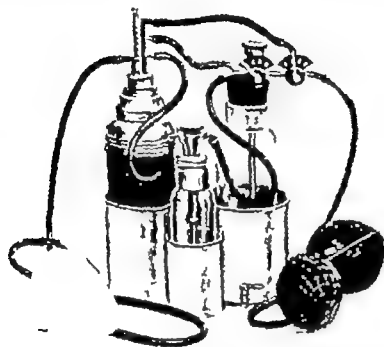

FIG. 212.—Shipway's apparatus

potency greater than nitrous oxide but slightly less than ether. It has a low toxicity in anesthetic concentration, being administered with a high percentage of oxygen. It is non-irritant to the respiratory tract and has a depressant effect on respiration; therefore lighter premedication should be used than with other anesthetics. Recovery is rapid and free from severe vomiting, although nausea may be present in some cases. The blood pressure is raised and there is an increase in the vascular ooze from cut tissues.

Indications—Operations in patients of all ages

when relaxation greater than that produced by nitrous oxide is required. Specially indicated in the elderly and patients with respiratory disease, decompensated cardiac disease, anæmia, or shock.



FIG 213—Waters single phase CO_2 absorber

Contraindications—Operations where the explosion risk is present, operations marred by vascular oozing such as neuro-surgery, patients with jaundice.

Apparatus—A CO_2 absorption apparatus is required. There are two types.

(a) *Single phase or 'to and fro'* (Fig 213)—This

consists of face piece, soda lime canister and rebreathing bag. The face-piece connection is linked by rubber pressure tubing to flow meters for cyclopropane and oxygen; the gases thus flow direct to the patient. Complete rebreathing takes place through the canister of soda lime into the rebreathing bag.

(b) *Two-phase or circle type* (Fig 214)—This

consists of flow meters, soda lime canister and

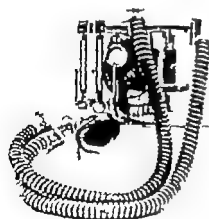

FIG 214—Brompton circle-type CO_2 absorber

rebreathing bag linked to the face piece by twin hoses of wide bore non kinkable rubber. The gases flow

through one hose to the face piece, and the patient's exhalations flow along the other through the soda lime and into the rebreathing bag. The direction of flow is controlled by two one way valves on the apparatus.

Administration—The circuit is filled with oxygen, and the flow of oxygen necessary to make up that lost by metabolism is established between 200 and 600 cc per minute. Cyclopropane is now added at the rate of 500 cc per minute until anaesthesia is established. Cyclopropane is now turned off. During the maintenance of anaesthesia constant additions of cyclopropane are required to compensate for gas lost by leaks in the apparatus or at the junction of mask and face or by diffusion through the rubber bag and tubing. These additions are made 50 to 100 cc per minute at a time or by a continuous trickle flow of 25 cc per minute. At the end of operation, the circuit is opened and the patient allowed to inhale pure oxygen and a little carbon dioxide so that as much cyclopropane as possible is excreted before leaving the theatre.

Dangers—Overdose quickly produces respiratory and cardio-vascular failure which respond to the administration of oxygen under pressure provided that it is given soon enough. The great danger lies in the failure of the inexperienced to recognise the signs of overdose in time. Owing to the absence of irritation to the respiratory tract and to the absorption of carbon dioxide the breathing is quiet at all times. The patient will pass rapidly and smoothly from light to deep anaesthesia without exhibiting the usual signs. Any variation from normal such as bradycardia tachycardia, or arrhythmia indicates approaching overdose. The concentration of cyclopropane must then be reduced by the addition of oxygen to the mixture.

(g) **Trichlorethylene (Trilene)**—This is a liquid non inflammable and non-explosive in mixtures with air or oxygen. It is not volatile enough to vaporise on an open mask, but must be vaporised from a container by means of air or oxygen. Its odour is similar to chloroform, therefore it is mixed with waxoline blue to avoid confusion. It produces analgesia fairly rapidly, but is slow in inducing anaesthesia and does not produce marked muscular relaxation. It is non irritant to the respiratory tract but attempts to produce muscular relaxation by increasing the vapour concentration result in hyperpnoea and cardiac arrhythmia. Recovery is rapid after short administrations, but delayed after prolonged ones.

Indications—Procedures in patients of any age or condition requiring analgesia only such as removal of painful dressings or packs, wedging or removal of plasters the early stages of labour operations of any length which do not require muscular relaxation for induction before using ether or as a supplement to intravenous barbiturate or nitrous oxide and oxygen: the presence of the explosion risk.

Contraindications—Trilene must not be used by CO₂ absorption technique as in combination with soda lime dichloroacetylene is formed. Inhalation of this vapour produces permanent cranial nerve palsies.

Apparatus—The liquid may be vaporised by oxygen or nitrous oxide and oxygen from the 'chloroform bottle' on a standard nitrous oxide and oxygen apparatus. Marrett's Trilene Vaporiser (Fig 215) may be used. This consists of a bottle containing a wide bore tube and wick, which offer little resistance to respiration. On top of the bottle is a rotating drum mechanism similar to that on Boyle's apparatus. Air enters through an inspiratory valve at the open end of the apparatus or oxygen may be admitted through a tap. The rotating drum allows any amount

of air or oxygen to be diverted through the bottle. The vapour then passes through a short length of wide bore non kinkable rubber hose to the face piece, which is equipped with an expiratory valve.

Administration—During the induction the vapour concentration must be increased very gradually,

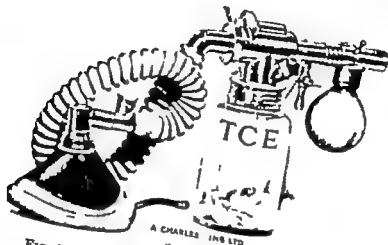

FIG 215—Marrett's trilene single bottle unit

otherwise hyperpnœa and arrhythmia will result. Once anaesthesia is established the vapour concentration can be reduced to the minimum and kept there throughout the maintenance. If the administration is prolonged towards the end of operation the anaesthetic should be stopped as after prolonged use excretion of this drug is slow. If muscular relaxation is required ether should be used in preference to an attempt to produce it with trilene which will only result in hyperpnœa.

PHARYNGEAL INSUFFLATION

For operations on the head, neck, face, nose or mouth anaesthesia may be maintained by insufflating

ether, trilene, or chloroform vapour into the nasal or oral pharynx. As a vaporising medium, air may be used from a hand or foot bellows, but better results will be obtained by employing oxygen, or nitrous oxide and oxygen. A simple vaporising bottle of the Junker or Shipway type may be used, or a continuous flow nitrous-oxide-oxygen machine if it is available. The anæsthetic vapour may be blown into the nose or mouth through a metal or rubber tube, or into the pharynx through an airway.

ENDOTRACHEAL ANÆSTHESIA

Advantages—A perfect airway is maintained giving complete freedom from respiratory obstruction. Relaxation may be obtained at a lighter level of anæsthesia, and the respiratory excursion of the diaphragm considerably reduced. Any operative position may be assumed without interference with the airway or with the administration. The surgeon has free access to the head, face, nose, mouth, or pharynx, and the anæsthetist and his apparatus are away from the field of operation. By suitable packing operations in the nose, mouth or pharynx can be performed without the risk of the patient inhaling blood or other foreign matter.

Disadvantages—The time of the anæsthetic may be increased in performing the intubation of the trachea, and post-operative sore throat may result from trauma. Both these factors are dependent on the skill and care of the administrator.

Indications—Operations on the head, neck, face, nose, mouth and pharynx; operations requiring awkward posture of the patient; long operations requiring quiet respirations.

Contraindications—Operations on the eye which would be marred by post-operative coughing.

Technique and Apparatus—In modern practice

insufflation of the anæsthetic under pressure through a narrow catheter has been supplanted by the inhalation method, whereby the patient breathes in and out through a wide bore catheter, either on a closed circuit with carbon-dioxide absorption, or expiring to the air through a valve. The trachea is intubated through the nose or mouth according to the site of operation or the preference of the administrator. Magill's catheters are the most commonly used (Fig 216). They are



FIG 216—Magill's endotracheal catheter

made of rubber, specially moulded on a slight curve, with an obliquely cut end to facilitate passage between the vocal cords. There are two qualities—hard for oral use to prevent kinking over the dorsum of the tongue soft for nasal use to prevent trauma. They vary in bore and are numbered from 00 to 10. The average adult male nose takes number 8 or 9 female 7 or 8, and so on down the scale according to the size of patient, to 0 or 00 for infants. For oral intubation a slightly larger bore can be used than for nasal. The length required can be gauged by remembering that the distance from nostril to larynx equals one and a half times the distance from nostril to the lobe of the ear. Too short a tube will not enter the trachea too long a tube may enter a bronchus or press on the bifurcation of the trachea, causing trauma and kinking the tube. When in position the tube is connected to the expiratory valve of a gas-oxygen machine by a special angle piece and adapter (Fig 217). The angle pieces are made in varying sizes to match the catheters, which latter tend to become soft and stretched with age. Thus the connection may become detached during the operation, and the cathete-

disappear down a bronchus. This can be avoided by tying tape or adhesive plaster around the end of the



FIG. 217—Magill's angle-piece and adapter attached to expiratory valve.

catheter, or by inserting a safety pin through the end. For operations in the nose or mouth the pharynx is packed either with small, soft marine sponges attached to tapes for withdrawal or with sterile gauze bandages soaked in paraffin

or vaseline. *Dry gauze must never be used, as it will inevitably cause sore throat.*

Nasal Intubation—A preliminary spraying of the nose with 20 per cent cocaine will reduce congested turbinates and diminish the risk of bleeding. The catheter is lubricated with sterile vaseline or catheter lubricant, and the side of the nose which is less obstructed is chosen. Intubation is best performed under light anaesthesia with nitrous-oxide-oxygen-ether sequence ethyl chloride, trilete or divinyl ether and the addition of carbon dioxide just before passing the catheter will facilitate matters. The level of anaesthesia to aim at is just as the cough reflex disappears a lighter level will cause laryngeal spasm when the tube enters the naso-pharynx a deeper level will allow the tube to enter the oesophagus. When the required level of anaesthesia is reached the face piece is removed and the tube passed swiftly but gently into the nostril with the point kept well forward so that it passes along the top of the palate and not into the superior meatus of the nose. If any obstruction such as a nasal spine is felt, the tube is eased gently past. If this is not possible, it must not be forced but removed and inserted on the other side. Thus will

trauma and bleeding be avoided. On entering the naso-pharynx, breath sounds are heard through the tube. If these are followed with the point of the tube kept in the mid line and the patient's head in natural relation to his body the trachea will be intubated. If the cords go into spasm, the tube must not be forced through, but should be withdrawn into the naso-pharynx while the anæsthesia is deepened. If the œsophagus is intubated sucking sounds will be heard which can be easily differentiated from breath sounds. If breath sounds are heard the tube lies in the œsophagus. An accurate diagnosis of the position of the tube can be made by closing the unoccupied nostril with a finger and listening carefully at the end of the tube. Any deviation from the mid line, due either to nasal deformity or to lack of touch on the administrator's part may take the point of the tube into the pyriform fossa causing a visible bulge in the neck. If this happens, a twist of the end of the tube in the fingers will bring the point back to the mid line. If the œsophagus is entered in spite of lack of spasm and a mid line course hyperextension of the head may enable the trachea to be intubated. In other cases with a tube which is curved too acutely flexion of the head may be necessary. All the above manoeuvres must take place in a matter of seconds otherwise the anæsthesia will become too light for intubation. Successful blind intubation comes consistently only after much practice. If it fails after one or two attempts the anæsthesia must be deepened and a laryngoscope passed. The end of the tube may then be picked up with forceps in the pharynx and gently inserted into the trachea by direct vision.

Oral Intubation—This is best performed under deep anæsthesia, so that the jaw is relaxed and the pharyngeal and cough reflexes have disappeared. The anæsthesia must be so deep that it is unnecessary

to force the mouth open or hold it so with a gag. The patient's head is kept in the natural position of extension avoiding hyperextension such as is produced by a sand bag under the shoulders. The laryngoscope is held in the left hand, and the patient's mouth is opened with the right hand. The blade of the instrument is passed gently over the dorsum of the tongue, the epiglottis is identified, and the tip of the blade passed behind it. Then by a lifting movement (as if to raise the patient's head off the table) as opposed to a levering movement, the cords will be exposed. Levering of the blade must be avoided, as it may break the upper incisor teeth. When the cords are exposed to view the tube is picked up in the right hand and passed between them while they are wide open. A firm tube may be passed by hand a soft and flaccid one will require to be held in forceps.

2 BASAL ANÆSTHETICS

Evipan Sodium (Cyclonal Hexobarbitone, Hexanostab, Narconumal)

A complex sodium salt of barbituric acid. It is supplied in sealed ampoules containing 0.5 gm and 1 gm in powder. These are dissolved respectively in 5 c.c. and 10 c.c. distilled water from sealed ampoules immediately before use.

Pentothal Sodium (Sodium Thiopentone)

A complex sodium salt of barbituric acid containing a sulphur molecule. It is supplied in sealed ampoules containing 0.5 gm and 1 gm in powder. These are dissolved respectively in 10 c.c. and 20 c.c. distilled water from sealed ampoules immediately before use.

Action of Evipan and Pentothal—When injected into the circulation these drugs act on the central nervous system in a matter of seconds causing the patient to pass from complete consciousness into un-

consciousness without resistance. Further injection causes the unconscious state to become one of anaesthesia with muscular relaxation but without loss of pharyngeal and laryngeal reflexes. The action of the drugs also causes depression of the respiratory centre, and an overdose will cause complete inhibition of the respiratory centre. The drugs are rapidly detoxicated by the liver and excreted by the kidneys. Pentothal, idly than evipan is detoxicated more

After-effects—With the cessation of surgical stimulation the sleep produced by these drugs lasts for a time from a few minutes to several hours. So far, means have been found of assessing in advance the of recovery. The return to consciousness may be accompanied by a period of excitement, but vomiting is rare and pulmonary complications extremely unlikely. As with any barbiturate ocular palsies causing double vision may occur but these will be transient. When consciousness is regained, a feeling of mild intoxication may persist for several hours and in rare cases for several days.

Indications—Any operation short or prolonged where a swift and pleasant induction is desired, and a slow recovery is no objection.

Contraindications—Severe toxæmia hepatic disease and the aged.

Apparatus—All that is required is a 10-c.c. syringe and needles one of narrow bore for injection, one of wide bore for quick mixing of the solution. For ease of injection a syringe with an eccentric nozzle and a needle with a short bevel to the point are recommended.

Induction—The solution is mixed and the skin of the ante-cubital fossa prepared with spirit or iodine. If no vein is visible or palpable in the ante-cubital region one may be found in the forearm or on the dorsum of the hand. In cases where a suitable vein

cannot be found, a hot fomentation applied twenty minutes before operation may succeed in producing one. An assistant places a tourniquet round the arm (taking care not to obliterate the arterial pulse) or squeezes the arm with a hand. The arm is held steady in extension by a sand bag under the elbow and an assistant's hand on the wrist. The patient is instructed to open and close his hand several times, so that the veins are made prominent. The skin and the vein are pierced with the needle a little blood is aspirated into the syringe, the assistant loosens the tourniquet and the injection is commenced. Engaging the patient in conversation, 2 to 8 c.c. are injected in thirty seconds, then a pause is made to observe the effect. Normally the patient responds to questions for between thirty and sixty seconds from the commencement of the injection. Then he yawns, takes a few shallow breaths, becomes unconscious and ceases to breathe. This period of apnoea may last from one to one and a half minutes, but the colour and pulse remain normal. Safety lies in withholding the injection during the period of apnoea. When the breathing recommences the injection is continued at the rate of 1 c.c. per fifteen seconds (pausing if a further period of apnoea occurs) up to a maximum dose of 1 gm. evipan or 0.5 gm. pentothal. Abnormal reactions may occur as follows:

- (a) unconsciousness before thirty seconds have elapsed from the commencement, indicating poor resistance to the drug and necessitating moderation of the dose.
- (b) a conscious patient sixty seconds after the commencement indicating either extraveneous injection (which can be tested by aspiration), or a resistant patient necessitating further injection of 1 or 2 c.c. in fifteen seconds and a further ————— and so on up to the maximum dose.

The maximum dose
moderate relaxation for a

anesthesia
g from 10

twenty minutes relaxation being better with pentothal, but the effect lasting longer with evipan.

Maintenance—(1) *Fractional Dosage*—This may be performed (a) by making a series of injections into the tubing of a continuous intravenous saline apparatus, (b) by making a series of injections by venepuncture (c) by using a syringe and three way tap

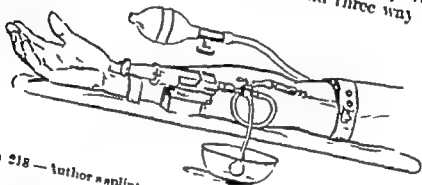

FIG 218 — Author's splint with Luerlock syringe and three way tap

as illustrated (Fig 218) Throughout the maintenance the respirations should be closely observed. Lundy's 'cotton butterfly' is a useful aid in observing shallow respiration. It consists of a thin piece of cotton wool shaped like a butterfly and fixed to the upper lip with adhesive strapping so that one wing is over the mouth and the other over the nose. Increased rate and depth of respiration is a sign that anaesthesia is becoming light. This will be followed by movements of the eyelids or limbs. A further 1 or 2 c.c. are quickly injected which will immediately result in relaxation and control of the patient. This procedure can be repeated for the duration of the operation. For prolonged administration of pentothal $2\frac{1}{2}$ per cent solution (i.e. 1 gm in 40 c.c. distilled water) should be used instead of the usual 5 per cent. By this means smaller doses of the drug will be used.

(2) *Continuous Dosage*—Anæsthesia with moderate relaxation can be maintained indefinitely by a continuous drip of pentothal in solution with normal saline, plasma, or blood. The dose is 2 gms to the pint. Glucose saline must not be used as a precipitate forms in this solution. The rate of drip is varied according to the patient's reaction. After doses exceeding 1 gm, 5 c.c. of coramine nikethamide or phrenazol or 2 c.c. of picrotoxin should be given intravenously at the end of operation to stimulate respiration and help detoxicate the barbiturate.

Rectal Administration—Evipan or pentothal can be given rectally in doses of 1 gm per 50 pounds of body weight. The drug is made up in 5 per cent solution. Ordinary tap water may be used. The solution is given twenty to thirty minutes before operation, producing basal narcosis without anæsthesia. Anæsthesia may be produced by nitrous oxide and oxygen cyclopropane trilene or ether. The narcosis is useful before spinal or local anæsthesia in nervous patients. In infants and children minor procedures requiring analgesia only may be performed, e.g. removal of sutures following operation for cleft lip.

Complications—Overdose produces respiratory failure which will be followed by cardio vascular failure if untreated. This may occur at any time during the administration and must be treated immediately by rhythmical inflation of the lungs with oxygen. For this reason, intravenous barbiturate should never be given without the means of oxygen inflation at hand. If the overdose is slight spontaneous respiration will start after one or two inflations. If the overdose is severe artificial respiration may be required for a considerable time. In that case, respiratory stimulants should be given intravenously e.g. 10 c.c. of coramine or 8 c.c. of picrotoxin. Lumbar puncture and drainage may also help as barbiturates are

present in cerebro spinal fluid before they are de-
toxicated

Extravenous injection must be treated by applica-
tion of fomentations otherwise local inflammatory
reaction in the tissues may occur After doses
exceeding 11 gms, the patient's temperature may rise
within a few hours This is only transitory and

ERRATUM

P 399 line 10

for scopolamine $\frac{1}{16}$ gr' read 'scopolamine $\frac{1}{32}$ gr'

and unco-operative patients under anaesthesia The injection must be given slowly and
carefully any undue respiratory depression being
treated as described for overdose of barbiturate

Avertin

Tribrom-ethyl alcohol dissolved in amylene hydrate,
1 c.c. equalling 1 gm This is administered by rectal
injection, in $2\frac{1}{2}$ per cent solution in distilled water
the dose being 0.1 gm per kilogramme of body weight
The solution must be made and kept at a tempera-
ture between 30° and 40° Centigrade, for below 30° it
crystallises while above 40° it forms hydrobromic acid
Hydrobromic acid is a rectal irritant, and its presence
is demonstrated by the Congo Red test Two or
three drops of Congo Red to 5 c.c. Avertin solution
red colour denoting a normal solution, blue colour
denoting the presence of hydrobromic acid

Indications—Operations where it is desired to
send the patient to sleep comfortably and easily in
bed and no contraindications arise As an assistant
to the course of nitrous-oxide-oxygen for prolonged
operations requiring relaxation with minimum of
bleeding where other means of relaxing muscles are
contraindicated or not available

Contraindications—Disease of liver or kidneys colitis before anaesthesia with chloroform operations in the upper abdomen

Administration—The solution being mixed, the patient is turned on to the left side with a pillow under the buttocks, and the drug administered into the rectum through a narrow rubber catheter. Between ten and fifteen minutes should be taken over the injection. The patient should be fully under the influence of the drug in thirty minutes but any undue susceptibility will be shown by unconsciousness occurring within ten or fifteen minutes. In that case the dose should be modified to three-quarters. Atropine $\frac{1}{100}$ gr is given hypodermically at the commencement of the injection.

3 LOCAL ANÆSTHESIA

Indications—Minor surgery when the operator has to work without an anaesthetist or when the patient desires to return to work immediately. Operations on aged or moribund patients or those with decompensated cardiac disease acute pulmonary disease renal disease or diabetes severe shock or hæmorrhage. To make painless certain procedures frequently carried out without anaesthesia, such as lumbar or pleural puncture.

Contraindications—Children and highly nervous adults. The presence of sepsis at or near the site of injection.

Drugs—Two drugs are in common use cocaine and novocaine, the choice depending on the method of application. They are administered in solution with normal saline, the percentage varying with the method of application. Adrenalin is added (5 drops of a 1 in 1 000 solution to the ounce of anaesthetic) to assist hæmostasis and prolong the anaesthesia by delaying absorption.

Methods of Application

Instillation—For anæsthesia of the conjunctival sac, a few drops of 4 per cent cocaine solution are dropped into the sac and the instillation repeated in five minutes

Spraying or Painting—For anæsthesia of the buccal pharyngeal or laryngeal mucosa, 5 per cent cocaine solution is used, and the whole area thoroughly sprayed, or painted with a cotton wool swab soaked in the solution, the procedure being repeated after an interval of ten minutes

Packing—For anæsthesia of the nasal mucosa, spraying or painting with 5 per cent cocaine solution may be used but the best results are obtained by packing each side of the nose with ribbon gauze soaked in the solution at least half an hour before operation

Infiltration and Regional Block—These methods may be used for anæsthesia of any part of the body, either superficial or deep excepting the mucous membranes. Anæsthesia may be induced by either method or by a combination of both as follows (a) infiltration of the tissues at and around the site of operation with 0.5 per cent novocaine solution, (b) injection of 1 per cent or 2 per cent novocaine solution into and around the trunks of the nerves supplying the site of operation

Technique—The novocaine solution is sterilised by boiling. The syringe and needles with which the injection is made are sterilised by boiling in distilled water or soaking in spirit as the alkali present in tap water will destroy the potency of the anæsthetic solution. After the injection has been made a few minutes should be allowed for the anæsthetic to act

Examples of local anæsthesia commonly required in minor surgery
 1 *Removal of Superficial Tumour or Cyst*—Four

or more points are taken around the periphery of the tumour and well away from it and at each point an intradermal wheal is raised with 0.5 per cent solution. This is done by inserting a short fine-bore needle through the epidermis only, and injecting about 0.5 c.c. under pressure. Through the intradermal wheals a long needle is inserted and the deep tissues surrounding and underneath the tumour are infiltrated. Then the subcutaneous tissues surrounding the tumour are infiltrated so that it is completely enclosed by a barrier of local anæsthetic. Finally, an intradermal wheal is raised along the line of incision.

2 *Tracheotomy*—Using 0.5 per cent solution, an intradermal wheal is raised along the proposed line of incision. Through this wheal, the subcutaneous and deep tissues down to the trachea are infiltrated on each side of the incision.

3 *Brachial Plexus Block*.—For operations on the superior extremity

Supraclavicular Method—An intradermal wheal is raised 1 cm. above the mid point of the clavicle, just lateral to the point of palpation of the subclavian artery. With the index finger the artery is retracted downwards and medially. A long, unattached needle is inserted through the wheal and directed posteriorly downwards and medially towards the first rib. At a depth of 2 to 3 cm. the plexus is reached indicated by the patient feeling a tingling sensation in the hand. At this point the syringe is attached and 10 c.c. of 2 per cent solution injected. The needle is then slightly withdrawn and reintroduced in a more posterior direction towards the transverse process of the 6th cervical vertebra, where 5 c.c. of solution are injected. Finally the needle is partially withdrawn and reintroduced downwards towards the lateral border of the first rib, where 5 c.c. of solution are injected.

4 Injection around and into nerve trunks of the superior extremity for operations on forearm or hand

At the point of surface marking of the nerve, an intradermal wheal is raised with 0.5 per cent solution. Through this point 5 c.c. of 1 per cent solution are injected around the nerve.

Ulnar Nerve—Injection is made either in the groove between the medial epicondyle of the humerus and the olecranon or on the medial side of the wrist just lateral to the tendon of flexor carpi ulnaris at a depth of half an inch.

Median Nerve—Is injected through an intradermal wheal at the wrist, where it lies immediately deep to the tendon of palmaris longus.

Radial Nerve—May be blocked in the arm by a deep injection against the bone at the junction of upper and middle thirds of a line between the insertion of deltoid and the lateral epicondyle of humerus. The terminal superficial branch may be blocked by an injection at the junction of middle and lower thirds of the forearm on the lateral and posterior aspect of the tendon of brachio-radialis.

5 Injection points for nerves of the inferior extremity

Femoral Nerve—Half an inch lateral to the mid point between the anterior superior iliac spine and the symphysis pubis just below the inguinal ligament.

Sciatic Nerve—Midway between the ischial tuberosity and the greater trochanter when the thigh is rotated laterally, at the lower border of gluteus maximus at a depth of $2\frac{1}{2}$ to 3 inches.

Posterior Cutaneous Nerve—The same point as for the sciatic nerve.

Lateral Cutaneous Nerve—One inch medial to and below the anterior superior spine of the ilium.

Tibial Nerve—The middle of the popliteal space at a depth of $\frac{1}{2}$ to $\frac{3}{4}$ inch.

Common Peroneal Nerve —On the posterior aspect of the head of the fibula

Saphenous Nerve —Immediately below the medial condyle of the tibia in line with the medial border of the shaft

¶ *Operation on Finger or Toe* —Using 0.5 per cent solution intradermal and subcutaneous injections are made around the proximal end of the digit. The needle is then passed into the web at each side of the digit, and 1 c.c. of solution injected thus blocking the digital nerves

7 *Rib Resection for Empyema* —Four intradermal wheals are raised over the intercostal spaces above and below the chosen rib anterior and posterior to the site of resection. Through the lower posterior wheal a needle is inserted and allowed to slide over the lower border of the rib to be resected, 10 c.c. of 1 per cent solution then being injected. This manoeuvre is repeated through the upper posterior wheal at the lower border of the rib above the one to be resected. Then through all four wheals a complete subcutaneous infiltration of the area is made with 0.5 per cent solution. Finally an intradermal wheal is raised with 0.5 per cent solution along the line of incision

8 *Reduction of Simple Fracture* —Novocaine 2 per cent solution without adrenalin is used. The fracture is accurately located by X ray, and an intradermal wheal raised over it. Through this a long needle is inserted into the hæmatoma between the fragments. The accurate position of the needle is confirmed by injecting a few c.c. of solution and then aspirating. Ease of injection and the aspiration of blood-stained fluid confirm the correct position. Then between 20 and 50 c.c. of solution are injected, according to the nature of the fracture. After an interval of five minutes reduction is performed

Spinal Anæsthesia

This method consists of the production of a loss of sensation to pain in prescribed areas, by the intrathecal injection of local anæsthetic, the aim being to block the sensory nerve roots at certain levels. As the motor roots are also affected, the level of anæsthesia should never be permitted to rise higher than the 5th dorsal roots for above this level, embarrassment of the muscles of respiration will occur.

Indications—Minor surgical procedures on the abdomen, perineum or lower extremities in patients suffering from or liable to suffer from respiratory disease, and in diabetics. Procedures requiring prolonged relaxation in muscular subjects who would otherwise require large amounts of inhalation anæsthetic.

Contraindications—Patients with severe shock, anemia abnormally low or high blood pressure, decompensated cardiac disease, cerebral or spinal disease. Infection in the region of the proposed thecal puncture.

Apparatus.—The needle for lumbar puncture should be very thin with the bore not greater than 1.2 mm., 9 cm in length and the point cut with a short bevel not exceeding an angle of 45° (Fig 219)

FIG 219—Lumbar puncture needle.

A stylet fills the bore during the puncture. Two syringes (all glass or Record) are required of 1 c.c. and 20 c.c. capacity. The syringes and needles may be sterilised by boiling in distilled water or kept in spirit being rinsed in sterile distilled water before use.

Drugs—A large variety of drugs is in use for spinal anæsthesia. This description will be confined to two

(a) Stovaine (Chaput's solution) contains stovaine 0.1 gm sodium chloride 0.1 gm, distilled water 1 c.c. and has a specific gravity higher than cerebro spinal fluid. It is supplied in sealed ampoules of 1 c.c.

(b) Nupercaine solution 1 in 1500 with 0.5 per cent saline which has a specific gravity lower than cerebro spinal fluid. It is supplied in sealed ampoules of 20 c.c.

After-effects

Respiratory embarrassment may occur from diffusion of the drug to too high a level and is treated similarly to the respiratory failure occurring from an overdose of general anaesthetic (p. 411).

Severe fall in blood pressure is considered to be due to toxic absorption of the drug into the circulation. It is most unlikely to occur with low spinal but with the higher blocks it may be minimised by the intramuscular injection of ephedrine 1 gr immediately following the spinal injection. Should the systolic blood pressure fall at any time to less than 80 mm of Hg intravenous injection of ephedrine $\frac{1}{2}$ gr will counteract this. At the same time oxygen and carbon dioxide should be administered and, if necessary cardiac stimulants such as coramine.

Headache will be less likely after puncture with a fine needle and if the patient is kept flat on his back with the foot of the bed slightly raised for six to twelve hours after operation. Should it occur and not yield to sedative treatment, the administration of hypertonic saline intravenously or magnesium sulphate 11 oz in 11 oz water per rectum, will relieve it.

Paralysis of sphincters causing incontinence may occur but passes off in a day or two. Ocular palsies may arise due to toxic absorption of the drug but disappear in a few days. Permanent paralysis will occur only if direct trauma is caused to the spinal cord and thus spinal puncture should never

be made at a higher level than the space between 2nd and 3rd lumbar vertebræ.

Meningitis may follow if a completely aseptic technique is not adhered to

Administration

Technique of Lumbar Puncture and Injection —

This may be performed either in the sitting or lateral position according to the method employed. For the former, the patient sits on the table with his feet on a stool and his head and shoulders bent forward so that the back is arched. For the latter the patient lies on his side with his knees drawn well up and his head and shoulders bent towards his chest care being taken that the shoulders are at right angles to the table otherwise the vertebral column will be rotated and puncture made difficult. The skin of the back is prepared with spirit or iodine and a sterile towel stretched across between the highest points of the 4th lumbar spine. The appropriate interspinous space may thus be marked on the surface and over it an intradermal wheal is raised with 1 per cent novocaine solution. Through this wheal the spinal needle is passed and is felt to be gripped by the interspinous ligaments. The direction of the needle is now checked and it is passed inwards with a very slight upwards direction keeping it strictly in the mid line of the point into the thecal membranes and entrance by a sudden and distinct lessening of resistance. If the stylet is now withdrawn cerebro-spinal fluid issues from the needle which should be inserted a fraction farther to ensure that the whole of the bevel is through the membrane. The syringe is attached and the injection slowly performed, after which a slight pause is made then syringe and needle together are

withdrawn. The puncture in the skin is sealed with collodion.

Methods of Administration

(a) *Low Spinal*—(1) The puncture is made in the sitting posture between 4th and 5th lumbar vertebrae. Stovaine (Chaput's) is used and 0.5 c.c. injected, the patient remaining upright for two minutes following the injection. This produces a block from 2nd sacral segment downwards, and is suitable for operations on the anus and perineum. (2) The puncture is made in the sitting posture between 3rd and 4th lumbar vertebrae. Stovaine 0.6 c.c. is injected, the patient remaining upright for two minutes following the injection. This produces a block from 5th lumbar segment downwards and is suitable for operations as above and also for cystoscopic examinations or operations.

(b) *Medium Spinal*—The puncture is made in the lateral posture between 2nd and 3rd lumbar vertebrae. Nupercaine 1 in 1 500 solution is used, and 12 c.c. are injected in females, 14 c.c. in males. Following the injection, the patient is turned on to his face and the table tilted into 15° Trendelenburg. After seven minutes the patient is turned on to his back and the operation is commenced, the tilt of the table being maintained. This method produces a block from 8th or 9th dorsal segment downwards and is suitable for operations on the inferior extremities or in the abdomen up to the level of the umbilicus.

(c) *High Spinal*—The puncture is made in the lateral posture between 2nd and 3rd lumbar vertebrae. Nupercaine 1 in 1 500 solution is used and 14 c.c. are injected in females, 16 c.c. in males. Following the injection, the patient is turned on to his face and the table tilted into 15° reverse Trendelenburg. At the same time the head piece is lowered so that the patient lies with his feet down and his head down. The

highest point of the arch being at the level of the 2nd dorsal spine. This position is maintained for five minutes, after which the table is tilted into 15° Trendelenburg, the patient turned on to his back, and the operation is commenced, the tilt being maintained throughout the operation. This method blocks from the 5th dorsal segment downwards thus including the splanchnic fields, and is suitable for any operation in the abdomen up to the level of the diaphragm.

Curare

Mode of Action—This drug is not an anæsthetic but interferes with the acetylcholine mechanism in the neuro-muscular junctions of skeletal muscle, producing a motor paralysis. When injected intravenously, it rapidly causes paralysis of skeletal muscles producing an ideal relaxation for surgical procedures. The diaphragm and intercostal muscles are affected last of all, so with control of injection respiratory inhibition should be avoided. The drug is rapidly excreted the effect of the initial dose lasting from ten to thirty five minutes and repeat doses similarly. When the maximum effect is present, laryngeal paralysis exists with absence of cough reflex, but this reappears before a useful sign. This also occurs with other reflexes, such as knee jerk or supinator reflex, and these may be tested as evidence of the effect wearing off, calling for a repeat injection.

Indications—Operations on any type of patient when profound or prolonged muscular relaxation is required.

Contraindications—Curare must not be given to the conscious patient. If combined with ether the dose should be modified by a third as ether intensifies its action.

Preparations—Intocostrin (Squibb), initial dose

40 milligrams, repeat dose 20 milligrams. Tubocurarine Chloride (B W) initial dose 10 to 15 milligrams, repeat dose 5 to 10 milligrams.

Method of Administration—Light anaesthesia is induced to the second plane by means of cyclopropane nitrous oxide and oxygen or intravenous pentothal. Just before the operation commences, the initial dose of curare is given. If relaxation is not produced within three minutes the repeat dose should be given and may be repeated at any time the effect shows signs of wearing off.

Overdose—This produces paralysis of the diaphragm and intercostal muscles causing shallow jerky respirations or cessation of respiration altogether. Artificial ventilation of the lungs with oxygen under pressure must be performed immediately and continued until spontaneous respiration commences. Severe overdose should be treated with prostigmine intravenously in doses of not less than 5 milligrams followed by $\frac{1}{8}$ gr of atropine.

EMERGENCY SITUATIONS

Respiratory Obstruction.—During induction, obstruction by the lips or tongue or by spasm of the masseter can be prevented by the routine use of a



FIG 220.—Tongue forceps.

dental prop or edentulous oral prop. During maintenance by holding the jaw forwards or inserting a pharyngeal or tracheal airway the tongue will be prevented from falling back. Tongue forceps

should be used only in emergency the towel-clip pattern (Fig 220) being used in preference to the crushing clamp and applied in the horizontal plane

well back on the dorsum. Should masseteric spasm occur in the absence of a dental prop, the obstruction may be relieved by passing a rubber tube through the nose into the pharynx. If the tube is not available, gentle manipulation with a wooden wedge and Mason's gag must be tried care being taken not to loosen teeth. Obstruction from laryngeal spasm producing stridor may be treated by the administration of carbon dioxide and oxygen, or by rhythmic traction on the tongue.

Respiratory Failure.—Breath holding may occur during induction if ether, chloroform, or ethyl chloride is used. The remedy is to reduce the strength of vapour and administer carbon dioxide. True respiratory failure occurs from overdose. In this case, the following routine must be adopted: the head is lowered, all anæsthetic stopped, and carbon dioxide and oxygen given with artificial respiration. If this does not succeed, Alpha lobelin $\frac{1}{2}$ gr is injected subcutaneously or coramine 2 to 10 c.c intravenously.

Cardiac Failure.—This may occur during induction with chloroform or following respiratory failure from overdose of any anæsthetic. If the patient is to survive the circulation must be re-established within five minutes. Speed is therefore essential and the sooner the heart is started again the more chance there is of a complete recovery.

Method of Resuscitation.—The routine described for respiratory failure is followed. If this does not succeed in producing a pulse within two minutes the

FIG 221.—Auricular puncture needle.

auricle is punctured with a needle (Fig 221) and cardiac stimulant injected. Every cardiac stimulant has its special advocate, but the majority favour adrenalin. The auricle is punctured by passing the needle (curved and 5 inches long) through the 3rd right intercostal space close to the sternum and directing it downwards and medially for 2 to 3 inches in children, $3\frac{1}{2}$ to $4\frac{1}{2}$ in adults. If this manoeuvre fails, the abdomen is opened and the heart massaged being grasped between fingers and thumb through the thickness of the diaphragm if possible, otherwise by making an incision in the diaphragm. Massage is performed by rhythmically squeezing the heart and is continued until strong contractions are established. Throughout the efforts at resuscitation artificial respiration with oxygen and carbon dioxide must be performed.

Shock.—The surest guides to the onset of this condition are the pulse and blood pressure. A steady increase in pulse-rate with a fall in blood pressure denotes its approach. Should the condition arise, the operation must be speedily finished stimulants such as coramine and intravenous saline plasma, or blood being given.

Ether Convulsions.—This rare condition may occur in toxic patients in hot weather or when warmed ether vapour is being given. It occurs in deep anaesthesia, and must not be confused with the innocuous tremors which frequently occur during induction and pass off when anaesthesia is established. True ether convulsions commence with twitching of the facial muscles and gradually spread to the trunk and limbs, becoming more violent. If untreated they may prove fatal. If diagnosed in the early stages raising the head and administering carbon dioxide and oxygen may stop them. If the convulsions persist or increase intravenous injection of evipan or pentothal results in immediate cessation.

THE EXPLOSION RISK

Nitrous oxide, evipan, pentothal, avertin local spinal, trilene and chloroform are non-explosive anæsthetics Diethyl ether, divinyl ether, ethyl chloride and cyclopropane are inflammable and form explosive mixtures with air Mixed with nitrous oxide or oxygen the explosive propensities are greatly increased The sources of ignition are as follows naked lights actual or electric cautery, diathermy spark, exposed armatures on electric motors, and diathermy machines faulty switches loose connections of terminals, loose or cracked bulbs on endoscopic lights, and some types of X ray apparatus In dry atmospheres, static sparking can occur from unearthed apparatus or by the movement of towels on the patient or table

Prevention.—In the presence of the explosion risk, non-explosive anæsthetics or a rigidly closed-circuit anæsthesia must be used Ether may be used for the induction, provided it is performed outside the operating theatre, as ether in the expired breath is non-explosive Static sparking is prevented by adequate earthing of all apparatus and by moistening the atmosphere with steam

INDEX

- ABDOMEN** acute 5-14
 bowels in, 6
 examination in, 6-7
 auscultation of 8-9
 examination of 7-10
 palpation of 7-8
 percussion of 8
ABDOMINAL, paracentesis, 177-178
 wounds, 60-61
 operative bursting of 43
ABSCESS(ES) 109-119
 alveolar 110-117
 cervical 111
 chronic 117-118
 collar-stud 119 (iii)
 Hilton's method of treating 110
 ischio rectal, 189-190
 mammary 114-116
 of axilla, 112
 of groin 112-114
 of iliac glands, 113
 of neck, 111
 peri-anal, 189
 peritonaeal 112-113
 peri-urethral 237
 popliteal, 114
 prepatellar 114
 prostatic, 242
 psoas and femoral hernia, 142
 retropharyngeal, 111-112
 tuberculous, 118-119
ACETABULUM, fractures above and below 319-320
 fractures involving, 320
ACHILLES tendon, rupture of 78
ACROMIAL end of clavicle, dislocation of 352-353
 fractures of, 276
ADENOMA, excision of, 274-275
AFTER TREATMENT for anaesthesia 370-371
 of patients, 43-45 *See also*
 individual complications
 of wound 42-45 *See also*
 Wounds, operative
ALCOHOL, as antiseptic 22
ALCOHOLISM and coma 67
ALVEOLAR abscess, 116-117
AMPUTATION flap, 207
AMPUTATIONS 57-58 207-210
 indications for after acci-
 dents, 58
 pads after 30
 pressure following 88
ANESTHESIA, 366-413
 basal, 394-400
 dental 172
 emergency situations during
 410-412
 endotracheal 390-394
 examination before 368-369
 in shocked patients 158
 inhalation, 371-394
 local 400-410
 pharyngeal insufflation, 380-390
 premedication and prepara-
 tion for 369-370
 spinal 403-409
 urethral 222-225
ANESTHETIC(S), 366 413
 after-treatment 370-371
 choice of 368-369
 explosion risks of 413
 injection of, in various opera-
 tions, 401 402
ANAL canal 179-192
 fissure 186-188
 fistula, 189-192
 hematoma, 181-182
ANCON tourniquet *Samways*,
 86
ANUS, *Ludwig's*, 107

- ANGIOMA**, 168-169
ANKLE, fractures of 336-340
 strapping for 129
ANTISEPTIC and asepsis, 22-32
 See also Sterilisation
ANTISEPTIC dressings, 30
ANTISEPTIC, internal 24-25
ANUS, anatomy of 179
 examination of, 180
 hematoma of, 181-182
 palpation of 4
 See also Anal fissure etc
APOPLEXY as cause of coma, 66
APPENDIX incision, common errors, 37 (iii)
ARM, fractures of 279-305
 " pulled, 358
 See also Forearm Humerus
ARTERIES, hemorrhage from, 85, 94
 ligation of 129
ASBESTOS, 26-27 *See also* Sterilisation
ASTRAGALUS, fractures of 342-344
AUTOHEMOTHERAPY of car buncles, 120
AVERTIN anaesthesia, 399-400
AXILLA, abscess of, 113
 cellulitis of 106-107
AXILLARY nerve, damaged in fracture of humerus, 281
 paralysis, complicating shoulder dislocation, 356
AURICLE, hematoma of, 263
BABES's cysts, 17
BALANITIS, 266
BALKAN beam, 326
BANDAGE(s) breast 125-126
 capoline, 123
 Esmarch's elastic, 86
 figure-of-eight 122-123, 124
 four tailed, 124
 head, 123-124
 many tailed, 126
 perineal, 125
 recurrent, 123-124 125
 reverse 123
 roller 121-123
 simple spiral 121
 spruce, 123 124-125
BANDAGE(s) T 124 125
 triangular 123
 Unna's 126
BANDAGING rules for 121
BASAL anaesthesia, 394-400
BEDSORES, strapping of, 130
BÉNIQUÉ's bougie, 219
BENNETT'S fracture, 310-312
BICEPS, rupture of long head of 74
B.I.P. paste, 23
BITES of insects and animals, 72-73
 snake, 72-73
BLADDER, irrigation of, 222-223
BLANKET suture 39
BLOOD groups, 149-151
 cross matching, 151
 international classification, 149
 Vose classification, 149
 letting physiological, 268-269
 pressure, following spinal anaesthesia, 406
 transfusion, 90-91 147-158
 compatibility 150
 contraindications, 148-149
 in shock, 156-158
 indications for 147-148
 preliminary requirements for 149
 reaction following, 151-152
 rigors following 151-152
 storage of blood 153
 taking blood from donor 152-153
 to recipient 154-155
 with incompatible blood, results of, 151
BÖHLER's finger-splint 311 314
 redressor 328
 screw-traction apparatus, 333
 U-shaped tractor 325 326 (iii.)
BOILS, strapping of, 130
BOOTHBY mask, use of in shock, 157
BORIC acid, 24
BOUGIES, urethral, calibration of, 219-220
 methods of tying in, 225-226
 types of 218, 219 (iii)

- BOWEL, after operations, 30-31
 BOYLE DAVIS gas 271
 BOYLE'S continuous-flow ma-
 chine 377
 BRACHIAL plexus, anaesthesia
 of 402-403
 BRACE's splint 323 327 329
 340
 BREAST abscesses of 114-116
 bandage 125-126
 cysts of 163-164
 elastoplast support for 120
 fibro-adenoma of 3
 routine examination of 18-19
 swelling in, 2-3
 BROEMTOW circle type CO₂ ab-
 sorber 336
 BROUCEL foreign bodies in 73
 BRONCHITIS post-operative 53-
 54
 BRONCHO PNEUMONIA, post
 operative aspiration in
 54
 BUMPER fracture of tibia
 332
 BURN 166
 BURNAN bag treatment of
 burns, 71
 BURKE, 69-72
 "closed treatment" 70-71
 of eye 260
 plasma infusion in, 168
 saline baths, 71-72
 serum infusion in, 168
 BURKE(S) 165
 adventitious, 165
 of hand 163
 BURSTIN palmar 193-199
 prepatellar 165-166
 radial 199-200
 ulnar 193-199
 BUTTONEHOLE suture 39
 BUCKTON BROWN'S bougie 219
 CALCANEUS, fractures of 340-
 342
 CALCULI, salivary 170-171
 urethral, 252
 CANNULA, Hamilton Bailey for
 blood transfusion, 165
 (ill)
 CAPLEIGH bandage 123
 11.8 —26
 CAPILLARY haemorrhage 87-89
 CARBOLIC acid 22
 CARBOY dioxide snow pencil
 method of preparation of
 163 169
 treatment of angioma, 163-
 169
 CARBUNCLE, etiology and treat-
 ment of 119 120
 CARCINOMA, supervening on
 varicose ulcer 101 (ill)
 102
 CARPUS fracture of 300-318
 CARTILAGE, displaced internal
 semilunar 304-305
 of knee cysts of, external 303
 Case history data to be in-
 cluded, 1
 CHAPT'S solution, 406
 CATOUT sterilisation of 31-32
 CATHETER fever 230-231
 gum elastic method of tying
 in 225-226
 urethral 217 218 (ill), 225-
 226
 CAUTERY for capillary haemor-
 rhage 87
 CELLULITIS, 45, 103-107
 axillary 106-107
 cervical, 107
 orbital 106
 scalp 103
 CEREBRAL compression, 63-65
 coma and, 67
 concussion 62
 embolism causing coma, 66-
 67
 haemorrhage causing coma, 66
 irritation, 65
 CERVICAL abscess, 111
 cellulitis, 107
 CHARCOT'S disease 16
 CHEMOTHERAPY for corneal
 ulcer 260 See also
 Penicillin; Sulphona-
 mides, etc
 CHEST examination of, 8
 in acute abdomen, 9
 wounds, 59-60
 CHLOROFORM anaesthesia, 383-
 385
 CIRCUMCISION in adult 255

- CIRCUMCISION in child 253-254
 in infant, 253-253
 CLAUDE'S harness for gas ad-
 ministration, 379 (ill)
 CLAVICLE, dislocations of 352-
 353
 fractures of 270-270
 CLOT retention, urethral 224
 CLOVE hitch, 127 128 (ill)
 CLOVER'S crutch, 35
 CLUTTON'S bougie 210
 CODMAN'S syndrome 282, 283
 COLLAR-STUD abscess, 119 (ill)
 COLLES'S fracture 300-303
 COMA, causes of 65-67
 "COME BACK" suture 40
 COMPRESSION cerebral 63-65
 and coma 60, 67
 CONCUSSION 62-63
 and coma, 67
 CONSTIPATION in "acute abdo-
 men, 6
 CONTINUOUS suture, 39
 "COTTON BUTTERFLY" Lundy's,
 397
 COWPER'S glands, abscess of, 5
 palpation of, 5
 CROWN MATCHING blood groups,
 151
 CRUSH injuries, plasma infusion
 in, 158
 serum infusion in, 158
 CURARE 409-410
 CUT throat, hemorrhage from
 91-93
 CUTANEOUS nerves, anesthetiza-
 tion of 403
 CYCLOPROPANE anesthesia, 385-
 387
 CYT(=), 162-164
 of lips and mouth, 169-170
 removal of, anesthesia for
 401-403
 CYSTOSCOPY 227-230
 sulphacetamide after 221
 CYSTOSTOMY supra-pubic, 241

 DAKIN'S solution, 24
 DANGER SPACE 105
 DEHYDRATION simple 158-159
 DENTAL extractions, 172-174
 gas administration, 375
 DERANGEMENTS of knee joint
 363-365 *See also* Knee
 DERMOID cysts 163
 DETTOL, 24
 DIABETIC coma 67
 DIATHERMY for capillary hemor-
 rhage 87
 DIETHYL ether anesthesia, 382-
 383
 DILATATION of stomach acute
 post-operative 49-50
 DIPHTHERIA, tracheotomy for
 174-175
 DISLOCATIONS, 349-365
 clavicular 352
 compound 350-351 353
 elbow 357
 hip 362-363
 knee 363
 mandibular 352
 phalangeal, 362
 radio-ulnar joint 359
 semilunar 360-361
 cartilage 364-365
 shoulder 353-356
 thumb 361-362
 traumatic, 349-352
 complications, 350
 treatment, 351
 unreduced, 351-352
 wrist 359
 DIVERTI, ether anesthesia 380-
 382
 DOYLE'S gag, 273 274
 DRAINAGE, indications for 41
 DROPPED finger 75-76
 DUCK BILL fracture 341-
 342
 DUODENAL ulcer 11
 DUPUYTREN'S contracture 203
 fracture 337-340

 EAR, 263-266
 external furunculosis of, 264-
 265
 foreign bodies in, 74 263
 hematoma of 68
 ECTASIA, 100-101
 ELASTOPLAST strapping 129-130
 ELBOW dislocations of 357
 fractures of 285-286
 complications, 290

- ELBOW gulf 76 --
 "tenni" 76 77
 ELBOW JOINT figure of eight
 bandage for 121
 rehabilitation of lesions of 200
 FIBROSIS cerebral and coma
 66-67
 post-operative 53
 pulmonary 53
 EMPYEMA pericellulitis in treat-
 ment of 26
 rib resection in anaesthesia for
 404
 FRYOTRACHEAL anaesthesia
 300-301
 EPIDIDYMO-ORCHITIS 10 21
 25-
 EPILEPTIC fit coma following
 66
 EPIPHYSEAL separation of clavi-
 cle 277
 of femur 320
 of humerus, 281-282
 of lower radius, 306
 EPISTAXIS 268-270
 EPULIS, 171-172
 ERYSIPELAS, 107-109
 ERYSIPELOID of finger 195-199
 ESMARCH'S elastic bandage 86
 ETHER anaesthesia, diethyl
 382-383
 divinyl, 380-382
 convulsions 412
 ETHMOID disease cellulitis
 secondary to 105
 ETHYL chloride anaesthesia 379-
 380
 EUSOL, 24, 59
 EUSTACHIAN tubes, foreign
 bodies in, 267
 EVIPAN sodium anaesthesia 394
 EXPLOSION risk in anaesthesia,
 413
 EXPOSURE, coma through, 66
 EXTENSOR communis digi-
 torum, rupture of 75-76
 pollicis longus, rupture of
 305
 EXTRACTION of teeth, 172-174
 374
 EYE, "black, 68-69
 burns of 260
 EYE corneal abrasions, 2 9
 excision of globe 202
 foreign bodies in 2 9-2, 9
 keratomas of 64-66
 penetrating wounds of 201-
 26-
 ulceration of 230-260
 EYEBALL, excision of 261-262
 FACT, carbuncles of 120
 haemorrhage of 92
 FECAL vomiting 6
 FASCIAL graft in hernia opera-
 tions 32
 spaces of hand anatomy of
 103-104
 FEMORAL epiphysis separation
 of 320
 hernia 130-136 142-144
 diagnosis and treatment of
 142-143
 strangulated 143-144
 trussing of 135-136
 nerve anaesthetization of 403
 FEMUR, amputation through
 216
 fractures of 322-329
 FENOSTOMY incision 36
 FIBRO-ADENOMA, 3
 FIBROMA, 167
 FIBULA, fractures of 335-339
 FIBULO TIBIAL fractures, 333-
 334
 FINGER dropped 75-76
 erysipeloid of 105-106
 fractures of 308-316
 immobilization in thecal
 infection, 202
 infections of 196
 mallet 75-76
 operations on, 208
 anaesthesia for 404
 splint Böhler's, 311 314
 FISH hooks in tissues, 80
 FISSURE, anal, 186-188
 FISTULA, anal 189-192
 horse-shoe 191-192
 urethral, 237
 FLAVINE as antiseptic, 24
 FORCEPS dental, 172
 FORKARM, amputation through
 211-212

- FOREARM, fractures of** 200 203
 both bones, 290-300 *See*
 also Radius, Ulna
 infection of deep 201
- FOREIGN bodies, 73-74**
 in air and food passages, 73
 in ear 203
 in eye 258-259
 in hand 203-204
 in nose 200-207
 in oesophagus, 73
 in tissues, 78-81
 in urethra, 149-252
- FORKED TONGUE TRUSS, 134**
- FRACTURE(S) 270-349**
 acetabular 210-220
 ankle 330-340
 astragalus, 342-344
 Bennett's, 310-312
 capitellar 280
 carpal 300-308
 clavicular 276-279
 Colles's, 300-306
 compound 348-349
 complications and after
 treatment, 349
 treatment of 348-349
 See also Dislocations,
 traumatic
 Dupuytren's, 337-340
 elbow 285-286
 femoral 322-329
 fibular 335-336
 humeral, 279-281
 metacarpal, 308-310
 metatarsal 344-345
 nasal bones, 207-208
 olecranon, 290-292
 of calcis, 340-342
 patellar 329-331
 pelvic 319-322
 phalangeal of feet, 345-347
 of hands, 312-316
 Pott's, 336 (III)
 radial 293-296
 radio-ulnar 296-300
 rib, 347-348
 simple, reduction of, anse
 thesis for 404
 spinal, 316-319
 tarsal, 344
 tibial, 331-333
- FRACTURE(S) tibio-fibular 333-334**
 ulnar 290-293
 wrist 300-308
 See also under names of bones
- FRACTURE DISLOCATION(S) com-
 plicating fractured hu-
 merus, 281**
 fractured spine 319
 of symphysis pubis, 320
 See also Dislocation
- FURUNCULOSIS of external ear
 264-265**
- GABRIEL'S syringe, 183**
- GAILLARD THOMAS incision,
 36**
- GALVANO CAUTERY for capillary
 hemorrhage 87**
- GANGLION 166**
 compound 166
- GAS gangrene treatment of 349**
- GASTRIC dilatation, post-oper-
 ative acute 49-50**
 ulcer 10-12
- GENITO URINARY surgery 217-
 257 *See also* under
 names of organs**
- GIRDLESTONE'S plaster and iron
 heel, 342**
- GLANDS, routine examination of,
 15**
- GLASS splinters in tissues, 81**
- GOLDMAN'S inhaler 381 (ill.)**
- "GOLF" elbow 76-77**
- GRAVEL in tissues, 80-81**
- GREEN brilliant, as antiseptic,
 24**
- GUILLOTINE, tonsil 273-274**
- GUYON'S bougie 219**
- HÆMATOCELE, 19-20**
- HÆMATOMA, anal, 181-182**
 of ear 68
 of eye 68-69 263
 of scalp 67-68
- HÆMOPHILIA and gum bleeding,
 91**
- HÆMORRHAGE, 83-94**
 arterial, 83-87
 intercostal, 94
 capillary 87-94

HÆMORRHOAG, complicating
 dental extraction 174
 first aid for 84-85
 following urethral instrument
 ation 231
 from cut throat 82-93
 face 93
 gum 91
 lip, 91
 nose 268-270
 scalp 91
 tongue 91-92
 tooth socket 91
 wrist wounds 91
 palmar 85
 pressure points, 81-85
 primary 83
 reactionary 83, 88
 secondary 83-84 88
 treatment of 84-94
 venous, 87
HÆMORRHOIDS 5 51 181-186
 operative treatment 184-
 185
 after-care 185-186
HÆMORRHOIDS in capillary
 hemorrhage 87-88
HALLUX valgus 203-206
 correction of by strapping
 131
HALSTEAD's sutures 39-40
HAMMER toe 206
HAMILTON BAILEY cannula for
 blood transfusion 155
 (ill.)
HAND(s), amputation through
 210
 anatomy of 193
 foreign bodies in, 203-204
 infections of, 193-202
 "HAKE LIF" strapping of
 wound, 43-44
HARKNESS's urethral irrigator
 222
HARRISON's whip catheter
 218
HEAD, bandage, 123-124
 injury intravenous infusion
 in, 160
 wounds, 62-67 *See also*
 Coma, Compression, Con-
 cussion

HEADACHE after spinal anaes-
 thesia 406
HEEL, Glirrh-tomson 342
 in axilla " 355
 iron 346
 plaster 339
 rubber 330-340
HERNIA 132-146
 complications of 137-139
 femoral 7 135-136, 142-144
 inguinal 7 132-135, 141-142
 incarceration of 138
 inflammation of 137
 interstitial 146
 irreducibility of 137
 Littre's 9
 Richter's, 6, 7 12
 strangulated 12 138 139
 femoral, 143-144
 inguinal 142
 umbilical, 138, 144-146
 taxi-used in 138-140
 treatment of non-operative
 132-140
 treatment of operative 141-
 146
 umbilical, 136-137 139 144-
 146
Hiccup post-operative 40
HILTON's method of treating
 abscesses, 110
HINGED-CUP truss, 134-135
HIP dislocations of 362-363
HIPPOCRATIC facies 11
HOOKS, etc., as foreign bodies
 in tissues, 80
HORSKHAIR sutures, 31 32
HUMERUS, fractures of 279-
 290
 capitellar 289
 condylar 287
 epicondylar 288-289
 greater tuberosity 282-283
 lower end, 284-287
 neck, 279-281
 shaft, 283-284
 supracondylar 285-286
 transcondylar 285 286-287
HYDROCELE, 243-247
HYDROGEN peroxide 24
HYPERÆSTHESIA in "acute ab-
 domen," 7

- HYPODERMIC needle as foreign body 78-70
 HYPODERMOCLYSIS 00
- ILEUS paralyticus, 53
 ILIAC glands, abscess of 113
 INSOMNIA, post-operative 48
 INCARCERATION of hernia 138
 INCISION types of 36
 INFECTED wounds, 58-59
 INFILTRATION local anesthesia by 401
 INFLAMMATION of tissues, 103-100 *See also* Cellulitis
 INFUSION plasma, in burns, 68
 saline for burns, 69
 for hemorrhage 80-90
 INGUINAL hernia, 132-135
 strangulated, 142
 taxis applied to 139-140
 INHALER, Goldman's, 381 (ill.)
 INJECTION of local anesthetics, 401-404
 perivenous, 98 (ill.), 99
 therapy 95-101 182-184
 intrathecal, 161
 intravenous. *See* Infusion,
 intravenous
 of hemorrhoids, 182-184
 of varicos, 9-101 183
 INSECT bites, 73
 INSUFFLATION endotracheal 390-394
 pharyngeal, 389-390
 INTERCOSTAL arteries bleeding from, 94
 INTERNATIONAL classification of blood groups, 149
 INTERRUPTED suture 38
 INTERSTITIAL hernia, 146
 INTestinal obstruction, acute diagnosis of 6
 INTUOOSTERIN dosage 409-410
 INTRAMAMMARY abscess, 116
 INTRAVENOUS drip infusion in chronic retention, 243
 infusion in head injury 130
 in uremia, 100
 in uræmic coma, 67
 omopon and scopolamine, 399
- INTRAVENOUS saline in shock, 157
 in simple dehydration, 157
 159-160
 INTUBATION of trachea, nasal 393-393
 oral 393-394
 INTUSSUSCEPTION examination for 4, 5 12-14
 stools in, 0
 IODINE, 23
 IODOFORM, 23
 IRON heel 340
 IRREDUCIBILITY of hernia, 137
 138, 139
 IRRIGATION bladder 222-223
 urethral 222
 IRRITATION cerebral, 65
 ISCHIO-RECTAL abscess, 189-190
- JAW dislocation of 353
 JOINT(s) routine examination of, 16-18
 wounds of 61-63
 JUNKER bottle 384 (ill.)
- KANGAROO-TENDON ligature 32
 KARM's nasal inhaler 374 (ill.)
 KNEE, dislocation and derangements of 363-365
 external cartilage cysts of 365
 internallateral ligament tears of 363-364
 internal semilunar cartilage displaced 364-365
 strapping of 129
 KNIVES sterilization of 30
 KNOTS, types of 127-129
 KOCHER's collar incision, 36
 method for reducing shoulder dislocations, 353
 KUMMEL's disease, 319
- LARYNX, foreign bodies in, 73
 LEADBETTER's method for femoral fracture 326
 LEMBERT's suture 40
 LIGAMENTS, internallateral tears of 363-364
 ossification in, complicating elbow dislocation, 357

- LIQATION INJECTION of varices 99-101
 LIQATURE sterilisation of 31-32
 LIMB lower amputation in site of election, femoral 213-216
 Byrne 212-214
 tibial 214-215
 LIVER thread suture 31-32
 LIR(s) and mouth hemorrhage from 91
 minor operations on 109-114
 papilloma of 111
 LIPOMA, 136, 166-167
 LITTERS bougie 219
 LITROTOMY position 35
 LITTLE'S area bleeding point on 209
 LITRE'S ducts and abscess, 227
 hernia 9
 LOCAL anaesthesia 400-410
 LOCKWOOD'S operation for femoral hernia 143
 LOVE'S splint 30" (III)
 LOEWI'S mydriatic test 10
 LUDWIG'S angina 107
 LUERHOK syringe with LOVE'S splint 397 (III)
 LUMBAR puncture 100-102
 needle for 405 (III)
 technique of 407-409
 LUNDY'S cotton butterfly 397
 LUXO post-operative massive collapse of 54
 See also Thorax
 LYOBI, 23
 MCKENSON VABORAY intermit tent flow N_2O-O_2 ap paratus, 378 (III)
 MACKINTOSH'S sterilisation of 29
 MACILL'S endotracheal catheter 391
 angle piece and adapter 391
 392 (III)
 MAILLET finger 75-76
 MAMMARY abscess, 114-116
 cysts, 163-164
 MARRITT'S trileuc single bottle unit 389, 380 (III)
 MASKS sterilised 28
 MASSIVE collapse of lungs 51
 MATTHEWS suture 30
 MAYO'S operation for umbilical hernia 144-146
 MEATOTOMY 233-234
 MEDIAN nerve anaesthesia of 403
 MEDICAL Research Council Wood bottles 182-183
 MENINGITIS after spinal anaesthesia 407
 penicillin treatment of 20
 MEROBIC biniodide 23
 MEROBIC 22-23
 MEYELL'S treatment 345
 METACARPAL, fracture of 308-310
 METACARPO-PHALANX joint amputation at 200
 dislocation of 361-362
 METAPHES 29
 METATARSAL, fractures of 344-345
 MICHEL'S clips, 40-41
 MINOR operations, 147-216 See also under organs systems etc.
 MORRISON'S type of Balkan frame 323, 326 (III)
 MOSS classification of blood groups 149
 MYOITIS ossificans traumatica, 357
 MYRINGOTOMY 266
 NASAL feeding post-operative 50
 intubation, for endotracheal anaesthesia 392-393
 packing anaesthesia induced by 401
 NECK, abscess of, 111
 cellulitis of 107
 NEEDLES as foreign bodies in tissues, 78-80
 sterilisation of 30
 NERVE injuries in humeri fractures 281

- NERVE** injuries in traumatic dislocations, 350
paralysis, in dislocated shoulder 350
trunks, anæsthetic blocking of 403-404
- NITROUS** oxide and air anæsthesia 371-375
for dental extractions, 374-375
and oxygen anæsthesia 376-379
- NON UNION** of humeral shaft 284
of scaphoid fractures, 308
of tibial shaft, 334
- NOSE**, 266-270
foreign bodies in, 73-74 266-267
fractures of bones of 267-268
hemorrhage from, 268-270
polyp in 268
- NUPERCALINE** anæsthesia 408 408
- CEDEMA**, post-auricular 264-265
- CECOPHAGUS**, foreign bodies in 73
- OGIER WARD'S** urethral syringe 223 224 (ill)
- OLECRANON** fractures of 290-292
- OMNOFON** and scopolamine anæsthesia 399
- ONYCHOCRYPTOSIS**, 205
- OPERATING ROOM**, air of 27
- OPERATION** methods and technique, 36-42
preparation of patient 33
See also names of organs and individual operations
- OPTUM** poisoning, coma following, 67
- ORAL** intubation for endotracheal anæsthesia 393-394
- ORBITAL** cellulitis, 105-106
- ORCHITIS**, 257
- Os** calcis fractures of 340-342
- OSTIFICATION** ligamentous, in dislocated elbow 357
- OSTEOPOROSIS**, Sudeck's, 306
- OSYL**, 33
- OTITIS** externa, 365
media acute 265-268
- OXYGEN** inhalation in shock, 48, 156-157
- PALMAR** burns 193
burns 198-199
- PALPATION** of swelling, 2
- PAPILLOMA**, 167 171 256
- PAQUELIN'S** thermo-cantery in hemorrhage, 87
- PARACENTESIS** abdominis, 177-178
- PARAPHIMOSIS**, 255-256
- PARONYCHIA**, 197
- PAROTITIS**, post-operative acute infective 51-52
- PATELLA**, fractures of 329-331
- PBVLIS**, examination of 9
fractures of 319-322
- PENNY** fragments, as foreign bodies in tissues, 80
- PENETRATING** wounds of abdomen, 61
of thorax, 59-60
- PENICILLIN** 25-26
cream, 26
local application, 26
lozenges, 26
organisms resistant to 25-26
systemic administration, 26
use of in carbuncles, 110 120
in cellulitis, 104
in compound fractures 348, 349
in infections of hand 202
in meningitis, 161
in wounds, 45 57 61 62
- PENTOTHAL** sodium, 304-309
- PERI ANAL** abscess, 189
- PERINEAL** bandage 125
- PERITONEM**, 60
- PERITONILLAR** abscess, 112-13
- PERI URETHRAL** abscess, 237
- PERONEAL** nerve, anæsthesia of, 404

INDEX

425

- PHALANX dislocations of 362
of feet fractures of 344-347
of hand fractures of 312-316
- PHARYNGEAL insufflation anæsthesia 389-390
- PNEUMONIA, 232-233
- PILES, blood loss from 208
external 181-182
internal 4 180
- PILOIDAL sinus treatment of 164-165
- PLANTAR tendon, rupture of 5
- PLASMA infusion in burns, 69
in crush injuries 158
in shock, 157 158
- PLASTER heel 330
medicated 131
- PNEUMONIA, post-operative 53-54
- POLYPI nasal, 208
- POPLITEAL abscess, 114
- POST AURICULAR eczema, 264-265
- POST-OPERATIVE treatment of patient 45-55
of wound, 42-45
- POSTURE, symptoms and 1
- POTASSIUM permanganate 24
- POTT'S fracture 336 (III) See also Ankle
- PREMEDICATION 309-370
- PREPARATION of patient 32-35
- PRESATELLAR buritis 165-166
suppuration, 114
- PREPUTIAL warts, 256
- PRESSURE points, 84-85
- PROCTOSCOPY 180
- PROLAPSE of hemorrhoids, 86
- PROSTATE, palpation of 4-5
- PROSTATIC abscess 5 242
- obstruction and acute retention 238, 239
causing chronic retention, 243
- PROAS abscess and femoral hernia, 142
- PULLED ARM 358
- PULMONARY complications, post-operative 53-55
embolism, post-operative 53
- PURSE STRING suture 40
- PUSH AND PULL method for stiff fingers 316
- PTHEMIA, portal post-operative 186
- PYRIFORM forer carcinoma of 3
- QUADRICEPS extensor tendon, rupture of 4
- QUEENIA stenosing tendon vaginitis diagnosis 307
- QUINCY 112-113
- RADIAL buritis 199-200
nerve anaesthesia of 403
injury 284
- RADIUS head of dislocation of 358
fractures of 293-296
- RADIUS and ulna fractures of 290-300
- RANTLE, 160
- RAT TAILED truss, 134
- RECKLINGHAUSEN'S disease 167
- RECTAL examination posture for 4
- RECTAL saline infusion, 89-90
- RECTUM, 179
anatomy of 179
discharge from, 5
examination of 3-5, 180
extramural 4-5
inspection of 4
palpation of 4
intramural 4
mural 4
See also Anns, Hemorrhoids
- RECURRENT bandage for head 123-124
for stumps, 123 125
- REDRESSEUR, Böhler's 328
- REDUCTION of simple fracture, anaesthesia for 404
- REEF knot surgeons use of, 127
- REGIONAL block anaesthesia 401
- RESPIRATORY embarrassment in spinal anaesthesia, 406
failure under anaesthesia 411
obstruction, 410-411

- RESUSCITATION** after heart failure under anaesthesia, 411-413
RESUSCITATIVE treatment of shock, 47 158
RETENTION clot 241 242
 of urine 238-243
 acute 238-243
 complicating stricture, 234-236
 failure to pass catheter 240-241
 treatment of 239-240
 chronic 243
 non-obstructive 242-243
 post-operative 48-49
RETROPHARYNGEAL abscess, 111-113
RIBS, fractures of 347-348
 resection of local anaesthesia for 404
RICHES supra pubic tube and introducer 240 (Ill.) 241
RICHTER'S hernia 6 7 12
RIDER'S strain 77-78
ROBERT ulcer 14 15 (Ill.)
RULER-STICK diagnosis of dislocated shoulder 354
RUPP of ear drum 263-264
 of extensor communis digitorum 75-76
 of extensor pollicis longus, 303
 of tendons, 74-78
RUSSEL traction, 327-328
RYALL'S solution, 223
RYLE'S tube, 34 49 50

SALINE for burns, 69 71-72
 infusion, 89-91
SALIVARY calculi, 170-171
SANWAY'S chain and anchor tourniquet, 86
SANTS treatment of lung oedema 54
SAPHEROUS nerve, anaesthetisation of 404
 varix, and femoral hernia, 142
SAYRE'S method for fractured clavicle 278
SCALDS and burns, 69-72
SCALP cellulitis of 105
 hematoma of 67-69
 hemorrhage from, 94
SCAPHOID fractures of 306-308
SCIATIC nerve anaesthetisation of 403
SCOPOLAMINE and omnopon anaesthesia, 399
SCHWAB traction apparatus, Böhler's, 333
SCROTAL swelling routine examination of 19-21
 truss, 134
SEBACEOUS cysts 162-163
SEMILUNAR bone dislocation of 360-361
 cartilage displacement of, 364-365
SERUM infusion, in burns, 158
 in crush injuries, 158
 in shock, 157-158
SHIPWAY'S apparatus, 335 (Ill.)
SHOCK, definition of, 156
 operations in, time for and anesthetic 158
 operative 46-47
 primary and secondary 46
 restoration of blood volume in, 157-158
 treatment of 46-47 156-157
 under anaesthesia, 412
SHOULDER, dislocation of 353-356
 apex 124
STENOIDOSCOPY 180-181
SILK, ligatures and sutures, 31
SINUS, pilonidal, treatment of 164-165
SKIN of patient, effect of soaking on, 105
 preparation of, 28-39
SLEEPING patient right and wrong ways of awakening 104
SLINGS, 137
SMITH PETERSEN pin, 316
SNAKE bites, 72-73
 venom for hemorrhage 88
SODIUM morrhuate injection of varicose veins, contra indicated 97
SOUTHEY'S tubes, 177

- STAIN** a type of weight hanger 326 (iii)
SPERMATOCELE, 19 248 249
SPINECTRA, paralysis of following spinal anesthesia 400
SPICA 123
 types of 124
SPINAL anesthesia 405-409
SPINE, fractures of 310-319
 fracture-dislocation complicating 310
SPLYTERS, glass, in tissues, 81
STAFFORDSHIRE knot 128
STAY knot 129
STEEL-SPRING truss femoral, 135-139
 inguinal 133
STEINMANN's nail 324 325
STERILIZATION of accessories, 29-30
 of air 27
 of instruments, 30
 of ligatures and sutures, 31-32
 of patient's skin 28-29
 of surgeon and assistants, 27-28
STOYATSKY, anesthesia 406 408
STRAIN rider's, 77-78
STRANGULATED hemorrhoids, 186
 hernia 12, 136, 139 142, 143-146
STRAPPING uses of 129-131
 in umbilical hernia 130-137
 in operative wounds, 43-44
STRICTURE, urethral, 232-238
STYPTIC for capillary hemorrhage 87-88
SUBAPONEUROTIC hematoma 68
 space dorsal, 194
 infection of 201
SUBCUTANEOUS hematoma of scalp 68
SUBCUTANEOUS saline 90
SUBEPIDURAL hematoma, 68
SUBMAMMARY abscess, 116
SUBMAXILLARY abscess, 111
SURGICAL abscess, 111
SUBPERICRANIAL hematoma 67-68
SUDECK's osteoporosis in radio-ulnar fractures 206
SULPHADIAZINE in cellulitis 103
SULPHANILAMIDE powder use of in burns, 72
 in wounds 60
 in compound fractures 349
 in epididymo-orchitis, 257
 in tying in urethral catheter 225
SULPHATHIAZOLE, use of with penicillin 26
 in wounds, 57
 after Mayo's operation, 145
SULPHOVANILIDE, use of 24-25
 after instrumentation of urethra 231
 in cellulitis 103
 in compound fractures, 349
SUPRACONDYLAR fracture of femur 327-328
 of humerus 285
SUPRAMAMMARY abscess 116
SUPRA PUBIC cystostomy 241
SUPRA SPINATUS tendon, rupture of 76
 tears of 356
SURGICAL knot 128
SUTURES sterilization of 31-32
 types of 38-41 See also individual sutures
SYMES'S amputation, 212-214
SYMPHYSES pubis, fracture-dislocations of 320
T BANDAGE for head, 124
 perineal 125
T-SHAPED fracture of humerus, 287
TALIPES corrected by strapping, 130 (iii.) 131
TANNIC acid treatment of burns, 70
TARSAL bone fractures of 344
TAXIS applied to hernia, 138, 140
TEETH, extraction of 172-174
TENDO Achillis, rupture of, 76

- TENDON(s)** rupture of 74-78
 sheaths of hand, 193-194
 supraspinatus, tears of 356
TENDOVAGINITIS, de Quervain's
 stenosing diagnosis of 307
TENNIS elbow 76-77
TESTICLE, teratoma of 20 (ill.)
THORAL whitlow 107-108
THORAC space 103
 infection of 200
THORAX post-operative 48
THOMSON St. Clair caged
 curette 274
THOMAS wrench 328
THOMPSON WALKER's bladder
 syringe 323
 urethral clamp 224
THORAX, wounds of 59-60
THROAT cut, 92-93
 foreign bodies in, 73
THROMBOSIS, post-operative,
 52-53
THURDICHUM's speculum, 207
THUMB, amputation of 210
 dislocation of, 361
 infection of 199
 spica of, 123
THYROID space in cut
 throat 92
TIBIA, amputation through, 214
 215
 fractures of 331-333
 and fibula fractures of 333-
 334
TIBIAL nerve anaesthetization
 of 403
TIERMAN's catheter 218 (ill.)
 239
TORN NAIL, ingrowing, 204-205
TORS, fractures of 344-345
 operations on, 204-206
 local analgesia for 404
TONGUE, hemorrhage from, 91-
 92
TONSILLECTOMY 270-274
 by dissection 271-273
 by guillotine 273-274
TOOTH-SOCKET hemorrhage
 from, 91
TOURNIQUET in hemorrhage
 85-86
TOURNIQUET Eschmarch's elastic
 bandage 80-87
 Samway's anchor 86
TOWELS, sterilization of 29
TRACHEA, foreign bodies in, 73
 in cut throat 92
TRACHEOTOMY 174-175
 anaesthesia in, 402
TRANSFUSION blood, 147-158
 See also Blood trans-
 fusion
 saline 89
TRAUMATIC dislocations, 349-
 353 *See also* Disloca-
 tions
TRENDELLENBURG's position, 35
 for high spinal anaesthesia,
 408-409
 test 95-97
TRICHLOROETHYLENE, anaesthe-
 sia, 388-389
TRILENE, anaesthesia, 388-389
TRUSS(ES) varieties of, 132-
 136
 method of measuring patient,
 134
TUBERCULOUS abscess, 118-
 119
 ulcer 14 15, 16
TUBOCURARINE chloride (B W),
 dosage 410
TUNICA vaginalis, hydrocele of
 243-247
TYMPANUM, rupture of 263
 265
ULCER(s) routine examination
 of 14-16
 classification of 16
 perforated duodenal 11
 perforated gastric, 10-12
 rodent, 14, 15 (ill.)
 tuberculous, 14, 15 16
 varicose 101-102
ULOKRATION corneal 259-260
ULNA bursa, 193
 bursitis, 198-199
 styloid, 305
ULNA, fractures of, 290-293
 See also Radius and Ulna
 nerve anaesthetization of 403

UMBILICAL excision of 177
congenital lesions 176
excessiveness of 176
hernia of 136-137
in adults 137 144-146
in children 136-137 170-177

strangulated 144-146
infection of 170
neoplasms at 170

URRA's bandage 126
URÆMIA, intravenous infusion in, 160

URÆMIC coma 67

URETHRA anatomy of 217
anaesthetisation of 223-225
bougies, 218-219
calculus impacted in 252

catheters 217-218
foreign bodies in 249-252
injuries of 231
instrumentation of 220-221

322
complications of 230-231
instruments, calibration of 219-220

care and sterilisation of 230
irrigation of 222
rupture of 322

stricture of 232-233
stricture of 242

URETHRITIS, acute 242
gonococcal, penicillin for 25

URETHROSCOPY 226-227

URINARY meatus, stenosis of, 233

URINE, extravasation of 236-237

retention of 48-49 238-243
See also Retention

VAGINAL palpation in acute abdomen, 9

VARICOCELE, 19 247-248

VARIKOSE ulcers, 101-102
stripping for 129-130

VARIKOSE veins, 94-101

excision of, 100-101
injection of 93-101

VARIKOSE veins ligation injection of 99-101
on indications for 97

ligation injection of technique 97-99
palliative treatment 93

splenic and femoral hernia 142

Trendelenburg test 93

VASCULAR system 82-102 See also Blood Hemorrhage
Veins, varicose 94-101
splenic 142

VINETHENE anaesthesia 380-382

VOMITING differential diagnosis 6
post-anaesthetic 49

WALDEYER's ring, 270

WARD O., See COHEN WARD

WARTS, preputial 256
stripping of 130

WATERS single phase CO₂ absorber 380 (ILL)

WHITEHEAD's varnish, 23
in open treatment of operative wounds 44

WHITLOW 196-197

WOUNDS, accidental, 56-81
antiseptic treatment 22

approximation of 130
first-aid in, 56

infected 58-59
of abdomen 60-61

of eye penetrating 261-262

of head 62-67 105

of joints, 61-62
of wrist 94

of thorax, 59-60
surgical treatment of 56-58

operative abdomen, bursting of 43

after treatment of, 42-53
drainage of 41-42

open treatment of 44-45

WRIGHT's styptic, 88

Wrist amputation of 211
dislocation of 359

fractures of 300-308 See also Carpus, Collum, etc.

- | | |
|---|--|
| Wrist punctured wounds of
04 | X RAY screening in reduction of
transcondylar fracture
286 |
| X RAY diagnosis of salivary
calculi, 170
secondary deposits in breast
carcinoma, 19
subperiosteal hematoma,
68 | Y-SHAPED fracture of humerus,
287 |
| | Zinc strapping 129 |

*Printed for H. K. Lewis & Co. Ltd. by
Hearst, Watson & Tilly Ltd., London and Aylesbury*

